scientific reports



OPEN Application of additional three-dimensional materials for education in pediatric anatomy

Joong Kee Youn^{1,2,5}, Han Sang Park^{1,5}, Dayoung Ko¹, Hee-Beom Yang³, Hyun-Young Kim^{1,2} & Hyun Bae Yoon⁴

We conducted this study to investigate the effects of additional education using 3D visualization (3DV) and 3D printing (3DP) after applying 2D images for anatomical education in normal pediatric structures and congenital anomalies. For the production of 3DV and 3DP of the anatomical structures, computed tomography (CT) images of the four topics (the normal upper/lower abdomen, choledochal cyst, and imperforate anus) were used. Anatomical self-education and tests were administered to a total of 15 third-year medical students with these modules. Following the tests, surveys were conducted in order to evaluate satisfaction from students. In all four topics, there were significant increases in the test results with additional education with 3DV after initial self-study with CT (P < 0.05). The difference in scores was highest for the imperforate anus when 3DV supplemented the self-education. In the survey on the teaching modules, the overall satisfaction scores for 3DV and 3DP were 4.3 and 4.0 out of 5, respectively. When 3DV was added to pediatric abdominal anatomical education, we found an enhancement in understanding of normal structures and congenital anomalies. We can expect the application of 3D materials to become more widely used in anatomical education in various fields.

Recently, 3D printing technology has been applied and utilized in anatomy education of medical students¹⁻⁴. Attempts have been made to replace anatomy education using cadavers by printing not only a single organ but also a whole system, such as the head and neck, thoracic cavity, or blood vessels⁵⁻⁷. In addition, it has been recently reported that simulation-based student education using 3D printed objects improves medical understanding^{2,8}.

In the education of students on the anatomy of congenital abdominal diseases in children, existing atlases and textbooks of human anatomy have been used as a basis, and in clinical practice education, anatomy is taught through radiologic imaging. However, due to the nature of congenital diseases, it is not easy to improve students' understanding by educating them using only 2D media^{9,10}. Therefore, in the field of congenital diseases, studies using 3D printing have been reported for anatomy education on congenital heart disease^{4,10-12}. However, few studies have examined the effectiveness of 3D printing in the education of congenital abdominal diseases.

In addition to the existing methods of anatomy education through computed tomography (CT), magnetic resonance imaging (MRI), and contrast studies that have been used in clinical education, we attempted to determine whether additional learning through 3D visualization (3DV) and 3D printing (3DP) is helpful in understanding the anatomical structure of congenital pediatric abdominal diseases. In detail, we aimed to determine the effects of additional learning in topics of normal pediatric abdominal anatomic structures, as well as in abdominal anomalies, specifically choledochal cysts and imperforate anus.

Methods

Study protocol. Fifteen third-year medical students practicing in the pediatric surgery department of our center between October 1 and December 31, 2020, participated in this study.

A 1:1 face-to-face test was conducted with 15 students. Each student was tested in four sessions, each of which covered a different anatomical topic (normal upper abdomen, normal lower abdomen, choledochal cyst,

¹Department of Pediatric Surgery, Seoul National University Hospital, Seoul, Korea. ²Department of Pediatric Surgery, Seoul National University College of Medicine, 101 Daehak-Ro, Jongro-Gu, Seoul 03080, Korea. ³Department of Surgery, Seoul National University Bundang Hospital, Seongnam, Gyounggi, Korea. ⁴Office of Medical Education, Seoul National University College of Medicine, Seoul, Korea. ⁵These authors contributed equally: Joong Kee Youn and Han Sang Park. [™]email: spkhy02@snu.ac.kr

and imperforate anus). In each session, self-education was first performed using CT images for 5 min, and an anatomy test was performed as a base score (Supplementary data 1). Next, additional self-education with 3DV was followed by another anatomy test using the same items. Finally, 3DP was used for the last additional self-education step, and the final test was conducted with the same questions (Fig. 1). When all of the above tests for one session were performed, the same process was repeated by moving to the next session. The results of the anatomical tests were converted to a scale of 10 points.

After completing the anatomy tests, each student completed a user survey about the efficiency, authenticity, usefulness, and their overall satisfaction of anatomy education through 3DV and 3DP (Supplementary data 2). The user survey was conducted using a 5-point Likert scale, where respondents were asked to rate their agreement level on a scale of 1 to 5, with 1 indicating 'strongly disagree' and 5 representing 'strongly agree.' This approach was informed by several previous studies¹³⁻¹⁵.

3D reconstruction process. For 3D reconstruction of congenital anomalies and normal structures of the upper and lower abdomen, CT images of choledochal cysts (CC), imperforate anus (IA), and normal upper and lower abdomen were obtained from four different patients. Three-dimensional visualizations were produced from the reconstruction process, and 3DP products were made based on 3DV images.

The CT images of these four patients were sent to a 3D printing agency. The agency implemented 3DV using MEDIP software, and this process was done under the confirmation of a pediatric radiologist. The 3DV can be rotated 360° by the user and can be enlarged or reduced in any direction, and the transparency of each organ can be adjusted from 0 to 100% (Fig. 2a). After the 3DV was confirmed, a 3DP model was created on a 1:1 scale (Fig. 2b). Models were printed with acrylonitrile butadiene styrene (ABS) copolymers (400-500 g per case) and resin (800-1200 g per case) by the Polyjet method (J750 [Stratasys; 7665 Commerce Way Eden Prairie, MN 55,344, USA]).

Statistical analysis. Continuous variables are reported as mean \pm standard deviation. IBM SPSS Statistics 20.0 statistical software package (SPSS Inc., Chicago, Illinois, USA) was used for all statistical analyses. The Kruskal-Wallis test was used to confirm that there was a significant difference in the test scores of the three groups (CT, 3DV, and 3DP), and the comparisons between two groups were analyzed using the Mann-Whitney test. Afterwards, according to Bonferroni's method, results were judged to be significant when the *p*-value was < 0.017.

Ethics approval and recruitment. This study was conducted after obtaining approval from the ethical review board of the Seoul National University Hospital (IRB number: 2003-135-1110), and all methods were performed in accordance with the relevant guidelines and regulations. This study was supported by the SNUH Research Fund (grant number 0420202230). Students' participation was voluntary, and informed consent was obtained from each student prior to the study.

Results

When comparing the test results after education using CT images, 3DV, and 3DP, there was a significant difference in all four sessions. When the results after CT training and the results of additional 3DV training were compared, there was a significant difference in the scores in all four sessions. This was also statistically significant when the whole normal structure and the whole congenital disease were compared at once. However, when additional education was provided with 3DP after 3DV education, there were no significant differences in any of the sessions. (Table 1 and Fig. 3).

When comparing the difference in score between CT training and additional 3DV training, four topics showed a statistically significant difference, with the largest difference in IA. The difference in scores between 3DV and additional 3DP training was not statistically different in any of the four sessions (Table 2).

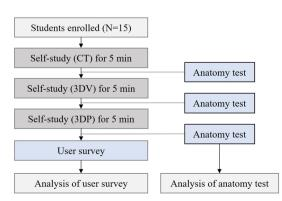

Figure 1. Diagram of the study protocol.

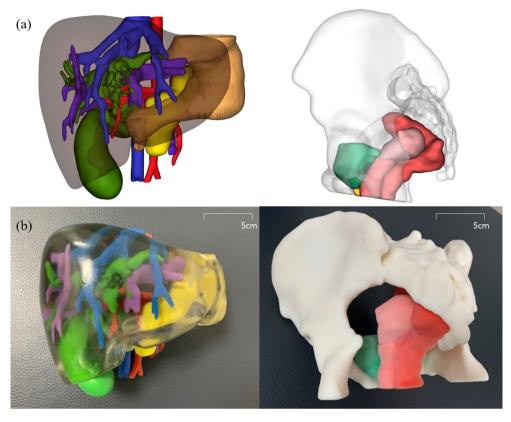

Figure 2. (a) 3D visualization and (b) 3D printing of choledochal cyst and imperforate anus.

	2D CT	2D CT + 3DV	2D CT+3DV+3DP	P value
Normal anatomy				
Upper abdomen	5.6 (±1.5)	8.9 (±1.1)	9.7 (±0.7)	< 0.001
Lower abdomen	5.6 (±1.8)	9.0 (±1.3)	10.0 (±0.0)	< 0.001
Congenital anomaly				I
Choledochal cyst	6.2 (±0.8)	9.0 (±0.6)	9.3 (±0.8)	< 0.001
Imperforate anus	3.0 (±2.2)	8.3 (±1.2)	8.7 (±1.3)	< 0.001

Table 1. Scores after self-study using each set of modules. All *P* values between 2DCT + 3DV and 2DCT were statistically significant. All *P* values between 2DCT + 3DV + 3DP and 2DCT + 3DV were statistically insignificant. *CT* Computed tomography, *3DV* 3D visualization, *3DP* 3D printing.

.....

From the user survey questionnaire, the efficiency, authenticity, usefulness, and overall satisfaction of anatomy education through 3DV and 3DP were higher than 4.0 and were not statistically different from each other (Table 3).

Discussion

Pediatric anatomy is more difficult to understand than that of adults and, particularly in patients with congenital diseases, it is even more difficult to understand at the student level^{9,10,16}. When treating patients with congenital pediatric diseases in the clinic, the first step is to perform imaging studies and then gradually understand the specific anatomical differences of these congenital disease patients.

Through this anatomical structure education, 3D printing has been used in various ways, and the results of using 3D printing for education in almost all anatomical structures, such as the liver, lungs, spine, brain, and head and neck, have been actively reported in the education field^{17–21}. Efforts have been made to apply 3D printing not only to education in normal structures but also to diseases, complex structures, and even congenital anomalies^{22–24}.

Among congenital diseases, numerous studies related to education on congenital anomalies of the heart have been published^{4,10,12,25}. A French study conducted 3D printing and compared the educational effects of 3D printed models with 2D images of atrial septal defect, ventricular septal defect, coarctation of the aorta, and tetralogy of Fallot for 347 students. It was observed that education using 3D printing not only improved objective knowledge

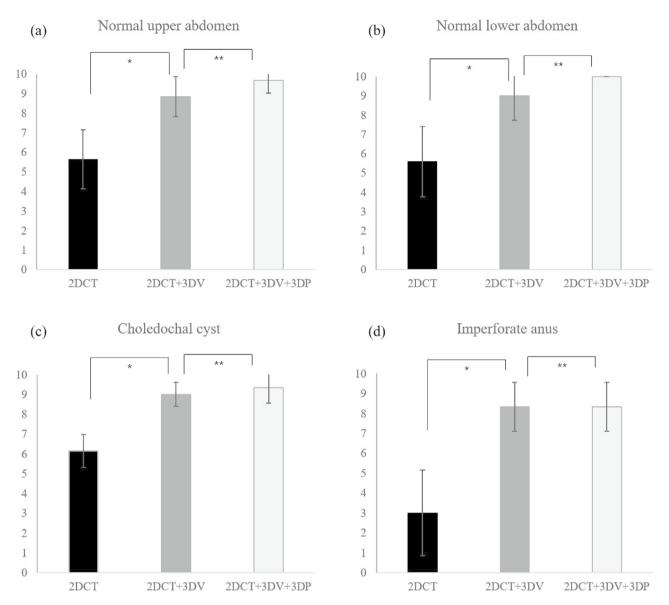

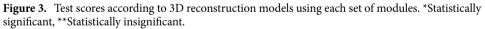

	Normal anatomy		Congenital anomaly		
Test score difference	Upper abdomen	Lower abdomen	CC	IA	P value
2DCT / 2DCT + 3DV	3.2 (±1.3)	3.4 (±1.9)	2.9 (±0.7)	5.3 (±2.1)	< 0.001
2DCT + 3DV / 2D CT + 3DV + 3DP	0.8 (±0.5)	1.0 (±1.3)	0.3 (±0.8)	0.3 (±0.9)	0.106

Table 2. Comparison of test score differences between study sets of modules. CC Choledochal cyst, IAImperforate anus, CT Computed tomography, 3DV 3D visualization, 3DP 3D printing.

	3D visualization	3D printing	P value
Efficiency (3 items)	4.6	3.5	0.507
Authenticity (2 items)	3.2	3.4	0.683
Usefulness (3/4 items)	4.6	4.3	0.858
Overall satisfaction (3 items)	4.5	4.5	1.000
Total	4.3	4.1	0.548

Table 3. User survey on the study modules. Scale: 1 (Strongly disagree) to 5 (Strongly agree).

but also student satisfaction²⁵. Similar studies have been conducted with students and residents of various scales, and the similarity of the results was confirmed^{4,26}. There are also reports that 3D printing can be used to improve surgical techniques for congenital heart defects beyond simple structural education²⁷.

Similar results have been reported in education on congenital head and neck anomalies other than congenital heart disease. For example, in studies related to maxillofacial deformities such as cleft lip and palate or cranio-synostosis, 3D reconstruction and 3D printing were performed for student education, and their educational effect was confirmed to be positive^{28,29}.

However, few studies have been published on education using 3D materials for congenital abdominal diseases such as choledochal cysts or duodenal atresia. Of course, in education on abdominal organ anatomy, studies on adult abdominal anatomy have shown positive effects of 3D printing. In 2015, Xiangxue et al. studied the effectiveness of 3D visualization images and 3D printing in teaching adult hepatic segment anatomy and reported its effectiveness³⁰. Another recent study on anatomical education of the gastrocolic trunk using 3D printing for anatomical education on congenital abdominal anomalies in children. Therefore, we tried to determine the effect of additional education with 3D materials after understanding the structures with radiologic imaging such as CT, which has not been previously published.

The results of our study showed that the educational effect improved in all categories when the 3D module training was added after self-education with CT. This is due to an effect of additional education itself; but the fact that 3D teaching materials are used rather than 2D textbooks is also effective. This correlates with previous reports on the effect of 3D materials in education. In the field of medical education, 3D visualization images or printing have the potential to improve students' understanding of the complex structures of human anatomy⁶.

Through an additional analysis, the educational effect of 3D visualization images was found to be the greatest in IA. IA is not typically diagnosed by conventional CT scans, and the information that can be obtained through CT is limited. In addition, since the pelvic cavity of children is very narrow, it is challenging to determine the anogenital structure using CT; therefore, these limitations can be addressed through 3D visualization images.

In this study, regarding either pediatric normal anatomy or congenital disease anatomy education, both 3DV and 3DP had significant educational effectiveness. However, the effect of additional 3D printing-based education following the 3D visualization-based education was not statistically significant. In the case of 3D visualization technology, it is currently advanced to a high level, and can provide familiar and high-quality information to students who consistently use tablets or high-performance personal computers. Furthermore, in the case of the 3D visualization program used in this study, the ability to zoom-in and -out and to control opacity for each organ would have been a high advantage for education. In contrast, there is still room for improvement in 3D printing. There are limitations in expressing various colors within a single organ, as well as imperfections in expressing small organs or fine structural relationships³¹. Variety of object texture that can be achieved through 3D printing is also subject to limitations, and research efforts to overcome these limitations are being reported^{32–34}. For instance, a recent study successfully demonstrated the printing of multi-material structures using a single 3D printer, incorporating both soft and hard materials³⁵. If these attempts become more widespread, it is expected that obstacles in 3D printing can be overcome in the near future.

The limitations of this study include the small number of student participants and the fact that only selfeducation was conducted; there was no separate teaching session. As mentioned above, 3D printed materials can also be considered a limitation of research using this technology, and the fact that there is no way to implement soft tissue in the 3D visualization of CT images is another limitation.

Future research could be divided into two main categories. One would examine the effect of congenital anatomy education using only 2D CT versus 3D printing, not serial education as used in this study. Another category would conduct surgical training of congenital anomalies using 3D printed models and check its effectiveness. The target diseases would include esophageal atresia, duodenal atresia, and choledochal cysts.

Conclusions

We found additional education using 3D modules after self-education with 2D CT was effective in pediatric normal anatomy and congenital anomalies. Considering the time and cost of producing 3D printed models, 3D printing-based education is not yet superior to 3D visualization-based education in pediatric abdominal anatomy education. However, the 3D printing model has an irreplaceable advantage in that students can directly touch and feel it compared to the 3D visualization model. As technology improves, if each organ can be implemented similarly to the actual texture and even reproduce the fine structural relationships, by replacing cadaveric education, the limitations of existing anatomy education will be overcome with 3D materials.

Data availability

The datasets used and/or analyzed during the current study available from the corresponding author on reasonable request.

Received: 14 January 2023; Accepted: 12 June 2023 Published online: 20 June 2023

References

- 1. AbouHashem, Y., Dayal, M., Savanah, S. & Štrkalj, G. The application of 3D printing in anatomy education. *Med. Educ. Online* 20, 29847 (2015).
- Garas, M., Vaccarezza, M., Newland, G., McVay-Doornbusch, K. & Hasani, J. 3D-Printed specimens as a valuable tool in anatomy education: A pilot study. Ann. Anat. 219, 57–64 (2018).

- 3. Jones, D. B., Sung, R., Weinberg, C., Korelitz, T. & Andrews, R. Three-dimensional modeling may improve surgical education and clinical practice. *Surg. Innov.* 23, 189–195 (2016).
- Su, W., Xiao, Y., He, S., Huang, P. & Deng, X. Three-dimensional printing models in congenital heart disease education for medical students: a controlled comparative study. BMC Med. Educ. 18, 178 (2018).
- 5. Chen, Y. *et al.* 3D printing technology improves medical interns' understanding of anatomy of gastrocolic trunk. *J. Surg. Educ.* 77, 1279–1284 (2020).
- Govsa, F., Ozer, M. A., Sirinturk, S., Eraslan, C. & Alagoz, A. K. Creating vascular models by postprocessing computed tomography angiography images: a guide for anatomical education. Surg. Radiol. Anat. 39, 905–910 (2017).
- Mashiko, T. et al. Development of three-dimensional hollow elastic model for cerebral aneurysm clipping simulation enabling rapid and low cost prototyping. World Neurosurg. 83, 351–361 (2015).
- Lim, K. H., Loo, Z. Y., Goldie, S. J., Adams, J. W. & McMenamin, P. G. Use of 3D printed models in medical education: A randomized control trial comparing 3D prints versus cadaveric materials for learning external cardiac anatomy. *Anat. Sci. Educ.* 9, 213–221 (2016).
- 9. Sinav, A. & Ambron, R. Interactive web-based programs to teach functional anatomy: The pterygopalatine fossa. Anat. Rec. B New Anat. 279, 4–8 (2004).
- 10. Valverde, I. Three-dimensional printed cardiac models: Applications in the field of medical education, cardiovascular surgery, and structural heart interventions. *Rev. Esp. Cardiol. (Engl. Ed.)* **70**, 282–291 (2017).
- 11. Van Arsdell, G. S., Hussein, N. & Yoo, S. J. Three-dimensional printing in congenital cardiac surgery-now and the future. J. Thorac. Cardiovasc. Surg. 160, 515–519 (2020).
- 12. Vukicevic, M., Mosadegh, B., Min, J. K. & Little, S. H. Cardiac 3D printing and its future directions. *JACC Cardiovasc. Imaging* 10, 171–184 (2017).
- 13. Chen, S. *et al.* The role of three-dimensional printed models of skull in anatomy education: a randomized controlled trail. *Sci. Rep.* 7, 575 (2017).
- Hojo, D. et al. Utility of a three-dimensional printed pelvic model for lateral pelvic lymph node dissection education: A randomized controlled trial. J. Am. Coll. Surg. 229, 552-559.e3 (2019).
- Ryan, J. R., Chen, T., Nakaji, P., Frakes, D. H. & Gonzalez, L. F. Ventriculostomy simulation using patient-specific ventricular anatomy, 3D printing, and hydrogel casting. *World Neurosurg.* 84, 1333–1339 (2015).
- 16. Lander, A. & Newman, J. Paediatric anatomy. Surgery (Oxford) 31, 101-105 (2013).
- 17. Chae, R. *et al.* Replicating skull base anatomy with 3D technologies: A comparative study using 3D-scanned and 3D-printed models of the temporal bone. *Otol. Neurotol.* **41**, e392–e403 (2020).
- Dong, M. et al. Development of three-dimensional brain arteriovenous malformation model for patient communication and young neurosurgeon education. Br. J. Neurosurg. 15, 1–4 (2018).
- Javan, R., Herrin, D. & Tangestanipoor, A. Understanding spatially complex segmental and branch anatomy using 3D printing: Liver, lung, prostate, coronary arteries, and circle of Willis. Acad. Radiol. 23, 1183–1189 (2016).
- Markovitz, M. A., Lu, S. & Viswanadhan, N. A. Role of 3D printing and modeling to aid in neuroradiology education for medical trainees. Fed. Pract. 38, 256–260 (2021).
- Yi, X. et al. Three-dimensional printed models in anatomy education of the ventricular system: A randomized controlled study. World Neurosurg. 125, e891–e901 (2019).
- Asif, A., Lee, E., Caputo, M., Biglino, G. & Shearn, A. I. U. Role of 3D printing technology in paediatric teaching and training: a systematic review. BMJ Paediatr. Open 5, e001050 (2021).
- Salazar, D., Thompson, M., Rosen, A. & Zuniga, J. Using 3D printing to improve student education of complex anatomy: A systematic review and meta-analysis. *Med. Sci. Educ.* 32, 1209–1218 (2022).
- 24. Tan, L. et al. Full color 3D printing of anatomical models. Clin. Anat. 35, 598-608 (2022).
- 25. Karsenty, C. et al. The usefulness of 3D printed heart models for medical student education in congenital heart disease. BMC Med. Educ. 21, 480 (2021).
- White, S. C., Sedler, J., Jones, T. W. & Seckeler, M. Utility of three-dimensional models in resident education on simple and complex intracardiac congenital heart defects. *Congenit. Heart Dis.* 13, 1045–1049 (2018).
- Nam, J. G. et al. Three-dimensional printing of congenital heart disease models for cardiac surgery simulation: Evaluation of surgical skill improvement among inexperienced cardiothoracic surgeons. Korean J. Radiol. 22, 706–713 (2021).
- AlĀli, A. B., Griffin, M. F., Calonge, W. M. & Butler, P. E. Evaluating the use of cleft lip and palate 3D-printed models as a teaching aid. J. Surg. Educ. 75, 200–208 (2018).
- 29. Al-Badri, N. *et al.* Three-dimensional printing models improve long-term retention in medical education of pathoanatomy: A randomized controlled study. *Clin. Anat.* **35**, 609–615 (2022).
- 30. Kong, X. *et al.* Do three-dimensional visualization and three-dimensional printing improve hepatic segment anatomy teaching? A randomized controlled study. *J. Surg. Educ.* **73**, 264–269 (2016).
- Vakharia, V. N., Vakharia, N. N. & Hill, C. S. Review of 3-dimensional printing on cranial neurosurgery simulation training. World Neurosurg. 88, 188–198 (2016).
- Bezek, L. B., Cauchi, M. P., De Vita, R., Foerst, J. R. & Williams, C. B. 3D printing tissue-mimicking materials for realistic transseptal puncture models. J. Mech. Behav. Biomed. Mater. 110, 103971 (2020).
- Goh, G. D. et al. Machine learning for 3D printed multi-materials tissue-mimicking anatomical models. Mater. Des. 211, 110125 (2021).
- Severseike, L., Lee, V., Brandon, T., Bakken, C., Bhatia, V. Polyjet 3D printing of tissue-mimicking materials: how well can 3D printed synthetic myocardium replicate mechanical properties of organic myocardium? *BioRxiv*, 825794 (2019).
- 35. Jaksa, L., Pahr, D., Kronreif, G. & Lorenz, A. Development of a multi-material 3D printer for functional anatomic models. *Int. J. Bioprint* 7, 420 (2021).

Author contributions

J.K.Y., H.S.P., and H.-Y.K. designed the study and wrote manuscript. D.K. and H.B.Y. performed data collection. J.K.Y., H.-Y.K. and H.B.Y. analyzed the results. All authors reviewed and approved the manuscripts.

Funding

This study was supported by the SNUH Research Fund (grant no. 0420202230). The institutional and committee approved the experiments, including any relevant details.

Competing interests

The authors declare no competing interests.

Additional information

Supplementary Information The online version contains supplementary material available at https://doi.org/ 10.1038/s41598-023-36912-9.

Correspondence and requests for materials should be addressed to H.-Y.K.

Reprints and permissions information is available at www.nature.com/reprints.

Publisher's note Springer Nature remains neutral with regard to jurisdictional claims in published maps and institutional affiliations.

Open Access This article is licensed under a Creative Commons Attribution 4.0 International License, which permits use, sharing, adaptation, distribution and reproduction in any medium or format, as long as you give appropriate credit to the original author(s) and the source, provide a link to the Creative Commons licence, and indicate if changes were made. The images or other third party material in this article are included in the article's Creative Commons licence, unless indicated otherwise in a credit line to the material. If material is not included in the article's Creative Commons licence and your intended use is not permitted by statutory regulation or exceeds the permitted use, you will need to obtain permission directly from the copyright holder. To view a copy of this licence, visit http://creativecommons.org/licenses/by/4.0/.

© The Author(s) 2023