scientific reports



OPEN Changes of plasma nitric oxide, endothelin-1, and blood coagulation following intravitreal conbercept

Quan-Yong Yi^{1,4}, Li-Shuang Chen^{1,4}, Yu Shen², Yan-Hong Liao¹, Yan-Yan Wang¹, Jie Yang², Yuanhui Jin² & Lingyun Cheng³

Intravitreal anti-VEGF (anti-vascular endothelial growth factor) biologics have revolutionized the pharmacological management of chorioretinal diseases. However, the systemic adverse events such as stroke or bleeding are the concerns for many patients and physicians. The mechanism to develop these side effects are poorly understood. Consecutive 95 patients with retinal diseases were studied for their blood activated partial thromboplastin time (APTT), prothrombin time (PT), international normalized ratio (INR), and concentration of fibrinogen before and after intravitreal conbercept. Additionally, plasma nitric oxide (NO) and endothelin-1 (ET-1) were investigated on 38 of the 95 patients. Compared with the pre-injection, 4-week post-injection values of APTT and PT were increased by 0.582 s (p = 0.038, paired t test) and by 0.086 s (p = 0.080, paired t test; p = 0.0475, Sign test), respectively. At the same time, fibrinogen decreased by 0.048 q/L. Plasma levels of NO or ET-1 or VEGF did not significantly change from pre-injection levels. Our findings advanced the understanding of mechanism for systemic side effects associated with intravitreal anti-VEGF and emphasized paying more attention to higher risk of possible bleedings for patients following intravitreal conbercept.

Since the advent of anti-vascular endothelium growth factor (anti-VEGF) monoclonal antibodies, intravitreal injection of anti-VEGF therapy has proliferated from initial neovascular age-related macular degeneration (nARMD)¹ to more retinal diseases such as diabetic macular edema (DME)² and retinal vein occlusion (RVO)³. Intravitreal anti-VEGF therapy has revolutionized the pharmacological management of those diseases. Intermittent intravitreal anti-VEGF has become a mainstay in management of chorioretinal diseases. In general, ocular use of anti-VEGF appears to be safe for systemic consideration. However, it has been reported that intravitreal injection of anti-VEGF agent may increase the risk of cardiovascular and cerebrovascular events such as myocardial infarction⁴, stroke⁵ and bleeding⁶. In an analysis of intravitreal lucentis for diabetic macular edema, the stroke rate at two years was 2.7% in the patients with intravitreal 0.5 mg lucentis while only 1.1% in the control population (https://www.accessdata.fda.gov/drugsatfda_docs/label/2017/125156s114lbl.pdf). The most recent meta-analysis of systemic adverse events following intravitreal anti-VEGF revealed higher risk of death in diabetic retinopathy patients as well as higher risk of non-ocular bleeding in the patients with age-related macular degeneration⁶. Considering ever growing list of ocular diseases to be treated by local anti-VEGF and explosive number of annual intravitreal anti-VEGF injections, it is imperative to understand the possible mechanism of collateral systemic adverse effects. For the reported systemic adverse events such as blood clogging or bleeding, intuitive reasoning would be looking into blood coagulation parameters. The hypothesis is that intravitreal injected anti-VEGF may enter into the systemic circulation, which might alter the balance of the blood coagulation system. There is hard evidence for the first part of the hypothesis that systemic VEGF can indeed be suppressed by intravitreal injection of anti-VEGF agents^{7,8}. For the second part of the hypothesis regarding possible subsequent changes of the blood coagulation system and the underneath mechanism, scientific data is very scarce and heterogeneous in literature. A few studies have investigated blood coagulation parameters after intravitreal injection of aflibercept $^{9-11}$ ranibizumab 12,13 or bevacizumab 13,14 ; however, the results are variable. With low event

¹Ningbo Eye Hospital, Ningbo, China. ²Institute of Ocular Pharmacology, School of Ophthalmology and Optometry, Wenzhou Medical University, Wenzhou, China. ³Jacob's Retina Center at Shiley Eye Institute, Department of Ophthalmology, University of California San Diego, 9415 Campus Point Drive, La Jolla, CA 92037-0946, USA. ⁴These authors contributed equally: Quan-Yong Yi and Li-Shuang Chen. ^{Elemail:} l1cheng@ health.ucsd.edu

rate of the systemic adversary and possible drug specific difference or difference of patient condition, a large sample from a real-world practice would be preferable to approach the possible hidden connection between use of intravitreal anti-VEGF and changes of systemic coagulation.

Conbercept (Lumitin^{*}, Chengdu Kanghong Biotech Co., Ltd, China) is a recombinant fusion protein composed of the VEGF binding domains of the human VEGFR1 and VEGFR2¹⁵. It has been approved by the China Food and Drug Regulatory Administration. Numerous clinical trials have shown that intravitreal conbercept has a significant treatment benefit for chorioretinal diseases such as nARMD¹⁶ and DME¹⁷. There is no large sample study to assess changes of blood coagulation parameters following intravitreal conbercept. It is reasonable to assume that intravitreal conbercept would have similar systemic side effects as the other intravitreal anti-VEGF agents though these agents do have different molecular sizes and structures as well as VEGF binding affinity¹⁸. For example, a study has shown that intravitreal conbercept caused more suppression of systemic VEGF than ranibizumab during the first week¹⁹. The current study aims to investigate change of blood coagulation parameters following the first intravitreal injection of conbercept and the possible changes of nitric oxide (NO) and endothelin-1 (ET-1) in systemic circulation. Both NO and ET-1 are key downstream mediators of the VEGF signaling pathway and the key components maintaining renovascular homeostasis²⁰⁻²⁴. Systemic use of anti-VEGF can induce hypertension and the associated NO suppression as well as ET-1 stimulation^{22,25}. We hypothesize that imbalance of NO/ET-1 signaling might be a part of mechanism to develop vascular clogging or bleeding adverse events in addition to changes of coagulation parameters.

Materials and methods

Study design. The reported systemic adverse events after intravitreal anti-VEGF are mainly thromboembolic²⁶ or bleeding⁶. A logical inference would be that the systemic adverse events may be associated with disfunction of blood coagulation or dysregulation of vascular tone from ocular use of anti-VEGF. Therefore, we were interested in knowing if any changes occurred in blood coagulation parameters or changes in NO and ET-1 plasma levels following intravitreal conbercept. Though the reported changes of coagulation parameters after intravitreal anti-VEGFs are not consistent, hypertension²⁴ and the associated changes of NO and ET-1 were reported following systemic use of anti-VEGF agents^{25,27-29}. NO is a potent vasodilator while ET-1 is a potent vasoconstrictor. Both NO and ET-1 are endothelium-specific and the major regulators of blood pressure (BP)³⁰. Hypertension is a known risk factor for triggering thromboembolic events and hemorrhagic events.

For the current study, blood coagulation parameters of 95 patients were analyzed by comparing before and 4-week after the first intravitreal conbercept (prior to the 2nd intravitreal conbercept). Blood coagulation test is a routine for use of anti-VEGF biologics in this institute; therefore, all 95 patients had the coagulation parameters available. Out of 95 patients, 38 patients agreed for additional blood draw to quantitate NO, ET-1, and VEGF in plasma. In order to better delineate the possible relationship between intravitreal anti-VEGF and change of systemic coagulation parameters, patients with diabetic macular edema and retinal vein occlusion were not included. It is known that both advanced diabetes and vein occlusive diseases have abnormal platelet function and coagulation^{31,32}. This study was performed at Ningbo Eye Hospital at Zhejiang province of China and the study was approved by the ethics committee of the Ningbo Eye Hospital (qtky-006). The study adhered to the tenets of the declaration of Helsinki.

Patients and setting. Ninety-five consecutive patients between February 24 of 2018 and December 7 of 2019 participated in this study. The including criteria are: (1) retinal patients naïve to intravitreal anti-VEGF; (2) no history of local or systemic steroid usage for at least four months prior to the current visit; (3) patients were excluded with history of heart attack or stroke or taking antiplatelet agents or warfarin medication. Written informed consent was provided to all the patients; and treatment benefits as well as possible risks were well explained. The blood pressures were recorded and blood samples were collected via left arm cephalic vein one day before the intravitreal injection. A comprehensive ophthalmic exam was performed on the same day of intravitreal injection. All patients had blood coagulation parameters tested while 38 patients had additional quantitation of NO, ET-1, and VEGF in plasma. All patients were instructed to report any noted changes in blood pressure or adverse events after intravitreal conbercept.

Blood pressure measurement. The blood pressures were measured a day before the intravitreal injection, and the blood sampling was 30 min after the blood pressure was taken. All blood measurement was performed with a same unit (an automated sphygmomanometer, HEM-7120, Omron Healthcare, Tokyo, Japan) for better consistency. Patients were asked to take a seat for 5 min resting before the blood pressure was taken. To minimize the effect of diurnal variation of blood pressure, all pressures were taken between 8 and 10 am.

Intravitreal injection. In this hospital, intravitreal injection was required to be performed in an ophthalmic surgery suite. The eyeball surface was numbed by 0.5% proparacaine eye drops. After the eyeball rinsed with balanced salt solution (BSS), a drop of 5% povidone iodine was instilled for disinfection. Conbercept 0.5 mg in 50 μ L was injected into the vitreous cavity from 3.5 mm behind the limbus at the infratemporal quadrant using a 30-gauge needle attached to a 1 cc syringe. 0.5% levofloxacin eye drops three time daily for 5 days was prescribed for preventative measure.

Coagulation function test. Blood was collected into an anti-coagulation tube containing citric acid (citric volume to blood volume ratio of 1:9) and the tube was centrifugated with a relative centrifugal force of 2862g at 4 °C for 10 min using a low-speed centrifuge (KDC-40, Zonkia scientific instruments Co., LTD, Anhui, China). The aspirated plasma was tested for prothrombin time (PT), activated partial thromboplastin time (APTT),

Eye diseases	Cases	Age	Gender	Systemic diseases (#)	Systemic medication	Vasotonic regulators tested (Y, N)
nAMD	59	67.44±10.22	M37/f22	NS(25)/HP(22)/DB(8)/O(4)	Y(28)/N(31)	Y(22)/N(37)
PCV	19	67.11±7.43	m13/f6	NS(7)/HP(6)/DB(5)/O(1)	Y(12)/N(7)	Y(7)/N(12)
PM-CNV	17	54.53 ± 15.84	m1/f16	NS(9)/HP(5)/DB(2)/O(1)	Y(8)/N(9)	Y(9)/N(8)

 Table 1. Demographic and clinical features of the patients. *nAMD* neovascular age-related macular degeneration, *PCV* polypoidal choroidal vasculopathy, *PM-CNV* pathologic myopic choroidal neovascularization, *DB* diabetes, *HP* high blood pressure, *NS* no identified systemic disease, *O* others (lipidemia, Parkinson's disease, and vitiligo).

international normalized ratio (INR) and fibrinogen using an automatic coagulation analyzer (CA-1500, Sysmex, Tokyo, Japan, with its auxiliary reagents: PT assay kit, OUHP29, Sysmex, Tokyo, Japan; APTT assay kit, B4218-1, Sysmex, Tokyo, Japan; Fibrinogen assay kit, B4233-27, Sysmex, Tokyo, Japan).

The international normalized ratio (INR) was calculated using the following formula:

$$INR = \left(\frac{Patient'sPT}{MNPT}\right)^{ISI}$$

where MNPT stand for the mean normal prothrombin time and ISI stand for the international sensitivity index which is a parameter of the PT assay kit and was calibrated and provided by the manufacturer.

- 1 PT: excess tissue thromboplastin (tissue factor) was added to the plasma samples, and with the participation of Ca^{2+} , prothrombin was converted to thrombin and fibrinogen was converted to insoluble fibrin. PT was recorded as the time required for samples to coagulate.
- 2 APTT: the ellagic acid was added to the plasma samples under 37 °C water bath, and with the participation of Ca²⁺, the endogenous coagulation system was activated and fibrinogen was converted to insoluble fibrin. APTT was recorded as the time required for samples to coagulate.
- 3 Fibrinogen: excess thrombin was added to the plasma samples, and fibrinogen was converted to insoluble fibrin. The time required for samples to coagulate was negatively correlated with the concentration of fibrin and a standard curve was constructed to determine the concentration of fibrinogen.

Quantification of nitric oxide (NO), endothelin-1 (ET-1) and VEGF. The aspirated plasma was kept under -80 °C until the analysis. Plasma levels of NO were quantitated by measuring NO metabolites (nitrates and nitrites) using a commercially available kit according to manufacturer's instruction (Parameter[™] Total Nitric Oxide and Nitrate/Nitrite Assay, KGE001, R&D Systems, Inc., Minneapolis, MN, USA). This assay determined NO concentrations based on the enzymatic conversion of nitrate to nitrite by nitrate reductase. The reaction was followed by colorimetric detection of nitrite as an azo dye product of the Griess Reaction. A standard curve was constructed from 3.13 to 200 µmol/L by four parameter logistic (4-PL) curve-fit. The lower limit of quantitation (LLOQ) for NO was 0.25 µmol/L.

Plasma levels of ET-1 and VEGF were quantitated by commercially available kits according to manufacturer's instruction (Human ET-1 ELISA Kit, CSB-E07007h, CUSABIO, Inc., Wuhan, China; Human VEGF ELISA Kit, CSB-E11718h, CUSABIO, Inc., Wuhan, China). The assays determined ET-1 and VEGF concentrations based on the principle of sandwich ELISA. A standard curve was constructed from 3.12 to 200 pg/mL for ET-1 and 31.25 to 2000 pg/mL for VEGF by 4-PL curve-fit. The LLOQ was 0.78 pg/mL for ET-1 and 10.122 pg/mL for VEGF.

Statistical analysis. Entities of eye diseases and systemic diseases as well as demographic characteristics of the patients were tabulated with means±standard deviations for continuous data and counts or fractions for binary data. The changes of blood pressures or blood coagulation parameters between pre- and post-intravitreal conbercept were assessed by paired t-test while the changes of vasotonic regulators were assessed by signed rank test. JMP statistical software was used for all analysis (JMP^{*}, Version < 13 > SAS Institute Inc., Cary, NC, 1989–2007).

Results

Characteristics of the participants. Ninety-five patients participated in this study. Of those, 38 patients had quantitation of plasma vasotonic regulators (NO, ET-1, and VEGF). Eye diseases distribution and the accompanying systemic diseases along with status of systemic medication were summarized in Table 1. The majority of accompanying systemic diseases are high blood pressure and mild diabetes without diabetic macular edema.

Blood coagulation parameters. The differences between pre- and post-intravitreal conbercept for PT, INR, Fibrinogen, and APTT were plotted in Fig. 1. PT increased by 0.086 s from pre intravitreal injection (p = 0.080, paired t-test; = 0.0475, Sign test). Similarly, APTT and INR increased by 0.582 s (p = 0.038) and 0.006 s (p = 0.153), respectively. Fibrinogen was decreased by 0.048 g/L (p = 0.286). Significant PT and APTT increase and the trend of Fibrinogen decrease may indicate an early imbalance of the coagulation system, which may be leading to a tendency of bleeding.

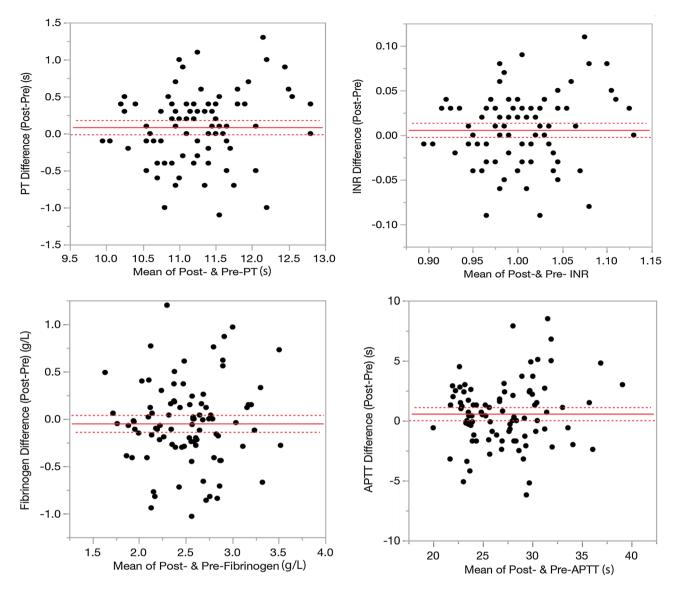

Figure 1. The differences plots of prothrombin time (PT, upper left), international normalized ratio (INR, upper right), fibrinogen (lower left), and activated partial thromboplastin time (APTT, lower right). The solid horizontal line in each frame represents the mean difference and the two dotted lines, encompassing the mean difference line, represent the 95% confidence interval.

The reported events, blood pressure, and vasotonic regulators changes. Between the first intravitreal and second intravitreal injection, two patients reported the noted BP elevation and corresponding dose increase of anti HP drugs. No other adverse events were reported. Blood pressures at mean 31 days after the intravitreal injection of conbercept were systolic 131 ± 15 mmHg/diastolic 77 ± 9 mmHg which did not change significantly from pre-intravitreal injection systolic 133 ± 18 mmHg/diastolic 78 ± 10 mmHg. NO and ET-1 did not change significantly from pre intravitreal injection (NO pre 78.03 ± 95.80 vs. post $92.08 \pm 81.53 \mu$ mol/L, p = 0.21, signed-rank test; ET-1 pre 3.54 ± 1.66 vs. post 3.63 ± 1.65 pg/mL, p = 0.70, signed-rank test). For VEGF in plasma, there was no difference either between pre (17.45 ± 13.75 pg/mL) and post intravitreal conbercept (16.65 ± 15.86 pg/mL).

Systemic diseases and conbercept-induced parameters change. The changes of blood coagulation parameters and vasotonic regulators (NO and ET-1) were assessed over systemic disease types in regression analyses while adjusting for age and gender. No significant association was found between the parameter changes and types of systemic disease.

Discussion

Systemic safety of intravitreal anti-VEGF is still a debate depending on the viewpoints^{33,34}. However, there are hard evidences that free VEGF levels in plasma were decreased even 4 weeks after intravitreal bevacizumab, ranibizumab, and aflibercept⁷. Currently the mechanism for developing adverse events such as stroke or bleeding

is not clear. We hypothesize that the causes may be multifaceted including specific drug related blood chemistry changes and patients' health conditions. A few studies have looked into the blood coagulation parameters following intravitreal injection of bevacizumab¹⁴ or aflibercept^{9,10} or ranibizumab¹². In contrast, so far there is no similar report following intravitreal conbercept. The current study revealed that blood coagulation parameters moved towards longer time to clot or less clotting after intravitreal conbercept. APPT was extended by 0.58 s which is statistically significant. Similarly, PT was also extended by 0.09 s with a p value of 0.0475 (Sign test) (0.08 for two tails test or 0.04 for one tail test if use paired t-test). Though the changes of fibrinogen from pre intravitreal conbercept was not statistically significant, the direction of the change was supportive to the observed increase of APPT and PT. Current findings are from a large sample (n = 95) of ophthalmic clinic patients derived from a real-world practice. In contrary to the reports after intravitreal bevacizumab (n = 60) or affibercept (n = 34) which both led to decreased PT¹⁴ and APPT⁹. Increased blood clotting would be logical to interpret the observed adverse event such as stroke; however, nonocular hemorrhagic events in patients treated with intravitreal ranibizumab was reported to be significantly more than in control trials⁶. In addition to pre health conditions of patients sampled, specific anti-VEGF agent may also contribute to the observed differences from these studies. For example, several well-designed studies have demonstrated that drop of plasma VEGF after intravitreal anti-VEGFs were much greater for bevacizumab then for aflibercept and the least for ranibizumab due to possible larger molecular size with longer plasma half-life^{18,35}. In effect, how these anti-VEGF agents affect the systemic vascular system and cause possible collateral adverse events may be much more complicated than we are thinking of. The process may be a multifaceted, including patients' predisposition, specific binding capacity of these agents to host endothelial cells and possible resultant inflammation³⁶, as well as acute vascular tonicity change and blood pressure flare-ups via changes of blood vessel vasotonic regulation³⁷. Bevacizumab, ranibizumab and aflibercept came into clinical practice earlier and better studied for their systemic adverse events. For conbercept, there is very little information available about its systemic adverse events following intravitreal injection.

To better understand the mechanism for systemic vascular change after intravitreal conbercept, we quantitated levels of NO and ET-1, two key vasoactive factors, in plasma before and after intravitreal injection. Hypertension is a well-known risk for cardiac and cerebral stroke. We hypothesize that conbercept leaked to systemic circulation from the eye may cause decreased NO and increased ET-1 in plasma which may contribute to elevation of blood pressure. Systemically used anti-VEGF agents have shown decreased NO²⁹ and increased ET-1²⁷ along with hypertension²⁵. ET-1 increase in plasma has also been reported in bevacizumab-treated retinopathy of prematurity patients³⁸. Current study did not reveal the significant mean blood pressures elevation or significant change of plasma NO or ET-1 from pre intravitreal conbercept though two patients reported brief elevation of blood pressures. Brief elevation of blood pressure is hard to capture but can act as a trigger for adverse vascular events. It is possible that intravitreal conbercept-induced plasma changes of NO and ET-1 was transient and outside of our blood sampling time frame. In this regard, more blood sampling time points would be preferable if the research ethic is met and with patient consent.

Structurally, conbercept is more similar to aflibercept than to ranibizumab because both are fusion protein of human VEGF receptors with IgG-Fc component. A most recent prospective interventional study did reveal similar findings to the current study that significant prolongation of thrombin time and strong trend of increased APTT two to three days following intravitreal aflibercept³⁶. In the current study, increased PT and APTT were still detected 4 weeks after the initial intravitreal injection of conbercept. Considering low incidence of the systemic adverse event in real world practice, meta-analysis may offer more dependable information. A most recent meta-analysis from JAMA Ophthalmology revealed that administration of anti-VEGF agents increased the risk of non-ocular hemorrhage in AMD patients (OR = 1.46, 95% CI 1.01–2.10); as well as increased risk of death in patients with diabetic retinopathy (OR = 1.80, 95% CI 1.03–3.16)³⁹.

In summary, current study revealed increased blood coagulation time even a month after intravitreal conbercept, which was not reported in literature. This finding needs to be validated by more similar studies. The observed changes may or may not contribute to systemic adverse events because these parameters are still in the normal range; however, patients receiving intravitreal conbercept should be observed for bleeding or encouraged to report their own observations such as easy bruisedness or bleeding elsewhere. Further studies are needed to address when the blood coagulation parameters would return to baseline following a single intravitreal injection or how much further changes of the parameters would be if multiple intravitreal injections were performed. No empirical blood pressure elevations or vasoactive factors were detected by the current study; however, blood pressure elevation and vasoactive NO and ET-1 changes at earlier time point following intravitreal conbercept cannot be ruled out.

Received: 29 August 2021; Accepted: 24 November 2021 Published online: 13 December 2021

References

- Comparison of Age-related Macular Degeneration Treatments Trials Research, G. Five-year outcomes with anti-vascular endothelial growth factor treatment of neovascular age-related macular degeneration: the comparison of age-related macular degeneration treatments trials. *Ophthalmology* 123, 1751–1761. https://doi.org/10.1016/j.ophtha.2016.03.045 (2016).
- Cai, S. & Bressler, N. M. Aflibercept, bevacizumab or ranibizumab for diabetic macular oedema: recent clinically relevant findings from DRCR.net Protocol T. Curr. Opin. Ophthalmol. 28, 636–643. https://doi.org/10.1097/ICU.00000000000424 (2017).
- Sangroongruangsri, S., Ratanapakorn, T., Wu, O., Anothaisintawee, T. & Chaikledkaew, U. Comparative efficacy of bevacizumab, ranibizumab, and aflibercept for treatment of macular edema secondary to retinal vein occlusion: a systematic review and network meta-analysis. *Expert Rev. Clin. Pharmacol.* 11, 903–916. https://doi.org/10.1080/17512433.2018.1507735 (2018).
- Berg, K., Pedersen, T. R., Sandvik, L. & Bragadottir, R. Comparison of ranibizumab and bevacizumab for neovascular age-related macular degeneration according to LUCAS treat-and-extend protocol. *Ophthalmology* 122, 146–152. https://doi.org/10.1016/j. ophtha.2014.07.041 (2015).

- Curtis, L. H., Hammill, B. G., Schulman, K. A. & Cousins, S. W. Risks of mortality, myocardial infarction, bleeding, and stroke associated with therapies for age-related macular degeneration. *Arch. Ophthalmol.* 128, 1273–1279. https://doi.org/10.1001/archo phthalmol.2010.223 (2010).
- Thulliez, M. *et al.* Cardiovascular events and bleeding risk associated with intravitreal antivascular endothelial growth factor monoclonal antibodies: systematic review and meta-analysis. *JAMA Ophthalmol.* 132, 1317–1326. https://doi.org/10.1001/jamao phthalmol.2014.2333 (2014).
- Jampol, L. M. et al. Plasma vascular endothelial growth factor concentrations after intravitreous anti-vascular endothelial growth factor therapy for diabetic macular edema. Ophthalmology 125, 1054–1063. https://doi.org/10.1016/j.ophtha.2018.01.019 (2018).
- 8. Zehetner, C. *et al.* Systemic levels of vascular endothelial growth factor before and after intravitreal injection of aflibercept or ranibizumab in patients with age-related macular degeneration: a randomised, prospective trial. *Acta Ophthalmol.* **93**, e154-159. https://doi.org/10.1111/aos.12604 (2015).
- Altinkaynak, H., Kars, M. E., Kurkcuoglu, P. Z. & Ugurlu, N. Blood coagulation parameters after intravitreal injection of aflibercept in patients with neovascular age-related macular degeneration. *Int. Ophthalmol.* 38, 2397–2402. https://doi.org/10.1007/s10792-017-0741-x (2018).
- Georgakopoulos, C. D. et al. Effect of intravitreal injection of aflibercept on blood coagulation parameters in patients with agerelated macular degeneration. Ther. Adv. Ophthalmol. 12, 2515841420903929. https://doi.org/10.1177/2515841420903929 (2020).
- Sobolewska, B. *et al.* Influence of aflibercept on platelet activation profile. *Exp. Eye Res.* 175, 166–172. https://doi.org/10.1016/j. exer.2018.06.009 (2018).
 Vi Charles Construction of the state of the state
- Yi, Z., Chen, C., Su, Y., Li, L. & Zhou, Y. Changes in clotting time, plasma fibrinogen levels, and blood viscosity after administration of ranibizumab for treatment of choroidal neovascularization. *Curr. Eye Res.* 40, 1166–1171. https://doi.org/10.3109/02713 683.2014.990638 (2015).
- Jee, D., Zako, M. & La, T. Y. Serum D-dimer levels to evaluate the risk for arterial thromboembolism after intravitreal injection of bevacizumab and ranibizumab. J. Ocul. Pharmacol. Ther. 31, 32–36. https://doi.org/10.1089/jop.2013.0234 (2015).
- 14. Qian, J. & Jiang, Y. R. Decreased prothrombin time after intravitreal bevacizumab in the early period in patients with proliferative diabetic retinopathy. *Acta Ophthalmol.* **89**, e332-335. https://doi.org/10.1111/j.1755-3768.2011.02151.x (2011).
- de Oliveira Dias, J. R., de Andrade, G. C., Novais, E. A., Farah, M. E. & Rodrigues, E. B. Fusion proteins for treatment of retinal diseases: aflibercept, ziv-aflibercept, and conbercept. *Int. J. Retina Vitreous* 2, 3. https://doi.org/10.1186/s40942-016-0026-y (2016).
- Liu, K. *et al.* Conbercept for treatment of neovascular age-related macular degeneration: results of the randomized phase 3 PHOE-NIX study. *Am. J. Ophthalmol.* 197, 156–167. https://doi.org/10.1016/j.ajo.2018.08.026 (2019).
- Li, F. et al. One-year outcome of conbercept therapy for diabetic macular edema. Curr. Eye Res. 43, 218–223. https://doi.org/10. 1080/02713683.2017.1379542 (2018).
- Papadopoulos, N. *et al.* Binding and neutralization of vascular endothelial growth factor (VEGF) and related ligands by VEGF Trap, ranibizumab and bevacizumab. *Angiogenesis* 15, 171–185. https://doi.org/10.1007/s10456-011-9249-6 (2012).
- Sun, Z. et al. Efficacy and safety of intravitreal conbercept injections in macular edema secondary to retinal vein occlusion. Retina 37, 1723–1730. https://doi.org/10.1097/IAE.00000000001404 (2017).
- Lankhorst, S., Kappers, M. H., van Esch, J. H., Danser, A. H. & van den Meiracker, A. H. Hypertension during vascular endothelial growth factor inhibition: focus on nitric oxide, endothelin-1, and oxidative stress. *Antioxid. Redox Signal* 20, 135–145. https://doi. org/10.1089/ars.2013.5244 (2014).
- Touyz, R. M., Lang, N. N., Herrmann, J., van den Meiracker, A. H. & Danser, A. H. J. Recent advances in hypertension and cardiovascular toxicities with vascular endothelial growth factor inhibition. *Hypertension* 70, 220–226. https://doi.org/10.1161/HYPER TENSIONAHA.117.08856 (2017).
- Li, M. & Kroetz, D. L. Bevacizumab-induced hypertension: Clinical presentation and molecular understanding. *Pharmacol. Ther.* 182, 152–160. https://doi.org/10.1016/j.pharmthera.2017.08.012 (2018).
- Pandey, A. K. et al. Mechanisms of VEGF (vascular endothelial growth factor) inhibitor-associated hypertension and vascular disease. Hypertension 71, e1–e8. https://doi.org/10.1161/HYPERTENSIONAHA.117.10271 (2018).
- Versmissen, J., Mirabito Colafella, K. M., Koolen, S. L. W. & Danser, A. H. J. Vascular cardio-oncology: vascular endothelial growth factor inhibitors and hypertension. *Cardiovasc. Res.* 115, 904–914. https://doi.org/10.1093/cvr/cvz022 (2019).
- de Jesus-Gonzalez, N. et al. Regorafenib induces rapid and reversible changes in plasma nitric oxide and endothelin-1. Am. J. Hypertens. 25, 1118–1123. https://doi.org/10.1038/ajh.2012.97 (2012).
- Ueta, T., Yanagi, Y., Tamaki, Y. & Yamaguchi, T. Cerebrovascular accidents in ranibizumab. *Ophthalmology* 116, 362. https://doi. org/10.1016/j.ophtha.2008.09.046 (2009).
- Kappers, M. H. et al. Hypertension induced by the tyrosine kinase inhibitor sunitinib is associated with increased circulating endothelin-1 levels. Hypertension 56, 675–681. https://doi.org/10.1161/HYPERTENSIONAHA.109.149690 (2010).
- Dinc, E., Yildirim, O., Ayaz, L., Ozcan, T. & Yilmaz, S. N. Effects of intravitreal injection of bevacizumab on nitric oxide levels. *Eye* (*Lond.*) 29, 436–442. https://doi.org/10.1038/eye.2014.297 (2015).
- 29. Tinning, A. R. *et al.* Pazopanib-induced hypertension in patients with renal cell carcinoma is associated with low urine excretion of no metabolites. *Hypertension* **71**, 473–480. https://doi.org/10.1161/HYPERTENSIONAHA.117.10225 (2018).
- Nadar, S., Blann, A. D. & Lip, G. Y. Endothelial dysfunction: methods of assessment and application to hypertension. *Curr. Pharm. Des.* 10, 3591–3605. https://doi.org/10.2174/1381612043382765 (2004).
- Hess, K. The vulnerable blood. Coagulation and clot structure in diabetes mellitus. *Hamostaseologie* 35, 25–33. https://doi.org/10. 5482/HAMO-14-09-0039 (2015).
- 32. Williamson, T. H., Rumley, A. & Lowe, G. D. Blood viscosity, coagulation, and activated protein C resistance in central retinal vein occlusion: a population controlled study. *Br. J. Ophthalmol.* **80**, 203–208. https://doi.org/10.1136/bjo.80.3.203 (1996).
- Thulliez, M., Angoulvant, D., Pisella, P. J. & Bejan-Angoulvant, T. Overview of systematic reviews and meta-analyses on systemic adverse events associated with intravitreal anti-vascular endothelial growth factor medication use. *Jama Ophthalmol.* 136, 557–566. https://doi.org/10.1001/jamaophthalmol.2018.0002 (2018).
- Avery, R. L. & Gordon, G. M. Systemic safety of prolonged monthly anti-vascular endothelial growth factor therapy for diabetic macular edema a systematic review and meta-analysis. *Jama Ophthalmol.* 134, 21–29. https://doi.org/10.1001/jamaophthalmol. 2015.4070 (2016).
- 35. Zehetner, C., Kirchmair, R., Huber, S., Kralinger, M. T. & Kieselbach, G. F. Plasma levels of vascular endothelial growth factor before and after intravitreal injection of bevacizumab, ranibizumab and pegaptanib in patients with age-related macular degeneration, and in patients with diabetic macular oedema. *Br. J. Ophthalmol.* 97, 454–459. https://doi.org/10.1136/bjophthalmol-2012-302451 (2013).
- 36. Wicinski, M. et al. Evaluation of blood coagulation parameters and ADMA, NO, IL-6, and IL-18 serum levels in patients with neovascular AMD before, during, and after the initial loading phase of intravitreal aflibercept. Life (Basel) https://doi.org/10.3390/ life11050441 (2021).
- 37. Yoshimoto, M., Takeda, N., Yoshimoto, T. & Matsumoto, S. Hypertensive cerebral hemorrhage with undetectable plasma vascular endothelial growth factor levels in a patient receiving intravitreal injection of aflibercept for bilateral diabetic macular edema: a case report. J. Med. Case Rep. 15, 403. https://doi.org/10.1186/s13256-021-02983-3 (2021).
- Kong, L., Demny, A. B., Sajjad, A., Bhatt, A. R. & Devaraj, S. Assessment of plasma cytokine profile changes in bevacizumab-treated retinopathy of prematurity infants. *Invest. Ophthalmol. Vis. Sci.* 57, 1649–1654. https://doi.org/10.1167/iovs.15-18528 (2016).

39. Ngo Ntjam, N. *et al.* Cardiovascular adverse events with intravitreal anti-vascular endothelial growth factor drugs: a systematic review and meta-analysis of randomized clinical trials. *JAMA Ophthalmol.* https://doi.org/10.1001/jamaophthalmol.2021.0640 (2021).

Author contributions

Concept and design: Q.-Y.Y., L.-S.C.Y. Data acquisition: Q.-Y.Y., L.-S.C., Y.S., Y.-H.L., Y.-Y.W., J.Y., Y.J. Drafting of the manuscript: Y.S., Q.-Y.Y., L.-S.C., Y.-H.L., Y.-Y.W., J.Y., Y.J. Data analysis and interpretation: L.C. Critical revision of the manuscript: L.C. Funding: Q.-Y.Y., L.-S.C.

Funding

This study was funded by the Natural Science Foundation of Ningbo City (2019A610351), Zhejiang Provincial Medicine and Health Science and Technology Project (2019KY633), Ningbo Yinzhou District Science and Technology Plan Project ([2018] No. 108), Ningbo Yinzhou District Science and Technology Plan Project (2021AS0031).

Competing interests

The authors declare no competing interests.

Additional information

Correspondence and requests for materials should be addressed to L.C.

Reprints and permissions information is available at www.nature.com/reprints.

Publisher's note Springer Nature remains neutral with regard to jurisdictional claims in published maps and institutional affiliations.

Open Access This article is licensed under a Creative Commons Attribution 4.0 International License, which permits use, sharing, adaptation, distribution and reproduction in any medium or format, as long as you give appropriate credit to the original author(s) and the source, provide a link to the Creative Commons licence, and indicate if changes were made. The images or other third party material in this article are included in the article's Creative Commons licence, unless indicated otherwise in a credit line to the material. If material is not included in the article's Creative Commons licence and your intended use is not permitted by statutory regulation or exceeds the permitted use, you will need to obtain permission directly from the copyright holder. To view a copy of this licence, visit http://creativecommons.org/licenses/by/4.0/.

© The Author(s) 2021