

Received: 28 September 2016 Accepted: 16 May 2017 Published online: 20 June 2017

OPEN Force-induced increased osteogenesis enables accelerated orthodontic tooth movement in ovariectomized rats

Qinggang Dai^{1,2}, Siru Zhou¹, Peng Zhang^{1,3}, Xuhui Ma⁴, Nayong Ha¹, Xiao Yang¹, Zhifeng Yu⁵, Bing Fang¹ & Lingyong Jiang¹

As the number of elderly orthodontic patients increases, the impact of postmenopausal osteoporosis on orthodontic tooth movement (OTM) has attracted a great deal of attention because OTM relies on alveolar bone remodeling. The question of whether OTM causes subsequent alveolar bone loss and is harmful to alveolar bone health under osteoporotic conditions remains to be answered. The present study aimed to clarify the influences of OTM on alveolar bone in osteoporotic rats. OTM was accelerated in ovariectomized (OVX) rats as a result of increased bone resorption in the pressure area. At the same time, anabolic bone formation was promoted in the tension area during OTM in OVX rats. Micro-CT analysis of alveolar bone revealed a decrease in BMD, BV/TV and Tb.Th. in the OTM group compared with that in non-OTM rats on day 21 of OTM, suggesting that OTM caused alveolar bone loss in OVX rats during OTM. However, the OTM-induced bone loss could be recovered 3 months after OTM in OVX rats. Thus, our findings suggest that increased osteogenesis may compensate for the increased bone resorption during and after OTM and enable effective accelerated OTM in OVX rats.

With increased life-span, there is a concomitant increase in the number of elderly patients needing to undergo orthodontic treatment in preparation for prosthodontic treatment or to prevent periodontal diseases^{1, 2}. Because of the high incidence of osteoporosis in these aged patients, the effect of osteoporosis on orthodontic tooth movement (OTM) is receiving more attention³⁻⁵. Osteoporosis is characterized by low bone mass and a reduction in bone trabecular number^{6,7}. Postmenopausal osteoporosis is an ovarian estrogen-deficiency condition which causes excessive bone remodeling, "increasing bone resorption disproportionately more than bone formation"8. Ovariectomized (OVX) rodents, an animal model widely used to imitate postmenopausal osteoporosis^{7,9-11}, display loss of bone mass and increased bone turnover in the alveolar bone^{12, 13}. OTM is a process that relies on alveolar bone remodeling in the pressure area and bone resorption and formation in the tension area. Hence, it is reasonable to believe that postmenopausal osteoporosis will affect tooth movement 14-16.

It has been reported that estrogen deficiency accelerates OTM in OVX rats^{2, 5, 17–20}. Arslan et al. observed an increase in the number of osteoclasts in the periodontal tissue during accelerated OTM in OVX rats¹⁷. Tan et al. suggested that the increased rate of OTM in OVX rats was related to differential expression of OPG and RANKL, which are the key factors regulating osteoclast differentiation 18. Thus, it seems that increased bone resorption caused by estrogen deficiency is the main cause of accelerated OTM in OVX rats. However, it is not clear whether estrogen deficiency results in loss of bone mass and damage to alveolar bone during OTM, which is the key factor

¹Center of Craniofacial Orthodontics, Department of Oral and Cranio-maxillofacial Surgery, Ninth People's Hospital, Shanghai Jiaotong University School of Medicine, Shanghai Key Laboratory of Stomatology, Shanghai, China. ²Department of Pediatric Dentistry, Ninth People's Hospital, Shanghai Jiaotong University School of Medicine, Shanghai Key Laboratory of Stomatology, Shanghai, China. ³The 2nd dental center, Ninth People's Hospital, Shanghai Jiaotong University School of Medicine, Shanghai, China. ⁴Department of Oral and Maxillofacial-Head and Neck Oncology, Ninth People's Hospital, Shanghai Jiaotong University School of Medicine, Shanghai Key Laboratory of Stomatology, Shanghai, China. ⁵Shanghai Key Laboratory of Orthopedic Implants, Department of Orthopedic Surgery, Shanghai Ninth People's Hospital, Shanghai Jiaotong University School of Medicine, Shanghai, China. Qinggang Dai and Siru Zhou contributed equally to this work. Correspondence and requests for materials should be addressed to B.F. (email: fangbing@sjtu.edu.cn) or L.J. (email: jly117@sina.com)

in the safe application of OTM. In the present study, we aimed to clarify the influences of OTM on alveolar bone in osteoporotic rats by analyzing the physical and metabolic changes of alveolar bone during and after OTM in OVX rats.

Materials and Methods

Animals. Ninety-six 6-week-old non-pregnant female Sprague-Dawley rats (approximate weight 180–200 g) were utilized in the present study. All rats were housed under standard conditions: room temperature 24 ± 2 °C, humidity 50–55%, standardized laboratory pellet food and water available *ad libitum*. The experimental procedures (Appendix Fig. 1A) were approved by the ethics committee of Shanghai Ninth People's Hospital, Shanghai Jiao Tong University School of Medicine.

Ovariectomy. Fifty-four rats were randomly selected for bilateral ovariectomy, and the other forty-two rats were subjected to sham-ovariectomy (Sham). The surgical procedures were performed according to the FDA guidelines (Appendix Fig. 1B)²¹. All rats were housed under the afore-mentioned conditions for 3 months²².

Orthodontic tooth movement. Three months after surgery, OTM was performed following the method described in previous studies^{23,24}. Generally, the maxillary left molars were moved mesially by closed-coil springs (3 M Unitek, Monrovia, CA, USA) ligatured by a 0.2 mm steel ligature between the maxillary first molar and the incisors, which could generate force of a magnitude of 50 g (Appendix Fig. 1F). To enhance the attachment of the ligature to the incisors, 0.5-mm grooves were drilled at the tooth cervix of the incisors and self-curing resin was used. Six rats in each group were euthanized by overdose of chloral hydrate at the appropriate time points (day 0, 1, 3, 7, 15 and 21), and the samples were used for histological study. The amount of tooth movement was defined as the distance between the most mesial point of the maxillary second molar and the most distal point of the first molar measured by an electronic caliper. Each distance was measured twice by the same observer, and the mean was used.

The uteri and femora from rats sacrificed on day 0 were used for hematoxylin & eosin (H-E) staining to confirm OVX status and for dual energy X-ray absorptiometry (DXA) scanning to determine bone mineral density (BMD).

Histology and immunohistochemistry. Histological examination was performed as prescribed^{25, 26}. Briefly, after sacrifice of the animals, maxillae were fixed with 4% paraformaldehyde for 48 hours. Samples were decalcified with 10% EDTA for 8 weeks, then embedded in paraffin. Consecutive 4-μm sections were obtained from the sagittal direction, and the sections containing the disto-palatal roots were selected. Osteoclasts were detected as wine-red multinuclear cells in sections after tartrate-resistant acid phosphatase (TRAP) staining, which was performed using an acid phosphatase leukocyte kit (Sigma, St Louis, MO, USA)¹.

Immunohistochemical staining was performed according to a previously-published method 27 . Briefly, the samples were deparaffinized and rehydrated, then incubated in 0.2% proteinase K for 20 min at 37 °C for antigen retrieval. Next, 3% $\rm H_2O_2$ was used to block endogenous peroxidase activity. Sections were incubated with mouse monoclonal IgG-anti runt-related transcription factor 2 (Runx2, dilution 1:200, Abcam, Cambridge, MA, USA) and osteocalcin (Ocn, dilution 1:200, Abcam) overnight at 4 °C, followed by horseradish peroxidase-conjugated secondary antibody (DAKO, Glostrup, Denmark). Samples were stained with DAB substrate (DAKO) and counterstained with hematoxylin.

The distal coronal one-third area of the disto-palatal root was selected as the tension area, while the pressure area was the mesial coronal one-third area (Appendix Fig. 1G). All histological sections were observed using a light microscope and a digital camera (Carl Zeiss, Oberkochen, Germany). All histological measurements were performed with Image-Pro Plus 6.0 (Media Cybernetics, Bethesda, MD, USA). Osteoclasts (identified by TRAP-positive staining) were counted in the pressure area, while the numbers of Runx2- and osteocalcin-positive cells were counted in the tension area.

Sequential fluorochrome labeling and histomorphometric analysis. Twelve rats (six sham and six OVX) received intraperitoneal injection of 20 mg/kg BW calcein (CA; Sigma) on day 5, and 25 mg/kg BW alizarin red (AL; Sigma) on day $19^{28,29}$. These rats were sacrificed on day 21 and the maxillae were dehydrated and embedded in polymethylmethacrylate. Samples were cut into $200\,\mu\text{m}$ -thick sections along the occlusion plane with a microtome (Leica, Wetzlar, Germany). The sections of the coronal one-third were polished to a thickness of $100\,\mu\text{m}$ and used to observe fluorescent labeling with a confocal laser scanning microscope (Leica). The excitation/emission wavelengths of the chelating fluorochromes used were $488/500-550\,\text{nm}$ for CA (green) and 543/580-670 for AL (red)^{28,29}. Both mineral apposition rate (MAR) and bone formation rate (BFR/BS) were measured following a previously-described method³⁰.

Micro-CT analysis of alveolar bone. To study the microarchitectural changes in alveolar bone during OTM in OVX rats, 12 OVX rats were subjected to micro-CT scanning. Six rats were sacrificed on the 21^{st} day of OTM. The tooth movement devices of the other six rats were removed on the same day and they were sacrificed 3 months after OTM. All maxillae were scanned with a micro-CT scanner (Scanco, Switzerland) with a voxel size of $18\,\mu\text{m}$. BMD; bone volume fraction (BV/TV); trabecular thickness (Tb.Th.); trabecular number (Tb.N.); and trabecular separation (Tb.Sp.) of alveolar bone were analyzed at the inter-radicular region of the maxillary first molar following a previously-described method 13.

Statistical analysis. All data are presented as mean \pm SD. All statistical analyses were carried out by one-way analysis of variance with SPSS, version 16.0 (SPSS Inc., Chicago, IL, USA), and values of P < 0.05 were considered to indicate a significant difference.

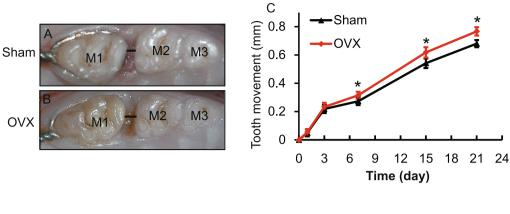

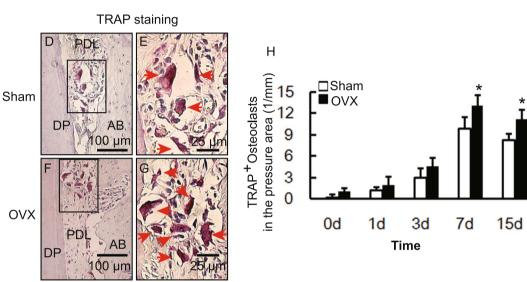

Figure 1. Ovariectomy increased OTM and bone resorption during OTM in OVX rats. (**A,B**) Representative images of tooth movement on day 21 of OTM in Sham and OVX rats. M1, the left maxillary first molar; M2, the left maxillary second molar; M3 the left maxillary third molar; the distance of OTM is indicated by a black line. (**C**) Effect of ovariectomy on the rate of OTM. Data represent means \pm S.D. *P<0.05, n = 6. (**D**-**G**) Representative images of TRAP staining in the pressure area on day 7 of OTM in Sham and OVX rats. E and G are high-magnification images of the squares in D and F respectively. AB, alveolar bone; DP, disto-palatal root; PDL, periodontal ligament; P, pressure area; T, tension area. (**H**) TRAP-positive osteoclasts in the pressure area during OTM in Sham and OVX rats. Data represent means \pm S.D. *P<0.05, n = 6.

Results

Ovariectomy results in accelerated tooth movement with increased bone resorption in rats. To study the effect of osteoporosis on OTM, we constructed a rat model of osteoporosis by performing ovariectomy following the FDA's guidelines. The success of our osteoporosis model was confirmed by atrophy of the uteri (Fig. 1C,E) and decreased BMD of the femora (Appendix Fig. 1D) 3 months after surgery in OVX rats.

Next, we performed OTM of the left maxillary molar with a widely-used model in both Sham and OVX rats. We found that both Sham and OVX rats exhibited similar tooth movement in the first 7 days (Fig. 1C). There was a phase of rapid tooth movement during the first 3 days, followed by decreased tooth movement from days 3 to 7. A linear phase of tooth movement was detected after day 7. However, tooth movement in OVX rats was increased after day 7 when compared with the corresponding Sham group (Fig. 1A–C).

Osteoclast activity (bone resorption) in the pressure area is critical to the tooth movement rate. In the present tipping model of maxillary first molar movement, the mesial coronal one-third area of the disto-palatal root was considered as the pressure area and the tension area was the distal coronal one-third area (Appendix Fig. 1F,G)¹⁸. To test our hypothesis that the increased OTM in OVX rats results from increased bone resorption, we determined the activity of osteoclasts in the pressure area by TRAP staining. TRAP activity increased after the application of orthodontic force in both OVX and Sham groups (Fig. 1D–G). Furthermore, the number of TRAP-positive osteoclasts was increased in comparison with the Sham group in OVX rats on days 7 and 15 (Fig. 1D–H). These results indicated that ovariectomy promoted catabolic bone resorption during the linear phase of OTM, which might result in accelerated OTM in OVX rats.

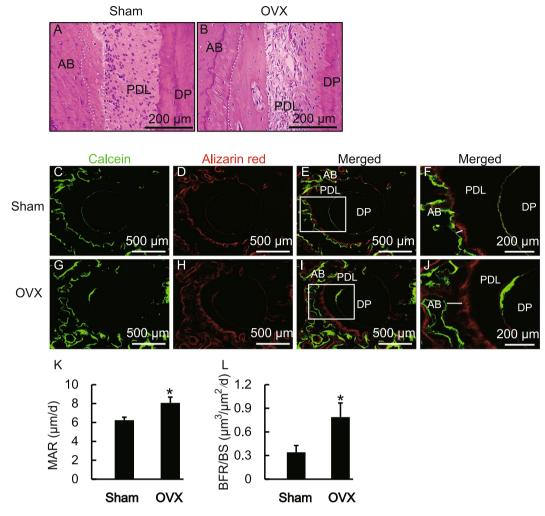

Figure 2. Ovariectomy-induced promotion of bone formation in the tension area during OTM in OVX rats. (A,B) H–E staining of the tension area on day 21 in Sham and OVX rats. The white dotted line indicates newlyformed bone. (C–J) Effects of OVX on bone formation rate during OTM. F and J show high magnification images of the squares in E and I respectively. The white line indicates newly-formed bone. (K,L) OVX increased the mineral apposition rate (MAR) and bone formation rate (BFR/BS) in the tension area during OTM in OVX rats. Data represent means \pm S.D. *P < 0.05, n = 6.

Ovariectomy induces increased osteogenesis during OTM in rats. Ovariectomy increased bone resorption during accelerated OTM in OVX rats, which may result in loss of alveolar bone mass and reduce the safety of OTM. Thus, we asked if osteogenesis would be enhanced and compensate for alveolar bone loss caused by the increased bone resorption during OTM in OVX rats. To test this, we analyzed the amount of newly-formed bone in the tension area on day 21 by H-E staining. As shown in Fig. 2A,B, new bone was deposited along the alveolar bone edge in the tension area in both OVX and Sham rats. Interestingly, there was more newly-deposited bone in the OVX rats in comparison with the Sham rats, which suggested that ovariectomy promoted osteogenesis during OTM.

To further determine the effect of estrogen-deficiency on anabolic metabolism during OTM in OVX rats, we used fluorescent labeling of CA (green) and AL (red) to analyze the area of bone formation. As shown in Appendix Fig. 2, in the non-OTM group of both Sham and OVX rats, a weak but evenly-distributed fluorescent signal was visible along the alveolar bone around the disto-palatal root. However, in the OTM group, the fluorescent labeling on the distal side of the disto-palatal root (tension area) was dramatically strong, while the fluorescent signal on the mesial side (pressure area) was weaker (Fig. 2C–J). These results confirmed that new bone was deposited in the tension area during OTM. We further determined the rate of bone formation in the tension area by histomorphometric analysis. As shown in Fig. 2K,L, both mineral apposition rate and bone formation rate increased in the OVX rats in comparison with those in the Sham group. These results indicate that ovariectomy promotes anabolic bone formation during OTM in OVX rats.

To understand the molecular mechanism underlying the changes in bone formation during OTM in OVX rats, we analyzed bone-forming activity by investigating the presence of osteoblasts. This was carried out by examining the expression level of Runx2 and osteocalcin in the tension area. As shown in Fig. 3, the numbers of both

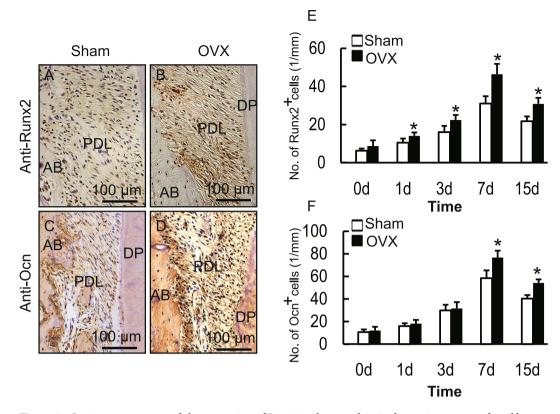

Figure 3. Ovariectomy promoted the expression of Runx2 and osteocalcin in the tension area produced by OTM in OVX rats. (**A–D**) Immunohistochemical staining of Runx2 or osteocalcin (Ocn) in the tension area on day 7 of OTM in Sham and OVX rats. (**E,F**) Number of Runx2- or osteocalcin-positive cells in the tension area during OTM. Data represent means \pm S.D. *P<0.05, n = 6.

Runx2- and osteocalcin-positive cells increased in the OVX rats in comparison with those in the Sham group, which indicated that both immature and mature osteoblasts increased in OVX rats.

Alveolar bone recovery after OTM in OVX rats. Our aforementioned data demonstrate that ovariectomy promoted both catabolic and anabolic metabolism during OTM in OVX rats; however, whether the elevated bone formation can compensate for the increased bone resorption and thus prevent bone loss during OTM remains ambiguous. To clarify this, we analyzed the alveolar bone mass and microarchitectural changes in OTM and Non-OTM groups on day 21 of OTM in the OVX rats by micro-CT. The alveolar bone of the right maxillary first molar was considered as the control group of OTM (Non-OTM). Three-dimensional reconstruction showed a porous structure with fewer bone trabeculae in the alveolar bone of the OTM group on day 21 of OTM when compared with the non-OTM group (Fig. 4A,B,E,F). Microstructure parameter analysis showed decreases of 15%, 16%, and 24%, respectively, in BMD, BV/TV and Tb.Th. in the OTM group compared with the Non-OTM group in OVX rats (Fig. 4I,J,L). There was no difference in Tb.N. or Tb.Sp. between the OTM group and the Non-OTM group on day 21 of OTM (Fig. 4K,M). These results suggested that there was a moderate alveolar bone loss during OTM in OVX rats.

Bone remodeling is a dynamic cycle of bone formation, mineralization, and bone resorption. Although there was a loss of alveolar bone during OTM in OVX rats, whether the alveolar bone loss could be recovered after OTM is more important for the safety of OTM under osteoporotic conditions. To explore this, we removed the OTM devices on day 21 of OTM in OVX rats and analyzed the changes in alveolar bone 3 months later by micro-CT. First, we compared the alveolar bone in the OTM group on day 21 and 3 months after OTM. As shown in Fig. 4B,D,F,H, the alveolar bone in the OTM group at 3 months after OTM showed more compact bone trabeculae in comparison to the bone on day 21 of OTM. BMD, BV/TV and Tb.Th. in the OTM group 3 months after OTM was increased compared to the OTM group on day 21 of OTM (Fig. 4I,J,L), while Tb.N. in the OTM group 3 months after OTM was lower than that on day 21 of OTM. Furthermore, we compared alveolar bone between the OTM and Non-OTM group 3 months after OTM in OVX rats. We found that microstructural parameters of alveolar bone, with the exception of Tb.N., were comparable between the OTM group and Non-OTM group 3 months after OTM in OVX rats. All these data indicated that alveolar bone loss during OTM could be recovered after OTM in OVX rats.

Discussion

OTM occurs through alveolar bone remodeling in response to mechanical stimuli, and predominantly consists of bone formation in the tension area and bone resorption in the pressure area $^{15,\,31}$. It has been demonstrated that a

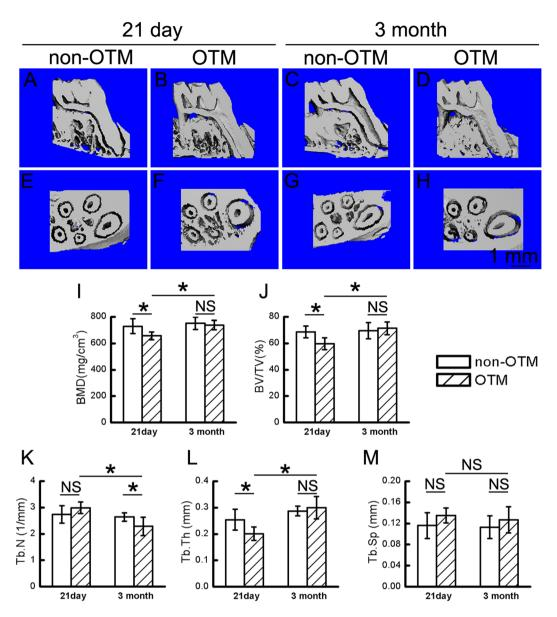

Figure 4. Alveolar bone recovery after OTM in OVX rats. (**A–H**) Three-dimensional reconstruction of alveolar bone in the Non-OTM and OTM groups on day 21 of OTM (21 day) and 3 months after OTM (3 month) in OVX rats. (**I–M**) Analysis of microstructural parameters of alveolar bone during and after OTM in OVX rats. BMD, bone mineral density; BV/TV, bone volume fraction; Tb.Th., trabecular thickness; Tb.N., trabecular number; Tb.Sp., trabecular separation. Data represent means \pm S.D. *P<0.05, NS P<0.05, n=6.

combination of systemic hormones and local factors can affect tooth movement ^{32, 33}. With the increasing number of elderly orthodontic patients, the influence of osteoporosis on OTM has attracted great attention in both clinical and basic studies ^{3, 4, 34}. The previous studies mostly focused on the influences of osteoporosis on the rate of tooth movement, but the safety of OTM in patients with osteoporosis remains obscure and the underlying mechanism is also unclear. In the present study, OVX rats were used to mimic the remodeling of periodontal tissue during OTM under osteoporotic conditions. We found that the resulting estrogen deficiency promoted alveolar osteogenesis which may facilitate accelerated tooth movement in OVX rats.

Our previous study showed that estrogen deficiency results not only in deterioration of bone microstructure but also in increased bone resorption of alveolar bone¹³, which may cause alteration of bone remodeling during OTM. In our present study, we found that OTM displayed a similar pattern in both Sham and OVX rats, which fitted the 3-phase pattern of tooth movement^{2, 35, 36}. Rapid tooth movement was observed at the beginning, with a high rate of movement during the first 3 days caused by the mechanical deformation of the periodontal tissues, followed by a lag phase from days 3 to 7. The subsequent linear phase from day 7 onward should be accompanied by balanced bone formation and bone resorption. There was no difference in the rate of OTM between Sham and OVX rats in the initial or lag stages of tooth movement, but the OTM rate was increased during the linear

phase in OVX rats, which suggested that estrogen-deficiency accelerates OTM via OVX-induced changes in bone remodeling.

Alveolar remodeling during OTM includes bone resorption (by osteoclasts) in the pressure area and bone formation (by osteoblasts) in the tension area^{18,31}. In our OTM model, the appliance produced a continuous horizontal force along the occlusal plane and induced a tipping movement of the first molar. This tipping movement resulted in tension in the distal coronal one-third area of the disto-palatal root and pressure in the mesial coronal one-third area¹⁸. Osteoclast activity in the pressure area is the main restrictive factor affecting the rate of OTM in the linear phase. We found that bone resorption increased in the pressure area during the linear phase of OTM in OVX rats, indicated by increased TRAP activity. These data indicated that OVX-induced elevated bone resorption resulted in accelerated OTM during the linear phase in OVX rats.

The stability and safety of OTM is based on the balance of catabolic bone resorption and anabolic bone formation. Ovariectomy induced increased bone resorption and accelerated OTM in OVX rats, which may exaggerate the negative balance of bone metabolism caused by estrogen-deficiency and result in consequent alveolar bone loss, unless osteogenesis can also increase and maintain the balance with bone resorption. In our present study, we found that bone formation in the tension area indeed increased in OVX rats, determined by increased MAR, BFR and osteoblast number. These results indicated that bone formation increased during OTM in OVX rats, but whether the promoted alveolar osteogenesis would be able to compensate for the increased bone resorption and maintain the balance of bone metabolism is not clear. To investigate this we analyzed microstructural changes of the alveolar bone after 21 days of OTM in OVX rats.

On the 21st day of OTM in OVX rats, alveolar bone of the OTM group showed a porotic structure compared with the non-OTM group, indicated by decreased BMD, BV/TV and Tb.Th. These results suggested that OTM may cause alveolar bone loss in OVX rats. What should be taken into account is that bone formation and mineralization lag behind bone resorption during bone remodeling, which suggests that whether alveolar can be recovered during the period after OTM is critical for the safety of this procedure. It is of interest that the loss of alveolar bone during OTM in OVX rats was recovered 3 months after OTM, indicated by increased BMD, BV/TV and Tb.Th. of the OTM group 3 months after OTM in comparison with that on day 21 of OTM. These results suggest that although OTM may cause temporary alveolar bone loss during OTM in OVX rats, bone structure would recover after OTM, which may be essential for the safety of OTM in patients with osteoporosis.

In summary, we found that the rate of OTM was increased in OVX rats, which may be related to elevated bone resorption. Simultaneously, OVX-induced promotion of osteogenesis may compensate for the increased bone resorption to some degree during and after OTM and enable the stability and safety of orthodontic treatment under osteoporotic conditions. Our present study provides evidence for the safety of adult orthodontic therapy, even for adults with osteoporosis, although more clinical data will be needed in the future.

References

- 1. Tanaka, M. et al. Effect of Reveromycin A on Experimental Tooth Movement in OPG-/- Mice. Journal of Dental Research (2012).
- 2. Yamashiro, T. & Takano-Yamamoto, T. Influences of ovariectomy on experimental tooth movement in the rat. J Dent Res 80, 1858-1861 (2001)
- 3. Leung, F. Y., Rabie, A. B. & Wong, R. W. Osteoporosis, osteonecrosis, and orthodontics. World J Orthod. 10, 261–271 (2009).
- 4. Xu, Y., Zhao, T., Xu, W. & Ding, Y. Periodontal microstructure change and tooth movement pattern under different force magnitudes in ovariectomized rats: an in-vivo microcomputed tomography study. American journal of orthodontics and dentofacial orthopedics: official publication of the American Association of Orthodontists, its constituent societies, and the American Board of Orthodontics 143, 828–836, doi:10.1016/j.ajodo.2013.01.020 (2013).
- 5. Hashimoto, M. *et al.* The effect of bone morphometric changes on orthodontic tooth movement in an osteoporotic animal model. *The Angle Orthodontist*, Epub ahead of print (2013).
- Kanis, J. A., Melton, L. J., Christiansen, C., Johnston, C. C. & Khaltaev, N. The diagnosis of osteoporosis. *Journal of Bone and Mineral Research* 9, 1137–1141 (1994).
- 7. Liu, W. et al. GDF11 decreases bone mass by stimulating osteoclastogenesis and inhibiting osteoblast differentiation. Nature communications 7, 12794, doi:10.1038/ncomms12794 (2016).
- 8. Dempster, D., Birchman, R., Xu, R., Lindsay, R. & Shen, V. Temporal changes in cancellous bone structure of rats immediately after ovariectomy. *Bone* 16, 157–161 (1995).
- 9. Wronski, T. & Yen, C. F. The ovariectomized rat as an animal model for postmenopausal bone loss. *Cells and Materials* 1, 69–69 (1991).
- 10. Guo, Y. et al. Estrogen Deficiency Leads to Further Bone Loss in the Mandible of CKD Mice. PloS one 11, e0148804, doi:10.1371/journal.pone.0148804 (2016).
- 11. Zhang, S. et al. Effect of estrogen deficiency on the fixation of titanium implants in chronic kidney disease mice. Osteoporosis international: a journal established as result of cooperation between the European Foundation for Osteoporosis and the National Osteoporosis Foundation of the USA 26, 1073–1080, doi:10.1007/s00198-014-2952-6 (2015).
- 12. Tanaka, M., Ejiri, S., Toyooka, E., Kohno, S. & Ozawa, H. Effects of ovariectomy on trabecular structures of rat alveolar bone. *J Periodontal Res* 37, 161–165 (2002).
- 13. Dai, Q. G. et al. Ovariectomy induces osteoporosis in the maxillary alveolar bone: an in vivo micro-CT and histomorphometric analysis in rats. Oral Dis 20, 514–520, doi:10.1111/odi.12166 (2014).
- 14. Zainal Ariffin, S. H., Yamamoto, Z., Zainol Abidin, I. Z., Megat Abdul Wahab, R. & Zainal Ariffin, Z. Cellular and molecular changes in orthodontic tooth movement. *The Scientific World Journal* 11, 1788–1803, doi:10.1100/2011/761768 (2011).
- 15. Meikle, M. C. The tissue, cellular, and molecular regulation of orthodontic tooth movement: 100 years after Carl Sandstedt. *European journal of orthodontics* 28, 221–240, doi:10.1093/ejo/cjl001 (2006).
- Salazar, M. et al. Effect of alendronate sodium on tooth movement in ovariectomized rats. Arch Oral Biol 60, 776–781, doi:10.1016/j. archoralbio.2015.02.003 (2015).
- 17. Arslan, S. G., Arslan, H., Ketani, A. & Hamamci, O. Effects of estrogen deficiency on tooth movement after force application: an experimental study in ovariectomized rats. *Acta odontologica Scandinavica* 65, 319–323, doi:10.1080/00016350701678725 (2007).
- Tan, L. et al. Osteoprotegerin and ligand of receptor activator of nuclear factor kappaB expression in ovariectomized rats during tooth movement. Angle Orthod 79, 292–298, doi:10.2319/031608-150.1 (2009).
- 19. Sirisoontorn, I. et al. Tooth movement and root resorption; the effect of ovariectomy on orthodontic force application in rats. Angle Orthod 81, 570–577, doi:10.2319/101710-607.1 (2011).

- 20. Celebi, A. A., Demirer, S., Catalbas, B. & Arikan, S. Effect of ovarian activity on orthodontic tooth movement and gingival crevicular fluid levels of interleukin-1β and prostaglandin E2 in cats. *The Angle Orthodontist* 83, 70–75 (2012).
- 21. Thompson, D., Simmons, H., Pirie, C. & Ke, H. FDA Guidelines and animal models for osteoporosis. Bone 17, S125-S133 (1995).
- 22. Kalu, D. N. The ovariectomized rat model of postmenopausal bone loss. Bone and mineral 15, 175-191 (1991).
- 23. Sprogar, Š., Vaupotic, T., Cör, A., Drevenšek, M. & Drevenšek, G. The endothelin system mediates bone modeling in the late stage of orthodontic tooth movement in rats. *Bone* 43, 740–747 (2008).
- 24. Ren, Y., Maltha, J. C. & Kuijpers-Jagtman, A. M. Optimum force magnitude for orthodontic tooth movement: a systematic literature review. *The Angle Orthodontist* 73, 86–92 (2003).
- 25. Yuan, Q. et al. Increased osteopontin contributes to inhibition of bone mineralization in FGF23-deficient mice. Journal of bone and mineral research: the official journal of the American Society for Bone and Mineral Research 29, 693–704, doi:10.1002/jbmr.2079
- 26. Yuan, Q. et al. Deletion of PTH rescues skeletal abnormalities and high osteopontin levels in Klotho—/— mice. PLoS genetics 8, e1002726, doi:10.1371/journal.pgen.1002726 (2012).
- 27. Jiang, X. et al. Mandibular repair in rats with premineralized silk scaffolds and BMP-2-modified bMSCs. Biomaterials 30, 4522–4532 (2009).
- 28. Zou, D. et al. Repairing critical-sized calvarial defects with BMSCs modified by a constitutively active form of hypoxia-inducible factor-1alpha and a phosphate cement scaffold. Biomaterials 32, 9707–9718, doi:10.1016/j.biomaterials.2011.09.005 (2011).
- 29. Wang, S. et al. Long-term outcome of cryopreserved bone-derived osteoblasts for bone regeneration in vivo. Biomaterials 32, 4546–4555, doi:10.1016/j.biomaterials.2011.03.014 (2011).
- 30. Parfitt, A. M. et al. Bone histomorphometry: standardization of nomenclature, symbols, and units. Report of the ASBMR Histomorphometry Nomenclature Committee. Journal of bone and mineral research: the official journal of the American Society for Bone and Mineral Research 2, 595–610, doi:10.1002/jbmr.5650020617 (1987).
- 31. Persson, M. A 100th anniversary: Sandstedt's experiments on tissue changes during tooth movement. *Journal of orthodontics* 32, 27–28, doi:10.1179/146531205225020760 (2005).
- 32. Bartzela, T., Türp, J. C., Motschall, E. & Maltha, J. C. Medication effects on the rate of orthodontic tooth movement: a systematic literature review. *American Journal of Orthodontics and Dentofacial Orthopedics* 135, 16–26 (2009).
- 33. Sirisoontorn, I. et al. Orthodontic tooth movement and root resorption in ovariectomized rats treated by systemic administration of zoledronic acid. American journal of orthodontics and dentofacial orthopedics: official publication of the American Association of Orthodontists, its constituent societies, and the American Board of Orthodontics 141, 563–573, doi:10.1016/j.ajodo.2011.11.016 (2012).
- 34. Graham, J. W. Bisphosphonates and orthodontics: Clinical implications. J Clin Orthod 40, 425-428, quiz 419 (2006).
- 35. King, G. J., Keeling, S. D. & Wronski, T. J. Histomorphometric study of alveolar bone turnover in orthodontic tooth movement. *Bone* 12, 401–409 (1991).
- 36. Bridges, T., King, G. & Mohammed, A. The effect of age on tooth movement and mineral density in the alveolar tissues of the rat. *American journal of orthodontics and dentofacial orthopedics: official publication of the American Association of Orthodontists, its constituent societies, and the American Board of Orthodontics* 93, 245–250 (1988).

Acknowledgements

This work was supported in part by grants from the National Natural Science Foundation of China (NSFC) [81371121, 11342005, 30901698, 10972142, 81570950], the "Chen Xing" project from Shanghai Jiaotong University, Shanghai Summit & Plateau Disciplines.

Author Contributions

Q.G. Dai contributed to conception, design, data acquisition, analysis, and interpretation, drafted the manuscript; S.R. Zhou, P. Zhang; X.H. Ma, N.Y. Ha, X. Yang and Z.F. Yu contributed to data acquisition and critically revised the manuscript; B. Fang and L.Y. Jiang contributed to conception, design, data analysis, and interpretation, critically revised the manuscript. All authors gave final approval and agree to be accountable for all aspects of the work.

Additional Information

Supplementary information accompanies this paper at doi:10.1038/s41598-017-04422-0

Competing Interests: The authors declare that they have no competing interests.

Publisher's note: Springer Nature remains neutral with regard to jurisdictional claims in published maps and institutional affiliations.

Open Access This article is licensed under a Creative Commons Attribution 4.0 International License, which permits use, sharing, adaptation, distribution and reproduction in any medium or format, as long as you give appropriate credit to the original author(s) and the source, provide a link to the Creative Commons license, and indicate if changes were made. The images or other third party material in this article are included in the article's Creative Commons license, unless indicated otherwise in a credit line to the material. If material is not included in the article's Creative Commons license and your intended use is not permitted by statutory regulation or exceeds the permitted use, you will need to obtain permission directly from the copyright holder. To view a copy of this license, visit https://creativecommons.org/licenses/by/4.0/.

© The Author(s) 2017