



**CORRECTION**



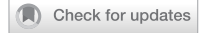

# Correction: Distinguishing swept-source optical coherence tomography findings in active toxoplasmic retinochoroiditis

Imen Ksiao , Sana Khochtali, Mossaab Mefteh, Manel Ben Fredj, Hajer Ben Amor, Nesrine Abroug and Moncef Khairallah

© The Author(s), under exclusive licence to The Royal College of Ophthalmologists 2021

*Eye* (2021) 35:2911; <https://doi.org/10.1038/s41433-021-01692-x>

Correction to: *Eye*

<https://doi.org/10.1038/s41433-021-01491-4>

Due to a processing error the spelling of given name by Manel Ben Fredj was incorrect.

The original article has been corrected.