

# Letters to the editor

Submit your Letters to the Editor via the online submission system: <https://mts-bdj.nature.com/cgi-bin/main.plex>. Priority will be given to letters less than 500 words long. Authors must sign the letter, which may be edited for reasons of space.

## Dental radiography

### The effects of surma application

Sir, incidental findings (IFs) from cone-beam computed tomography (CBCT) are reported frequently. This case brings attention to a unique IF which may have a significant life-impairing, long-term effect.

A 22-year-old male patient, Muslim by religion, underwent a CBCT scan for a suspected zygomatico-maxillary complex (ZMC) fracture. While evaluating the scan, the radiologist noted a well-defined linear radiopacity along the lower soft tissue margin of the left orbit and multiple radiopaque flecks along the upper and lower soft tissue margin of the right orbit (Fig. 1). Perplexed by the appearance of the radiopaque flecks, the radiologist examined the patient clinically. A foreign body was found in the lower left



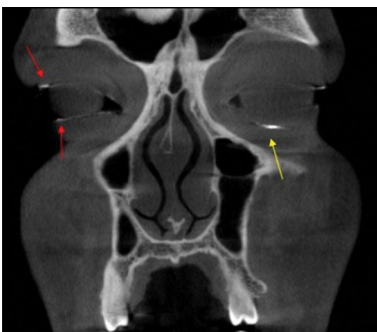

Fig. 1 Radiopaque fleck in the orbit



Fig. 2 Surma powder

palpebral conjunctiva. When the patient was questioned about it, he revealed that he was applying surma to his eyes. He was asked to bring it to the next appointment. On examination, it was found to be a powdered particle (Fig. 2). The particle size was large enough to cause physical irritation to the conjunctiva.

Surma is an ore that is ground to form a powder which is then applied to the eyes. It is of religious significance to the Muslim community where both men and women apply it. It is also applied to children and infants (to ward off 'evil eye'). The problem is that the ore manufacturing is unregulated with the lead content varying from 16–70%.<sup>1</sup> This alarmingly high concentration of lead can cause toxicity.

As a highly poisonous metal, lead has the propensity to affect almost all body parts, most commonly the nervous system. In children, the effects are more pronounced as their internal and external body structures are softer than adults.<sup>2</sup> In children, even low doses of lead can cause neurological symptoms like delayed cognitive development, behavioural problems, and lowered intelligence quotient. A study conducted in Pakistan found an association between high lead levels in the umbilical cord and the maternal use of surma.<sup>1</sup> As per the authors, since most of the surma is not commercially procured, regulating its lead content is not possible. It is therefore advisable to educate the patient about the harmful effects of surma (lead usage) in the long term. In the present case, the radiologist educated the patient about the detrimental effects of lead. However, the patient's religious beliefs were too strong to be shaken.

A. Sharma, Ranchi; V. O. Kasat, Maharashtra;  
A. Upmanyu, New Delhi, India

### References

1. Janjua N Z, Delzell E, Larson R R *et al.* Maternal nutritional status during pregnancy and surma use determine cord lead levels in Karachi, Pakistan. *Environ Res* 2008; **108**: 69–79.

2. Wani A L, Ara A, Usmani J A. Lead toxicity: a review. *Interdiscip Toxicol* 2015; **8**: 55–64.

<https://doi.org/10.1038/s41415-023-6283-x>

## Artificial intelligence

### ChatGPT passes anatomy exam

Sir, given the widespread use of ChatGPT by dentists and the uncertainty of its accuracy in answering dental anatomy questions, we used the free GPT-3.5 version of ChatGPT<sup>1</sup> in answering a fully comprehensive head and neck anatomy test with 75 single-answer multiple-choice questions obtained from *Dental Anatomy Coloring Book*.<sup>2</sup>

We manually inputted multiple-choice questions into the ChatGPT website and obtained answers along with explanations. This process was repeated three times, and the most frequent answer was considered correct. To evaluate accuracy, we compared ChatGPT's answers with the answer key from the *Dental Anatomy Coloring Book*.<sup>2</sup> To successfully pass the exam, a minimum score of 70% was necessary. ChatGPT achieved a passing score, correctly answering 73.33% of the 75 questions without specialised training or reinforcement.

In conclusion, head and neck anatomy is widely regarded as one of the most challenging subjects for dental students, due to its complexity and the involvement of numerous intricate structures. However, despite acknowledging certain limitations such as image-based questions processing, LLMs like ChatGPT have demonstrated promising results as an effective reference, virtual tutor and self-learning tool for this subject.

M. Mehrabian, Y. Zariat, Debrecen, Hungary

### References

1. ChatGPT. Available at: <https://chat.openai.com/chat> (accessed July 2023).
2. Fehrenbach M J (ed). *Dental Anatomy Coloring Book*. 4th ed. Elsevier, 2023.

<https://doi.org/10.1038/s41415-023-6286-7>