

*The Editor-in-Chief notes: In a vote on 26 May 2022 delegates at the World Health Assembly agreed a resolution on the 'Health emergency in Ukraine and refugee receiving and hosting countries, stemming from the Russian Federation's aggression.'*

*Among other issues, the resolution brings attention to the direct and indirect health impacts in Ukraine, in the region and beyond; condemns attacks on health care, as documented by WHO's Surveillance System for Attacks on Health Care; and urges the Russian Federation to immediately cease any attacks on hospitals and other healthcare facilities.*

<https://doi.org/10.1038/s41415-022-4520-3>

## Free dentures in India

Sir, edentulism is common in elderly people which affects an individual's nutrition and taste sensation which can lead to malnutrition. Prevalence of self-reported edentulism among persons 50 years and older ranges from 4% to 22% in the world and this causes functional impairment, physical, psychological and social disability.<sup>1,2</sup> The Government of Karnataka in India has started a programme called 'Danta Bhagya Yojna' to provide free dentures to all poor people with complete or partial tooth loss who are below the poverty line.<sup>2</sup> Giving dentures at doorsteps will encourage affected people to take benefit from this.

*M. V. Math, S. M. Math, Navi Mumbai  
Maharashtra State, India*

## References

1. Pengpid S, Peltzer K. The prevalence of edentulism and their related factors in Indonesia, 2014/15. *BMC Oral Health* 2018; doi: 10.1186/s12903-018-0582-7.
2. Sripath A M. Get new dentures at your doorstep as part of Karnataka's Dantha Bhagya scheme. *The New Indian Express* (Bengaluru) 2019 July 16.

<https://doi.org/10.1038/s41415-022-4521-2>

## Facial aesthetics

### Faces: unmasked

Sir, I am a dental core trainee (DCT) and rotate around different hospitals regularly. This means that I meet new people every few months. All of my DCT years have been during the COVID-19 pandemic and within the period of compulsory mask-wearing. Over the last few weeks, as the

need for mask-wearing has reduced, I have seen people's entire faces for the first time. These are faces of people I have seen, worked with, bonded with daily for four months, but I have often found myself surprised that their faces are not what I had visualised in my mind's eye once their mask has been removed.

Isn't it interesting that we paint a picture of what we think the lower third of an individual's face 'should' look like? I wonder if we link this to their personality, or do we have a 'one size fits all' golden proportion?

A recent research experiment found that individuals were perceived to be more attractive with the lower half of their face covered than without. They suggested that this was linked to the indication of professionalism and responsibility, and that people feel safer around an individual wearing a mask.<sup>1</sup>

As dentists, we are all familiar with the term 'golden proportions' in relation to dental and facial aesthetics, but do we apply this golden proportion to faces which are partly covered? It has been shown that individual attractiveness is optimised when the face's vertical distance between the eyes and the mouth is approximately 36% of its length,<sup>2</sup> and that the mouth and eye regions are among the most important sources of information supporting facial identification.<sup>3</sup>

Studies into the cognitive abilities to 'fill in gaps' of images where part of the image has been covered suggest that when direct input from the eye is obstructed, the brain predicts what is most likely to be present behind the object, by using some of the other inputs to come up with best 'guesses'<sup>4</sup> – is this what we do with faces behind masks?

*L. Wade, Liverpool, UK*

## References

1. Hies O, Lewis M B. Beyond the beauty of occlusion: medical masks increase facial attractiveness more than other face coverings. *Cogn Res Princ Implic* 2022; doi: 10.1186/s41235-021-00351-9.
2. Pallett P M, Link S, Lee K. New 'golden' ratios for facial beauty. *Vision Res* 2010; **50**: 149–154.
3. Gosselin F, Schyns P G. Bubbles: a technique to reveal the use of information in recognition tasks. *Vision Res* 2001; **41**: 2261–2271.
4. Smith F W, Muckli L. Nonstimulated early visual areas carry information about surrounding context. *Proc Natl Acad Sci U S A* 2010; doi: 10.1073/pnas.1000233107.

<https://doi.org/10.1038/s41415-022-4523-0>

## Restorative dentistry

### Inlay still intact

Sir, the gold inlay in this photo is 31 years old (Fig. 1). The patient was 55 years of age when the inlay was fitted. See the amount of attrition or the wear by the side of the inlay. The inlay has not come out in spite of all the wear. This inlay was done by direct wax technique.



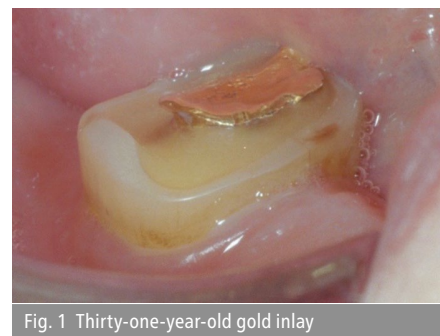

Fig. 1 Thirty-one-year-old gold inlay

*L. Kumar Bandlish, London, UK*

<https://doi.org/10.1038/s41415-022-4522-1>

## OMFS

### A matter of taste

Sir, I would like to draw readers' attention to evidence in the literature to support the fact that surgical third molar extraction can lead to adverse impacts on taste function.<sup>1</sup> This generally is attributable to iatrogenic damage to the sensory taste fibres from the anterior aspect of the tongue which are carried via the facial nerve (chorda tympani division) to unite with the lingual nerve, a branch of the mandibular nerve, before it traverses the *foramen ovale*.

These fibres are prone to damage as a result of their proximity to the retromolar pad. Lower degrees of trauma to nerve fibres as a result of third molar extraction may be unnoticed, with postoperative complaints being more common for somatosensation. Apart from hyposensitivity, there is evidence in literature to support the occurrence of hypersensitivity due to nerve damage.<sup>1</sup>

The literature has generally evaluated adverse effects of third molar extraction on taste for a period of six to nine months and it is generally believed that such effects wane with time.

There is now evidence in literature to support that patients undergoing third molar extractions actually presented