



REVIEW ARTICLE

Chorioamnionitis and neonatal outcomes

Viral G. Jain ^{1™}, Kent A. Willis ¹, Alan Jobe ² and Namasivayam Ambalavanan ¹

© The Author(s), under exclusive licence to the International Pediatric Research Foundation, Inc 2021



Chorioamnionitis or intrauterine inflammation is a frequent cause of preterm birth. Chorioamnionitis can affect almost every organ of the developing fetus. Multiple microbes have been implicated to cause chorioamnionitis, but "sterile" inflammation appears to be more common. Eradication of microorganisms has not been shown to prevent the morbidity and mortality associated with chorioamnionitis as inflammatory mediators account for continued fetal and maternal injury. Mounting evidence now supports the concept that the ensuing neonatal immune dysfunction reflects the effects of inflammation on immune programming during critical developmental windows, leading to chronic inflammatory disorders as well as vulnerability to infection after birth. A better understanding of microbiome alterations and inflammatory dysregulation may help develop better treatment strategies for infants born to mothers with chorioamnionitis.

Pediatric Research (2022) 91:289-296; https://doi.org/10.1038/s41390-021-01633-0

INTRODUCTION

In 2015, 9.7% of all births in the US were preterm births, which contributed to 75% of perinatal mortality and 50% of the long-term morbidity. Chorioamnionitis triggers 40–70% of prematurity, with the incidence higher for lower gestational ages. Acute chorioamnionitis or intrauterine inflammation (IUI) implies that a pregnant woman has an inflammatory or an infectious disorder of the chorion, amnion, or both, which, in turn, suggests that the mother and her fetus may be at an increased risk for developing serious complications. Robust maternofetal proinflammatory immune responses triggered in chorioamnionitis result in early pregnancy termination by spontaneous preterm birth to preserve the life of the mother, though at the expense of the vulnerable fetus.

While microorganisms are frequently associated with chorioamnionitis, it can occur as "sterile" intra-amniotic inflammation in the absence of demonstrable microorganisms and is induced by danger signals released under conditions of cellular stress, injury, or death.⁸ Thus, acute chorioamnionitis is evidence of intraamniotic inflammation and not necessarily intra-amniotic infection. Intra-amniotic infection and chorioamnionitis are commonly used interchangeably; however, these two conditions are not the same. Sterile inflammation (e.g., mediated via damage-associated molecular patterns), environmental pollutants, e11 cigarette smoke, 12 and other toxicants have also been implicated in chorioamnionitis. Sterile inflammation is more frequent than intra-amniotic infection (i.e., microbe-associated intra-amniotic inflammation) in patients with preterm labor with intact membranes, preterm premature rupture of membranes, and an asymptomatic short cervix.^{8,13–15} This inflammatory infiltrate is induced by the maternal inflammatory response from the intervillous space and decidua, as well as the fetal inflammatory response from the vessels of the umbilical cord and chorionic plate.

The inflammatory complications associated with chorioamnionitis have been well described, and these effects may last into adulthood.¹⁶ Increasing evidence supports the concept that the ensuing neonatal immune dysfunction reflects the effects of inflammation on immune programming during critical developmental windows, leading to chronic inflammatory disorders as well as vulnerability to infection after birth.¹⁷

In this review, we discuss the microbiology and inflammatory pathways involved in chorioamnionitis followed by a brief discussion of the neonatal complications and management of chorioamnionitis.

DEFINITIONS AND STAGING OF CHORIOAMNIONITIS

Clinical chorioamnionitis has been defined as a broad clinical syndrome with any combination of fever, maternal or fetal tachycardia, uterine tenderness, foul-smelling amniotic fluid, or elevated white blood cell (WBC) count. However, the presence of one (or even more than one) of these signs and symptoms does not necessarily indicate intrauterine/intra-amniotic inflammation —or that histopathologic chorioamnionitis is present. In a study of patients with preterm clinical chorioamnionitis, 24% had no evidence of either intra-amniotic infection or intra-amniotic inflammation, and 66% had negative amniotic fluid cultures. Interestingly, only 12% of patients with acute histological chorioamnionitis at term had detectable microorganisms in the placenta.¹⁸ Patients without microbial invasion of the amniotic cavity or intra-amniotic inflammation had lower rates of adverse outcomes than those with microbial invasion of the amniotic cavity and/or intra-amniotic inflammation.¹

The term chorioamnionitis has been loosely used to label a heterogeneous array of conditions characterized by infection and inflammation or both, with a consequent marked variation in clinical management for mothers with chorioamnionitis and their newborns. Due to the imprecise definition and to the variable clinical manifestations, the expert panel led by National Institute of

¹Division of Neonatology, Department of Pediatrics, The University of Alabama at Birmingham, Birmingham, AL, USA. ²Perinatal Institute, Department of Pedaitrics, Cincinnati Children's Hospital, Cincinnati, OH, USA. ^{Se}email: viral_jain@live.com

Received: 4 June 2021 Accepted: 7 June 2021

Published online: 1 July 2021

Child Health and Human Development (NICHD) proposed to replace the term chorioamnionitis with a more general, descriptive term, "IUI or infection or both," abbreviated as "Triple I." The panel proposed a classification for Triple I and recommended approaches to evaluation and management of pregnant women and their newborns with a diagnosis of Triple I.⁶ In these guidelines, fever alone during labor is classified separately, because excluding fever as a prerequisite for the criteria of clinical chorioamnionitis increases sensitivity for the identification of neonatal sepsis.²⁰ Suspected Triple I is defined as fever with one or more of the following symptoms: leukocytosis, fetal tachycardia, or purulent cervical discharge. To be confirmed, "suspected Triple I" should be accompanied by evidence of amniotic fluid infection (e.g., positive Gram stain for bacteria, low amniotic fluid glucose, high WBC count in the absence of a bloody tap, and/or positive amniotic fluid culture results) or histopathological infection/inflammation in the placenta, fetal membranes, or the umbilical cord vessels.

Histopathological chorioamnionitis is defined as diffuse infiltration of neutrophils into the chorioamniotic membranes.²¹ If it affects the villous tree, this represents acute villitis. Inflammatory processes involving the umbilical cord (umbilical vein, umbilical artery, and the Wharton's jelly) are referred to as acute funisitis. These findings represent the histological evidence of the fetal inflammatory response syndrome (FIRS).²² Neutrophils are not normally present in the chorioamniotic membranes and migrate from the decidua into the membranes in cases of acute chorioamnionitis. Thus, the neutrophils infiltrating the choriodecidua are maternal in origin, while neutrophils in the amniotic fluid are mixture of fetal and maternal origin, and those infiltrating the umbilical cord are of fetal origin.²³

Although several grading systems have been used to define the severity of chorioamnionitis, the criteria developed by Redline et al., and recommended by the Amniotic Fluid Infection Nosology Committee of the Perinatal Section of the Society for Pediatric Pathology, are the most widely accepted. Herein acute inflammatory lesions of the placenta are classified into two categories: maternal inflammatory response and fetal inflammatory response. The term stage (Stages 1–3) refers to the progression of the process based on the anatomical regions infiltrated by neutrophils; the term grade refers to the intensity of the acute inflammatory process at a particular site (Grades 1–3).

MICROBIOLOGY OF CHORIOAMNIONITIS

Acute chorioamnionitis is often thought to be due to ascending infection—diffuse ascending colonization of the endometrial–chorionic potential space with extension into the fetal membranes, the amniotic fluid, and ultimately the fetus.²⁴ This hypothesis was proposed as a result of the association of bacteria of the urogenital tract, such as *Mycoplasma* spp, *Ureaplasma* spp, and Group B *Streptococcus* (GBS) with chorioamnionitis and with the colonization of placental/fetal membranes.^{13,25–30} Other organisms such as *Gardenella vaginalis* and *Escherichia coli* and fungi such as *Candida* have been associated with chorioamnionitis.^{3,31–33} Polymicrobial infection is seen in about 30% of the cases.³⁴

However, the presence of bacteria is not necessarily indicative of infection. The vaginal microbiome changes during pregnancy. While currently controversial due to long standing evidence supporting sterility of the womb, evidence is mounting that the fetus does not exist in a sterile environment and the placental microbiome is likely similar to the oral microbiome. The presence of live microbes in fetal organs during pregnancy have broader implications toward the establishment of immune competency and priming before birth. The microbiome of the chorion–amnion changes with chorioamnionitis to more urogenital and mouth-resembling commensal bacterial. Decreased Lactobacillus spp. with increased Ureaplasma spp. in the vagina predicts preterm birth. Animal studies support the correlation between Ureaplasma

presence and preterm birth.³⁹ The association between the placental and oral microbiomes provides a potential explanation for the presence of commensal oral bacteria (such as *Streptococcus* and Fusobacterium spp.) in chorioamnionitis via the hematogenous spread of bacteria during pregnancy into the amniotic cavity. 40 Although the placental membrane microbiota are altered in histologic chorioamnionitis, there are no observable impacts with either betamethasone or antibiotic therapy.²⁹ In addition, various TORCH pathogens, including Toxoplasma gondii, other viruses (Listeria monocytogenes, Treponema pallidum, parvovirus, HIV, varicella zoster virus, among others), Rubella, Cytomegalovirus, and Herpesviruses 1 and 2, and more recently, Zika virus, as well as Plasmodium spp., have been implicated in chorioamnionitis. 41-Intra-amniotic infection with fungi has also been found in women who become pregnant while using intrauterine contraceptive devices.44 In contrast to the ascending infections causing inflammation primarily in the choriodecidua and amnion, organisms invading through the hematogenous route cause inflammation primarily in the placental villi and intervillous space.⁴⁵

Experimental evidence exists that bacteria can cross intact membranes, and rupture of the membranes is therefore not necessary for bacteria to reach the amniotic cavity. ⁴⁶ Thus, intraamniotic infection has been documented in patients with preterm labor with intact membranes as well as in preterm premature rupture of the membranes and cervical insufficiency. ^{13,24,47}

IMMUNOLOGY/CYTOKINES ASSOCIATED WITH CHORIOAMNIONITIS

The inflammatory mediators during chorioamnionitis are implicated as causative agents of prematurity. Bacterial colonization of the amniotic fluid without inflammation is relatively benign. Intra-amniotic inflammation is associated with adverse perinatal outcomes whether or not microbes are detected. This implies that inflammation, regardless of etiology, is the primary driver of morbidity seen with chorioamnionitis.

Currently available therapies for chorioamnionitis and/or preterm labor rely on antibiotics, progesterone, and antenatal corticosteroids.^{6,49} However, these treatments are not generally effective, and there are many adverse effects.^{50,51} Antibiotics, often fail to prevent chorioamnionitis-associated morbidities^{52,53} due to persistent inflammatory mediators that account for fetal and maternal injury.⁵⁴ Exposure to chorioamnionitis activates the neonatal immune system in utero with potentially long-term health consequences.⁵⁵

The amniotic membrane safeguards the maturing fetus against exposure to pathogenic organisms, while also providing an immunologically privileged site designed to protect the allogeneic fetus from maternal rejection. Alteration in this safeguard mechanism leads to chorioamnionitis.⁵⁶ Microbial invasion or introduction of inflammatory stimuli into the amniotic cavity induces a robust local inflammatory response. In the early stages of chorioamnionitis, maternal immune responses dominate, infiltrating the fetal membranes.¹⁶ The elevated gradient of chemokine concentrations that is established across the chorioamniotic membranes and the decidua favors the diffuse infiltration of maternal neutrophils into the chorioamniotic membranes.⁵⁷ In the absence of microorganisms, danger signals released by cells under stress conditions or cell death can induce intra-amniotic inflammation. 58,59 Conversely, infection without a fetal/maternal inflammatory response may not cause labor and preterm delivery.¹⁹ If the infectious or inflammatory process progresses, fetal leukocytes then infiltrate leading to a dramatic increase in the concentrations of proinflammatory cytokines such as interleukin (IL)-1β, IL-4, IL-6, IL-8, and IL-18 and chemokines such as IL-8, C-X-C chemokine motif ligand 6 (CXCL6), and CXCL10.²⁴ This condition is known as the fetal inflammatory response syndrome (FIRS).7

FIRS has been classically defined by an elevated cord plasma IL-6 concentration, which is a marker of IUI and a predictor of preterm birth. ^{7,60} The prevalence of FIRS, defined by fetal plasma IL-6 level >11 pg/mL, is about 50%, and these infants are at a higher rate of severe neonatal morbidity.⁷ Recently, IL-17A has also been shown to be a vital component in the initiation of FIRS and a potential contributor to the later development of chronic conditions caused by fetal exposure to in utero inflammatory and/ or infectious processes. 61,62 IL-17A is an important component of host immune responses that target and eliminate extracellular pathogens, including Gram-positive, Gram-negative, and fungal microbes. 63,64 Compared to adults, newborns have lower baseline levels of IL-17A, which may diminish their ability to generate proinflammatory immune responses and increase susceptibility to infection. IL-17A production is not dependent upon immune maturation or advancing gestational age.⁶⁵ IL-17A is produced by T helper 17 (Th17) cells. Developmental deficiencies in Th17 arm are associated with an increased risk of systemic infection in premature neonates.⁶⁵ Induction of Th17 cells from naive helper T lymphocytes is triggered by IL-1\beta, IL-6, IL-21, and IL-23 in coordination with transforming growth factor (TGF)-\$\beta\$ and RARrelated orphan receptor-y. Low levels of TGF-β promote Th17 lymphocyte differentiation, whereas high levels stimulate the transcription factor forkhead box P3 to generate regulatory T cells (Tregs). Treg cells are important in suppressing immune activity and maintenance of maternal–fetal tolerance.⁶⁶ Because of their opposing immune responses, the Th17/Treg balance is vital for maintaining fetal immune homeostasis. Chorioamnionitis enhances Th17-like responses in preterm infants⁶⁷ and reduces the functionality of Tregs.⁶⁸ However, further studies are needed to elucidate the role of IL-17A and TH17/Treg balance in chorioamnionitis.

Lastly, IL-1ß is another important cytokine implicated in the pathogenesis of chorioamnionitis-mediated preterm birth in mice,⁶⁹ rhesus monkeys,⁷⁰ and humans.⁷¹ There have been several studies that have correlated the increase in IL-1\beta with preterm birth in humans as well as in several animal species²⁴ and also with spontaneous delivery at term in humans.^{72'} It is thought that IL-1β overproduction heralds labor, regardless of the presence of infection.⁷³ Moreover, elevated IL-1 β blood concentration in human neonates has been associated with preterm birth. 1L-1β concentration and bioactivity increases in the amniotic fluid of women with preterm labor and infection, and elevated maternal plasma IL-1β are associated with preterm labor.⁷⁵ IL-1 signaling mediates the initiation, amplification of inflammation, and regulation of survival and activity of neutrophils at the maternal-fetal interface during chorioamnionitis via the IRAK1 pathway.⁷¹ IRAK1, a downstream mediator in the Toll-like receptor (TLR) and IL-1R signaling pathways, has been recently identified as the critical mediator of inflammation-induced preterm birth. ⁷⁶ As such, IL-1β or IRAK1 may be a potential therapeutic target for chorioamnionitis and its associated morbidities.⁷¹

Extensive studies have been conducted to determine whether any of these inflammatory markers have diagnostic and prognostic value in cases of suspected intra-amniotic inflammation/infection. Meta-analyses have shown that there is insufficient evidence to support the use of any inflammatory markers including IL-6 in maternal blood for diagnosis of chorioamnionitis in preterm premature rupture of membranes.⁷⁷

ADVERSE OUTCOMES

Chorioamnionitis is associated with an approximately 2–3.5-fold increased odds of neonatal adverse outcomes.⁷⁸ These adverse outcomes include perinatal death, early-onset neonatal sepsis, septic shock, pneumonia, meningitis, intraventricular hemorrhage (IVH), cerebral white matter damage, and long-term disability including cerebral palsy, retinopathy of prematurity, necrotizing enterocolitis

(NEC) as well as morbidity related to preterm birth^{79–84} (Fig. 1). These outcomes are discussed in detail below.

Sepsis

Neonatal complications of chorioamnionitis include congenital sepsis and infections such as pneumonia, dermatitis, and otitis media. ^{20,85–88} In a recent meta-analysis, histological chorioamnionitis was associated with confirmed and any early-onset neonatal sepsis (unadjusted pooled odds ratios (ORs) 4.42 [95% confidence interval (CI) 2.68–7.29] and 5.88 [95% CI 3.68–9.41], respectively). Clinical chorioamnionitis was also associated with confirmed and any early-onset neonatal sepsis (unadjusted pooled ORs 6.82 [95% CI 4.93–9.45] and 3.90 [95% CI 2.74–5.55], respectively). Additionally, histologic and clinical chorioamnionitis were each associated with higher odds of late-onset sepsis in preterm neonates. ⁷⁹

In a large multicenter study, prospective surveillance for early-onset neonatal infections that included about 400,000 live births 389 infants were diagnosed with early-onset sepsis, of whom 232 (60%) were exposed to clinical chorioamnionitis. In all, 96% of preterm and 72% of term infants were not well appearing. In contrast, only 29 cases (0.007%) of culture-positive infants were asymptomatic. Thus, few of the infants exposed to chorioamnionitis are infected and the infected preterm infants are generally symptomatic. Implementation of current clinical guidelines likely leads to exposure of large numbers of uninfected asymptomatic infants to antibiotics.

Respiratory distress syndrome (RDS) and bronchopulmonary dysplasia (BPD)

In chorioamnionitis, fetal breathing leads to mixing of fetal lung fluid with amniotic fluid resulting in potential lung exposure. Initial studies showed that ventilated preterm infants exposed to histologic chorioamnionitis had less RDS but more BPD than infants not exposed to chorioamnionitis. 90 Preterm infants exposed to histologic chorioamnionitis had decreased incidence of RDS, but histologic chorioamnionitis with isolation of Ureaplasma or Mycoplasma from cord blood did not correlate with a decreased risk of RDS.²⁶ Prenatal exposure to high levels of tumor necrosis factor-α in amniotic fluid as seen in chorioamnionitis predict RDS and prolonged postnatal ventilation, suggesting early and persistent lung injury from chorioamnionitis. 91 On the contrary, Lahra et al. noticed a decreased risk of RDS and BPD in those exposed to histological chorioamnionitis. 92 Another large study in infants <28 weeks of gestation found no association between histologic chorioamnionitis, funisitis, or specific organisms and the initial oxygen requirements of the infants. Chorioamnionitis can alter the response to clinical outcomes. In a study of preterm infants with RDS, exposure to severe chorioamnionitis led to a poor response to surfactant, 94 possibly by altering lung surfactant lipid profiles.⁹¹

A meta-analysis of 244,000 infants concluded that chorioamnionitis increased the risk of BPD.⁸² However, reports from the Canadian Neonatal Network and by Laughon et al. found no association of BPD with chorioamnionitis. 85,93 It is possible that chorioamnionitis modulates the risk of having BPD by providing the first hit and the subsequent postnatal mechanical ventilation and oxygen exposure providing the second hit to develop BPD.96 Studies show that overall BPD risk was decreased in ventilated infants with chorioamnionitis but increased in infants ventilated for >7 days or with postnatal sepsis.⁹⁷ In another study, BPD was increased threefold in infants positive for Ureaplasma or Mycoplasma.²⁶ Thus, lung exposures to chorioamnionitis may result in variable effects on lung maturation, ranging from increased surfactant synthesis to lung injury from inflammation, depending on the organism and the duration of exposure. Lung inflammation caused by chorioamnionitis may promote progression toward BPD by interfering with multiple signaling pathways involved in lung development.96

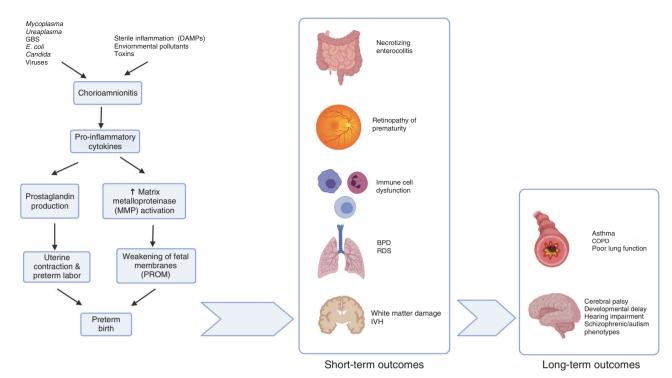

Fig. 1 Exposure to various microbes or sterile inflammation leads to chorioamnionitis and release of various pro-inflammatory cytokines, which in turn causes preterm labor and/or premature rupture of membranes (PROM). These in turn lead to various short-term and long-term chorio-mediated outcomes. DAMP damage-associated molecular patterns, BPD bronchopulmonary dysplasia, RDS respiratory distress syndrome, IVH intraventricular hemorrhage, COPD chronic obstructive pulmonary disease.

In summary, BPD is a complex lung development/injury/repair syndrome with multiple postnatal factors contributing to its occurrence and progression. Chorioamnionitis may result in early respiratory advantage to preterm infants, but this advantage may be offset by increased risk of BPD. Some chorioamnionitis exposures may protect the infant from BPD by decreasing the severity of RDS (lung maturation) while other types of exposures may promote BPD by initiating a progressive inflammatory response.

Neurodevelopment

Multiple epidemiological studies have linked perinatal brain injury such as cerebral palsy, periventricular leukomalacia, and IVH with chorioamnionitis. ^{98,99} Chorioamnionitis is associated with an increased incidence of speech delay and hearing loss at 18 months of corrected age in infants born very preterm. ¹⁰⁰ Chorioamnionitis has also been linked to various schizophrenia and autism-specific phenotypes. ¹⁰¹

The association between clinical and/or histological chorioamnionitis and poor neurodevelopmental outcomes or death in newborns has been debated, with multiple positive and negative studies in the literature. ^{83,84,102,103} This is likely due to varying definitions of chorioamnionitis and inappropriate adjustment for clinical factors that lie on the causal chain (e.g., gestational age). ¹⁰⁴ In addition, animal models have consistently shown increased brain damage specifically in the white matter of the brain with chorioamnionitis. ^{105,106}

Inflammatory cytokines released during chorioamnionitis have been suggested as a possible cause of cerebral injury observed in human studies. ^{107–109} These ranges from the direct effect on the cerebral vasculature causing cerebral hypoperfusion and ischemia to activation of microglia causing a direct toxic effect on oligodendrocytes and myelin via microglial production of proinflammatory cytokines, neuronal loss, and impaired neuronal guidance. ^{110–112}

Microbiome changes

In infants with chorioamnionitis and funisitis, stool samples collected on postnatal day 7 had a relative abundance of order *Fusobacteria*, genus *Sneathia*, or family *Mycoplasmataceae*. Presence of these specific clades in fecal samples was associated with the higher risk of sepsis or death suggesting that specific alterations in the infant gastrointestinal microbiota induced by chorioamnionitis predispose to neonatal sepsis or death. ¹¹³ In another study, Enterobacteriaceae relative abundance was higher in stool samples of infants exposed to choriomamnionits. ⁶⁸

Necrotizing enterocolitis

Meta-analyses have shown that clinical chorioamnionitis is significantly associated with NEC (12 studies; n=22601; OR, 1.24; 95% CI, 1.01–1.52; P=0.04). In addition, histological chorioamnionitis with fetal involvement was highly associated with NEC (3 studies; n=1640; OR, 3.29; 95% CI, 1.87–5.78; $P\leq0.0001$). 114 Intrauterine exposure to inflammatory stimuli may switch innate immunity cells such as macrophages to a reactive phenotype (priming). Confronted with renewed inflammatory stimuli during labor or postnatally, such sensitized cells may exaggerate production of proinflammatory cytokines associated with NEC (two-hit hypothesis). 115

Long-term programming—Barker hypothesis

Barker et al. coined the fetal origins of adult disease hypothesis that later became known as the developmental origin of adult disease hypothesis. The unique characteristics of the fetal origin are (1) delayed onset of the insult phenotype much later, (2) the adverse effect from fetal exposure can last a lifetime for the affected individual, and (3) there is often a genetic reprogramming resulting from the prenatal exposure. ¹¹⁶

Epigenetics describes how the environment interacts with the genome to produce heritable changes resulting in phenotypic variation without altering the DNA of the genome. Epigenetic

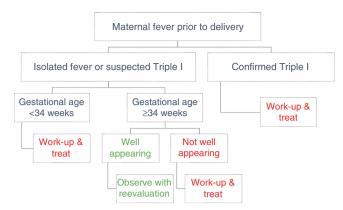

Fig. 2 Management algorithm of neonates exposed to chorioamnionitis. (Suspected Triple I is defined as fever with one or more of the following symptoms: leukocytosis, fetal tachycardia, or purulent cervical discharge. Confirmed Triple I should be accompanied by evidence of amniotic fluid infection). Adapted from Higgins et al.

processes include DNA methylation, demethylation and various posttranslational processes. Studies have reported an association between DNA methylation changes of the imprinted gene PLAGL1 (pleomorphic adenoma gene-like 1—associated with abnormal development and cancer) and chorioamnionitis. 117 Other studies have found chorio-mediated tissue-specific epigenetic modifications to the genes involved in TLR signaling pathway. 118 These deleterious effects in epigenetic programming may converge to induce inflammation, impair the immune system, and cause pathologic conditions lasting well into adulthood.

In a large retrospective study of 500,000 preterm infants, chorioamnionitis increased the risk of childhood asthma.¹¹⁹ Infants exposed to severe chorioamnionitis had increased cord blood IL-6 and greater pulmonary morbidity at age 6–12 months. 120 Studies in preterm infants with chorioamnionitis has found higher IL-33 in maternal serum as well as in placental membranes. ^{121,122} Unregulated IL-33 activity leads to activation of Th2 cells, mast cells, dendritic cells, eosinophils, and basophils, ultimately leading to increased expression of cytokines and chemokines that defines asthma disease. 123 It is possible that this increased risk of asthma is due to altered Th2 immune cell development following in utero inflammation. Thus, chorioamnionitis can potentially influence the development and maturation of the neonatal immune system. This in utero exposure to chorioamnionitis may "prime" the developing immune system, even in the absence of infection. Such a "priming" results in a more activated and mature immunophenotype, potentially increasing the susceptibility of infants to later childhood diseases, altering their response to vaccination, or contributing to the development of immunopathological disorders. 12

MANAGEMENT

Because of the various adverse effects of chorioamnionitis as discussed above, the mere entry of chorioamnionitis in the patient's record triggers a series of investigations and management decisions in the mother and the infant, irrespective of probable cause or clinical findings. To address these wide-ranging issues, the Eunice Kennedy Shriver NICHD, Society for Maternal-Fetal Medicine, American College of Obstetricians and Gynecologists, and American Academy of Pediatrics assembled a group of maternal and neonatal experts to formulate expert opinion on the management of chorioamnionitis.⁶

The term chorioamnionitis is commonly used to denote clinical suspicion of IUI or infection even before any pathologic or laboratory evidence of infection or inflammation is uncovered. The

findings of these tests are often not conclusive and almost always not available until after the infant is delivered. In addition, the findings are also not always aligned with clinical signs. The term chorioamnionitis does not consistently convey the degree and severity of maternal or fetal illness leading to a clinical conundrum on how to appropriately treat the mother and infant. In addition, overexposure of newborns to broad-spectrum antibiotics pending exclusion of early-onset neonatal sepsis, or for "presumed" early-onset neonatal sepsis in the absence of a definitive diagnosis, has potential short- and long-term adverse effects such as higher risks of neonatal morbidity and mortality. 125

Neonatal management of those born to chorioamnionitis

Neonatal management should be guided by the clinical category of isolated fever, suspected Triple I or confirmed Triple I, gestational age at birth, and clinical condition of the neonate (Fig. 2).⁶

Term and late preterm neonates:

- Isolated maternal fever: Treatment is not beneficial for wellappearing term and late preterm neonates regardless of mother receiving antibiotics.
- 2. Suspected Triple I: Clinical condition should guide care. The majority of well-appearing term and late preterm neonates who are asymptomatic can be closely observed without antibiotics. Using the sepsis calculator may help with the decision to treat or not to treat in such cases. ¹²⁶ The sepsis calculator has been able to decrease the use of antibiotics from 99.7 to 2.5% in babies exposed to chorioamnionitis. ¹²⁷ However, recent meta-analyses have shown that the probability of missing early-onset sepsis is higher in babies exposed to chorioamnionitis. ¹²⁸
- Confirmed Triple I: Neonates should be treated according to current guidelines.

Neonates born at <34 0/7 weeks of gestation

- Isolated maternal fever: well-appearing preterm neonates can be observed if laboratory data are not favoring sepsis, but this recommendation is not evidence based.
- Suspected or confirmed Triple I: neonates should be started on antibiotics as soon as cultures are obtained.

DURATION OF ANTIBIOTIC THERAPY

There is a paucity of studies to guide clinical practice for the duration of antibiotics when cultures are negative. In most well-appearing infants, there is no compelling evidence that antibiotics need to be continued beyond 36–48 h, especially when blood cultures are negative and regardless of how "abnormal" laboratory data are found in these newborns.⁶

FUTURE STUDIES

The gold standard used for the diagnosis of intra-amniotic infection/inflammation is amniotic fluid obtained by amniocentesis, which is not feasible in every case. Rapid point-of-care or near-patient testing to assess amniotic fluid for inflammatory markers may help identify patients with true intra-amniotic inflammation. 129,130

In summary, chorioamnionitis exposure is common and is associated with many short- and long-term morbidity. A better understanding of microbiome alterations and inflammatory dysregulation may help develop better treatment strategies for infants born to mothers with chorioamnionitis. To optimize outcomes, it is essential to define the consequences of chorioamnionitis in preterm infants and the underlying mechanisms by

basic science and translational investigation followed by clinical research focused on important outcomes both in the NICU and in early childhood.

REFERENCES

- Hamilton, B. E., Martin, J. A. & Osterman, M. J. K. Births: Preliminary Data for 2015. National Vital Statistics Reports, Vol. 65 (National Center for Health Statistics, 2016)
- Goldenberg, R. L., Culhane, J. F., lams, J. D. & Romero, R. Epidemiology and causes of preterm birth. *Lancet* 371, 75–84 (2008).
- DiGiulio, D. B. et al. Microbial prevalence, diversity and abundance in amniotic fluid during preterm labor: a molecular and culture-based investigation. *PLoS ONE* 3, e3056 (2008).
- Goldenberg, R. L., Hauth, J. C. & Andrews, W. W. Intrauterine infection and preterm delivery. N. Engl. J. Med. 342, 1500–1507 (2000).
- Yoon, B. H. et al. The clinical significance of detecting ureaplasma urealyticum by the polymerase chain reaction in the amniotic fluid of patients with preterm labor. Am. J. Obstet. Gynecol. 189, 919–924 (2003).
- Higgins, R. D. et al. Evaluation and management of women and newborns with a maternal diagnosis of chorioamnionitis: summary of a workshop. *Obstet. Gynecol.* 127, 426–436 (2016).
- Gomez, R. et al. The fetal inflammatory response syndrome. Am. J. Obstet. Gynecol. 179, 194–202 (1998).
- Romero, R. et al. Prevalence and clinical significance of sterile intra-amniotic inflammation in patients with preterm labor and intact membranes. Am. J. Reprod. Immunol. 72, 458–474 (2014).
- Nadeau-Vallee, M. et al. Sterile inflammation and pregnancy complications: a review. Reproduction 152, R277–R292 (2016).
- Bove, H. et al. Ambient black carbon particles reach the fetal side of human placenta. Nat. Commun. 10, 3866 (2019).
- Familari, M. et al. Exposure of trophoblast cells to fine particulate matter air pollution leads to growth inhibition, inflammation and ER stress. PLoS ONE 14, e0218799 (2019).
- Menon, R. et al. Cigarette smoke induces oxidative stress and apoptosis in normal term fetal membranes. *Placenta* 32, 317–322 (2011).
- Romero, R. et al. A novel molecular microbiologic technique for the rapid diagnosis of microbial invasion of the amniotic cavity and intra-amniotic infection in preterm labor with intact membranes. *Am. J. Reprod. Immunol.* 71, 330–358 (2014).
- Romero, R. et al. Sterile and microbial-associated intra-amniotic inflammation in preterm prelabor rupture of membranes. J. Matern. Fetal Neonatal Med. 28, 1394–1409 (2015).
- Romero, R. et al. Sterile intra-amniotic inflammation in asymptomatic patients with a sonographic short cervix: prevalence and clinical significance. J. Matern. Fetal Neonatal Med. 28, 1343–1359 (2015).
- Kallapur, S. G., Presicce, P., Rueda, C. M., Jobe, A. H. & Chougnet, C. A. Fetal immune response to chorioamnionitis. Semin. Reprod. Med. 32, 56–67 (2014).
- Olin, A. et al. Stereotypic immune system development in newborn children. Cell 174, 1277.e14–1292.e14 (2018).
- Roberts, D. J. et al. Acute histologic chorioamnionitis at term: nearly always noninfectious. PLoS ONE 7. e31819 (2012).
- Oh, K. J. et al. Twenty-four percent of patients with clinical chorioamnionitis in preterm gestations have no evidence of either culture-proven intraamniotic infection or intraamniotic inflammation. *Am. J. Obstet. Gynecol.* 216, 604. e601–604.e611 (2017).
- Sung, J. H., Choi, S. J., Oh, S. Y., Roh, C. R. & Kim, J. H. Revisiting the diagnostic criteria of clinical chorioamnionitis in preterm birth. BJOG 124, 775–783 (2017).
- Redline, R. W. et al. Amniotic infection syndrome: nosology and reproducibility of placental reaction patterns. *Pediatr. Dev. Pathol.* 6, 435–448 (2003).
- Pacora, P. et al. Funisitis and chorionic vasculitis: the histological counterpart of the fetal inflammatory response syndrome. J. Matern. Fetal Neonatal Med. 11, 18–25 (2002).
- 23. Gomez-Lopez, N. et al. Are amniotic fluid neutrophils in women with intraamniotic infection and/or inflammation of fetal or maternal origin? *Am. J. Obstet. Gynecol.* **217**, 693.e1–693.e16 (2017).
- Kim, C. J. et al. Acute chorioamnionitis and funisitis: definition, pathologic features, and clinical significance. Am. J. Obstet. Gynecol. 213, 529–552 (2015).
- Doyle, R. M. et al. Term and preterm labour are associated with distinct microbial community structures in placental membranes which are independent of mode of delivery. *Placenta* 35, 1099–1101 (2014).
- Goldenberg, R. L. et al. The Alabama Preterm Birth Study: umbilical cord blood *Ureaplasma urealyticum* and *Mycoplasma hominis* cultures in very preterm newborn infants. *Am. J. Obstet. Gynecol.* 198, e41–e45 (2008).

- Randis, T. M. et al. Group B Streptococcus beta-hemolysin/cytolysin breaches maternal-fetal barriers to cause preterm birth and intrauterine fetal demise in vivo. J. Infect. Dis. 210, 265–273 (2014).
- Shurin, P. A., Alpert, S., Bernard Rosner, B. A., Driscoll, S. G. & Lee, Y. H. Chorioamnionitis and colonization of the newborn infant with genital mycoplasmas. N. Enal. J. Med. 293. 5–8 (1975).
- Prince, A. L. et al. The placental membrane microbiome is altered among subjects with spontaneous preterm birth with and without chorioamnionitis. Am. J. Obstet. Gynecol. 214, 627.e1–627.e16 (2016).
- Urushiyama, D. et al. Microbiome profile of the amniotic fluid as a predictive biomarker of perinatal outcome. Sci. Rep. 7, 12171 (2017).
- Combs, C. A. et al. Amniotic fluid infection, inflammation, and colonization in preterm labor with intact membranes. *Am. J. Obstet. Gynecol.* 210, 125.e1–125. e15 (2014).
- Maki, Y., Fujisaki, M., Sato, Y. & Sameshima, H. Candida chorioamnionitis leads to preterm birth and adverse fetal-neonatal outcome. *Infect. Dis. Obstet. Gynecol.* 2017, 9060138 (2017).
- 33. DiGiulio, D. B. Diversity of microbes in amniotic fluid. *Semin. Fetal Neonatal Med.* 17, 2–11 (2012).
- Romero, R. et al. Detection of a microbial biofilm in intraamniotic infection. Am. J. Obstet. Gynecol. 198, e131–e135 (2008).
- 35. Aagaard, K. et al. A metagenomic approach to characterization of the vaginal microbiome signature in pregnancy. *PLoS ONE* **7**, e36466 (2012).
- Aagaard, K. et al. The placenta harbors a unique microbiome. Sci. Transl. Med. 6, 237ra265 (2014).
- 37. Mishra, A. et al. Microbial exposure during early human development primes fetal immune cells. *Cell* **184**, 3394.e20–3409.e20 (2021).
- 38. DiGiulio, D. B. et al. Temporal and spatial variation of the human microbiota during pregnancy. *Proc. Natl Acad. Sci. USA* **112**, 11060–11065 (2015).
- Uchida, K. et al. Effects of *Ureaplasma parvum* lipoprotein multiple-banded antigen on pregnancy outcome in mice. *J. Reprod. Immunol.* 100, 118–127 (2013).
- Fardini, Y., Chung, P., Dumm, R., Joshi, N. & Han, Y. W. Transmission of diverse oral bacteria to murine placenta: evidence for the oral microbiome as a potential source of intrauterine infection. *Infect. Immun.* 78, 1789–1796 (2010).
- Mysorekar, I. U. & Diamond, M. S. Modeling Zika virus infection in pregnancy. N. Engl. J. Med. 375, 481–484 (2016).
- Arora, N., Sadovsky, Y., Dermody, T. S. & Coyne, C. B. Microbial vertical transmission during human pregnancy. *Cell Host Microbe* 21, 561–567 (2017).
- Sharma, L. & Shukla, G. Placental malaria: a new insight into the pathophysiology. Front. Med. 4, 117 (2017).
- Qureshi, F. et al. Candida funisitis: a clinicopathologic study of 32 cases. Pediatr. Dev. Pathol. 1, 118–124 (1998).
- Cappelletti, M., Presicce, P. & Kallapur, S. G. Immunobiology of acute chorioamnionitis. Front. Immunol. 11, 649 (2020).
- Galask, R. P., Varner, M. W., Petzold, C. R. & Wilbur, S. L. Bacterial attachment to the chorioamniotic membranes. Am. J. Obstet. Gynecol. 148, 915–928 (1984).
- Coultrip, L. L. et al. The value of amniotic fluid interleukin-6 determination in patients with preterm labor and intact membranes in the detection of microbial invasion of the amniotic cavity. Am. J. Obstet. Gynecol. 171, 901–911 (1994).
- Romero, R., Dey, S. K. & Fisher, S. J. Preterm labor: one syndrome, many causes. Science 345, 760–765 (2014).
- Chatterjee, J., Gullam, J., Vatish, M. & Thornton, S. The management of preterm labour. Arch. Dis. Child. Fetal Neonatal Ed. 92, F88–F93 (2007).
- Lawn, J. E. et al. Born too soon: accelerating actions for prevention and care of 15 million newborns born too soon. *Reprod. Health* 10, 56 (2013).
- 51. Winer, N. et al. 17 Alpha-hydroxyprogesterone caproate does not prolong pregnancy or reduce the rate of preterm birth in women at high risk for preterm delivery and a short cervix: a randomized controlled trial. Am. J. Obstet. Gynecol. 212, 485.e1–485.e10 (2015).
- Subramaniam, A., Abramovici, A., Andrews, W. W. & Tita, A. T. Antimicrobials for preterm birth prevention: an overview. *Infect. Dis. Obstet. Gynecol.* 2012, 157159 (2012).
- van den Broek, N. R. et al. The Apple Study: a randomized, community-based, placebo-controlled trial of azithromycin for the prevention of preterm birth, with meta-analysis. *PLoS Med.* 6, e1000191 (2009).
- Gravett, M. G. et al. Immunomodulators plus antibiotics delay preterm delivery after experimental intraamniotic infection in a nonhuman primate model. Am. J. Obstet. Gynecol. 197, e511–e518 (2007).
- Weitkamp, J. H. et al. Histological chorioamnionitis shapes the neonatal transcriptomic immune response. Early Hum. Dev. 98, 1–6 (2016).
- Spinillo, A., Iacobone, A. D., Calvino, I. G., Alberi, I. & Gardella, B. The role of the placenta in feto-neonatal infections. *Early Hum. Dev.* 90, S7–S9 (2014).
- Romero, R. & Mazor, M. Infection and preterm labor. Clin. Obstet. Gynecol. 31, 553–584 (1988).

- Romero, R. et al. Damage-associated molecular patterns (damps) in preterm labor with intact membranes and preterm prom: a study of the Alarmin Hmgb1.
 J. Matern. Fetal Neonatal Med. 24, 1444–1455 (2011).
- Chen, G. Y. & Nunez, G. Sterile inflammation: sensing and reacting to damage. Nat. Rev. Immunol. 10, 826–837 (2010).
- Madsen-Bouterse, S. A. et al. The transcriptome of the fetal inflammatory response syndrome. Am. J. Reprod. Immunol. 63, 73–92 (2010).
- Cua, D. J. & Tato, C. M. Innate II-17-producing cells: the sentinels of the immune system. Nat. Rev. Immunol. 10, 479–489 (2010).
- Lawrence, S. M. & Wynn, J. L. Chorioamnionitis, IL-17a, and fetal origins of neurologic disease. Am. J. Reprod. Immunol. 79, e12803 (2018).
- Caron, J. E. et al. Severely depressed interleukin-17 production by human neonatal mononuclear cells. *Pediatr. Res.* 76, 522–527 (2014).
- Huang, W., Na, L., Fidel, P. L. & Schwarzenberger, P. Requirement of interleukin-17a for systemic anti-Candida albicans host defense in mice. J. Infect. Dis. 190, 624–631 (2004).
- 65. Schelonka, R. L. et al. T cell cytokines and the risk of blood stream infection in extremely low birth weight infants. *Cytokine* **53**, 249–255 (2011).
- Samstein, R. M., Josefowicz, S. Z., Arvey, A., Treuting, P. M. & Rudensky, A. Y. Extrathymic generation of regulatory T cells in placental mammals mitigates maternal-fetal conflict. *Cell* 150, 29–38 (2012).
- Jackson, C. M. et al. Pro-inflammatory immune responses in leukocytes of premature infants exposed to maternal chorioamnionitis or funisitis. *Pediatr. Res.* 81, 384–390 (2017).
- 68. Kamdar, S. et al. Perinatal inflammation influences but does not arrest rapid immune development in preterm babies. *Nat. Commun.* **11**, 1284 (2020).
- Hirsch, E., Filipovich, Y. & Mahendroo, M. Signaling via the type I II-1 and TNF receptors is necessary for bacterially induced preterm labor in a murine model. Am. J. Obstet. Gynecol. 194, 1334–1340 (2006).
- Sadowsky, D. W., Adams, K. M., Gravett, M. G., Witkin, S. S. & Novy, M. J. Preterm labor is induced by intraamniotic infusions of interleukin-1beta and tumor necrosis factor-alpha but not by interleukin-6 or interleukin-8 in a nonhuman primate model. *Am. J. Obstet. Gynecol.* 195, 1578–1589 (2006).
- 71. Presicce, P. et al. IL-1 signaling mediates intrauterine inflammation and choriodecidua neutrophil recruitment and activation. *JCI Insight* **3**, e98306 (2018).
- Romero, R. et al. Amniotic fluid interleukin-1 in spontaneous labor at term. J. Reprod. Med. 35, 235–238 (1990).
- Nadeau-Vallee, M. et al. A critical role of interleukin-1 in preterm labor. Cytokine Growth Factor Rev. 28, 37–51 (2016).
- 74. Skogstrand, K. et al. Association of preterm birth with sustained postnatal inflammatory response. *Obstet. Gynecol.* **111**, 1118–1128 (2008).
- Vitoratos, N., Mastorakos, G., Kountouris, A., Papadias, K. & Creatsas, G. Positive association of serum interleukin-1beta and CRH levels in women with pre-term labor. J. Endocrinol. Investig. 30, 35–40 (2007).
- 76. Jain, V. G. et al. Irak1 is a critical mediator of inflammation-induced preterm birth. *J. Immunol.* **204**, 2651–2660 (2020).
- Etyang, A. K., Omuse, G., Mukaindo, A. M. & Temmerman, M. Maternal inflammatory markers for chorioamnionitis in preterm prelabour rupture of membranes: a systematic review and meta-analysis of diagnostic test accuracy studies. Syst. Rev. 9, 141 (2020).
- 78. Venkatesh, K. K. et al. Association of chorioamnionitis and its duration with neonatal morbidity and mortality. *J. Perinatol.* **39**, 673–682 (2019).
- Beck, C. et al. Chorioamnionitis and risk for maternal and neonatal sepsis: a systematic review and meta-analysis. Obstet. Gynecol. 137, 1007–1022 (2021).
- Villamor-Martinez, E. et al. Chorioamnionitis is a risk factor for intraventricular hemorrhage in preterm infants: a systematic review and meta-analysis. Front. Physiol. 9, 1253 (2018).
- Villamor-Martinez, E. et al. Chorioamnionitis as a risk factor for retinopathy of prematurity: an updated systematic review and meta-analysis. PLoS ONE 13, e0205838 (2018).
- Villamor-Martinez, E. et al. Association of chorioamnionitis with bronchopulmonary dysplasia among preterm infants: a systematic review, meta-analysis, and metaregression. JAMA Netw. Open 2, e1914611 (2019).
- Xing, L. et al. Is chorioamnionitis associated with neurodevelopmental outcomes in preterm infants? A systematic review and meta-analysis following PRISMA. *Medicine* 98, e18229 (2019).
- Salas, A. A. et al. Histological characteristics of the fetal inflammatory response associated with neurodevelopmental impairment and death in extremely preterm infants. J. Pediatr. 163, e652.e1-2-e657.e1-2 (2013).
- Soraisham, A. S. et al. A multicenter study on the clinical outcome of chorioamnionitis in preterm infants. Am. J. Obstet. Gynecol. 200, 372.e1–372.e6 (2009)
- De Felice, C. et al. Recurrent otitis media with effusion in preterm infants with histologic chorioamnionitis—a 3 years follow-up study. Early Hum. Dev. 84, 667–671 (2008).

- Kim, Y. M. et al. Dermatitis as a component of the fetal inflammatory response syndrome is associated with activation of toll-like receptors in epidermal keratinocytes. *Histopathology* 49, 506–514 (2006).
- 88. Newton, E. R. Chorioamnionitis and intraamniotic infection. *Clin. Obstet. Gynecol.* **36.** 795–808 (1993).
- 89. Wortham, J. M. et al. Chorioamnionitis and culture-confirmed, early-onset neonatal infections. *Pediatrics* **137**, e20152323 (2016).
- Watterberg, K. L., Demers, L. M., Scott, S. M. & Murphy, S. Chorioamnionitis and early lung inflammation in infants in whom bronchopulmonary dysplasia develops. *Pediatrics* 97, 210–215 (1996).
- Hitti, J. et al. Amniotic fluid tumor necrosis factor-alpha and the risk of respiratory distress syndrome among preterm infants. Am. J. Obstet. Gynecol. 177, 50–56 (1997).
- 92. Lahra, M. M., Beeby, P. J. & Jeffery, H. E. Maternal versus fetal inflammation and respiratory distress syndrome: a 10-year hospital cohort study. *Arch. Dis. Child. Fetal Neonatal Ed.* **94**, F13–F16 (2009).
- 93. Laughon, M. et al. Patterns of respiratory disease during the first 2 postnatal weeks in extremely premature infants. *Pediatrics* **123**, 1124–1131 (2009).
- 94. Been, J. V. et al. Chorioamnionitis alters the response to surfactant in preterm infants. *J. Pediatr.* **156**, 10.e1–15.e1 (2010).
- Giambelluca, S. et al. Chorioamnionitis alters lung surfactant lipidome in newborns with respiratory distress syndrome. *Pediatr. Res.* https://doi.org/10.1038/ s41390-021-01371-3 (2021).
- Jobe, A. H. Effects of chorioamnionitis on the fetal lung. Clin. Perinatol. 39, 441–457 (2012).
- Laughon, M. M. et al. Prediction of bronchopulmonary dysplasia by postnatal age in extremely premature infants. Am. J. Respir. Crit. Care Med. 183, 1715–1722 (2011)
- Wu, Y. W. & Colford, J. M. Jr. Chorioamnionitis as a risk factor for cerebral palsy: a meta-analysis. *JAMA* 284, 1417–1424 (2000).
- Pappas, A. et al. Chorioamnionitis and early childhood outcomes among extremely low-gestational-age neonates. JAMA Pediatr. 168, 137–147 (2014).
- Suppiej, A. et al. Neurodevelopmental outcome in preterm histological chorioamnionitis. Early Hum. Dev. 85, 187–189 (2009).
- Meyer, U., Feldon, J. & Dammann, O. Schizophrenia and autism: both shared and disorder-specific pathogenesis via perinatal inflammation? *Pediatr. Res.* 69, 26R–33R (2011).
- 102. Shi, Z. et al. Chorioamnionitis in the development of cerebral palsy: a metaanalysis and systematic review. *Pediatrics* 139, e20163781 (2017).
- 103. Maisonneuve, E., Ancel, P. Y., Foix-L'Helias, L., Marret, S. & Kayem, G. Impact of clinical and/or histological chorioamnionitis on neurodevelopmental outcomes in preterm infants: a literature review. J. Gynecol. Obstet. Hum. Reprod. 46, 307–316 (2017).
- 104. Thomas, W. & Speer, C. P. Chorioamnionitis: important risk factor or innocent bystander for neonatal outcome? *Neonatology* **99**, 177–187 (2011).
- Schmidt, A. F. et al. Intra-amniotic LPS causes acute neuroinflammation in preterm rhesus macagues. J. Neuroinflammation 13, 238 (2016).
- 106. Gisslen, T., Singh, G. & Georgieff, M. K. Fetal inflammation is associated with persistent systemic and hippocampal inflammation and dysregulation of hippocampal glutamatergic homeostasis. *Pediatr. Res.* 85, 703–710 (2019).
- 107. Kaukola, T. et al. Population cohort associating chorioamnionitis, cord inflammatory cytokines and neurologic outcome in very preterm, extremely low birth weight infants. *Pediatr. Res.* 59, 478–483 (2006).
- 108. Hansen-Pupp, I. et al. Inflammation at birth is associated with subnormal development in very preterm infants. *Pediatr. Res.* **64**, 183–188 (2008).
- 109. Galinsky, R., Polglase, G. R., Hooper, S. B., Black, M. J. & Moss, T. J. The consequences of chorioamnionitis: preterm birth and effects on development. *J. Pregnancy* 2013, 412831 (2013).
- Yanowitz, T. D. et al. Hemodynamic disturbances in premature infants born after chorioamnionitis: association with cord blood cytokine concentrations. *Pediatr. Res.* 51, 310–316 (2002).
- Leviton, A. & Gressens, P. Neuronal damage accompanies perinatal white-matter damage. *Trends Neurosci.* 30, 473–478 (2007).
- 112. Khwaja, O. & Volpe, J. J. Pathogenesis of cerebral white matter injury of prematurity. *Arch. Dis. Child. Fetal Neonatal Ed.* **93**, F153–F161 (2008).
- Puri, K. et al. Association of chorioamnionitis with aberrant neonatal gut colonization and adverse clinical outcomes. PLoS ONE 11, e0162734 (2016).
- 114. Been, J. V., Lievense, S., Zimmermann, L. J., Kramer, B. W. & Wolfs, T. G. Chorioamnionitis as a risk factor for necrotizing enterocolitis: a systematic review and meta-analysis. J. Pediatr. 162, 236.e2–242.e2 (2013).
- Garzoni, L., Faure, C. & Frasch, M. G. Fetal cholinergic anti-inflammatory pathway and necrotizing enterocolitis: the brain-gut connection begins in utero. *Front. Integr. Neurosci.* 7, 57 (2013).
- Calkins, K. & Devaskar, S. U. Fetal origins of adult disease. Curr. Probl. Pediatr. Adolesc. Health Care 41, 158–176 (2011).

- Liu, Y. et al. DNA methylation at imprint regulatory regions in preterm birth and infection. Am. J. Obstet. Gynecol. 208, 395.e1–395.e7 (2013).
- 118. Lu, L. & Claud, E. C. Intrauterine inflammation, epigenetics, and microbiome influences on preterm infant health. *Curr. Pathobiol. Rep.* **6**, 15–21 (2018).
- Getahun, D. et al. Effect of chorioamnionitis on early childhood asthma. Arch. Pediatr. Adolesc. Med. 164, 187–192 (2010).
- McDowell, K. M. et al. Pulmonary morbidity in infancy after exposure to chorioamnionitis in late preterm infants. Ann. Am. Thorac. Soc. 13, 867–876 (2016).
- Cekmez, Y. et al. uPAR, IL-33, and ST2 values as a predictor of subclinical chorioamnionitis in preterm premature rupture of membranes. *J. Interferon Cytokine Res.* 33, 778–782 (2013).
- 122. Topping, V. et al. Interleukin-33 in the human placenta. *J. Matern. Fetal Neonatal Med.* **26**, 327–338 (2013).
- 123. Borish, L. & Steinke, J. W. Interleukin-33 in asthma: how big of a role does it play? Curr. Allergy Asthma Rep. 11, 7–11 (2011).
- Jackson, C. M. et al. Pulmonary consequences of prenatal inflammatory exposures: clinical perspective and review of basic immunological mechanisms. Front. Immunol. 11, 1285 (2020).
- Kuppala, V. S., Meinzen-Derr, J., Morrow, A. L. & Schibler, K. R. Prolonged initial empirical antibiotic treatment is associated with adverse outcomes in premature infants. J. Pediatr. 159, 720–725 (2011).
- 126. Puopolo, K. M. et al. Estimating the probability of neonatal early-onset infection on the basis of maternal risk factors. *Pediatrics* **128**, e1155–e1163 (2011).
- Money, N., Newman, J., Demissie, S., Roth, P. & Blau, J. Anti-microbial stewardship: antibiotic use in well-appearing term neonates born to mothers with chorioamnionitis. J. Perinatol. 37, 1304–1309 (2017).
- Pettinger, K. J., Mayers, K., McKechnie, L. & Phillips, B. Sensitivity of the Kaiser Permanente early-onset sepsis calculator: a systematic review and metaanalysis. EClinicalMedicine 19, 100227 (2020).

- 129. Musilova, I. et al. Vaginal fluid interleukin-6 concentrations as a point-of-care test is of value in women with preterm prelabor rupture of membranes. Am. J. Obstet. Gynecol. 215, 619.e1–619.e12 (2016).
- Lee, S. M. et al. A transcervical amniotic fluid collector: a new medical device for the assessment of amniotic fluid in patients with ruptured membranes. *J. Perinat. Med.* 43, 381–389 (2015).

FUNDING

This study was supported by The Lung Health Center Pilot Grant, The University of Alabama at Birmingham (to V.G.J. and K.A.W.); The Kaul Pediatric Research Award, Children's of Alabama (to V.G.J. and K.A.W.); and The NIH, NHLBI: K08 HL151907 (to K.A.W.).

COMPETING INTERESTS

The authors declare no competing interests.

ADDITIONAL INFORMATION

Correspondence and requests for materials should be addressed to V.G.J.

Reprints and permission information is available at http://www.nature.com/reprints

Publisher's note Springer Nature remains neutral with regard to jurisdictional claims in published maps and institutional affiliations.