

Epidermal growth factor receptor signaling pathway is frequently altered in ampullary carcinoma at protein and genetic levels

Kaidi Mikhitarian¹, Maressa Pollen¹, Zhiguo Zhao², Yu Shyr², Nipun B Merchant³, Alexander Parikh³, Frank Revetta¹, M Kay Washington¹, Cindy Vnencak-Jones¹ and Chanjuan Shi¹

¹Department of Pathology, Microbiology, and Immunology, Vanderbilt University Medical Center, Nashville, TN, USA; ²Department of Biostatistics, Vanderbilt University Medical Center, Nashville, TN, USA and ³Department of Surgery, Surgical Oncology, Vanderbilt University Medical Center, Nashville, TN, USA

Our objective was to explore alteration of the epidermal growth factor receptor (EGFR) signaling pathway in ampullary carcinoma. Immunohistochemical studies were employed to evaluate expression of amphiregulin as well as expression and activation of EGFR. A lab-developed assay was used to identify mutations in the EGFR pathway genes, including *KRAS*, *BRAF*, *PIK3CA*, *PTEN*, and *AKT1*. A total of 52 ampullary carcinomas were identified, including 25 intestinal-type and 24 pancreatobiliary-type tumors, with the intestinal type being associated with a younger age at diagnosis ($P=0.03$) and a better prognosis ($P<0.01$). Expression of amphiregulin correlated with better differentiation ($P<0.01$), but no difference was observed between two major histologic types. Expression and activation of EGFR was more commonly seen in the pancreatobiliary type ($P<0.01$). Mutations were detected in 50% of the pancreatobiliary type and 60% of the intestinal type. *KRAS* was the most common gene mutated in the pancreatobiliary type (42%) as well as the intestinal type (52%). Other mutations detected included *PIK3CA*, *SMAD4* and *BRAF*. *KRAS* mutations at codons 12 and 13 did not adversely affect overall survival. In conclusion, EGFR expression and activation were different between intestinal- and pancreatobiliary-type ampullary carcinoma. *KRAS* mutation was common in both histologic types; however, the incidence appeared to be lower in the pancreatobiliary type compared with its pancreatic counterpart, pancreatic ductal adenocarcinoma. Mutational analysis of the EGFR pathway genes may provide important insights into personalized treatment for patients with ampullary carcinoma.

Modern Pathology (2014) 27, 665–674; doi:10.1038/modpathol.2013.185; published online 1 November 2013

Keywords: ampullary carcinoma; epidermal growth factor receptor pathway; *KRAS*; *PIK3CA*

Ampullary carcinoma arises from the ampulla of Vater, a complex region composed of a flask-like structure formed by the confluence of the distal common bile duct and the main pancreatic duct, papilla of Vater (junction of duodenal and ampullary mucosa), and the duodenal surface of the ampulla.¹ The incidence of ampullary carcinoma is low, accounting for <1% of all digestive cancer.² Although ampullary carcinomas are often discovered earlier than other periampullary carcinomas because

of their unique location, ~50% of patients are diagnosed at an advanced, unresectable stage.² Surgery remains the only curative treatment for these patients. However, local recurrence and/or distal metastasis continue to be a significant problem, resulting in a 5-year survival rate of <50%. Currently, there are no effective therapies for those with an unresectable cancer or for those with recurrence or distal metastasis, and the overall prognosis for patients with ampullary carcinoma remains poor.

The ampulla of Vater contains two types of epithelia: pancreatobiliary and intestinal epithelia. Kimura *et al*³ first classified carcinomas arising from the ampulla of Vater into pancreatobiliary and intestinal histologic types. It has been shown that these two histologic types are associated with different premalignant lesions, cell type-specific markers, and oncogene expression. The intestinal

Correspondence: Dr C Shi, MD, PhD, Department of Pathology, Microbiology, and Immunology, Vanderbilt University Medical Center, 1161 21st Avenue South, C-3321A MCN, Nashville, TN 37232, USA.

E-mail: chanjuan.shi@vanderbilt.edu

Received 15 April 2013; revised 10 August 2013; accepted 13 August 2013; published online 1 November 2013

type frequently begins with a tubular/villous adenoma, has a morphology identical to its colonic counterpart, and is predominantly cyokeratin (CK)7⁻/CK20⁺/MUC2⁺/MUC5AC⁻/CDX2⁺, whereas most pancreatobiliary type starts with flat or micropapillary dysplasia, has a morphology similar to pancreatic ductal adenocarcinoma, and is CK7⁺/CK20⁻/MUC2⁻/MUC5AC⁺/CDX2⁻.⁴⁻¹⁰ This histologic differentiation is thought to be one of the most important prognostic factors for ampullary carcinoma, with the intestinal type showing a much better prognosis than the pancreatobiliary type.^{4,11,12} However, the molecular genetic basis for the histologic difference of ampullary carcinoma remains unclear.

Activation of epidermal growth factor receptor (EGFR) has been implicated in tumorigenesis of many solid tumors including colonic adenocarcinoma and pancreatic ductal adenocarcinoma.¹³⁻¹⁸ In colonic adenocarcinoma and pancreatic ductal adenocarcinoma, amphiregulin appears to be a major ligand for EGFR-mediated activation of downstream oncogenic signaling including the KRAS/BRAF/MAPK kinase, the PI3K/Akt/mTOR, and the JAK/STAT signaling pathways that contribute to tumor growth and progression.¹⁸⁻²² Genes in the EGFR downstream signaling pathways are frequently mutated in colon cancer and pancreatic ductal adenocarcinoma.²³⁻²⁸ In addition, mutations of *SMAD4*, also called *deletion in pancreatic cancer 4 (DPC4)*, are detected in both diseases.²⁹⁻³²

In the present study, we examined the expression of amphiregulin, EGFR, and phospho-EGFR (pEGFR) in ampullary carcinoma by immunohistochemical studies. Mutation status of several genes involved in the EGFR downstream signaling pathways and *SMAD4* was also investigated using a lab-developed multiplex PCR, multiplex single base extension assay, and capillary electrophoresis. The expressions and gene mutations were analyzed and compared between the two major ampullary cancer histologic types.

Materials and methods

Patient Selection

Between 1 January 1994 and 31 January 2011, 84 patients who underwent biopsy and/or radical resection for ampullary adenocarcinoma were identified from our pathology databases. Histological blocks were available and sufficient for immunohistochemical studies and mutational analyses in 54 subjects, including 51 with resected specimen and 3 with biopsy specimen only. One patient did not undergo resection because of multiple comorbidities. Of the 53 patients who underwent pancreatoduodenectomy (Whipple procedure), 1 died perioperatively. Both cases were excluded from the study. Patient demographics and clinical data were collected from

the electronic medical record. Pathology reports and histological slides were reviewed for tumor location, size, differentiation, extension, margin status, presence or absence of perineural and lymphovascular invasion, and presence or absence of lymph node metastasis by two pathologists (KM and CS). Some of the pathologic features were not assessed in the two cases with no resection specimen available. The pathologic slides were also reviewed for pathologic types including: the intestinal type composed of intestinal-type cancer cells, the pancreatobiliary type composed of pancreatobiliary-type cancer cells, adenocarcinoma, signet ring cell carcinoma, and undifferentiated carcinoma. Long-term survival status was determined by review of the medical records and through use of the social security death index. This study was approved by our Institutional Review Board.

Immunohistochemistry

Unstained sections (4 μm) from formalin-fixed, paraffin-embedded tissue were first deparaffinized by routine methods. For antigen retrieval, the sections were heated to 105 °C for 20 min in a pH 6.0 citrate buffer for MUC2 (Abcam, Cambridge, MA, USA; dilution: 1:300), CDX2 (Cell Signaling, Boston, MA, USA; dilution: 1:400), and amphiregulin (Lab Vision, Kalamazoo, MI, USA; dilution: 1:100), or to 98 °C for 20 min in a pH 9.0 EDTA buffer for pEGFR (Cell Signaling; dilution: 1:150), and then allowed to cool to room temperature. Antigen retrieval was not performed for EGFR (Dako, Carpinteria, CA, USA; dilution: 1:120) labeling, but the sections were pretreated with proteinase for 5 min. After the retrievals or the pretreatment, the tissue sections were quenched with 3% H₂O₂ in sodium azide for 5 min at room temperature. Primary antibodies including anti-amphiregulin, anti-EGFR, and anti-pEGFR were then incubated with the tissue sections, followed by antibody localization using the Dako Envision⁺ HRP-labeled polymer (Dako). Staining was visualized by 5 min of incubation with diaminobenzidine.

Immunohistochemical stains for MUC2 (membrane labeling), CDX2 (nuclear labeling), EGFR (membrane labeling), and pEGFR (membrane and cytoplasmic labeling) were considered positive when >5% of the cancer cells are labeled. For amphiregulin (cytoplasmic labeling), the immunohistochemical results were scored by multiplying the staining intensity by the proportion of positive cancer cells. The intensity of stain was scaled as: 0 (negative), 1 (weak), 2 (moderate), and 3 (strong), whereas the proportion of positive cells was graded as: 0 (<5% positive cells), 1 (5–25%), 2 (25–50%), 3 (50–75%), and 4 (75–100%). The maximal immunohistochemical score was 12. Immunohistochemical stains were reviewed by two pathologists (KM and CS).

DNA Extraction

DNA was extracted from 3 to 5 10 μ m sections of formalin-fixed, paraffin-embedded tissue. In all cases, tissue sections were mounted on slides for macrodissection of tumor-enriched areas to increase the percentage of tumor burden in the extracted DNA specimen to at least 20%. Following cell lysis and proteinase K treatment, the DNA was eluted using QIAquick spin columns (Qiagen, Valencia, CA, USA).

Gene Mutational Analysis

Tumor tissue-derived DNA from 52 ampullary adenocarcinomas was screened for 62 mutations in 7 cancer genes, including *AKT1* (codon: E17), *BRAF* (codons: G466, G469, D594, G596, V600), *KRAS* (codons: G12, G13, Q61, A146, K117), *NRAS* (codons: G12, Q61), *PIK3CA* (codons: H1047, E542, E545, Q546, D549), *PTEN* (codons: R233, R159, R267), and *SMAD4* (codons: E330, D351, D355, R361), using a lab-developed assay. In general, the assay includes a multiplex PCR with 100–200 ng of template DNA, a multiplex base extension assay including the SNaPshot reaction mixture (Life Technologies, Carlsbad, CA, USA) and mutation detection by capillary electrophoresis on an ABI Genetic Analyzer 3130XL.³³ The assay has a limit of detection at ~10%.

Statistical Analysis

The primary end point, overall survival, was defined as the time from surgery to the date of all-cause death or last follow-up. For patients' demographic and clinical variables, continuous variables were summarized using the median with the 25th and 75th percentiles (interquartile range), and frequency with percentages for categorical variables. The Wilcoxon rank-sum test was used for continuous variables, and Fisher's exact test was used for categorical variables to compare the differences between any two groups. The Kaplan–Meier method and Log-rank test were used in univariate analysis on survival outcome. Cox proportional hazard models were used in multivariable analyses to investigate the associations between the risk factors and overall survival while adjusting *a priori* selected covariates age and tumor stage. All statistical inferences were assessed at a two-sided 5% significant level and all summary statistics, graphics, and survival models were generated using R version 2.15 statistical software.³⁴

Results

Overall Clinicopathological Features

The 52 patients included 19 females (37%) and 33 males (63%) with a median age of 63 years

(interquartile range: 52–72 years). Resection specimens were available for analysis in 50 cases. The median size of the resected invasive carcinomas was 2.0 cm, ranging from 0.2 to 7.0 cm. The invasive carcinomas in all cases ($n=52$) were graded using a four grading scale of well differentiated ($n=7$, 13%), moderately differentiated ($n=29$, 56%), poorly differentiated ($n=15$, 29%), and undifferentiated carcinoma ($n=1$, 2%). In the case with undifferentiated carcinoma, very focal glandular differentiation was also observed. Lymphovascular and perineural invasion were observed in 19 (38%) and 14 (28%) of the 50 resected specimens, respectively, with 7 cases (14%) showing both lymphovascular and perineural invasion. Based on the American Joint Committee on Cancer 7th edition staging system for ampullary adenocarcinoma, the 50 resected cases comprised 5 stage IA, 8 stage IB, 8 stage IIA, 28 stage IIB, and 1 stage III. Margin status was able to be assessed in 47 cases, with 44 (94%) showing negative resection margins (R0 resection), and 3 (6%) having a microscopically positive superior mesenteric artery margin (R1 resection) (Table 1).

Histologic Types

Several histologic types were identified, with intestinal (25/52, 48%, Figure 1a) and pancreatobiliary types (24/52, 46%, Figure 1b) comprising the vast majority of the cases. All intestinal-type adenocarcinomas were positive for CDX2 expression with ($n=19$) or without ($n=6$) MUC2 expression. Three mucinous adenocarcinomas expressed both MUC2 and CDX2, and were included in the intestinal group. Two intestinal-type carcinomas harbored focal signet ring cell feature. Eighteen pancreatobiliary-type adenocarcinomas were MUC2–/CDX2–, 5 MUC2–/CDX2+ (weak and focal), and 1 MUC2+ (focal)/CDX2–. The six cases with either CDX2 or MUC2 expression had a typical morphology of pancreatic ductal adenocarcinoma. Although most of the pancreatobiliary-type tumors had a morphology of tubular (conventional) pancreatic ductal adenocarcinoma, a subset (7/25, 28%) were featured by complex branching papillae and secondary micropapillae, composed of cuboidal pancreatobiliary-type cells (Figure 1c). According to the 2010 WHO classification of tumors of the digestive system, the latter was classified as invasive papillary adenocarcinoma, pancreatobiliary type. Other minor subtypes included 1 signet ring cell carcinoma, 1 adenosquamous carcinoma, and 1 undifferentiated carcinoma.

Patients with a pancreatobiliary-type carcinoma were older than those with an intestinal-type carcinoma (median 60, interquartile range 50–65, $n=25$ vs 69, 62–74, $n=24$; $P=0.028$). However, there was no significant gender difference ($P=0.377$), with males outnumbering females in both groups (Table 2). Pancreatobiliary-type carcinomas tended to be diagnosed at a more advanced stage than intestinal-type carcinomas; 46% (11/24)

Table 1 Overall patient demographics and clinicopathologic features

	All cases (N = 52) ^a
Age (years)	63 (52–72)
Sex	
Male	33 (63)
Female	19 (37)
Differentiation	
Well	7 (13)
Moderately	29 (56)
Poorly	15 (29)
Undifferentiated	1 (2)
Invasive tumor size (cm, n = 50)	2.0 (1.2–3.2)
Tumor stage (n = 50)	
Stage IA	5 (10)
Stage IB	8 (16)
Stage IIA	8 (16)
Stage IIB	28 (56)
Stage III	1 (2)
LVI and PNI (n = 50)	
LVI only	12 (24)
PNI only	7 (14)
LVI + PNI	7 (14)
Neither LVI nor PNI	24 (48)
Resection margin status (n = 47)	
Positive	3 (6)
Negative	44 (94)

LVI, lymphovascular invasion; PNI, perineural invasion.

^aMedian (interquartile range) for continuous variables and N (%) for categorical variables.

of the patients with an intestinal-type cancer were diagnosed with a stage I tumor, whereas majority of the patients (21/23, 91%) with a pancreatobiliary-type cancer had either a stage II or stage III tumor ($P=0.008$, Table 2). Median overall survival from date of diagnosis was 110 months (73 to NA) and 29 months (16 to NA) for patients with an intestinal-type and a pancreatobiliary-type carcinoma, respectively. Univariate analysis showed that the patients with a pancreatobiliary-type cancer had a worse overall survival than those with an intestinal-type cancer ($P=0.013$, Figure 2a). When the patients' age and tumor stage were adjusted, compared with those with an intestinal-type cancer, patients with a pancreatobiliary-type cancer had 2.15 times higher hazard (95% CI: 0.75–6.16), although this difference did not reach statistical significance ($P=0.153$).

Expression of Amphiregulin and EGFR in Ampullary Adenocarcinoma

Amphiregulin, a major ligand for EGFR, was highly expressed in most (43 of 52, 82.7%) of the ampullary adenocarcinomas (Figures 3a and b). There was no difference in amphiregulin expression between the pancreatobiliary and intestinal groups ($P=0.696$). However, strong and diffuse amphiregulin labeling was more frequently observed in invasive papillary

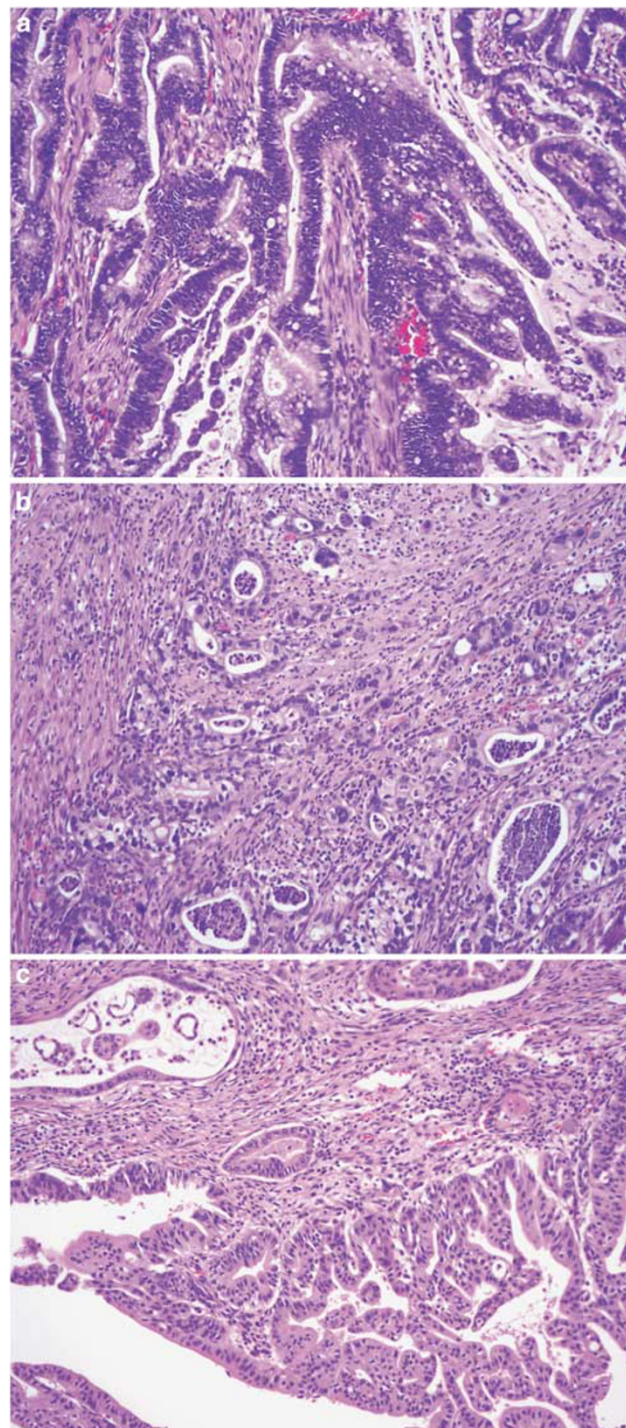

Figure 1 Major histologic types of ampullary carcinoma. (a) Intestinal type (hematoxylin and eosin, original magnification $\times 200$); (b) pancreatobiliary type with conventional pancreatic ductal adenocarcinoma morphology (hematoxylin and eosin, original magnification $\times 100$); (c) invasive papillary adenocarcinoma, pancreatobiliary type (hematoxylin and eosin, original magnification $\times 100$).

adenocarcinoma, pancreatobiliary type (Figure 3b) than in all other cases (6/7, 86% vs 8/45, 18%; $P<0.001$). In addition, well and moderately differentiated carcinomas (median 8.5, interquartile range

Table 2 Patient demographics, tumor stage, alterations in the EGFR signaling pathway, and survival in patients with pancreatobiliary- and intestinal-type ampullary adenocarcinomas

	Intestinal (N = 25) ^a	Pancreatobiliary (N = 24) ^a	P-value
Age (years)	60 (50–65)	69 (62–74)	0.028 ^b
Sex			0.377 ^c
Female	44% (11)	29% (7)	
Male	56% (14)	71% (17)	
Tumor stage			0.008 ^c
I	46% (11)	9% (2)	
II–III	54% (13)	91% (21)	
AR immunohistochemistry score	8 (3–12)	5 (2–12)	0.696 ^b
EGFR			0.002 ^c
Positive	4% (1)	42% (10)	
Negative	96% (24)	58% (14)	
pEGFR			0.002 ^c
Positive	0% (0)	33% (8)	
Negative	100% (25)	67% (16)	
Gene mutation			0.223 ^c
KRAS codons 12 and 13	52% (13)	29% (7)	
Other mutation	8% (2)	21% (5)	
No mutation	40% (10)	50% (12)	
Overall survival status			0.021 ^c
Alive	60% (15)	25% (6)	
Dead	40% (10)	75% (18)	
Follow-up time (months)	52 (29–83)	27 (14–69)	0.093 ^b

EGFR, epidermal growth factor receptor; AR, amphiregulin; pEGFR, phosphor-EGFR.

^aMedian (interquartile range) for continuous variables and N (%) for categorical variables.

^bWilcoxon test.

^cFisher's exact test.

4.0–12.0, $n = 36$) were more likely to express amphiregulin compared with those with poor differentiation and undifferentiation (median 1.0, interquartile range 0–4.5, $n = 16$, $P < 0.001$). All the seven invasive papillary adenocarcinomas were moderately differentiated. The signet ring cell carcinoma, adenocarcinoma, and undifferentiated carcinoma showed minimal to no amphiregulin expression.

EGFR expression was detected in 13 of 52 (25%) invasive carcinomas by immunohistochemistry (Figure 3c). Ten of 24 (42%) pancreatobiliary-type tumors were labeled with anti-EGFR antibody (Figure 3c), whereas only 1 of 25 (4%) intestinal-type tumors expressed EGFR. EGFR was more commonly expressed in pancreatobiliary- than in intestinal-type tumors ($P = 0.002$). Activated EGFR (pEGFR) was detected in 10 of 52 cases (19%) by immunohistochemistry (Figure 3d). Similar to EGFR expression, the activation of EGFR was more common in pancreatobiliary- than in intestinal-type tumors (8/24, 33% vs 0/25, 0%; $P = 0.002$). Neither EGFR labeling nor activation of EGFR was observed

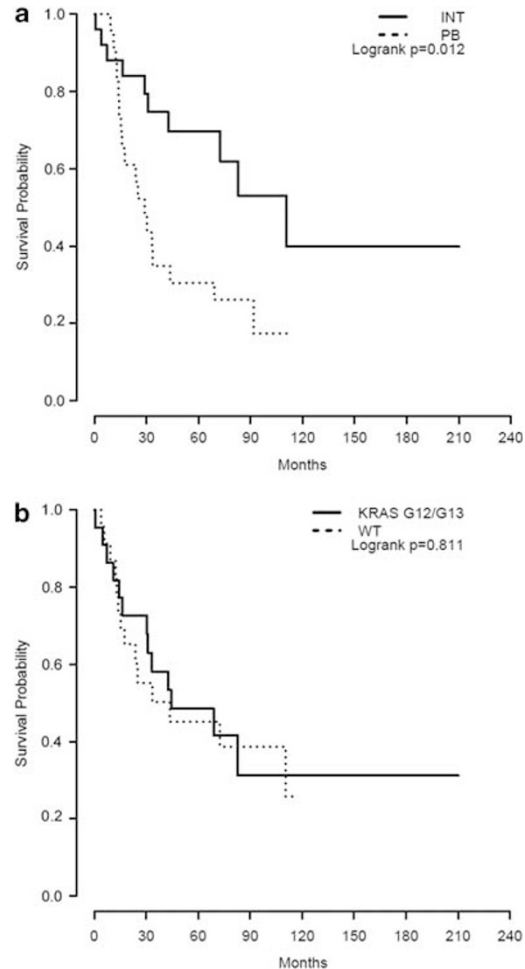

Figure 2 Effect of histologic types and *KRAS* mutation status on survival. (a) Kaplan–Meier survival analysis of patients with intestinal- and pancreatobiliary-type ampullary carcinoma. (b) Kaplan–Meier survival analysis of patients with a *KRAS* wild-type (WT) and a *KRAS* G12/13 mutant tumor.

in the single signet ring cell carcinoma case. Interestingly, both adenocarcinoma and undifferentiated carcinomas displayed expression and activation of EGFR. The activation of EGFR was negatively correlated with amphiregulin expression ($P = 0.017$).

Gene Mutations in Ampullary Adenocarcinoma

One or more mutations were detected in 29 of 52 (56%) tumors (Table 3). As expected, *KRAS* was the most commonly mutated gene detected in ampullary carcinoma; 25 of 52 (48%) tumors harbored one ($n = 24$) or two *KRAS* mutations ($n = 1$), including 21 (40%) with 1 ($n = 20$) or 2 ($n = 1$) mutations at codon 12, 1 (2%) with a codon 13 mutation (p.G13D), and 3 (6%) with a codon 61 mutation (p.Q61H). Interestingly, one case carried two different types of *KRAS* mutations, with p.G12R being the major component and p.G12D the minor component, suggesting tumor heterogeneity.

Among the 25 cases with *KRAS* mutation, 20 (20/52, 38%) had mutation only in the *KRAS* gene. The

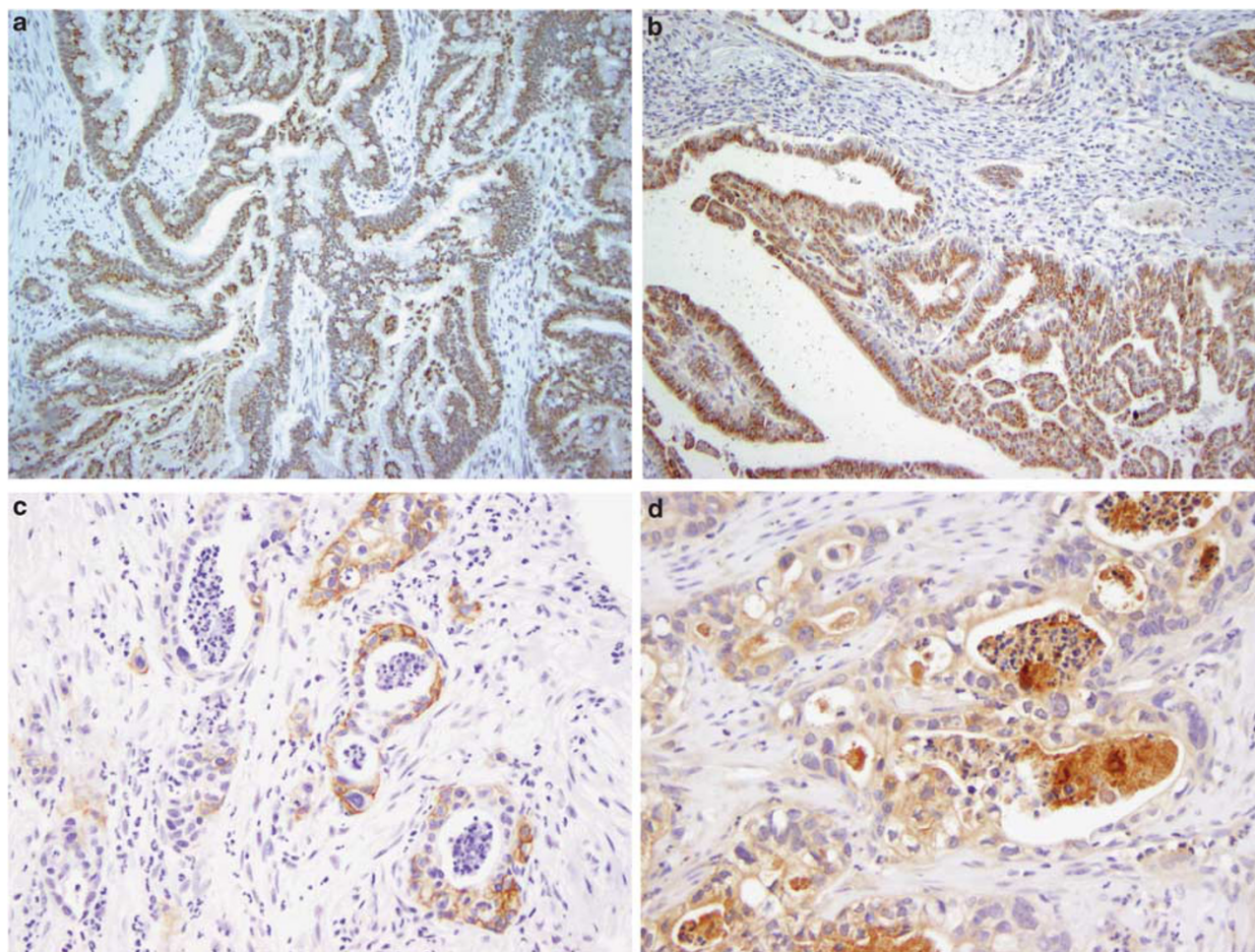

Figure 3 Expression of amphiregulin, EGFR, and phospho-EGFR (pEGFR). (a) Immunohistochemical labeling for amphiregulin of the tumor in Figure 1a (original magnification $\times 200$). (b) Immunohistochemical labeling for amphiregulin of the tumor in Figure 1c (original magnification $\times 100$). (c) Immunohistochemical labeling for EGFR of the tumor in Figure 1b (original magnification $\times 200$). (d) Immunohistochemical labeling for pEGFR of the tumor in Figure 1b (original magnification $\times 200$).

Table 3 Mutations in the EGFR pathway genes and *SMAD4* in intestinal- and pancreatobiliary- type ampullary carcinomas

	<i>KRAS</i> codon 12	<i>KRAS</i> codon 13	<i>KRAS</i> codon 61	<i>BRAF</i>	<i>PIK3CA</i>	<i>KRAS</i> + <i>PIK3CA</i>	<i>KRAS</i> + <i>SMAD4</i>	<i>KRAS</i> + <i>PIK3CA</i> + <i>SMAD4</i>	Total (%)
Intestinal ($n = 25$)	8	0	0	0	2	2	2 ^a	1	15 (60)
Pancreatobiliary ($n = 24$)	7	0	3	1	1	0	0	0	12 (50)
Signet ring cell ($n = 1$)	1	0	0	0	0	0	0	0	1 (100)
Adenosquamous ($n = 1$)	1	0	0	0	0	0	0	0	1 (100)
Undifferentiated ($n = 1$)	0	0	0	0	0	0	0	0	0 (0)
Total	17	0	3	1	3	2	2	1	29

EGFR, epidermal growth factor receptor.

^aOne of *KRAS* mutation was in codon 13.

other 5 (5/52, 10%) tumors contained coexisting mutation(s) in one or two other genes: 2 with a *PIK3CA* exon 9 mutation, 2 with a *SMAD4* mutation, and 1 with both *SMAD4* and *PIK3CA* exon 9 mutation. In the case with three gene mutations, *KRAS* p.G12C mutant cells accounted for the majority of the cells tested, whereas only $\sim 20\%$ of the cells harbored *PIK3CA* and *SMAD4* mutations (Figure 4).

Of the 52 cases, 6 (12%) had a mutation in *PIK3CA*, all in exon 9 (5 p.E545K and 1 p.Q546R).

Three of them had coexisting mutations in other genes: 2 *KRAS* and 1 *KRAS* + *SMAD4*. Although *PIK3CA* can be the only EGFR pathway gene mutated in ampullary carcinoma, *SMAD4* mutation seemed to be only detected in the tumors with one or more mutations in other genes. Of the 52 cases, 3 (6%) harbored a *SMAD4* mutation, all of which had coexisting mutations in *KRAS* and/or *PIK3CA*.

Multiple *BRAF* mutations were analyzed; however, p.V600E is the only mutation detected, and

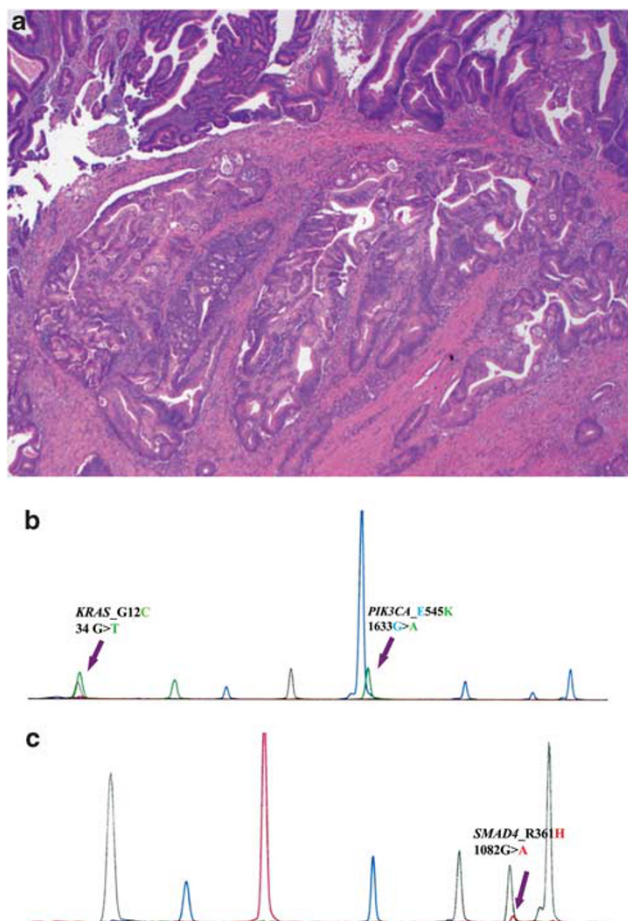

Figure 4 An intestinal-type ampullary carcinoma with multiple gene mutations. (a). Hematoxylin and eosin section of the tumor showing invasive carcinoma arising in a tubular adenoma (hematoxylin and eosin stain, original magnification $\times 100$). (b) A panel showing mutations in *KRAS* and *PIK3CA*. (c) Another panel showing a mutation in *SMAD4*.

only one case contained the mutation. Curiously, this mutation was detected in one invasive papillary adenocarcinoma, pancreatobiliary type. Unexpectedly, no intestinal-type tumors (0/25, 0%) had *BRAF* mutation identified. No mutation was detected in *NRAS*, *PTEN*, and *AKT1*.

Twelve of 24 (50%) pancreatobiliary-type tumors harbored one mutation in the genes tested, including 7 (7/24, 29%) in *KRAS* codon 12, 3 (3/24, 13%) in *KRAS* codon 61, 1 (1/24, 4%) in *PIK3CA* codon 545, and 1 (1/24, 4%) in *BRAF* codon 600. Among the 7 pancreatobiliary-type invasive papillary adenocarcinomas, only 2 (29%) contained either a *KRAS* or a *BRAF* mutation. On the other hand, 10 of 17 (59%) pancreatobiliary-type tumors with conventional ductal adenocarcinoma morphology had either *KRAS* or *PIK3CA* mutation. However, statistically there was no difference in the mutation frequency between the two morphologies ($P=0.37$).

Fifteen of 25 (60%) intestinal-type tumors had one or more mutations. These included 8 (32%) with 1 ($n=7$) or 2 mutations ($n=1$) in *KRAS* codon 12 only,

5 (20%) with a mutation in *KRAS* codon 12 or 13 plus a mutation in *PIK3CA* and/or *SMAD4*, and 2 (8%) with a mutation in *PIK3CA* codon 545 only. *KRAS* mutation was seen in 13 of 25 (52%) intestinal-type vs 10 of 24 (42%) pancreatobiliary-type tumors. There was no significant difference in *KRAS* mutation status between the two groups ($P=0.57$).

Mutations in *KRAS* codons 12 and 13 have been reported to be a prognostic factor for colonic adenocarcinoma, with the mutations being associated with a poor prognosis. The effect of *KRAS* codon 12 and 13 mutations on overall survival of the patients with ampullary carcinoma was assessed using Kaplan–Meier analysis, which demonstrated no association with overall survival (Figure 2b). Median (95% CI) for overall survival from date of diagnosis was 45 months (31 to NA) and 44 months (18 to NA) for patients with a tumor with the mutations and for those with a tumor without the mutations ($P=0.811$).

Discussion

Ampullary carcinomas with intestinal and pancreatobiliary differentiation comprise the vast majority of carcinomas arising in the ampulla of Vater. Although some studies demonstrated that intestinal-type ampullary carcinomas were associated with a better prognosis compared with the pancreatobiliary type,^{11,12} others reported that stage by stage, they tended to have the same prognosis.^{7,25,35} Our results were largely consistent with both findings; univariate analysis showed that patients with a pancreatobiliary-type cancer had a worse overall survival compared with those with an intestinal-type carcinoma, whereas the difference in overall survival became not so significant when the patients' age and tumor stage were adjusted. Interestingly, our study showed that patients diagnosed with a pancreatobiliary-type carcinoma were older than those with an intestinal-type carcinoma. Older age may partly confer a poorer survival in patients with a pancreatobiliary-type tumor.

Based on the location, Adsay *et al*¹ recently classified ampullary carcinomas into four different subtypes: (1) intra-ampullary carcinoma arising in intra-ampullary papillary-tubular neoplasms; (2) ampullary-ductal infiltrative carcinomas that are presumably due to the pancreatobiliary histology/origin; (3) peri-ampullary-duodenal carcinoma with significant adenoma component; and (4) ampullary carcinoma-not otherwise specified arising at the papilla of Vater. According to the above classification, the majority of ampullary adenocarcinomas in this series were either ampullary-ductal infiltrative carcinomas or ampullary carcinomas-not otherwise specified. The seven invasive papillary adenocarcinomas may be classified as intra-ampullary carcinomas. Intra-ampullary carcinomas were associated with a lower TMN stage, and

were more likely to be intestinal type in the study of Adsay *et al*,¹ however, six of the seven cases in our series were T3N1M0, and all of them were pancreatobiliary type.

EGFR ligands are overexpressed in a majority of colonic adenocarcinomas, with amphiregulin being the EGFR ligand with the most enhanced expression.³⁶ Amphiregulin has been shown to stimulate EGFR activation and tumor cell growth in colon cancer cell lines.²⁰ In addition, amphiregulin expression may be related to disease-free survival and liver metastasis.^{36–40} In pancreatic ductal adenocarcinoma, amphiregulin has been demonstrated to be involved in the tumor progression through the activation of EGFR.^{19,41} Amphiregulin is also a potential target for pancreatic cancer therapy.^{19,42} In addition, negative expression of amphiregulin was reported to be associated with an unfavorable prognosis in pancreatic cancer.⁴³ The present study showed that amphiregulin was frequently expressed by both pancreatobiliary- and intestinal-type ampullary carcinomas. Expression of amphiregulin was associated with better differentiation. However, no difference in amphiregulin expression was observed in two major histologic types. Other variants of ampullary carcinomas including adenosquamous carcinoma, signet ring cell carcinoma, and undifferentiated carcinoma displayed none to little amphiregulin expression.

Enhanced EGFR expression is also observed in both colorectal cancer and pancreatic ductal adenocarcinoma.^{13–18} EGFR overexpression and activation were detected in up to 50% of colonic adenocarcinomas.^{44,45} However, the expression and activation of EGFR may be infrequent in intestinal-type ampullary carcinomas, as only one intestinal-type tumor expressed EGFR and none of them had activation of EGFR detected by immunohistochemistry. On the other hand, a significant portion of pancreatobiliary-type ampullary carcinomas had expression and/or activation of EGFR detected by immunohistochemistry. These results suggest that EGFR may play different roles in carcinogenesis of the two histologic types. In addition, our results demonstrated that positive pEGFR expression was associated with lower amphiregulin expression, indicating that amphiregulin may not be a major contributor for activation of EGFR in ampullary adenocarcinoma.

Frequencies of *KRAS*, *BRAF*, and *PIK3CA* mutations have been described in carcinomas of pancreatobiliary origin. The reported prevalence of *KRAS* mutation in extrahepatic cholangiocarcinomas ranges from 0 to 100%, whereas *BRAF* and *PIK3CA* mutations have been consistently rare in all studies.^{46–49} One study specifically looked into mutational spectrum of 13 carcinomas of the distal common bile duct and found no mutations in these three genes.⁴⁸ Like extrahepatic cholangiocarcinoma, mutations in *BRAF* and *PIK3CA* are also infrequent in pancreatic ductal adenocarcinoma;

however, *KRAS* is almost universally mutated in this cancer.^{50–52} A few studies have investigated mutations of *KRAS* and *BRAF* in ampullary carcinoma. Although 20–67% of ampullary carcinomas harbor *KRAS* mutation, only up to 10% have a mutation in *BRAF*.^{4,53,54} Only one study examined *PIK3CA* mutation in ampullary carcinomas and reported no *PIK3CA* mutations in 21 cases.⁵⁴ Consistent to these studies, we observed ~50% of ampullary carcinomas with one or two *KRAS* mutations and only one case (2%) with a *BRAF* mutation. In addition, we also detected *PIK3CA* mutation in 10% of the cases.

As described above, activating mutations in the *KRAS* proto-oncogene occur almost ubiquitously in pancreatic ductal adenocarcinoma,⁵¹ with the vast majority of the mutations occurring at codon 12. On the contrary, we only observed *KRAS* mutations in 10 of 24 (42%) pancreatobiliary-type carcinomas: 7 (29%) at codon 12 and 3 (13%) at codon 61. Mutation at *KRAS* codon 61 is a rare event in pancreatic ductal adenocarcinoma. These data suggest that *KRAS* may play different roles in carcinogenesis of pancreatobiliary-type ampullary carcinoma and pancreatic ductal adenocarcinoma. On the other hand, our data showed that pancreatobiliary-type ampullary carcinoma frequently expressed EGFR and in some cases activated EGFR was detected by immunohistochemistry. Therefore, it is rational to postulate that anti-EGFR therapy may be effective at least for some pancreatobiliary-type ampullary carcinomas, in contrast to pancreatic ductal adenocarcinoma, where essentially no response is observed because of an almost universal *KRAS* mutation. Therefore, *KRAS* mutational analysis of ampullary carcinoma could guide treatment of patients with advanced-stage ampullary carcinoma.

In the pancreatobiliary histologic type, invasive papillary adenocarcinoma variant showed a unique histologic morphology.⁵⁵ The tumors were composed of cuboidal pancreatobiliary-type cancer cells, and therefore were classified as pancreatobiliary type. Rather than forming tubular structures seen in conventional pancreatic ductal adenocarcinoma, the cancer cells formed a complex architecture with prominent secondary micropapillae. The subgroup was strongly associated with amphiregulin overexpression, with six of seven cases being intensely and diffusely labeled with anti-amphiregulin antibody. *KRAS* mutation was only detected in 1 of 7 (15%) of these cases, and 1 tumor harbored a *BRAF* V600E mutation. It appeared that the molecular mechanism underlying this subgroup is different from that of ampullary adenocarcinoma with a morphology similar to pancreatic ductal adenocarcinoma; however, the sample size is small, and therefore a definitive difference cannot be determined.

Approximately 50% intestinal-type ampullary carcinomas had a mutation in the *KRAS* gene, which is compatible with colonic adenocarcinoma. Similar to colonic adenocarcinoma, a *PIK3CA*

mutation was detected in ~20% of intestinal-type ampullary carcinoma, with some of the mutations coexisting with a *KRAS* and/or a *SMAD4* mutation.^{23,24,27} *BRAF* mutation is detected in 10–15% of colonic adenocarcinomas.^{23,56–58} In our series, none of 25 intestinal-type cancers harbored a mutation in the *BRAF* gene. It is well known that *BRAF* gene mutation is more frequently seen in colon cancers that follow a serrated pathway. Our data suggest that the serrated pathway is rarely involved in the carcinogenesis of ampullary carcinoma.

In conclusion, alterations in the EGFR signaling pathway are frequently present in ampullary carcinoma. *KRAS* mutation is common; however, compared with conventional pancreatic ductal adenocarcinoma, the incidence of *KRAS* mutation is lower in pancreatobiliary-type ampullary carcinoma. Therefore, anti-EGFR therapy might be effective in some ampullary carcinomas, including both histologic types. Mutational analysis of the EGFR pathway genes in ampullary carcinoma may provide valuable information for cancer treatment.

Acknowledgments

This project is funded by NIH/NCI P50CA095103 (to KW and CS).

Disclosure/conflict of interest

The authors declare no conflict of interest.

References

- 1 Adsay V, Ohike N, Tajiri T, *et al*. Ampullary region carcinomas: definition and site specific classification with delineation of four clinicopathologically and prognostically distinct subsets in an analysis of 249 cases. *Am J Surg Pathol* 2012;36:592–1608.
- 2 Benhamiche AM, Jouve JL, Manfredi S, *et al*. Cancer of the ampulla of Vater: results of a 20-year population-based study. *Eur J Gastroenterol Hepatol* 2000;12:75–79.
- 3 Kimura W, Futakawa N, Yamagata S, *et al*. Different clinicopathologic findings in two histologic types of carcinoma of papilla of Vater. *Jpn J Cancer Res* 1994;85:161–166.
- 4 Kohler I, Jacob D, Budzies J, *et al*. Phenotypic and genotypic characterization of carcinomas of the papilla of Vater has prognostic and putative therapeutic implications. *Am J Clin Pathol* 2011;135:202–211.
- 5 Chu PG, Schwarz RE, Lau SK, *et al*. Immunohistochemical staining in the diagnosis of pancreatobiliary and ampulla of Vater adenocarcinoma: application of CDX2, CK17, MUC1, and MUC2. *Am J Surg Pathol* 2005;29:359–367.
- 6 Baumhoer D, Zlobec I, Tornillo L, *et al*. Immunophenotyping and oncogene amplifications in tumors of the papilla of Vater. *Virchows Arch* 2008;453:579–588.
- 7 Zhou H, Schaefer N, Wolff M, *et al*. Carcinoma of the ampulla of Vater: comparative histologic/immunohistochemical classification and follow-up. *Am J Surg Pathol* 2004;28:875–882.
- 8 Matsubayashi H, Watanabe H, Ajioka Y, *et al*. Different amounts of K-ras mutant epithelial cells in pancreatic carcinoma and mass-forming pancreatitis. *Pancreas* 2000;21:77–85.
- 9 Sessa F, Furlan D, Zampatti C, *et al*. Prognostic factors for ampullary adenocarcinomas: tumor stage, tumor histology, tumor location, immunohistochemistry and microsatellite instability. *Virchows Arch* 2007;451:649–657.
- 10 Fischer HP, Zhou H. Pathogenesis of carcinoma of the papilla of Vater. *J Hepatobiliary Pancreat Surg* 2004;11:301–309.
- 11 Kim WS, Choi DW, Choi SH, *et al*. Clinical significance of pathologic subtype in curatively resected ampulla of vater cancer. *J Surg Oncol* 2012;105:266–272.
- 12 Carter JT, Grenert JP, Rubenstein L, *et al*. Tumors of the ampulla of vater: histopathologic classification and predictors of survival. *J Am Coll Surg* 2008;207:210–218.
- 13 Kim ES. Epidermal growth factor receptor as a target in cancer therapy. *J Natl Compr Canc Netw* 2003;1 (Suppl 1):S87–S95.
- 14 O'Dwyer PJ, Benson AB 3rd. Epidermal growth factor receptor-targeted therapy in colorectal cancer. *Semin Oncol* 2002;29:10–17.
- 15 Cohen RB. Epidermal growth factor receptor as a therapeutic target in colorectal cancer. *Clin Colorectal Cancer* 2003;2:246–251.
- 16 Valsecchi ME, McDonald M, Brody JR, *et al*. Epidermal growth factor receptor and insulinlike growth factor 1 receptor expression predict poor survival in pancreatic ductal adenocarcinoma. *Cancer* 2012;118:3484–3493.
- 17 Tzeng CW, Frolov A, Frolova N, *et al*. EGFR genomic gain and aberrant pathway signaling in pancreatic cancer patients. *J Surg Res* 2007;143:20–26.
- 18 Higginbotham JN, Demory Beckler M, Gephart JD, *et al*. Amphiregulin exosomes increase cancer cell invasion. *Curr Biol* 2011;21:779–786.
- 19 Yotsumoto F, Fukami T, Yagi H, *et al*. Amphiregulin regulates the activation of ERK and Akt through epidermal growth factor receptor and HER3 signals involved in the progression of pancreatic cancer. *Cancer Sci* 2010;101:2351–2360.
- 20 Merchant NB, Rogers CM, Trivedi B, *et al*. Ligand-dependent activation of the epidermal growth factor receptor by secondary bile acids in polarizing colon cancer cells. *Surgery* 2005;138:415–421.
- 21 Bardelli A, Siena S. Molecular mechanisms of resistance to cetuximab and panitumumab in colorectal cancer. *J Clin Oncol* 2010;28:1254–1261.
- 22 Silva CM. Role of STATs as downstream signal transducers in Src family kinase-mediated tumorigenesis. *Oncogene* 2004;23:8017–8023.
- 23 Sun T, Simon I, Moreno V, *et al*. A combined oncogenic pathway signature of BRAF, KRAS and PI3KCA mutation improves colorectal cancer classification and cetuximab treatment prediction. *GUT* 2013;62:540–549.
- 24 De Roock W, Claes B, Bernasconi D, *et al*. Effects of KRAS, BRAF, NRAS, and PIK3CA mutations on the efficacy of cetuximab plus chemotherapy in chemotherapy-refractory metastatic colorectal cancer: a retrospective consortium analysis. *Lancet Oncol* 2010;11:753–762.
- 25 Tol J, Dijkstra JR, Klomp M, *et al*. Markers for EGFR pathway activation as predictor of outcome in

- metastatic colorectal cancer patients treated with or without cetuximab. *Eur J Cancer* 2010;46:1997–2009.
- 26 Lievre A, Blons H, Laurent-Puig P. Oncogenic mutations as predictive factors in colorectal cancer. *Oncogene* 2010;29:3033–3043.
 - 27 Baldus SE, Schaefer KL, Engers R, *et al*. Prevalence and heterogeneity of KRAS, BRAF, and PIK3CA mutations in primary colorectal adenocarcinomas and their corresponding metastases. *Clin Cancer Res* 2010;16:790–799.
 - 28 Immervoll H, Hoem D, Kugarajh K, *et al*. Molecular analysis of the EGFR-RAS-RAF pathway in pancreatic ductal adenocarcinomas: lack of mutations in the BRAF and EGFR genes. *Virchows Arch* 2006;448:788–796.
 - 29 Moore PS, Sipos B, Orlandini S, *et al*. Genetic profile of 22 pancreatic carcinoma cell lines. Analysis of K-ras, p53, p16 and DPC4/Smad4. *Virchows Arch* 2001;439:798–802.
 - 30 Koyama M, Ito M, Nagai H, *et al*. Inactivation of both alleles of the DPC4/SMAD4 gene in advanced colorectal cancers: identification of seven novel somatic mutations in tumors from Japanese patients. *Mutat Res* 1999;406:71–77.
 - 31 Schutte M. DPC4/SMAD4 gene alterations in human cancer, and their functional implications. *Ann Oncol* 1999;10(Suppl 4):56–59.
 - 32 Woodford-Richens KL, Rowan AJ, Gorman P, *et al*. SMAD4 mutations in colorectal cancer probably occur before chromosomal instability, but after divergence of the microsatellite instability pathway. *Proc Natl Acad Sci USA* 2001;98:9719–9723.
 - 33 Su Z, Dias-Santagata D, Duke M, *et al*. A platform for rapid detection of multiple oncogenic mutations with relevance to targeted therapy in non-small-cell lung cancer. *J Mol Diagn* 2011;13:74–84.
 - 34 Team RDC A Language and Environment for Statistical Computing. R Foundation for Statistical Computing: Vienna, Austria, 2012.
 - 35 de Paiva Haddad LB, Patzina RA, Penteadó S, *et al*. Lymph node involvement and not the histopathologic subtype is correlated with outcome after resection of adenocarcinoma of the ampulla of Vater. *J Gastrointest Surg* 2010;14:719–728.
 - 36 Ohchi T, Akagi Y, Kinugasa T, *et al*. Amphiregulin is a prognostic factor in colorectal cancer. *Anticancer Res* 2012;32:2315–2321.
 - 37 Yamada M, Ichikawa Y, Yamagishi S, *et al*. Amphiregulin is a promising prognostic marker for liver metastases of colorectal cancer. *Clin Cancer Res* 2008;14:2351–2356.
 - 38 Li XD, Miao SY, Wang GL, *et al*. Amphiregulin and epiregulin expression in colorectal carcinoma and the correlation with clinicopathological characteristics. *Onkologie* 2010;33:353–358.
 - 39 Kuramochi H, Nakajima G, Kaneko Y, *et al*. Amphiregulin and Epiregulin mRNA expression in primary colorectal cancer and corresponding liver metastases. *BMC Cancer* 2012;12:88.
 - 40 Khambata-Ford S, Garrett CR, Meropol NJ, *et al*. Expression of epiregulin and amphiregulin and K-ras mutation status predict disease control in metastatic colorectal cancer patients treated with cetuximab. *J Clin Oncol* 2007;25:3230–3237.
 - 41 Dong A, Gupta A, Pai RK, *et al*. The human adenocarcinoma-associated gene, AGR2, induces expression of amphiregulin through Hippo pathway co-activator YAP1 activation. *J Biol Chem* 2011;286:18301–18310.
 - 42 Yotsumoto F, Yagi H, Suzuki SO, *et al*. Validation of HB-EGF and amphiregulin as targets for human cancer therapy. *Biochem Biophys Res Commun* 2008;365:555–561.
 - 43 Park JK, Kim MA, Ryu JK, *et al*. Postoperative prognostic predictors of pancreatic ductal adenocarcinoma: clinical analysis and immunoprofile on tissue microarrays. *Ann Surg Oncol* 2012;19:2664–2672.
 - 44 Rego RL, Foster NR, Smyrk TC, *et al*. Prognostic effect of activated EGFR expression in human colon carcinomas: comparison with EGFR status. *Br J Cancer* 2010;102:165–172.
 - 45 Galizia G, Lieto E, Ferraraccio F, *et al*. Prognostic significance of epidermal growth factor receptor expression in colon cancer patients undergoing curative surgery. *Ann Surg Oncol* 2006;13:823–835.
 - 46 Voss JS, Holtegaard LM, Kerr SE, *et al*. Molecular profiling of cholangiocarcinoma shows potential for targeted therapy treatment decisions. *Hum Pathol* 2013;44:1216–1222.
 - 47 Hezel AF, Deshpande V, Zhu AX. Genetics of biliary tract cancers and emerging targeted therapies. *J Clin Oncol* 2010;28:3531–3540.
 - 48 Deshpande V, Nduaguba A, Zimmerman SM, *et al*. Mutational profiling reveals PIK3CA mutations in gallbladder carcinoma. *BMC Cancer* 2011;11:60.
 - 49 Levi S, Urbano-Ispizua A, Gill R, *et al*. Multiple K-ras codon 12 mutations in cholangiocarcinomas demonstrated with a sensitive polymerase chain reaction technique. *Cancer Res* 1991;51:3497–3502.
 - 50 Wood LD, Hruban RH. Pathology and molecular genetics of pancreatic neoplasms. *Cancer J* 2012;18:492–501.
 - 51 Ottenhof NA, de Wilde RF, Maitra A, *et al*. Molecular characteristics of pancreatic ductal adenocarcinoma. *Patholog Res Int* 2011;2011:620601.
 - 52 Hezel AF, Kimmelman AC, Stanger BZ, *et al*. Genetics and biology of pancreatic ductal adenocarcinoma. *Genes Dev* 2006;20:1218–1249.
 - 53 Schultz NA, Roslind A, Christensen IJ, *et al*. Frequencies and prognostic role of KRAS and BRAF mutations in patients with localized pancreatic and ampullary adenocarcinomas. *Pancreas* 2012;41:759–766.
 - 54 Schonleben F, Qiu W, Allendorf JD, *et al*. Molecular analysis of PIK3CA, BRAF, and RAS oncogenes in periampullary and ampullary adenomas and carcinomas. *J Gastrointest Surg* 2009;13:1510–1516.
 - 55 Hoang MP, Murakata LA, Katabi N, *et al*. Invasive papillary carcinomas of the extrahepatic bile ducts: a clinicopathologic and immunohistochemical study of 13 cases. *Mod Pathol* 2002;15:1251–1258.
 - 56 Phipps AI, Buchanan DD, Makar KW, *et al*. BRAF mutation status and survival after colorectal cancer diagnosis according to patient and tumor characteristics. *Cancer Epidemiol Biomarkers Prev* 2012;21:1792–1798.
 - 57 Dienstmann R, Serpico D, Rodon J, *et al*. Molecular profiling of patients with colorectal cancer and matched targeted therapy in phase I clinical trials. *Mol Cancer Ther* 2012;11:2062–2071.
 - 58 Prahallad A, Sun C, Huang S, *et al*. Unresponsiveness of colon cancer to BRAF(V600E) inhibition through feedback activation of EGFR. *Nature* 2012;483:100–103.