

Continuing Medical Education:

Clinical characteristics of responders to intravitreal bevacizumab in central serous chorioretinopathy patients

GA Kim, TH Rim, SC Lee, SH Byeon, HJ Koh, SS Kim and CS Lee

Release date: 8 May 2015; Expiration date: 8 May 2016

This activity has been planned and implemented in accordance with the Essential Areas and policies of the Accreditation Council for Continuing Medical Education through the joint providership of Medscape, LLC and Nature Publishing Group. Medscape, LLC is accredited by the ACCME to provide continuing medical education for physicians.

Medscape, LLC designates this Journal-based CME activity for a maximum of 1 AMA PRA Category 1 Credit(s)[™]. Physicians should claim only the credit commensurate with the extent of their participation in the activity.

All other clinicians completing this activity will be issued a certificate of participation. To participate in this journal CME activity: (1) review the learning objectives and author disclosures; (2) study the education content; (3) take the post-test with a 75% minimum passing score and complete the evaluation at www.medscape.org/journal/eye; (4) view/print certificate.

Learning Objectives

Upon completion of this activity, participants will be able to:

1. Describe short-term and longer-term response to intravitreal bevacizumab in patients with central serous chorioretinopathy, based on a retrospective review
2. Identify factors predicting short-term response to intravitreal bevacizumab in patients with central serous chorioretinopathy
3. Discuss the pathophysiologic and clinical implications of this retrospective review regarding use of intravitreal bevacizumab in patients with central serous chorioretinopathy

Authors/Editors disclosure information

Andrew Lotery has disclosed the following relevant financial relationships: Served as an advisor or consultant for: Allergan, Inc.; Bayer HealthCare Pharmaceuticals; Q Chip; Roche; Novartis Pharmaceuticals Corporation. Served as a speaker or a

member of a speakers bureau for: Bayer HealthCare Pharmaceuticals Novartis Pharmaceuticals Corporation. Received grants for clinical research from: Novartis Pharmaceuticals Corporation
Gyu Ah Kim, MD, has disclosed no relevant financial relationships.
Tyler Hyungtaek Rim, MD, has disclosed no relevant financial relationships.
Sung Chul Lee, MD, has disclosed no relevant financial relationships.
Suk Ho Byeon, MD, has disclosed no relevant financial relationships.
Hyoung Jun Koh, MD, has disclosed the following relevant financial relationships.
Sung Soo Kim, MD, has disclosed no relevant financial relationships.
Christopher Seungkyu Lee, MD, has disclosed no relevant financial relationships.

Journal CME author disclosure information.

Laurie Barclay, MD, has disclosed no relevant financial relationships.

Clinical characteristics of responders to intravitreal bevacizumab in central serous chorioretinopathy patients

GA Kim, TH Rim, SC Lee, SH Byeon, HJ Koh, SS Kim and CS Lee

CLINICAL STUDY

Abstract

Purpose To investigate factors associated with good response to intravitreal bevacizumab (IVB) in central serous chorioretinopathy (CSC) patients.

Methods We retrospectively reviewed 42 eyes of CSC patients of symptom duration more than 3 months who received a single or multiple successive IVBs on an as-needed basis (0.05 ml, 1.25 mg). High responders (HRs) were defined as complete resolution of subretinal fluid (SRF) on spectral domain optical coherence tomography (SD-OCT). Moderate responders (MRs) were defined as SRF resolution of 50–99% of pretreatment volume and poor responders (PRs) as SRF resolution < 50%. Clinical, SD-OCT, fluorescein, and indocyanine green angiography findings were analyzed to find factors associated with HR. Descriptive statistics for all demographic and clinical variables were calculated, and comparisons were made using Wilcoxon's matched-pairs signed-rank test, the Mann-Whitney *U*-test for means with continuous data, Pearson's χ^2 test, and Fisher's exact test for categorical data.

Results The mean number of IVB was 1.9. At postoperative 1 month, there were 10 (24%) HRs, 18 (43%) MRs, and 14 (33%) PRs. At the last follow-up (the mean 8.6 months), there were 25 HRs (60%), 9 MRs (21%), and 8 PRs (19%). Thicker subfoveal choroid ($P = 0.036$), smaller lesion diameter ($P = 0.019$), and better baseline best-corrected visual acuity ($P = 0.002$) predicted HRs at postoperative 1 month. HR at the last follow-up was associated with classic pattern fluorescein angiography finding.

Conclusions Suboptimal effects of IVB on persistent CSC suggest primary IVB on selective cases with better vision, smaller lesion, and thicker choroid at baseline.

Eye (2015) 29, 732–741; doi:10.1038/eye.2015.58; published online 8 May 2015

Introduction

Central serous chorioretinopathy (CSC) is one of the most common macular disorders, characterized by neurosensory retinal detachment and varying degrees of retinal pigment epithelium (RPE) change.¹ The pathogenesis remains poorly understood, but it is generally accepted that stasis, ischemia, and/or inflammation of the inner choroid leads to hyperpermeability of choroidal vasculature, secondary RPE change, and neurosensory retinal detachment.^{2–5} A variety of factors have been associated with CSC, including preceding stressful event, type A personality, elevated levels of corticosteroid, and genetic susceptibility.^{6–8} Spontaneous resolution of neurosensory retinal detachment was found in ~90% of patients, but some patients exhibit persistent or recurrent CSC, and never achieve full visual recovery. Various treatments, including focal photocoagulation, photodynamic therapy (PDT), anti-vascular endothelial growth factor (VEGF) intravitreal injections, corticosteroid antagonists, and acetazolamide have been used to promote the remission of persistent or recurrent CSC.^{9–14}

Intravitreal bevacizumab (IVB), a recombinant humanized monoclonal anti-VEGF antibody, has been reported to be effective in CSC patients with symptom durations over 3 months.^{9,15–20} In acute CSC of <3 months symptom duration,

The Institute of Vision Research, Department of Ophthalmology, Yonsei University College of Medicine, Shinchon Severance Hospital, Seoul, South Korea

Correspondence: CS Lee, Institute of Vision Research, Department of Ophthalmology, Yonsei University College of Medicine, 50 Yonsei-ro, Seodaemun-gu, Seoul 120-752, South Korea
Tel: +82 2 2228 3570;
Fax: +82 2 312 0541.
E-mail: SKLEE219@yuhs.ac

Received: 27 August 2014
Accepted in revised form: 12 February 2015
Published online: 8 May 2015

Partly presented at the 2013 Association for Research in Vision and Ophthalmology (ARVO) Annual Meeting, May 2013 Seattle, WA, USA.

IVB may not result in therapeutic benefits compared with simply waiting for spontaneous resolution.^{21,22} It is not clear why and how IVB induces the absorption of subretinal fluid (SRF) in CSC. Anti-VEGF activities, including antiangiogenic and antipermeable properties of bevacizumab, have been proposed as its general mechanism of action. But aqueous VEGF is not significantly elevated in eyes with CSC.^{16,23–25} Moreover, there appears to be significant individual variation in treatment responses to IVB.^{9,20} CSC encompasses a wide range of patients with varying degrees and patterns of angiographical and tomographical manifestations. Previous studies have validated the general efficacy and safety of IVB for CSC, but it is largely unknown what factors would predict favorable or unfavorable response to this treatment.

In the current study, we therefore investigated clinical outcomes of a single or multiple successive IVBs for treatment-naïve CSC patients, with no previous treatment and disease duration more than 3 months, focusing on the clinical, angiographical, and tomographical prognostic factors associated with complete resolution of SRF.

Materials and methods

Design and study population

We retrospectively reviewed the medical charts of 42 eyes of 42 patients with persistent CSC of more than 3 months duration, treated with IVB (0.05 ml, 1.25 mg) at Severance Hospital, Yonsei University College of Medicine, from November 2009 to February 2014. Patients underwent comprehensive ophthalmologic examinations, including measurements of best-corrected visual acuity (BCVA), indirect ophthalmoscope, fundus photography, fluorescein angiography (FA), and spectral domain optical coherence tomography (SD-OCT) with enhanced depth imaging optical coherence tomography (EDI-OCT). The BCVA was recorded using the Snellen chart and was converted to the logarithm of the minimum angle of resolution (LogMAR) equivalents. An ancillary examination included use of indocyanine green angiography (ICGA). Criteria for exclusion were as follows: (1) patients who received any ocular or systemic treatment for CSC before IVB, such as laser photocoagulation, PDT, or systemic carbonic anhydrase inhibitor, (2) patients who had coexisting macular conditions that could induce SRF collection (eg, severe epiretinal membrane or definite vitreomacular traction, extensive macular ischemic changes, or age-related macular degeneration), (3) patients on long-term local or systemic corticosteroid treatment, which could have affected the occurrence, treatment response, and recurrence of CSC, and (4) patients with spherical

equivalence $>+6.0$ or <-6.0 D. All the research and measurements adhered to the tenets of the Declaration of Helsinki, and the study was approved by the local Institutional Review Board/Ethics Committee.

FA and ICGA

FA and ICGA, with a confocal scanning laser ophthalmoscope, HRA2 (Heidelberg Engineering, Heidelberg, Germany), were analyzed by the primary investigator and an experienced retina specialist (GAK, CSL). The high-speed mode (resolution of 768×768 pixels), and a frame size of $30 \times 30^\circ$ with 3 mm scan depth to attain $10 \mu\text{m}/\text{pixel}$ resolution, were selected. Before dye injection, red-free images, preinjection images, and autofluorescent images were taken. The FA findings with clinical ophthalmic examination were classified as either classic CSC or diffuse retinal pigment epitheliopathy (DRPE).²⁶ Classic CSC was defined as focal or multifocal detachments of the neurosensory retina, or RPE with single or multifocal areas of leakage at late phase on FA. DRPE was defined as geographic areas of atrophy and mottling of RPE with slow, subtle leakage on FA. Distance (μm) between the fovea center and the nearest leakage was measured manually in FA images.

ICGA images were analyzed for the presence of choroidal filling delay, choroidal hyperpermeability, and punctate hyperfluorescence. Choroidal filling delay was evaluated in the early-phase ICGA images, whereas choroidal hyperpermeability (focal areas of hyperfluorescence with blurred margins) and punctate hyperfluorescent spots were evaluated in the mid/late-phase ICGA images, as described previously.^{2,27}

Optical coherence tomography

SD-OCT (Spectralis; Heidelberg Engineering), with automatic real-time tracking that could achieve data with acquisition rates of up to 40 000 axial scans/s, was used in this study. Multiple raster scans (covering $20 \times 15^\circ$, multiple horizontal scans of $119 \mu\text{m}$ spacing, and at least 37 B scans) were performed. In those areas of interest in FA, raster scans of $30 \mu\text{m}$ spacing were additionally taken. Real-time averaging of multiple frames (at least 15 frames in raster scans) and noise reduction software were used in raster scans. Horizontal or vertical cross-sectional scans crossing the foveal center were also performed (maximal noise reduction with averaging of 100 frames). After confinement of lesion boundaries as basal areas of the detached retina, we measured the greatest linear diameter (GLD) manually, using calipers provided by the software of the Heidelberg system. Likewise, the height of the SRF was defined as the greatest distance from RPE to the border of the detached neurosensory retina, which was

also measured manually within an area from 3 mm nasal and 3 mm temporal from the center of the fovea. EDI-OCT was used to measure subfoveal choroidal thickness from the outer portion of the hyperreflective line corresponding to the RPE, to the inner surface of the sclera at the center of the fovea.²⁸ Measurements of the GLD, SRF height, and subfoveal choroidal thickness are described in Figure 1. The central macular thickness in nine standard, early treatment diabetic retinopathy study (ETDRS) macular-grid subfields was calculated using the bundled Heidelberg software. The ETDRS grid was manually placed, to be centered on the fovea. Volumetric analysis of SRF was also performed using a built-in segmentation-modifying tool in the same manner as a previous study.²⁹

Outcome variables

Effects of IVB were evaluated by primary outcome variables including BCVA, GLD, SRF height, SRF volume, central macular thickness, and secondary outcome variables including subfoveal choroidal thickness. High responders (HRs) were defined as patients who achieved complete resolution of SRF on SD-OCT following IVB. Moderate responders (MRs) included patients whose SRF volume decreased more than 50% from the pretreatment volume, but not completely on SD-OCT following IVB. Poor responders (PRs) were defined as patients whose SRF volume decreased <50% of pretreatment volume on SD-OCT following IVB. Statistical analysis was used to correlate demographic, angiographic, and topographic factors that were associated with complete resolution of SRF after IVB. These factors included demographic characteristics (age, sex, disease duration before injection, spherical equivalent, and visual acuity), FA features (CSC type and distance from fovea to the nearest leakage site),

ICGA features (presence of choroidal hyperpermeability, choroidal filling delay, and punctate hyperfluorescent spots), and SD-OCT findings (GLD, SRF height, SRF volume, central macular thickness, and subfoveal choroidal thickness).

Statistical analysis

Descriptive statistics for all demographic and clinical variables were calculated, and comparisons were made using Wilcoxon's matched-pairs signed-rank test, the Mann-Whitney *U*-test for means with continuous data, Pearson's χ^2 test, and Fisher's exact test for categorical data. Statistical analyses were performed using SPSS 18.0 for windows (SPSS/IBM Corporation, Chicago, IL, USA). Differences with $P < 0.05$ were considered statistically significant.

Results

Forty-two eyes of 42 subjects were included. The mean age was 49.4 ± 11.1 years. Twenty-six (62%) patients were men. The mean duration of symptoms was 6.8 ± 10.5 months. During the mean follow-up of 8.6 ± 7.7 months, the mean number of IVBs was 1.9 ± 0.8 . None of the eyes developed serious injection-related complications such as endophthalmitis. At last follow-up, there were 25 (60%) patients with complete resolution (HR) of SRF, 9 (21%) patients with moderate response (MR), and 8 (19%) patients with poor response (PR). The mean initial LogMAR BCVA was 0.35 ± 0.34 (Snellen equivalent of 0.45), which did not show significant improvement at the last follow-up (LogMAR 0.32 ± 0.36 or Snellen equivalent of 0.48; $P = 0.359$). Despite the lack of visual improvement, GLD of SRF significantly decreased by 73.1% ($P < 0.001$), SRF height by 79.6% ($P < 0.001$), SRF volume by 81.3% ($P < 0.001$), central

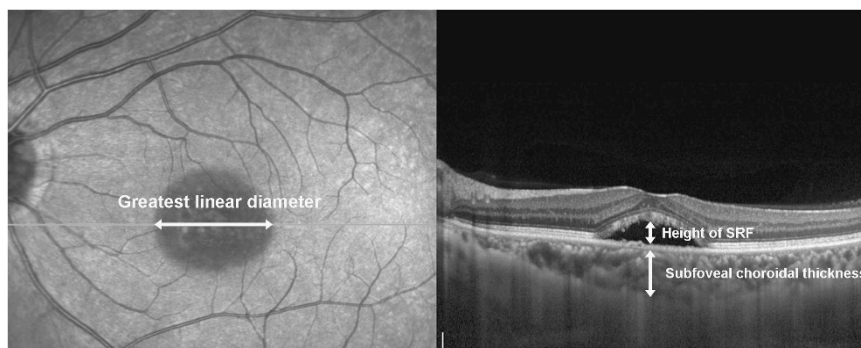

Figure 1 Measurements of the greatest linear diameter, subfoveal choroidal thickness, and height of SRF. On SD-OCT, the greatest linear diameter of lesion boundaries, as basal area of detached retina, was measured (left). Also, the height of SRF was defined as the greatest distance from the retinal pigment epithelium (RPE) to the border of the detached neurosensory retina, within an area from 3 mm nasal and 3 mm temporal from the center of the fovea (right). Subfoveal choroidal thickness was measured from the RPE to the inner surface of the sclera within an area at the center of the fovea, on enhanced depth imaging optical coherence tomography (EDI-OCT) (right).

Table 1 Changes in outcome variables when evaluating effects of intravitreal bevacizumab from baseline to last visit ($n = 42$)

	Baseline	At 1 month after the first IVB	P-value ^a	Last visit ^b	P-value ^a
BCVA (LogMAR)	0.35 ± 0.34	0.38 ± 0.37	0.699	0.32 ± 0.36	0.359
SRF GLD (μm)	3203.738 ± 1058.801	1987.452 ± 1715.729	<0.001	860.929 ± 1233.122	<0.001
SRF height (μm)	213.429 ± 101.014	88.071 ± 85.585	<0.001	43.524 ± 79.750	<0.001
Central macular thickness (μm)	428.952 ± 107.105	298.122 ± 84.105	<0.001	268.786 ± 83.562	<0.001
SRF volume (mm ³)	0.987 ± 0.776	0.483 ± 0.752	<0.001	0.185 ± 0.480	<0.001
Subfoveal choroidal thickness (μm)	419.588 ± 135.203	422.057 ± 135.625	0.074	400.211 ± 120.691	0.008

Abbreviations: BCVA, best corrected visual acuity; GLD, greatest linear diameter; IVB, intravitreal bevacizumab; SRF, subretinal fluid; LogMAR, logarithm of minimal angle of resolution. ^aCompared with baseline using Wilcoxon's matched-pairs signed-rank test. ^bMean number of injections was 1.9 ± 0.8 during the mean follow-up of 8.6 ± 7.7 months.

macular thickness by 37.3% ($P < 0.001$), and subfoveal choroidal thickness by 4.6% ($P = 0.008$) (Table 1). Subgroup analysis showed that visual improvement was seen in the HR group only (LogMAR BCVA of 0.30 ± 0.30 to 0.20 ± 0.28; $P = 0.015$). The recurrence after complete SRF resolution occurred in 8 (44.4%) patients at various intervals between 1.25 and 24 months.

We further analyzed the clinical outcome at 1 month after the first IVB to better understand the short-term effect of bevacizumab on CSC patients. After a single session of IVB, 10 (24%) patients achieved HR, whereas 18 (43%) patients showed MR, and 14 (33%) patients showed PR. Overall, there was no visual improvement (LogMAR BCVA of 0.35 ± 0.34 to 0.38 ± 0.37; $P = 0.699$). However, GLD of SRF significantly decreased by 38.0% ($P < 0.001$), SRF height by 58.7% ($P < 0.001$), SRF volume by 51.1% ($P < 0.001$), and central macular thickness by 30.5% ($P < 0.001$). Subfoveal choroidal thickness did not change (Table 1). Of the 18 MRs, 11 patients received a second IVB, which resulted in 7 (64%) HR, 1 (9%) MR, and 3 (27%) PR after 1 month. Of the 14 PRs after the first IVB, 8 patients received the second IVB, which resulted in 1 (12.5%) HR, 2 (25%) MR, and 5 (62.5%) PR.

Analysis of demographic, angiographic, and topographic features was conducted between HR and MR/PR patients (Table 2). Better initial BCVA ($P = 0.002$), smaller GLD of SRF ($P = 0.019$), and thicker subfoveal choroidal thickness ($P = 0.036$) predicted complete resolution of SRF at 1 month after a single session of IVB. The only FA type of classic CSC was associated with complete resolution of SRF at final follow-up with marginal statistical significance ($P = 0.041$). Examples of association of thicker subfoveal choroidal thickness with favorable response to IVB at postoperative 1 month as opposed to thin subfoveal choroidal thickness are displayed in Figures 2 and 3.

Discussion

CSC usually resolves spontaneously within 3 months,³⁰ but because the neurosensory detachment can cause

significant photoreceptor damage and/or RPE atrophy, treatments such as focal laser photocoagulation or PDT have long been applied to CSC with persistent SRF. PDT has shown favorable outcomes in chronic CSC patients, but it can result in significant complications such as choroidal ischemia and RPE atrophy.^{31,32} Focal laser photocoagulation is an effective treatment option, but it is difficult to apply laser treatment if the leakage point is close to the fovea or subtle as in DRPE-type CSC. In addition, iatrogenic choroidal neovascularization is a worrisome complication of focal laser treatment.^{1,33} IVB can be an attractive option as an initial treatment for chronic CSC, and in recent studies has shown varying degrees of efficacy without serious complications.^{9,15,17–20}

In the present study, 24% of CSC patients with persistent SRF showed complete resolution of SRF within 1 month after a single session of IVB. At the mean follow-up of 8.6 months, 60% of patients achieved complete resolution with mean IVBs of 1.9. Lim and Kim⁹ have reported a higher rate of complete SRF resolution after IVB of CSC patients, with symptom duration more than 3 months as 57.5% within 1 month, and 82.5% within 3 months following the first IVB. The reason for this difference is not clear, but our study may have included patients with more chronic disease, as the baseline BCVA was slightly lower (LogMAR 0.35 vs 0.25) and the mean symptom duration was slightly longer in our study (6.8 vs 3.6 months for the resolution group, and 4.2 months for the persistent group).

We found that thicker subfoveal choroid, smaller GLD of SRF, and better initial BCVA predicted complete resolution of SRF following single IVB treatment. Considering the high self-remission rate of CSC and short half-life of bevacizumab that remains in the eye for 4 to 6 weeks,^{34,35} we chose to analyze clinical results at 1 month after single IVB treatment. Association between thicker choroid and better treatment response to bevacizumab in CSC was an interesting finding and, to the best of knowledge, has not been reported. This finding is in agreement with the study by Lim and Kim⁹ that reported a higher rate of CSC resolution in groups with more

Table 2 Clinical features associated with response to intravitreal bevacizumab at postoperative 1 month and at last visit

	Overall	At 1 month after the first IVB			At the last visit		
		CR group (n = 10)	NCR group (n = 32)	P-value	CR group (n = 25)	NCR group (n = 17)	P-value
<i>Demography</i>							
Age (years)	49.4 ± 11.1	45.4 ± 7.8	50.6 ± 11.7	0.101 ^a	47.5 ± 9.2	52.1 ± 13.1	0.298 ^a
Male/female	26/16	7/3	19/13	0.715 ^b	16/9	10/7	0.757 ^c
Symptom duration (months)	6.8 ± 10.5	6.7 ± 7.3	6.8 ± 11.4	0.336 ^a	7.0 ± 8.7	6.4 ± 13.0	0.286 ^a
Spherical equivalent (diopters)	-0.45 ± 1.15	-0.28 ± 1.27	-0.52 ± 1.13	0.950 ^a	-0.38 ± 1.19	-0.52 ± 1.15	0.823 ^a
BCVA at baseline (LogMAR)	0.3 ± 0.3	0.1 ± 0.1	0.4 ± 0.4	0.002 ^a	0.3 ± 0.3	0.4 ± 0.4	0.424 ^a
<i>FA features</i>							
Classic/DRPE	27/12	5/5	22/7	0.232 ^b	19/4	8/8	0.041 ^b
From leakage to fovea (μm)	796.6 ± 484.1	886.8 ± 644.2	766.5 ± 429.1	0.747 ^a	752.1 ± 339.4	866.4 ± 660.6	0.936 ^a
<i>ICGA features (presence/absence)</i>							
Choroidal hyperpermeability	22/0	5/0	17/0	NA	9/0	13/0	NA
Choroidal filling delay	16/6	5/0	11/6	0.266 ^b	6/3	10/3	0.655 ^b
Punctate hyperfluorescence	17/5	3/2	14/3	0.548 ^b	5/4	12/1	0.116 ^b
<i>SD-OCT features (μm)</i>							
SRF GLD	3203.7 ± 1058.8	2587.7 ± 893.2	3396.3 ± 1044.2	0.019 ^a	3232.1 ± 1163.2	3162.1 ± 916.5	0.929 ^a
SRF height	213.4 ± 101.0	168.8 ± 76.0	227.4 ± 104.8	0.090 ^a	214.7 ± 105.7	211.6 ± 96.8	0.888 ^a
SRF volume (mm ³)	1.0 ± 0.8	0.7 ± 0.5	1.1 ± 0.8	0.090 ^a	1.0 ± 0.8	1.0 ± 0.8	0.798 ^a
Central macular thickness	429.0 ± 107.1	395.5 ± 73.1	439.4 ± 114.7	0.199 ^a	426.1 ± 102.2	433.2 ± 117.1	0.858 ^a
Subfoveal choroidal thickness	419.6 ± 135.2	492.9 ± 96.9	389.0 ± 138.7	0.036 ^a	433.3 ± 123.9	402.3 ± 150.9	0.405 ^a

Abbreviations: BCVA, best corrected visual acuity; CR, complete resolution of subretinal fluid; DRPE, diffuse retinal pigment epitheliopathy; FA, fluorescein angiography; GLD, greatest linear diameter; ICGA, indocyanine green angiography; LogMAR, logarithm of minimal angle of resolution; NA, not available; NCR, no complete resolution of subretinal fluid; SD-OCT, spectral domain optical coherence tomography; SRF, subretinal fluid. ^aMann–Whitney *U*-test. ^bFisher's exact test. ^cPearson's χ^2 test.

intense hyperfluorescence or choroidal vascular hyperpermeability on ICGA after IVB. Choroidal thickness is related to choroidal vascular hyperpermeability in CSC,³⁶ so a thicker choroid may indicate prominent choroidal vascular hyperpermeability. It has been hypothesized that IVB results in SRF resolution in CSC by decreasing choroidal hyperpermeability, which subsequently decreases leakage at the RPE.^{19,23,37} Electron microscopic studies in rat and rabbits demonstrated that IVB can reduce fenestrations of choriocapillaris,^{38,39} but anti-VEGF drugs (bevacizumab, ranibizumab) had minimal effects on permeability or selectivity of RPE tight junctions.⁴⁰ Choroidal hyperpermeability was present in all cases with available ICGA images in the present study, but we did not show the intensity of hyperfluorescence, owing to difficulty in grouping with a certain level of objectivity. In addition, choroidal thickness measured on EDI-OCT is a noninvasive and more objective measurement, which may have more clinical values. Other ICGA features of CSC, including the presence of punctate hyperfluorescence and choroidal filling delay, were not

associated with treatment response to IVB in the present study.

There have yet been no established treatment schemes of IVB for idiopathic persistent CSC. Because single IVB treatment resulted in only a 24% rate of complete resolution, it is advisable to consider IVB selectively as a primary treatment for persistent CSC with good BCVA, small GLD, and thicker choroid. If the response was moderate, successive IVB treatments could be considered, as we found a 64% rate of complete resolution in these cases. However, if the response is poor after the first IVB, successive IVB treatments would not be a good choice, and other options such as PDT or focal laser photocoagulation should be considered. The relatively high recurrence rate of 44.4% suggests that IVB may not have as long-lasting effect as PDT, and that patients should therefore be monitored for recurrence on a regular basis.⁴¹

Retrospective design, lack of control groups, and the lack of controlled treatment criteria are important limitations of the current study. Several study parameters, including the distance from fovea to the nearest leakage site, GLD and height of SRF, and subfoveal choroidal

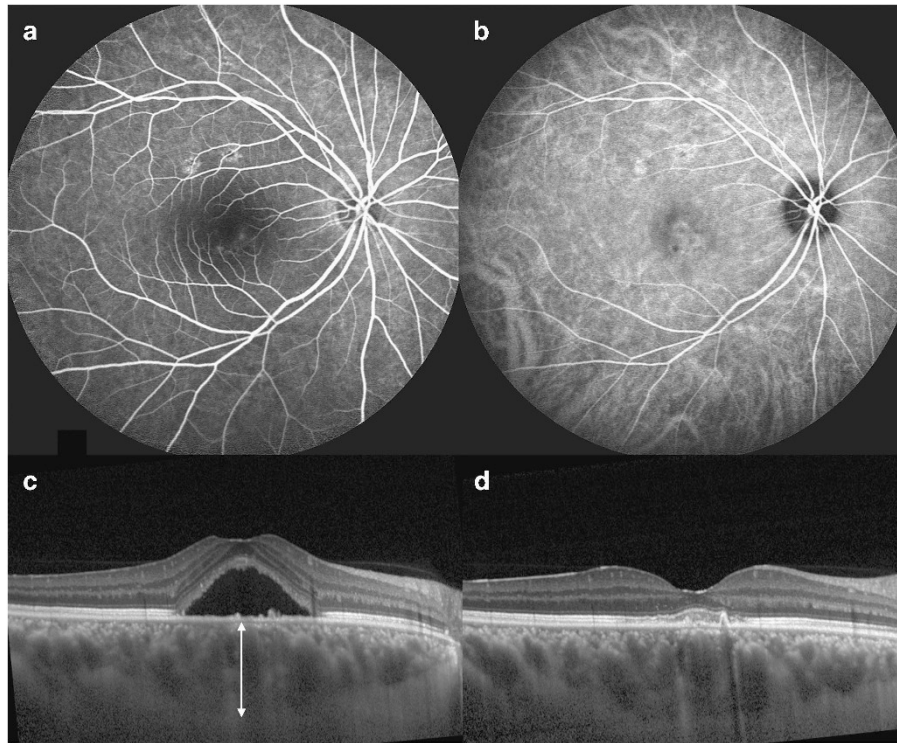

Figure 2 A 35-year-old man with central serous chorioretinopathy (CSC) who showed high response after single intravitreal bevacizumab treatment. Fluorescein angiography (a), indocyanine green angiography (b), and SD-OCT at baseline with thick choroid (614 μm , white arrow) (c). Complete resolution of SRF was noted at 1 month after intravitreal bevacizumab (d).

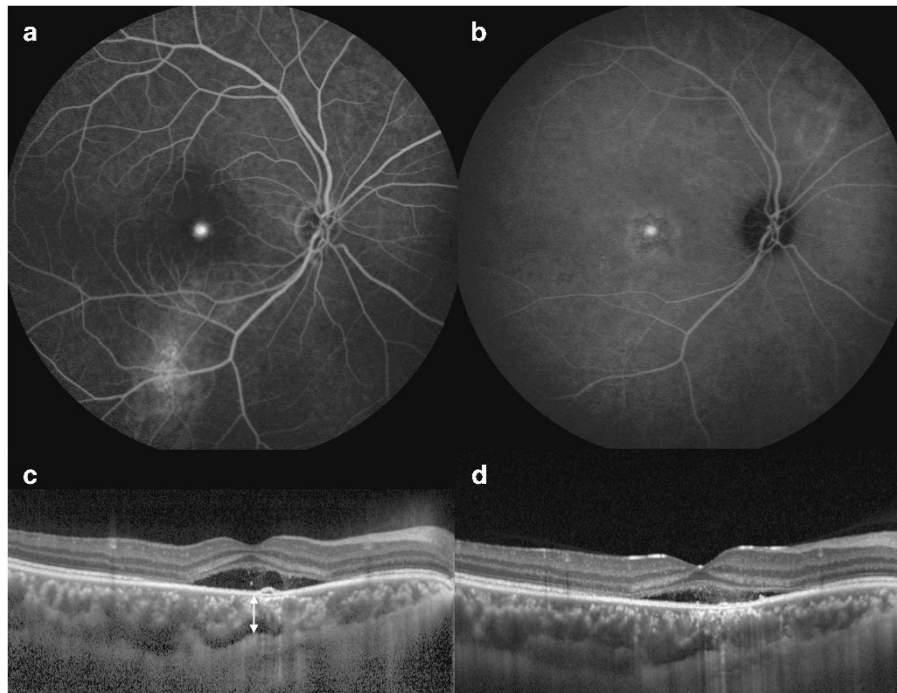

Figure 3 A 30-year-old man with CSC demonstrating poor response after single intravitreal bevacizumab treatment. Fluorescein angiography (a), indocyanine green angiography (b), SD-OCT at baseline with relatively thin choroid (289 μm , white arrow) (c). Slightly decreased, but remaining SRF was noted at 1 month after intravitreal bevacizumab (d).

thickness were measured manually, owing to the absence of automated software. Despite these limitations, we demonstrated that favorable short-term response to IVB in CSC could be predicted in eyes with thicker subfoveal choroid, smaller lesion size, and better BCVA at baseline. This finding and our clinical results may aid clinicians to better select and schedule treatment plans in managing chronic CSC patients.

Summary

What was known before

- IVB has been reported to be effective in CSC patients with symptom durations over 3 months.
- CSC encompasses a wide range of patients with varying degrees and patterns of angiographical and tomographical manifestations.
- There appears to be significant individual variation in treatment responses to IVB.

What this study adds

- Thicker subfoveal choroid, smaller lesion size, and better visual acuity at baseline predicted favorable short-term response to IVB in CSC patients.

Conflict of interest

One of the authors, Dr Hyoung Jun Koh, has financial conflict about ranibizumab. He has received grants for clinical research from Novartis, served as an advisor for Novartis, Bayer, and Allergan, and served as a speaker for Santen. The other authors have no proprietary or commercial interest in any materials discussed in this article.

References

- 1 Wang M, Munch IC, Hasler PW, Prunte C, Larsen M. Central serous chorioretinopathy. *Acta Ophthalmol* 2008; **86**(2): 126–145.
- 2 Prunte C. Indocyanine green angiographic findings in central serous chorioretinopathy. *Int Ophthalmol* 1995; **19**(2): 77–82.
- 3 Prunte C, Flammer J. Choroidal capillary and venous congestion in central serous chorioretinopathy. *Am J Ophthalmol* 1996; **121**(1): 26–34.
- 4 Hayashi K, Hasegawa Y, Tokoro T. Indocyanine green angiography of central serous chorioretinopathy. *Int J Ophthalmol* 1986; **9**(1): 37–41.
- 5 Yannuzzi LA. Central serous chorioretinopathy: a personal perspective. *Am J Ophthalmol* 2010; **149**(3): 361–363.
- 6 Bouzas EA, Karadimas P, Pournaras CJ. Central serous chorioretinopathy and glucocorticoids. *Surv Ophthalmol* 2002; **47**(5): 431–448.
- 7 Weenink AC, Borsje RA, Oosterhuis JA. Familial chronic central serous chorioretinopathy. *Ophthalmologica* 2001; **215**(3): 183–187.
- 8 Yannuzzi LA. Type A behavior and central serous chorioretinopathy. *Trans Am Ophthalmol Soc* 1986; **84**: 799–845.
- 9 Lim JW, Kim MU. The efficacy of intravitreal bevacizumab for idiopathic central serous chorioretinopathy. *Graefes Arch Clin Exp Ophthalmol* 2011; **249**(7): 969–974.
- 10 Ruiz-Moreno JM, Lugo FL, Armada F, Silva R, Montero JA, Arevalo JF *et al*. Photodynamic therapy for chronic central serous chorioretinopathy. *Acta Ophthalmol* 2010; **88**(3): 371–376.
- 11 Yannuzzi LA, Slakter JS, Gross NE, Spaide RF, Costa D, Huang SJ *et al*. Indocyanine green angiography-guided photodynamic therapy for treatment of chronic central serous chorioretinopathy: a pilot study. *Retina* 2003; **23**(3): 288–298.
- 12 Burumcek E, Mudun A, Karacorlu S, Arslan MO. Laser photocoagulation for persistent central serous retinopathy: results of long-term follow-up. *Ophthalmology* 1997; **104**(4): 616–622.
- 13 Pikkell J, Beiran I, Ophir A, Miller B. Acetazolamide for central serous retinopathy. *Ophthalmology* 2002; **109**(9): 1723–1725.
- 14 Nielsen JS, Jampol LM. Oral mifepristone for chronic central serous chorioretinopathy. *Retina* 2011; **31**(9): 1928–1936.
- 15 Artunay O, Yuzbasioglu E, Rasier R, Sengul A, Bahcecioglu H. Intravitreal bevacizumab in treatment of idiopathic persistent central serous chorioretinopathy: a prospective, controlled clinical study. *Curr Eye Res* 2010; **35**(2): 91–98.
- 16 Huang WC, Chen WL, Tsai YY, Chiang CC, Lin JM. Intravitreal bevacizumab for treatment of chronic central serous chorioretinopathy. *Eye (Lond)* 2009; **23**(2): 488–489.
- 17 Inoue M, Kadonosono K, Watanabe Y, Kobayashi S, Yamane S, Arakawa A. Results of one-year follow-up examinations after intravitreal bevacizumab administration for chronic central serous chorioretinopathy. *Ophthalmologica* 2011; **225**(1): 37–40.
- 18 Lee ST, Adelman RA. The treatment of recurrent central serous chorioretinopathy with intravitreal bevacizumab. *J Ocul Pharmacol Ther* 2011; **27**(6): 611–614.
- 19 Lim SJ, Roh MI, Kwon OW. Intravitreal bevacizumab injection for central serous chorioretinopathy. *Retina* 2010; **30**(1): 100–106.
- 20 Schaal KB, Hoeh AE, Scheuerle A, Schuett F, Dithmar S. Intravitreal bevacizumab for treatment of chronic central serous chorioretinopathy. *Eur J Ophthalmol* 2009; **19**(4): 613–617.
- 21 Seong HK, Bae JH, Kim ES, Han JR, Nam WH, Kim HK. Intravitreal bevacizumab to treat acute central serous chorioretinopathy: short-term effect. *Ophthalmologica* 2009; **223**(5): 343–347.
- 22 Lim JW, Ryu SJ, Shin MC. The effect of intravitreal bevacizumab in patients with acute central serous chorioretinopathy. *Korean J Ophthalmol* 2010; **24**(3): 155–158.
- 23 Torres-Soriano ME, Garcia-Aguirre G, Kon-Jara V, Ustariz-Gonzales O, Abraham-Marin M, Ober MD *et al*. A pilot study of intravitreal bevacizumab for the treatment of central serous chorioretinopathy [case reports]. *Graefes Arch Clin Exp Ophthalmol* 2008; **246**(9): 1235–1239.
- 24 Shin MC, Lim JW. Concentration of cytokines in the aqueous humor of patients with central serous chorioretinopathy. *Retina* 2011; **31**(9): 1937–1943.
- 25 Lim JW, Kim MU, Shin MC. Aqueous humor and plasma levels of vascular endothelial growth factor and interleukin-8

- in patients with central serous chorioretinopathy. *Retina* 2010; **30**(9): 1465–1471.
- 26 Lee CS, Kang EC, Lee KS, Byeon SH, Koh HJ, Lee SC. Central serous chorioretinopathy after renal transplantation. *Retina* 2011; **31**(9): 1896–1903.
- 27 Tsujikawa A, Ojima Y, Yamashiro K, Ooto S, Tamura H, Nakagawa S *et al*. Punctate hyperfluorescent spots associated with central serous chorioretinopathy as seen on indocyanine green angiography. *Retina* 2010; **30**(5): 801–809.
- 28 Margolis R, Spaide RF. A pilot study of enhanced depth imaging optical coherence tomography of the choroid in normal eyes. *Am J Ophthalmol* 2009; **147**(5): 811–815.
- 29 Ahn SE, Oh J, Oh JH, Oh IK, Kim SW, Huh K. Three-dimensional configuration of subretinal fluid in central serous chorioretinopathy. *Invest Ophthalmol Vis Sci* 2013; **54**(9): 5944–5952.
- 30 Gass JD. Pathogenesis of disciform detachment of the neuroepithelium. *Am J Ophthalmol* 1967; **63**(3): Suppl 1–139.
- 31 Schmidt-Erfurth U, Laqua H, Schlotzer-Schrehard U, Viestenz A, Naumann GO. Histopathological changes following photodynamic therapy in human eyes. *Arch Ophthalmol* 2002; **120**(6): 835–844.
- 32 Koytak A, Erol K, Coskun E, Asik N, Ozturk H, Ozerturk Y. Fluorescein angiography-guided photodynamic therapy with half-dose verteporfin for chronic central serous chorioretinopathy. *Retina* 2010; **30**(10): 1698–1703.
- 33 Nomura Y, Obata R, Yanagi Y. Intravitreal bevacizumab for iatrogenic choroidal neovascularization due to laser photocoagulation in central serous chorioretinopathy. *Jpn J Ophthalmol* 2012; **56**(3): 245–249.
- 34 Krohne TU, Eter N, Holz FG, Meyer CH. Intraocular pharmacokinetics of bevacizumab after a single intravitreal injection in humans. *Am J Ophthalmol* 2008; **146**(4): 508–512.
- 35 Diabetic Retinopathy Clinical Research N, Scott IU, Edwards AR, Beck RW, Bressler NM, Chan CK *et al*. A phase II randomized clinical trial of intravitreal bevacizumab for diabetic macular edema. *Ophthalmology* 2007; **114**(10): 1860–1867.
- 36 Jirarattanasopa P, Ooto S, Tsujikawa A, Yamashiro K, Hangai M, Hirata M *et al*. Assessment of macular choroidal thickness by optical coherence tomography and angiographic changes in central serous chorioretinopathy. *Ophthalmology* 2012; **119**(8): 1666–1678.
- 37 Li XJ, Zhang JS. Intravitreal bevacizumab injection for chronic central serous chorioretinopathy. *Chin Med J (Engl)* 2010; **123**(15): 2145–2147.
- 38 Peters S, Heiduschka P, Julien S, Ziemssen F, Fietz H, Bartz-Schmidt KU *et al*. Ultrastructural findings in the primate eye after intravitreal injection of bevacizumab. *Am J Ophthalmol* 2007; **143**(6): 995–1002.
- 39 Shimomura Y, Hirata A, Ishikawa S, Okinami S. Changes in choriocapillaris fenestration of rat eyes after intravitreal bevacizumab injection. *Graefes Arch Clin Exp Ophthalmol* 2009; **247**(8): 1089–1094.
- 40 Peng S, Adelman RA, Rizzolo LJ. Minimal effects of VEGF and anti-VEGF drugs on the permeability or selectivity of RPE tight junctions. *Invest Ophthalmol Vis Sci* 2010; **51**(6): 3216–3225.
- 41 Yamashita A, Shiraga F, Shiragami C, Shirakata Y, Fujiwara A. Two-year results of reduced-fluence photodynamic therapy for polypoidal choroidal vasculopathy. *Am J Ophthalmol* 2013; **155**(1): 96–102.

Clinical characteristics of responders to intravitreal bevacizumab in central serous chorioretinopathy patients

To obtain credit, you should first read the journal article. After reading the article, you should be able to answer the following, related, multiple choice questions. To complete the questions (with a minimum 75% passing score) and earn continuing medical education (CME) credit, please go to www.medscape.org/journal/eye. Credit cannot be obtained for tests completed on paper, although you may use the worksheet below to keep a record of your answers.

You must be a registered user on Medscape.org. If you are not registered on Medscape.org, please click on the new users: Free Registration link on the left hand side of the website to register.

Only one answer is correct for each question. Once you successfully answer all post-test questions you will be able to view and/or print your certificate. For questions regarding the content of this activity, contact the accredited provider,

CME@medscape.net. For technical assistance, contact CME@webmd.net.

American Medical Association's Physician's Recognition Award (AMA PRA) credits are accepted in the US as evidence of participation in CME activities. For further information on this award, please refer to <http://www.ama-assn.org/ama/pub/about-ama/awards/ama-physicians-recognition-award.page>. The AMA has determined that physicians not licensed in the US who participate in this CME activity are eligible for *AMA PRA Category 1 Credits™*. Through agreements that the AMA has made with agencies in some countries, AMA PRA credit may be acceptable as evidence of participation in CME activities. If you are not licensed in the US, please complete the questions online, print the AMA PRA CME credit certificate and present it to your national medical association for review.

1. Your patient is a 68-year-old man with central serous chorioretinopathy (CSC). According to the retrospective review by Kim and colleagues, which of the following statements about short-term and longer-term response to intravitreal bevacizumab (IVB) in patients with CSC is *correct*?
 - A At 1 month, approximately half of patients were high responders
 - B At the last follow-up, more than three-quarters of patients were high responders
 - C Mean number of IVB treatments was 4
 - D High responders were defined as patients with complete resolution of subretinal fluid on spectral domain optical coherence tomography
2. According to the retrospective review by Kim and colleagues, which of the following statements factors is *most* likely to predict good short-term response to IVB in patients with CSC?
 - A Thinner subfoveal choroid
 - B Larger lesion size
 - C Better visual acuity at baseline
 - D Punctate hyperfluorescence and choroidal filling delay on indocyanine green angiography
3. According to the retrospective review by Kim and colleagues, which of the following statements about pathophysiology and clinical implications regarding

the use of IVB in patients with CSC would *most* likely be correct?

- A IVB may help resolve subretinal fluid in CSC by decreasing choroidal hyperpermeability, which subsequently decreases leakage at the retinal pigment epithelium
- B The study proves that IVB should be the gold-standard, first-line therapy for CSC
- C Patients with poor response after the first IVB should have successive IVB treatments
- D The effect of IVB lasts as long as that of photodynamic therapy (PDT)

Activity evaluation

1. The activity supported the learning objectives.				
Strongly disagree				Strongly agree
1	2	3	4	5
2. The material was organized clearly for learning to occur.				
Strongly disagree				Strongly agree
1	2	3	4	5
3. The content learned from this activity will impact my practice.				
Strongly disagree				Strongly agree
1	2	3	4	5
4. The activity was presented objectively and free of commercial bias.				
Strongly disagree				Strongly agree
1	2	3	4	5