

Continuing Medical Education:

Therapeutic benefit of melatonin in refractory central serous chorioretinopathy

AL Gramajo, GE Marquez, VE Torres, CP Juárez, RE Rosenstein and JD Luna

Release date: 10 July 2015; Expiration date: 10 July 2016

This activity has been planned and implemented in accordance with the Essential Areas and policies of the Accreditation Council for Continuing Medical Education through the joint providership of Medscape, LLC and Nature Publishing Group. Medscape, LLC is accredited by the ACCME to provide continuing medical education for physicians.

Medscape, LLC designates this Journal-based CME activity for a maximum of *1 AMA PRA Category 1 Credit(s)*[™]. Physicians should claim only the credit commensurate with the extent of their participation in the activity.

All other clinicians completing this activity will be issued a certificate of participation. To participate in this journal CME activity: (1) review the learning objectives and author disclosures; (2) study the education content; (3) take the post-test with a 75% minimum passing score and complete the evaluation at www.medscape.org/journal/eye; (4) view/print certificate.

Learning Objectives

Upon completion of this activity, participants will be able to:

1. Describe the efficacy of melatonin for the treatment of CSCR in terms of change in best-corrected visual acuity, based on a prospective comparative case series
2. Describe the efficacy of melatonin for the treatment of CSCR in terms of change in central macular thickness
3. Compare adverse effects observed with melatonin with those reported for other treatments of CSCR.

Authors/Editors disclosure information

Andrew Lotery has disclosed the following relevant financial relationships: Served as an advisor or consultant for: Allergan, Inc., Bayer HealthCare Pharmaceuticals, Q Chip, Roche, and Novartis Pharmaceuticals Corporation. Served as a speaker or a member of a speakers bureau for: Bayer HealthCare Pharmaceuticals and Novartis Pharmaceuticals Corporation. Received grants for clinical research from: Novartis Pharmaceuticals Corporation
Ana L Gramajo has disclosed no relevant financial relationships.
Gabriel E Marquez has disclosed no relevant financial relationships.
Víctor E Torres has disclosed no relevant financial relationships.
Claudio P. Juárez has disclosed no relevant financial relationships.
Ruth E Rosenstein has disclosed no relevant financial relationships.
José D Luna has disclosed the following relevant financial relationships: Served as an advisor or consultant for: Novartis Argentina.

Journal CME author disclosure information.

Laurie Barclay has disclosed no relevant financial relationships.

Therapeutic benefit of melatonin in refractory central serous chorioretinopathy

AL Gramajo¹, GE Marquez¹, VE Torres²,
CP Juárez¹, RE Rosenstein^{3,4} and JD Luna^{1,4}

CLINICAL STUDY

Abstract

Purpose To evaluate the efficacy and safety of melatonin for the treatment of chronic central serous chorioretinopathy (CSCR).

Methods Prospective comparative case series. A total of 13 patients with chronic CSCR were treated for 1 month: 8 patients were treated orally with 3 mg melatonin t.i.d., and 5 with placebo. All patients had 20/40 or worse Early Treatment Diabetic Retinopathy Study (ETDRS) best-corrected visual acuity (BCVA) in the affected eye or presented an incapacitating scotoma. Most of the patients had previous failed treatments for their condition. Observational procedures included ETDRS BCVA, and complete ophthalmic examination. Optical coherence tomography (OCT) was performed at day 1 and week 4. Fluorescein angiography was performed at baseline only for diagnostic purposes. Data were subjected to two-sample *t*-test statistical analysis. *P*-values of <0.05 were considered statistically significant.

Results At 1-month follow-up, BCVA significantly improved in 87.5% of patients treated with melatonin (7 of 8 patients, *P*<0.05). All patients showed a mean significant reduction (*P*<0.01) of central macular thickness (CMT) when compared with the baseline, with 3 patients (37.5%) exhibiting complete resolution of subretinal fluid at 1-month follow-up. No significant side effects were observed. No changes in BCVA or CMT were noted in the control group.

Conclusions These results suggest that melatonin is safe, well tolerated, and effective in the treatment of chronic CSCR, as it significantly improved BCVA and CMT in patients with this pathology. Further evaluations with longer follow-up and a larger patient population are desirable.

Eye (2015) 29, 1036–1045; doi:10.1038/eye.2015.104; published online 10 July 2015

Introduction

Central serous chorioretinopathy (CSCR) is a retinal disease characterized by serous detachment of the neurosensory retina and/or the retinal pigment epithelium (RPE) because of altered functions at the RPE level.¹ CSCR is a common cause of mild to moderate visual impairment. Visual acuity (VA) can fluctuate from 20/20 to 20/200 (although usually averages 20/30), and patients typically complain of unilateral blurring of vision, micropsia, metamorphopsia, decreased color vision, and abnormalities in contrast sensitivity or central scotoma. Patients are usually mid-life men, with type A personality, though women can also be affected.² Fundoscopic signs of CSCR vary from discrete isolated leakage point at the level of the RPE to more diffuse RPE dysfunction, multifocal lesions, and bullous retinal detachments.

Although symptoms in patients with CSCR are usually self-limited with 80–90% spontaneous resolution of serous retinal detachment, patients with classic CSCR have a 40–50% risk of recurrence of the disease in the same eye,³ resulting in persistent detachments, often associated with chronic RPE changes and failure to recover high-quality central VA. Moreover, choroidal neovascularization (CNV) may occur as a complication of CSCR, and is associated with progressive and permanent visual loss. The risk of CNV from previous CSCR has been established as <5%, but has an increasing frequency in older patients.⁴ Despite a return to good central VA, many of these patients still notice residual symptoms as dyschromatopsia, loss of contrast sensitivity, or metamorphopsia.

Melatonin is known to be involved in the regulation of many physiological functions, including the entrainment of seasonal and circadian rhythms. In humans, melatonin participates in the regulation of sleep, seasonal disorders, and aging.⁵ Moreover, antitumoral properties of melatonin, as well as its

¹Centro Privado de Ojos Romagosa-Fundación VER, Córdoba, Argentina

²CIECS-CONICET y Facultad de Ciencias Económicas, UNC, Córdoba, Argentina

³Laboratory of Retinal Neurochemistry and Experimental Ophthalmology, Department of Human Biochemistry, School of Medicine/CEFYBO, University of Buenos Aires/CONICET, Buenos Aires, Argentina

Correspondence: RE Rosenstein, Laboratory of Retinal Neurochemistry and Experimental Ophthalmology, Department of Human Biochemistry, School of Medicine/CEFYBO, University of Buenos Aires/CONICET, Paraguay 2155, 5th floor, 1121 Buenos Aires, Argentina
Tel: +54 11 45083672 (ext. 37);
Fax: +54 11 45083672 (ext. 31).
E-mail: ruthrosenstein@yahoo.com or JD Luna, Centro Privado de Ojos Romagosa-Fundación VER, Deán Funes 432, 5000 Córdoba, Argentina
Tel: +54 351 4211334;
Fax: +54 351 4234848.
E-mail: fundacionver@gmail.com

⁴These authors were co-principal investigators and have contributed equally to this work.

Received: 12 September 2014
Accepted in revised form: 9 April 2015
Published online: 10 July 2015

This submission has not been previously published anywhere and it is not simultaneously being considered for any other publication. It was partially presented at the VII National Meeting of the Asociación de Investigación en Visión y Oftalmología (AIVO), Córdoba, Argentina, November 2010, and at ARVO 2014 Annual Meeting, 5–9 May 2013, Seattle, WA (Program Number: 6374 Poster Board Number: C0151).

involvement in the responsiveness of the immune system, have been described.^{6,7} Besides the pineal gland, melatonin is also biosynthesized in the retina, where it behaves as an endogenous neuromodulator.⁸

Although it has been shown that melatonin may provide neuroprotection in different systems,⁹ the full range of actions of melatonin is still not completely known. In that context, experimental evidence supports the actions of it and its metabolites as a direct and indirect antioxidant,^{10,11} scavenging free radicals,¹¹ stimulating antioxidant enzymes,¹² and enhancing the activities of other antioxidants.¹² Moreover, several lines of evidence suggest that melatonin may act as a protective agent in ocular conditions such as photokeratitis, cataract, retinopathy of prematurity, and ischemia/reperfusion injury.^{13,14} We have previously shown the beneficial effect of melatonin against retinal glaucomatous¹⁵ and diabetic¹⁶ damage. In addition to its antioxidant effects, several other mechanisms may be involved in neuroprotection induced by melatonin, like the inhibition of the nitridergic pathway,¹⁷ decrease in vascular endothelial growth factor (VEGF) levels,⁶ as well as its inhibitory effect on glucocorticoid actions.¹⁸

At present, there are no optimal therapies for CSCR; current treatments have limited effectiveness and a significant number of side effects. It has been demonstrated that even at very high concentrations given during pregnancy, melatonin had no maternal or fetal toxicity.¹⁹ In this context, the aim of this report was to analyze the safety and efficacy of melatonin in the treatment of CSCR.

Materials and methods

Patients

This work received institutional review board approval from the Oulton-Romagosa Joint Committee on Clinical Investigation (C.I.E.I.S OULTON-Romagosa). Patients of any gender and >18 years old with diagnosis of chronic CSCR, as demonstrated by complete eye examination, fluorescein angiography (FA), and optical coherence tomography (OCT), were included in the study. Patients must have had a best corrected Early Treatment Diabetic Retinopathy Study (ETDRS) visual acuity worse than 20/40, a central scotoma, or incapacitating metamorphopsia in the affected eye, and the ability to comply with the study protocol.

Exclusion criteria were as follows: patients with significantly compromised VA in the studied eye due to concomitant ocular conditions, history of vitrectomy in the studied eye, history of prior laser treatment or anti-VEGF therapy in the past 3 months, any suspicion of CNV, patients participating in any other investigational drug study, pregnant or nursing patients, inability to obtain

photographs (including difficulties with venous access), or patients with known adverse reaction to fluorescein. All participants were informed about the scope and purpose of the study, and told that it was voluntary to participate, without compensation, and that their medical care would not be compromised if they refused to participate in the study. A full and detailed explanation of the proposed interventions was given to all patients and informed consent was obtained in every case.

Patients were randomly selected for receiving melatonin or placebo. A regimen of 3 mg three times a day (9 mg/day) was administered for a period of 1 month to 8 patients (denoted numbers 1 to 8) with chronic, relapsing CSCR, defined as persistence of the detachment for >6 months, or chronic recurrent acute detachments with widespread compromise of the RPE. This dose of melatonin was chosen because it is well tolerated in children, adolescents, and young adults without reporting any side effects.²⁰ Five patients (denoted numbers 9 to 13) with similar clinical characteristics served as control. Sugar pills were administered as placebo.

The primary end point was 4 weeks and afterwards patients were followed up for 1 year. The VA was converted to decimal equivalents and then to a logarithm of the minimum angle of resolution (logMAR) scale before being averaged. The FA images of the eyes were obtained using VISUCAMlite Digital Camera (Carl Zeiss Meditec, Dublin, CA, USA) and the OCT images were obtained using Cirrus high-resolution spectral domain-OCT (SD-OCT) system (Carl Zeiss Meditec). OCT scanning was carried out by a retinal specialist who was blind with respect to the treatment applied to each patient. Cirrus high-resolution SD-OCT scans were performed using the Macular Cube 512 × 128 scanning protocol and the HD 5 line raster protocol. Scan inclusion criteria allow only images with signal strength of ≥7. Percent variation was calculated to compare the baseline best-corrected visual acuity (BCVA; logMAR) with the final BCVA.

Data were subjected to two-sample *t*-test statistical analysis using SPSS version (Chicago, IL, USA) 11.5 statistics program. *P*-values of <0.05 were considered statistically significant.

We certify that all applicable institutional and governmental regulations concerning the ethical use of human volunteers were followed during this research.

Results

Clinical and ophthalmologic characteristics of patients with chronic CSCR treated with melatonin or placebo are listed in Table 1. Eight patients were treated with melatonin. The mean age of melatonin-treated patients was 46.6 years (range, 40–56), with the woman/man ratio

Table 1 Clinical and ophthalmologic characteristics of melatonin-treated and control patients

Patient no.	Age (years)	Gender	Eye	Symptom/s	Duration of symptoms	No. of episodes	Mean duration of symptoms within each episode	Previous treatment/s
1	48	Male	OD	Central scotoma	9 Days	3rd	The patient failed to recall	NSAIDs; steroids
2	45	Female	OS	Central scotoma; dichromatopsia	1 Month	2nd	4 Months	None
3	42	Male	OS	Decreased VA	9 Months	4th	The patient failed to recall	IVB
4	56	Male	OD	Decreased VA; metamorphopsia	Almost never symptoms free since 1983	8th	Patient could only state that each episode lasted longer	None
5	40	Male	OD	Central scotoma; metamorphopsia	3 Years	2nd	About 1 year and a half	Topical drug (does not know which)
6	42	Male	OS	Decreased VA; metamorphopsia	2 Years	1st	NA	IVB
7	48	Male	OS	Decreased VA; metamorphopsia; micropsia	Almost never symptom free since 1992	6th	Patient could only state that each episode lasted longer	Argon/thermal laser
8	52	Male	OD	Decreased VA	10 Months	5th	The patient failed to recall	IVB
9	40	Male	OS	Central scotoma	3 Months	2nd	The patient failed to recall	None
10	44	Female	OS	Central scotoma; decreased VA	4 Months	2nd	~6 months	None
11	53	Male	OD	Decreased VA; metamorphopsia	>20 Months	1st	NA	None
12	49	Male	OD	Central scotoma	6 Months	2nd	~9 Months	IVB
13	34	Male	OD	Central scotoma; decreased VA	9 Months	3rd	The patient failed to recall	Anti-VEGF IVB

Abbreviations: IVB, intravitreal bevacizumab; NA, not applicable; NSAIDs, nonsteroidal anti-inflammatory drugs; OD, right eye; OS, left eye; VA, visual acuity. Melatonin-treated patients: 1–8; control patients: 9–13.

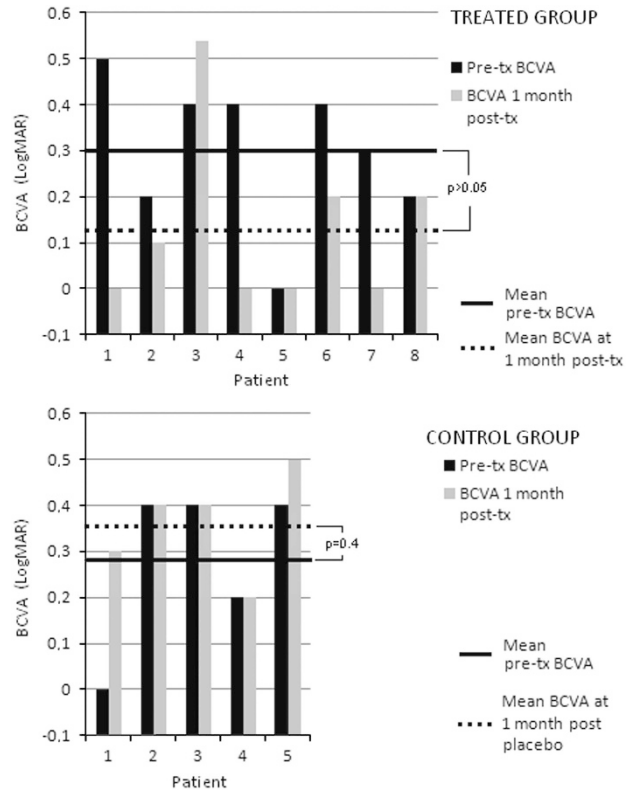

Figure 1 Effect of melatonin on logMAR BCVA in patients with CSCR. Melatonin (3 mg/day t.i.d.) significantly increased logMAR BCVA at 1-month follow-up, whereas no significant changes in this parameter were noted in the control group ($*P < 0.05$ vs pretreatment values, by two-sample *t*-test ($n = 9$, for melatonin group; $n = 5$, for control group)).

being 1 : 7. The number of right and left eyes studied was similar. The average number of episodes was 3.87 per patient, with a range of 1 to 8. Five patients with chronic CSCR served as a control group. The mean age of control patients was 44 years old (range, 34–53), with the woman/man ratio being 1 : 4. The number of right and left eyes studied was also similar (3 right eyes and 2 left eyes). The average number of episodes was 2 per patient, with a range of 1 to 3.

In the melatonin group, pretreatment ETDRS BCVA ranged from 20/20 to 20/63 and all patients were experiencing new visual changes before starting the treatment. Mean pretreatment logMAR BCVA improved from 0.29 at baseline to 0.12 at 1-month follow-up, with the change in VA being statistically significant ($P < 0.05$; interval coefficient: 95%, Figure 1). All patients treated with melatonin showed a reduction in central macular thickness (CMT) within the same period, with complete resolution of subretinal fluid (SRF) in 3 patients (37.5%, patient nos. 5, 6, and 7). When compared with baseline CMT, a mean decrease of 34.7% was achieved at 1 month of treatment. Mean CMT at baseline was $413.3 \pm 117.8 \mu\text{m}$ (range, 315–512) and it was reduced to $264.5 \pm 57.8 \mu\text{m}$

(range, 202–335) at the end of the follow-up time (Table 2). As shown in Figure 2, this reduction was statistically significant ($P=0.003$; interval coefficient: 95%).

Representative OCT images of a patient (patient no. 7) before and after 1 month of melatonin treatment are shown in Figure 3. In the control group, mean

Table 2 Effect of melatonin on mean BCVA and CMT

Patient no.	Pre-tx BCVA	Pre-tx CMT (μm)	BCVA at 1-month post tx	CMT at 1-month post tx (μm)	Changes in BCVA (letters)	Changes in CMT (μm)
1	20/63	640	20/20	323	+25	-317
2	20/32 ⁻	396	20/25	335	+6	-61
3	20/50 ⁻²	281	20/70	230	-13	-51
4	20/50 ⁻²	490	20/20	316	+22	-174
5	20/20	441	20/20	227 ^a	0	-214
6	20/50	270	20/32 ⁻	233 ^a	+9	-37
7	20/40 ⁻²	399	20/20	250 ^a	+17	-149
8	20/32 ⁺¹	389	20/32 ⁺²	202	+1	-187
9	20/20 ⁻¹	304	20/40	295	-14	-9
10	20/50 ⁺¹	322	20/50 ⁻¹	366	-2	+44
11	20/50	252	20/50 ⁺¹	270	+1	+18
12	20/32	298	20/32 ⁻¹	300	-1	+2
13	20/50 ⁻²	442	20/63 ⁻¹	460	-4	+18

Abbreviations: BCVA, best-corrected visual acuity; CMT, central macular thickness; tx, treatment. Melatonin-treated patients: 1–8; control group: patients 9–13.
^aComplete resolution of subretinal fluid and/or pigment epithelial detachment (PED).

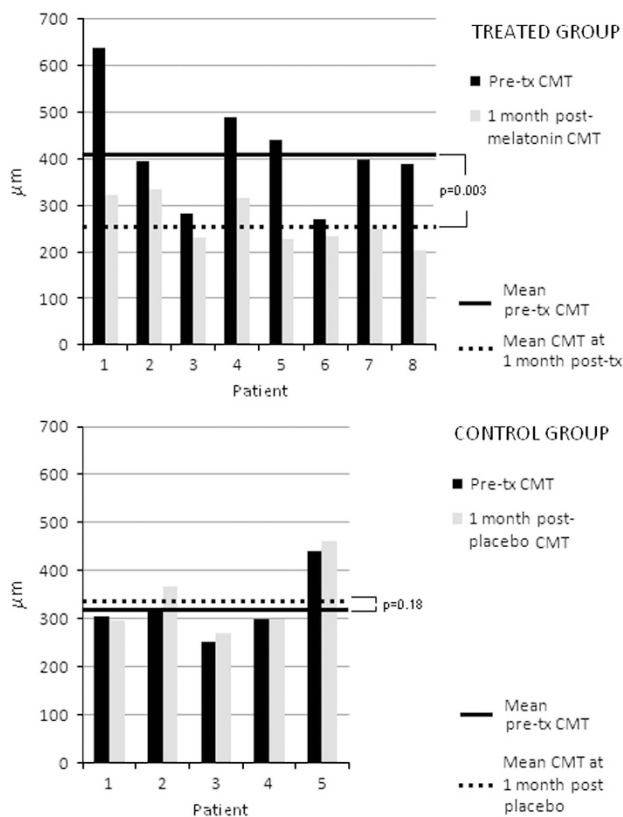

Figure 2 Effect of melatonin on CMT. The treatment with melatonin (3 mg/day t.i.d.) induced a significant decrease in this parameter at 1-month follow-up, whereas no significant changes in CMT were observed in the control group ($*P=0.003$ vs pretreatment values, by two-sample *t*-test ($n=9$, for melatonin group; $n=5$, for control group)).

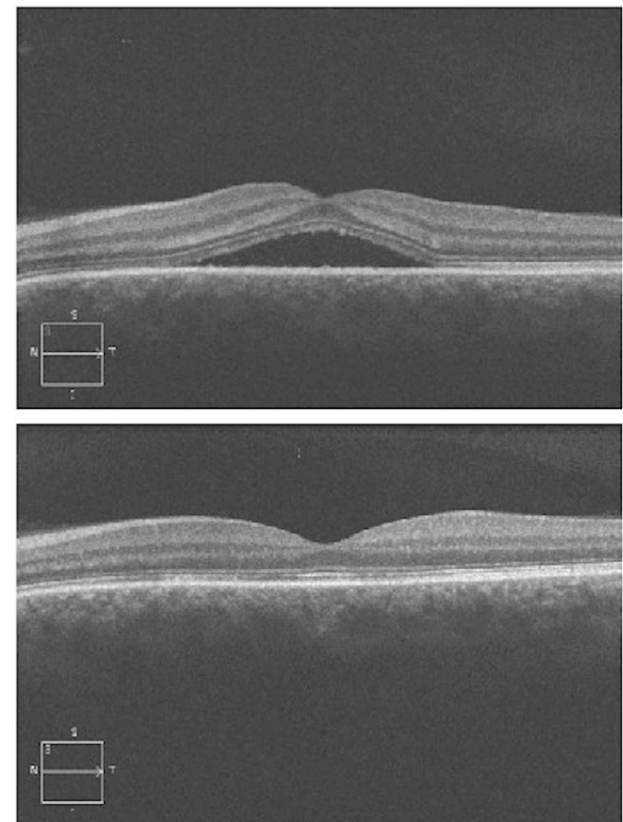

Figure 3 Representative OCT images of a patient (patient no. 7), before (upper panel) and after (lower panel) 1-month treatment with melatonin. Note the complete resolution of subretinal fluid after 1-month treatment. It is worth noting that, as stated in Table 1, the patient could not recall last time that he was symptom free.

pretreatment logMAR BCVA changed from 0.28 at baseline to 0.36 at 1-month follow-up, with the change in VA being nonstatistically significant (average percentage change 6.12%, $P=0.391$; interval coefficient: 95%). Regarding retinal thickness, mean CMT at baseline was $323.6 \pm 71.4 \mu\text{m}$ (range, 252–442) and it increased to $338.2 \pm 76.8 \mu\text{m}$ (range, 270–460) at the end of the follow-up time (Table 2). The mean change in CMT of control patients did not differ along the study (14.60 ± 20.02 , $P=0.178$; interval coefficient: 95%). In contrast, the average difference between the initial and the final CMT when comparing melatonin-treated patients with controls (-148.75 y $+14.60$, respectively) was statistically significant ($P=0.002$).

Only one case of recurrence was observed in the melatonin-treated group at 1-year follow-up. Patient no. 2 showed an initial reduction in CMT with improvement in BCVA and decreased dichromatopsia, but increased macular elevation with drop in BCVA developed yet again at ~ 5 months after treatment. No significant drug-related side effects were observed at 1-year follow-up. Two patients referred some drowsiness at the first day on treatment, with normalization after ~ 2 days.

Discussion

The present results suggest that melatonin is safe, well tolerated, and effective in the treatment of chronic CSCR. The uses of the conventional forms of treatment for CSCR are restricted by their limited success and significant side effects. Focal laser photocoagulation therapy has been described as the first therapeutic option for the treatment of long-lasting CSCR.²¹ However, this approach is not usually beneficial in the handling of chronic CSCR as there is not an easily identifiable leakage point, but rather a diffuse dysfunction of the RPE. Moreover, laser treatment can induce a permanent scotoma and the development of choroidal neovascular membranes.²² More recently, several authors have attempted photodynamic therapy (PDT) as a new therapeutic option, with acceptably good results in VA recovery.^{23,24} Nevertheless, this alternative management is also not devoid of ocular adverse effects, as PDT has been associated to choroidal atrophy with retinal toxicity,^{25,26} as well as with the development of CNV.²⁷ Even though changes in PDT parameters are currently explored in order to reduce the possible side effects of PDT, controversy still exists regarding timing and fluence of administration.¹

Other treatment options for CSCR include the use of intravitreal bevacizumab (IVB),²⁸ oral propranolol,²⁹ low-dose aspirin,³⁰ mifepristone,³¹ and systemic administration of ketoconazole.³² However, further evidence is needed to substantiate these potential

treatments, as inconsistent results regarding the efficacy of these interventions have been reported in the literature.^{32,33}

At present, the pathophysiology of CSCR remains unclear. Several factors have been implicated in the initiation and development of this retinal disorder, including immunological reactions, toxins, infections, and neuronal, hormonal, or circulatory processes.^{34–38} One theory suggests that there is a focal increase in the choriocapillaris permeability that causes damage to the overlying RPE, and it is suspected that the disturbance would originate in an alteration of the mechanisms of choroidal blood flow autoregulation.³⁹ An alternative hypothesis postulates that CSCR is provoked by a dysfunction of the RPE that, in turn, causes a reverse in fluid movement in a chorioretinal direction, leading to subretinal space leakage and retinal detachment.⁴⁰ Furthermore, autonomic function is impaired in patients with CSCR.⁴¹ As autonomic supply modulates the choroidal blood flow, there might be a correlation between measures of autonomic function and the occurrence of CSCR. In experimental studies in monkeys, findings resembling CSCR were produced by repeated intravenous administration of adrenaline.⁴² In addition, exogenous corticosteroid use or elevated endogenous corticosteroid levels (eg, Cushing syndrome) have been found to be significant risk factors for CSCR.⁴³ Moreover, a case report showing improvement of CSCR following MR antagonist eplerenone administration has been published.⁴⁴

The present results indicate that all melatonin-treated patients showed a reduction in CMT and that mean pretreatment logMAR BCVA improved from 0.29 to 0.12 at 1-month follow-up, even when it is well known that still after complete resolution of SRF, BCVA does not improve in some patients because of previous damage at the RPE inner and outer segment photoreceptor level, alterations that were present in some of our patients. Although the natural course of CSCR is mostly of spontaneous resolution, it should be noted that no changes on VA or CMT were observed in the control group, that the clinical conditions of our patients were stable for months/years before being included in these case series, that melatonin-treated patients yet improved even at 1 week of treatment with melatonin (data not shown), and that this improvement continued through week 4.

When attempting new therapies for CSCR, physicians usually include patients without prior treatments.^{45,46} In contrast, in our study, only one patient was naive of medical care, whereas the rest of the patients failed to respond to other treatment modalities before being included in this trial. Three of our patients had a past medical history of IVB, and patient no. 7 had a previous

laser treatment. Notably, in the melatonin-treated group, we did not notice a high recurrence rate as reported with other handling modalities.⁴⁷ As already mentioned, one of the patients had a new reactivation after 5 months, and we treated her with melatonin without achieving improvement on her BCVA or a reduction on CMT in this second opportunity, and hence a new attempt was to carry on doubling the dose. With 18 mg/day, she achieved a complete resolution of the pigment epithelium detachment (PED) and 20/20 vision (data not show). This patient is still using melatonin at a lower dose, once a day, at her own discretion, and she has been disease free for 2 years. This result could suggest that higher doses should be considered particularly in those cases unresponsive to lower doses. In this vein, Nordlund *et al*⁴⁸ have shown that high doses of melatonin (ie, 1 g per day for 30 days) show no evidence of eye, liver, kidneys, or bone marrow toxicity.

Current data remain incapable of addressing how melatonin acts to benefit CSCR patients. It is well known that VEGF contribute to the breakdown of the blood-retinal barrier (BRB) and subsequent macular edema in various retinal pathologies. We have previously shown that melatonin decreases retinal levels of VEGF in an experimental model of type II diabetes in rats.¹⁶ Moreover, we showed that melatonin significantly attenuates biochemical, clinical, histological, ultrastructural, and functional alterations induced by experimental uveitis, and it preserves the BRB integrity.⁴⁹ As already mentioned, glucocorticoids induce and aggravate CSCR. The antagonism exerted by melatonin on the glucocorticoid response has been well established. In fact, it was shown that the inhibitory effect on glucocorticoid actions is involved in melatonin modulation of the immune system.⁷ Although the molecular mechanisms regarding the antagonism between melatonin and glucocorticoids are still unclear, it was shown that melatonin inhibits glucocorticoid receptor mRNA expression⁵⁰ and modulates glucocorticoids receptor ligand interaction.⁵¹ Furthermore, we have demonstrated that melatonin inhibits apoptosis of rat thymocytes induced by glucocorticoid.¹⁸

Melatonin and its metabolites have a potent protective action against oxidative stress in neurons through direct and indirect mechanisms. In retina, this antioxidant activity is achieved by its ability to scavenge light-induced free radicals, reducing lipid peroxidation, increasing the activity of antioxidant enzymes, and inhibiting the nitridergic pathway.^{13,17} Moreover, melatonin has a protective effect on the RPE against oxidative damage. Based on these lines of evidence, it seems likely that melatonin can behave as an antioxidant, anti-inflammatory, anti-VEGF, and antiglucocorticoid

therapy, among other mechanisms, in the context of CSCR. In addition, melatonin might decrease norepinephrine plasmatic levels, as previously described,⁵² or it may have antiadrenergic effects through the choroid-melatonin receptor.⁵³

One of the limitations of this study is the relatively small number of patients; however, the prevalence of CSCR has been estimated as low as 5.8 per 100 000 population, with chronic CSCR reported to be as infrequent as 5% of those cases, making very difficult to obtain larger recruitment groups. Another limitation of this study is the difficulty in obtaining reliable data about previous episodes of the patient's disease as most of them cannot recall the prior events with precision. Notwithstanding, as the administration of melatonin is easy, cheap, safe (even at high doses), and may benefit patients with chronic CSCR, decreasing the rate of other therapy-induced complications, the therapeutic use of melatonin for CSCR is particularly worthy of further examination.

Summary

What was known before

- Several lines of evidence support the notion that melatonin could be a potential tool in the treatment of eye diseases, such as glaucoma, uveitis, and age-related macular degeneration (AMD), because of its multiple beneficial properties over photoreceptors and retinal pigment epithelium (RPE) cells, and lack of significant adverse effects, even at high doses.

What this study adds

- In patients with refractory central serous chorioretinopathy, melatonin (3 mg/day t.i.d.) significantly improved BCVA and CMT at 1 month of treatment, without significant drug-related side effects at 1-year follow-up.
-

Conflict of interest

The authors declare no conflict of interest.

References

- 1 Wang M, Munch IC, Hasler PW, Prunte C, Larsen M. Central serous chorioretinopathy. *Acta Ophthalmol* 2008; **86**: 126–145.
- 2 Kitzmann AS, Pulido JS, Diehl NN, Hodge DO, Burke JP. The incidence of central serous chorioretinopathy in Olmsted County, Minnesota, 1980–2002. *Ophthalmology* 2008; **115**: 169–173.
- 3 Yap EY, Robertson DM. The long-term outcome of central serous chorioretinopathy. *Arch Ophthalmol* 1996; **114**: 689–692.
- 4 Gomolin JE. Choroidal neovascularization and central serous chorioretinopathy. *Can J Ophthalmol* 1989; **24**: 20–23.

- 5 Pandi-Perumal SR, Trakht I, Spence DW, Srinivasan V, Dagan Y, Cardinali DP. The roles of melatonin and light in the pathophysiology and treatment of circadian rhythm sleep disorders. *Nat Clin Pract Neurol* 2008; **4**: 436–447.
- 6 Lissoni P, Rovelli F, Malugani F, Bucovec R, Conti A, Maestroni GJ. Anti-angiogenic activity of melatonin in advanced cancer patients. *Neuro Endocrinol Lett* 2001; **22**: 45–47.
- 7 Nelson RJ, Drazen DL. Melatonin mediates seasonal adjustments in immune function. *Reprod Nutr Dev* 1999; **39**: 383–398.
- 8 Tosini G, Baba K, Hwang CK, Iuvone PM. Melatonin: an underappreciated player in retinal physiology and pathophysiology. *Exp Eye Res* 2012; **103**: 82–89.
- 9 Hardeland R, Pandi-Perumal SR, Cardinali DP. Melatonin. *Int J Biochem Cell Biol* 2006; **38**: 313–316.
- 10 Esposito E, Cuzzocrea S. Antiinflammatory activity of melatonin in central nervous system. *Curr Neuropharmacol* 2010; **8**: 228–242.
- 11 Shukla P, Sun C, O’rourke ST. Melatonin inhibits nitric oxide signaling by increasing PDE5 phosphorylation in coronary arteries. *Am J Physiol Heart Circ Physiol* 2012; **303**: H1418–H1425.
- 12 Shi D, Xiao X, Wang J, Liu L, Chen W, Fu L et al. Melatonin suppresses proinflammatory mediators in lipopolysaccharide-stimulated CRL1999 cells via targeting MAPK, NF-κB, c/EBPβ, and p300 signaling. *J Pineal Res* 2012; **53**: 154–165.
- 13 Siu AW, Maldonado M, Sanchez-Hidalgo M, Tan DX, Reiter RJ. Protective effects of melatonin in experimental free radical-related ocular diseases. *J Pineal Res* 2006; **40**: 101–109.
- 14 Alio JL, Ayala MJ, Mulet E, Artola A, Bellot JL, Ruiz-Moreno JM. Treatment of experimental acute corneal inflammation with inhibitors of the oxidative metabolism. *Ophthalmic Res* 1993; **25**: 331–336.
- 15 Belforte NA, Moreno MC, de Zavalía N, Sande PH, Chianelli MS, Keller Sarmiento MI et al. Melatonin: a novel neuroprotectant for the treatment of glaucoma. *J Pineal Res* 2010; **48**: 353–364.
- 16 Salido EM, Bordone M, De Laurentiis A, Chianelli M, Keller Sarmiento MI, Dorfman D et al. Therapeutic efficacy of melatonin in reducing retinal damage in an experimental model of early type 2 diabetes in rats. *J Pineal Res* 2013; **54**: 179–189.
- 17 Sáenz DA, Turjanski AG, Sacca GB, Marti M, Doctorovich F, Sarmiento MI et al. Physiological concentrations of melatonin inhibit the nitridergic pathway in the Syrian hamster retina. *J Pineal Res* 2002; **33**: 31–36.
- 18 Hoijman E, Rocha Viegas L, Keller Sarmiento MI, Rosenstein RE, Pecci A. Involvement of Bax protein in the prevention of glucocorticoid-induced thymocytes apoptosis by melatonin. *Endocrinology* 2004; **145**: 418–425.
- 19 Giles W, Bisits A. Preterm labour. The present and future of tocolysis. *Best Pract Res Clin Obstet Gynaecol* 2007; **21**: 857–868.
- 20 Coppola G, Iervolino G, Mastro Simone M, La Torre G, Ruiu F, Pascotto A. Melatonin in wake-sleep disorders in children, adolescents and young adults with mental retardation with or without epilepsy: a double-blind, cross-over, placebo-controlled trial. *Brain Dev* 2004; **26**: 373–376.
- 21 Leaver P, Williams C. Argon laser photocoagulation in the treatment of central serous retinopathy. *Br J Ophthalmol* 1979; **63**: 674–677.
- 22 Burumcek E, Mudun A, Karacorlu S, Arslan MO. Laser photocoagulation for persistent central serous retinopathy: results of long-term follow-up. *Ophthalmology* 1997; **104**: 616–622.
- 23 Wali UK, Al-Kharousi N, Hamood H. Photodynamic therapy with verteporfin for chronic central serous chorioretinopathy and idiopathic choroidal neovascularization—first report from the sultanate of oman. *Oman Med J* 2008; **23**: 282–286.
- 24 Tarantola RM, Law JC, Recchia FM, Sternberg Jr P, Agarwal A. Photodynamic therapy as treatment of chronic idiopathic central serous chorioretinopathy. *Lasers Surg Med* 2008; **40**: 671–675.
- 25 Rouvas AA, Papakostas TD, Ladas ID, Vergados I. Enlargement of the hypofluorescent post photodynamic therapy treatment spot after a combination of photodynamic therapy with an intravitreal injection of bevacizumab for retinal angiomatous proliferation. *Graefes Arch Clin Exp Ophthalmol* 2008; **246**: 315–318.
- 26 Cardillo Piccolino F, Eandi CM, Ventre L, Rigault de la Longrais RC, Grignolo FM. Photodynamic therapy for chronic central serous chorioretinopathy. *Retina* 2003; **23**: 752–763.
- 27 Colucciello M. Choroidal neovascularization complicating photodynamic therapy for central serous retinopathy. *Retina* 2006; **26**: 239–242.
- 28 Inoue M, Kadosono K, Watanabe Y, Kobayashi S, Yamane S, Arakawa A. Results of one-year follow-up examinations after intravitreal bevacizumab administration for chronic central serous chorioretinopathy. *Ophthalmologica* 2011; **225**: 37–40.
- 29 Tatham A, Macfarlane A. The use of propranolol to treat central serous chorioretinopathy: an evaluation by serial OCT. *J Ocul Pharmacol Ther* 2006; **22**: 145–149.
- 30 Caccavale A, Romanazzi F, Imperato M, Negri A, Morano A, Ferentini F. Low-dose aspirin as treatment for central serous chorioretinopathy. *Clin Ophthalmol* 2010; **4**: 899–903.
- 31 Nielsen JS, Jampol LM. Oral mifepristone for chronic central serous chorioretinopathy. *Retina* 2011; **31**: 1928–1936.
- 32 Meyerle CB, Freund KB, Bhatnagar P, Shah V, Yannuzzi LA. Ketoconazole in the treatment of chronic idiopathic central serous chorioretinopathy. *Retina* 2007; **27**: 943–946.
- 33 Lim JW, Ryu SJ, Shin MC. The effect of intravitreal bevacizumab in patients with acute central serous chorioretinopathy. *Korean J Ophthalmol* 2010; **24**: 155–158.
- 34 SI-BOEN-LIAN. The etiological agent of serous central chorioretinitis. *Ophthalmologica* 1964; **148**: 263–267.
- 35 Coticelli L, Borrelli M, D’alessio AC, Menzione M, Villani A, Piccolo G et al. Central serous chorioretinopathy and *Helicobacter pylori*. *Eur J Ophthalmol* 2006; **16**: 274–278.
- 36 Leveque TK, Yu L, Musch DC, Chervin RD, Zacks DN. Central serous chorioretinopathy and risk for obstructive sleep apnea. *Sleep Breath* 2007; **11**: 253–257.
- 37 Carvalho-Recchia CA, Yannuzzi LA, Negrão S, Spaide RF, Freund KB, Rodriguez-Coleman H et al. Corticosteroids and central serous chorioretinopathy. *Ophthalmology* 2002; **109**: 1834–1837.
- 38 Prunte C, Flammer J. Choroidal capillary and venous congestion in central serous chorioretinopathy. *Am J Ophthalmol* 1996; **121**: 26–34.
- 39 Tittl M, Maar N, Polska E, Weigert G, Stur M, Schmetterer L. Choroidal hemodynamic changes during isometric exercise in patients with inactive central serous chorioretinopathy. *Invest Ophthalmol Vis Sci* 2005; **46**: 4717–4721.

- 40 Spitznas M. Pathogenesis of central serous retinopathy: a new working hypothesis. *Graefes Arch Clin Exp Ophthalmol* 1986; **224**: 321–324.
- 41 Tewari HK, Gadia R, Kumar D, Venkatesh P, Garg SP. Sympathetic-parasympathetic activity and reactivity in central serous chorioretinopathy: a case-control study. *Invest Ophthalmol Vis Sci* 2006; **47**: 3474–3478.
- 42 Yoshioka H, Katsume Y, Akune H. Experimental central serous chorioretinopathy in monkey eyes: fluorescein angiographic findings. *Ophthalmologica* 1982; **185**: 168–178.
- 43 Haimovici R, Rumelt S, Melby J. Endocrine abnormalities in patients with central serous chorioretinopathy. *Ophthalmology* 2003; **110**: 698–703.
- 44 Gruszka A. Potential involvement of mineralocorticoid receptor activation in the pathogenesis of central serous chorioretinopathy: case report. *Eur Rev Med Pharmacol Sci* 2013; **17**(10): 1369–1373.
- 45 Lim SJ, Roh MI, Kwon OW. Intravitreal bevacizumab injection for central serous chorioretinopathy. *Retina* 2010; **30**: 100–106.
- 46 Rouvas A, Stavarakas P, Theodossiadis PG, Stamatou P, Milia M, Giannakaki E *et al*. Long-term results of half-fluence photodynamic therapy for chronic central serous chorioretinopathy. *Eur J Ophthalmol* 2012; **22**: 417–422.
- 47 Inoue R, Sawa M, Tsujikawa M, Gomi F. Association between the efficacy of photodynamic therapy and indocyanine green angiography findings for central serous chorioretinopathy. *Am J Ophthalmol* 2010; **149**: 441–446.
- 48 Nordlund JJ, Lerner AB. The effects of oral melatonin on skin color and on the release of pituitary hormones. *J Clin Endocrinol Metab* 1977; **45**: 768–774.
- 49 Sande PH, Fernandez DC, Aldana Marcos HJ, Chianelli MS, Aisemberg J, Silberman DM *et al*. Therapeutic effect of melatonin in experimental uveitis. *Am J Pathol* 2008; **173**: 1702–1713.
- 50 Qi W, Tan DX, Reiter RJ, Kim SJ, Manchester LC, Cabrera J *et al*. Melatonin reduces lipid peroxidation and tissue edema in cerulein-induced acute pancreatitis in rats. *Dig Dis Sci* 1999; **44**: 2257–2262.
- 51 Blackhurst G, Mcelroy PK, Fraser R, Swan RL, Connell JM. Seasonal variation in glucocorticoid receptor binding characteristics in human mononuclear leucocytes. *Clin Endocrinol (Oxf)* 2001; **55**: 683–688.
- 52 Nishiyama K, Yasue H, Moriyama Y, Tsunoda R, Ogawa H, Yoshimura M *et al*. Acute effects of melatonin administration on cardiovascular autonomic regulation in healthy men. *Am Heart J* 2001; **141**: E9.
- 53 Genade S, Genis A, Ytrehus K, Huisamen B, Lochner A. Melatonin receptor-mediated protection against myocardial ischaemia/reperfusion injury: role of its anti-adrenergic actions. *J Pineal Res* 2008; **45**: 449–458.

Therapeutic benefit of melatonin in refractory central serous chorioretinopathy

To obtain credit, you should first read the journal article. After reading the article, you should be able to answer the following, related, multiple choice questions. To complete the questions (with a minimum 75% passing score) and earn continuing medical education (CME) credit, please go to www.medscape.org/journal/eye. Credit cannot be obtained for tests completed on paper, although you may use the worksheet below to keep a record of your answers.

You must be a registered user on Medscape.org. If you are not registered on Medscape.org, please click on the new users: Free Registration link on the left hand side of the website to register.

Only one answer is correct for each question. Once you successfully answer all post-test questions you will be able to view and/or print your certificate. For questions regarding the content of this activity, contact the accredited provider,

CME@medscape.net. For technical assistance, contact CME@webmd.net.

American Medical Association's Physician's Recognition Award (AMA PRA) credits are accepted in the US as evidence of participation in CME activities. For further information on this award, please refer to <http://www.ama-assn.org/ama/pub/about-ama/awards/ama-physicians-recognition-award.page>. The AMA has determined that physicians not licensed in the US who participate in this CME activity are eligible for *AMA PRA Category 1 Credits™*. Through agreements that the AMA has made with agencies in some countries, AMA PRA credit may be acceptable as evidence of participation in CME activities. If you are not licensed in the US, please complete the questions online, print the AMA PRA CME credit certificate and present it to your national medical association for review.

1. Your patient is a 48-year-old man with central serous chorioretinopathy (CSCR). According to the case series by Gramajo and colleagues, which of the following statements about the efficacy of melatonin for the treatment of CSCR in terms of change in best-corrected visual acuity (BCVA) is *correct*?
 - A At 1-month follow-up, BCVA significantly improved in approximately half of patients treated with melatonin
 - B Mean BCVA in the control group improved significantly
 - C In the melatonin group, mean pretreatment logMAR BCVA improved from 0.29 at baseline to 0.12 at 1-month follow-up
 - D Mean improvement in LogMAR BCVA in the melatonin group was not statistically significant

2. According to the case series by Gramajo and colleagues, which of the following statements about the efficacy of melatonin for the treatment of CSCR in terms of change in central macular thickness (CMT) is *correct*?
 - A Three-quarters of melatonin-treated patients had significant reduction of CMT from baseline
 - B Of 8 patients treated with melatonin, 3 (37.5%) experienced complete resolution of subretinal fluid
 - C Half of control-treated patients had significant reduction of CMT from baseline
 - D The average difference between the initial and final CMT when comparing melatonin-treated patients with control participants was not statistically significant

3. According to the case series by Gramajo and colleagues, which of the following statements about adverse effects observed with melatonin compared with those reported for other treatments of CSCR would *most* likely be correct?
 - A Most patients receiving melatonin had persistent sleepiness
 - B One-quarter of patients receiving melatonin experienced significant drug-related adverse effects at 1-year follow-up
 - C Adverse effects of focal laser photocoagulation therapy may include a permanent scotoma and the development of choroidal neovascular membranes
 - D No ocular adverse effects are reported with photodynamic therapy

Activity evaluation				
1. The activity supported the learning objectives.				
Strongly disagree				Strongly agree
1	2	3	4	5
2. The material was organized clearly for learning to occur.				
Strongly disagree				Strongly agree
1	2	3	4	5
3. The content learned from this activity will impact my practice.				
Strongly disagree				Strongly agree
1	2	3	4	5
4. The activity was presented objectively and free of commercial bias.				
Strongly disagree				Strongly agree
1	2	3	4	5