

Ocular motor abnormalities in neurodegenerative disorders

CA Antoniadou and C Kennard

Abstract

Eye movements are a source of valuable information to both clinicians and scientists as abnormalities of them frequently act as clues to the localization of a disease process. Classically, they are divided into two main types: those that hold the gaze, keeping images steady on the retina (vestibulo-ocular and optokinetic reflexes) and those that shift gaze and redirect the line of sight to a new object of interest (saccades, vergence, and smooth pursuit). Here we will review some of the major ocular motor abnormalities present in neurodegenerative disorders.
Eye (2015) 29, 200–207; doi:10.1038/eye.2014.276; published online 21 November 2014

Neurodegenerative disorders are chronic conditions of the central nervous system that often lead to motor problems and dementia. With an ageing population, we are facing a rise in the incidence of these conditions. Studies have revealed that neurodegenerative conditions, including Alzheimer's disease (AD), Parkinson's disease (PD), and Huntington's disease (HD) have a presymptomatic phase that may be present for some years before the onset of the overt clinical syndrome. During this presymptomatic phase, considerable neuronal degeneration occurs; but the potential opportunity for preventative intervention is lost, because the diagnostic symptoms and signs have not yet appeared. Once the condition is manifest, there may still be diagnostic uncertainty, particularly in disorders such as PD, which is closely mimicked by the early stages of the so-called 'Parkinson's-plus' conditions.

Eye movement control is complex and involves many brain areas, including the brainstem, cerebellum, basal ganglia, and cerebral cortex.¹ Abnormalities of eye

movements are a source of valuable information to clinicians and scientists. Identification of an abnormality during clinical examination may allow accurate localisation of a focal lesion in the nervous system, and may give clues as to the nature of the pathology causing it. Certain eye movement abnormalities may also reflect the presence of widespread disease affecting far more than just the ocular motor system, for example, the inability to voluntarily elevate the eyes seen in progressive supranuclear palsy (PSP). Oculometry—using sophisticated measuring instruments rather than simple clinical examination—has been increasingly used as an experimental tool to gain insights into a wide range of neurological disorders.^{2–5}

Alzheimer's disease (AD)

Clinical ocular motor manifestations

Abnormalities of eye movements in AD, especially saccades, have been reported in a number of studies.⁶ Hypometric saccades, prolonged saccade latencies,^{7–11} reduced peak velocities,⁸ and disorganized visual scanning^{10,12} have been noted. However, an early observation suggesting that prosaccadic latencies might prove to be a reliable index of dementia severity¹³ was not confirmed.⁷ Furthermore, results from studies looking at the saccadic gain and velocity in AD are controversial; some studies found impairment,^{8,14} whereas other studies did not.^{9,15}

Research findings

Scinto *et al*¹⁶ noted deficits in the generation of visually-guided saccades in AD, which they attributed to an attentional, rather than to an ocular motor source. However, two consistent impairments of saccades have emerged from AD research: (1) a high frequency of saccadic

Nuffield Department of Clinical Neurosciences, University of Oxford, Oxford UK

Correspondence: CA Antoniadou, Nuffield Department of Clinical Neurosciences, University of Oxford, Level 6, West Wing, John Radcliffe Hospital, Headley Way, Headington, Oxford OX3 9DU, UK.
 E-mail: chrystalina.antoniadou@clneuro.ox.ac.uk

Received: 9 September 2014

Accepted in revised form: 10 October 2014

Published online: 21 November 2014

The paper was presented by Professor Kennard at the Cambridge Ophthalmological Symposium 2014.

intrusions during attempted fixation;¹¹ and (2) visual capture by the target in the antisaccadic paradigm,^{14,17–19} in which the subject has to suppress a reflexive saccade to a peripheral target and execute an endogenously driven saccade to an equal and opposite location. Interestingly, inhibition errors in the antisaccadic paradigm could be predicted by measures of dementia severity.^{14,17,18,20}

Antisaccades may provide not only a functional index of the dorsolateral prefrontal cortex, which is damaged in the later stages of AD, but also a tool for monitoring the progression of AD.⁶ A more recent study²¹ used an antisaccadic paradigm as a way of testing inhibitory control in AD patients. The results showed that AD patients were impaired relative to the mild cognitive impairment in participants and healthy controls. The antisaccadic task, therefore, might be a useful and relatively easy way of measuring executive function in AD.

Smooth pursuit eye movements in AD are also usually abnormal. Increased frequency of saccades during pursuit²² may result from a disturbance in the pursuit system, due to a reduced gain (eye velocity divided by target velocity).²³ However, large-amplitude saccadic intrusions in the direction of target motion are also observed, probably reflecting increased saccadic distractibility.

Recently, a study by Kapoula *et al*²⁴ has looked into measuring fixational eye movements and in particular microsaccades, in a group of AD, minimal cognitive impairment, and healthy individuals. Microsaccade direction differed significantly in patients *vs* controls, but no abnormalities were observed in microsaccade dynamics (such as duration, intersaccadic intervals, peak velocity, and the peak duration—magnitude relationship) that are more directly related to the function of the brainstem saccade generator.²⁵ Such studies lend support to the idea that microsaccadic metrics may be a useful tool for an accurate diagnosis, as well as for evaluating ongoing therapies in neurodegenerative disorders, such as AD.

Frontotemporal dementia (FTD)

Clinical manifestation

The majority of patients with FTD develop the condition in the presenium, with the onset usually occurring between 45 and 60 years of age.²⁶ About 50% of patients have a positive family history in a first-degree relative. An abnormality of chromosome 17 was present in affected members of a family with an autosomal dominant form of the disease.²⁷ The incidence of FTD in relation to presenile AD is estimated to be at least 1:5. FTD comprises three core clinical dementia syndromes, a behavioural and dysexecutive (or frontal) variant called frontotemporal lobar dementia and two forms of primary

progressive aphasia, a temporal lobe variant, also called semantic dementia (SD), and a progressive nonfluent aphasia (PA).²⁸ The diagnosis of each of these FTLT clinical syndromes relies mainly on the combination of progressive behavioural and neuropsychological impairments and the exclusion of others.

Research findings

Studies of saccades in FTD have found normal reflexive saccades, but impairment in the ability to inhibit a reflexive saccade in the antisaccade task, that is, impaired reflexive saccade inhibition, except in the SD group.^{29,30} However, they were able to self-correct the antisaccade errors as well as controls, in contrast to patients with AD, corticobasal degeneration (CBD), and PSP. Interestingly there was a positive correlation between antisaccade performance and the volume of a segment of the right frontal eye field using an unbiased voxel-based morphometric analysis of grey matter volume in their structural MRI images.³⁰ Findings in a recent study have shown that saccades are abnormal in FTD, reflecting reduced decision-making speed, and that these abnormalities related to atrophy of the left frontal eye field. In addition, patients with FTD had an increased incidence of early saccades, which may be due to reduced inhibition of primitive responses.³¹

Although FTLT, CBD, and PSP might present with similar pathology, they do represent distinct syndromes.³² The results of the ocular motor studies so far suggest that saccadic analysis may be useful in differentiating these groups (saccadic gain and velocity, and antisaccade performance).^{19,33}

Dementia with lewy bodies (DLB)

Clinical manifestation

DLB is now recognized as one of the most common dementias in the elderly after AD. It can be recognized on the basis of several clinical characteristics including progressive dementia with marked slowing and fluctuations, persistent visual hallucinations, and an extrapyramidal syndrome. Several other clinical and imaging features are highly suggestive, such as the presence of rapid eye movement sleep disorder, severe sensitivity to neuroleptics, and specific neuroimaging abnormalities.

Ocular motor manifestations

Research findings

In a comparison of saccades in patients with AD, DLB and PD dementia (PDD), and controls, those with DLB

and PPD were impaired in both reflexive saccade execution (gap and overlap latencies) and complex saccade performance (target prediction, error decisions, and antisaccades errors).¹⁹ Patients with AD were only impaired in complex saccade performance, but not reflexive saccade execution. Impaired saccade execution in reflexive tasks allowed discrimination between DLB *vs* AD. It was concluded that impairments in reflexive saccades may be helpful for differential diagnosis and are minimal when either cortical (AD) or nigrostriatal neurodegeneration (PD) exists solely; however, they become prominent with combined cortical and subcortical neurodegeneration in PDD and DLB. The similarities in saccade performance in PDD and DLB underline the overlap between these conditions and underscore differences between AD and PD.¹²

Basal ganglia disorders

The basal ganglia have a vital role in the generation of saccades and it is not surprising that many of the diseases of the basal ganglia give rise to disturbances of saccades.

Parkinson's disease

Idiopathic PD (IPD) is a progressive neurodegenerative disorder that results in a loss of dopamine in the basal ganglia giving rise to tremor, rigidity, bradykinesia, and postural instability.

Clinical ocular motor findings

Ocular motor abnormalities that might be detected during a routine clinical examination include blepharospasm, paucity of blinking, apraxia of lid opening, visual neglect, reduced vergence, reduced upgaze, and blurred vision.³⁴

Research findings

Abnormalities of eye movements, especially in saccades are known to occur in PD. To date, several studies have presented quantitative data from studying different types of saccadic eye movements in PD, but early results were conflicting. Although some authors found that saccadic velocity was preserved,^{35,36} others did not.^{37,38} As pointed out,³⁶ these discrepancies could have been attributed to methodological differences. In most studies, the patients were taking various antiparkinsonian drugs that we now know may have profound effects on eye movements.

Typically, even at the earlier stages of the disease, the most consistent ocular motor abnormality in PD is

saccadic hypometria in which the primary saccade undershoots the target, especially vertically.^{39–41} This was initially demonstrated in saccades executed to verbal command,⁴² in the dark,⁴³ or to fixed targets.³⁷ Predictive saccades also show hypometria, in addition to difficulty in anticipating the stimulus,^{36,44} and in unilaterally affected patients the abnormalities were found to be lateralized.⁴⁵ There are also deficits in initiation and performance of internally mediated tasks, including antisaccades and memory-tasks.^{40,44,46–48} The memory-guided task seems to be the most sensitive, and performance gets worse as disease progresses.^{46,47,49–51} Mild to moderate PD patients show a marked increase in saccade amplitudes.⁵² Saccadic latency is typically normal or mildly increased compared with controls.^{36,38,53}

Studies of scanpaths of saccades during visuospatial sorting tasks have provided insights into the cognitive changes in PD.⁴ In the 'Tower of London' task, that tests working memory and planning, patients have to rearrange coloured balls to fit a particular pattern. After analysing the scanpaths of PD patients in this task compared with those of controls, it was suggested that PD patients kept forgetting the arrangement of the test objects,⁵⁴ implying a deficiency in their spatial working memory.⁵⁵

Advanced PD patients may show greater abnormalities on particular tests as compared with mild PD patients.⁵ For example, they make more directional errors in the antisaccade task and have increased mean latencies⁵³ that increase as the disease progresses;⁴⁸ this is more evident when patients are on anticholinergic medication.⁵⁶ It has been suggested that in advanced PD, brain structures other than the basal ganglia such as the frontal lobe,⁵⁷ might produce these saccadic deficits.

If endogenously and exogenously driven saccades are differentially affected in PD, a task such as the antisaccade paradigm that involves both should demonstrate impairment. Some studies have found no significant impairment in the performance of PD patients compared with age-matched controls,^{47,58} and others have shown impaired performance.^{48,53,56,59,60} It is difficult to draw firm conclusions from these studies because of methodological difficulties; however, the one study that employed a 'gap' paradigm and tested patients in their 'OFF' state, demonstrated more errors, increased latency, and reduced gain in patients with mild to moderate PD,⁵⁹ compared with controls. However, if reflexive (pro-) and antisaccade tasks are mixed up in a block, as opposed to the usual single-task blocks normally used, then PD patients showed a marked increase in prosaccade and antisaccade error rates in repeated trials.⁶¹

Response to treatment

Studies looking into the effect of L-dopa are not consistent and sometimes even conflicting, which may be owing to an inadequate number of subjects studied.

A few studies have shown beneficial effects on the parameters of voluntary saccades,^{39,42} and on the ability to perform sequences of MGS,⁴⁹ but none has ever demonstrated any improvement in the most characteristic abnormality in PD, the hypometria of MGS. Recent studies have agreed that L-dopa and dopamine agonists shorten the latency of these voluntary saccades,^{62,63} whereas they prolong the latency of both externally guided or triggered saccades.⁶⁴

Several studies have examined the effect of STN stimulation on saccades. Stimulation of the STN reduced reflexive saccadic latencies,^{3,65} increased the amplitude,^{66,67} and produced a marked improvement in the gain of MGS.⁶⁸ There is also a single case report of a similar improvement in MGS, as well as antisaccades, in a patient with a GPi electrode when the stimulator is turned on.⁶⁹ Depending on the location of the electrode fixation instability may occur.⁷⁰ A disruption of ocular fixation has also been reported after a unilateral pallidotomy.⁷¹

Differential diagnosis

Clinically obvious impairment in vertical eye movements is a characteristic of PSP, although it may be seen in other conditions such as diffuse Lewy body disease,⁸ CBD,⁷² amyotrophic lateral sclerosis,⁷³ post-encephalitic parkinsonism,⁷⁴ and Creutzfeldt–Jacob disease.⁷⁵ In PSP, slowing of vertical saccades precedes ophthalmoplegia and is probably the earliest sign of ocular motor involvement. A supranuclear gaze palsy may be seen in CBD, but usually only when the disease is advanced.⁷⁶ Eye signs are rarely an early feature of MSA, but in some cases may mimic PD.

Several studies are using eye movements to differentiate parkinsonian-like syndromes, although it is still not clear to what extent eye movement recordings are helpful in discriminating among them. A couple of small studies have examined simple saccadic metrics in the horizontal, vertical, and diagonal planes in patients with PD, MSA, pure akinesia, PSP,⁷⁷ and CBD.⁴¹ It was found that compared with age-matched controls only patients with PSP had slow saccades (in any direction), and only patients with CBD had increased saccadic latency. Other parameters such as hypometria, vestibulo-ocular responses, and smooth pursuit did not discriminate between groups, although deviation of oblique saccades towards the horizontal plane was more marked in patients with pure akinesia and PSP.

In another study,⁵⁸ patients with CBD had greater saccadic latency, and those with PSP more marked hypometria and worse antisaccade performance compared with patients with PD, however, there were no saccadic criteria by which patients with MSA could be differentiated from those with PD. Thus detailed eye movement analysis may be helpful in identifying patients with PSP and possibly CBD, but until there is more data on its sensitivity and specificity using large prospectively studied patient cohorts, it is difficult to recommend it for routine use in the diagnosis of parkinsonian disorders.

Huntington's disease (HD)

HD is a neurodegenerative disorder, due to an inherited autosomal dominant genetic mutation, characterized by chorea, cognitive impairment leading to dementia, and psychiatric disturbances with a clinical onset in the 30s.

Clinical ocular motor findings

For HD, the challenge is to predict disease onset given that we can test for the presence of the abnormal huntingtin gene on chromosome 4. Ocular motor impairment is among the first manifestations in HD,⁷⁸ and the main abnormality involves the saccadic system to a greater extent than the pursuit system. This has been attributed to the close involvement of the basal ganglia with the saccadic control circuit.^{79,80}

Research findings

Impairment of both vertical and horizontal saccades was originally reported in patients suffering from manifest HD.⁸¹ Contrary to earlier eye movement findings on premanifest HD individuals that reported intact performance,^{82,83} a number of recent studies have reported deficits even in premanifest subjects. Initiation deficits of voluntary guided saccades, saccadic slowing, and delayed reflexive saccades were present.^{84–86} When compared with controls, premanifest individuals also show impairment in the antisaccadic and memory-guided tasks and longer latencies, especially during the latter. Furthermore, the saccadometry research tool has proved valuable in separating premanifest, manifest, and controls who showed an increased incidence of early saccades with unusually short latencies.^{84–89}

Manifest patients early in the course of their disease, exhibit reduced saccadic velocity,^{78,81,90} impaired initiation of saccades, an increase in the frequency of square-wave jerks, and an increase in saccadic latencies, that is greater for voluntary than reflexive saccades. They have excessive distractibility during attempted fixation,

even when specifically instructed to maintain fixation on a centrally located target.^{78,91} HD patients also increased distractibility in the antisaccade task.^{91,92} Impaired initiation of saccades was manifested by increased latency and the inability to make a saccade without head thrust or blink.⁷⁸ This behaviour is similar to that of patients with congenital ocular motor apraxia. Volitional saccades are also often hypometric.^{84,93,94} In addition, saccadic hypometria has been documented in mildly affected HD patients.^{78,91–93,95–99}

Later on in the disease, manifest patients usually begin to show more prominent slowing of saccades, as well as smooth pursuit deficits. Eventually, a reduced range of eye movements is observed with vertical saccades affected more than horizontal ones.^{5,78,96} Patients who become manifest at an earlier stage tend to have slower velocity saccades, and it has been suggested that those patients are more likely to have inherited the gene from their paternal side.⁹³ Longitudinal studies of saccadic eye movements have reported significant progressive slowing and prolongation of reaction times and despite the great individual variation, impairment of the initial saccadic velocity is more prominent in younger patients.¹⁰⁰

All the findings mentioned above can be attributed to the malfunction in parallel pathways that are utilised for the various saccadic eye movement behaviours in different saccadic paradigms. As Hikosaka *et al*⁷⁹ have described, a neurodegenerative disease affecting the frontal lobes or the caudate nucleus that inhibits the substantia nigra, pars reticulata (SNpr), the major outflow centre for saccades in the basal ganglia, may lead

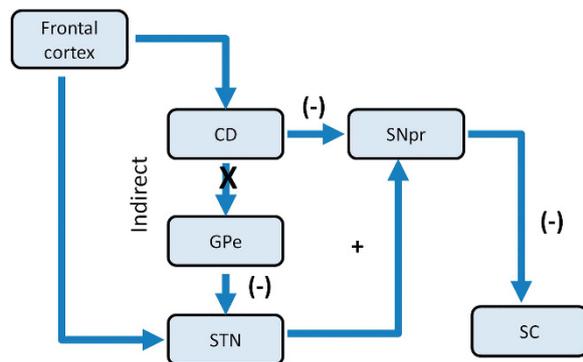

Figure 1 Schematic illustration showing two pathways projecting to superior colliculus (SC) via pars reticulata (SNpr), termed the direct and indirect pathways. Excitatory projections to the caudate from the frontal cortex trigger saccades via the indirect pathway. CD inhibits the SNpr, which tonically inhibits the SC. Excitation of CN could lead to disinhibition of SC and thus generation of saccades. The direct pathway may mediate saccade initiation by decreasing GABAergic connections within the SC. A possible mechanism by which HD interferes with saccades is by disruption of the indirect pathway as shown at the point marked X; (-) inhibitory, + excitatory.

to difficulties in initiating voluntary saccades in tasks that might require learned or predictive behaviour. Furthermore, HD also affects the SNpr¹⁰¹ and as the SNpr inhibits the superior colliculus (SC), it could therefore affect saccades to visual stimuli. Two distinct pathways project to the SC, working sequentially to suppress planned eye movements. One of them may be disrupted in HD as shown in Figure 1.

The strong correlation between the worsening of saccadic performance and disease severity, particularly in later stages of the disease, indicates that abnormalities in eye movements might be a useful and sensitive clinical marker not only in assessing motor and functional changes in HD individuals, but also in separating manifest from premanifest individuals.

Conflict of interest

The authors declare no conflict of interest.

References

- 1 Kennard C, Leigh RJ. *Using Eye Movements as an Experimental Probe of Brain Function, Volume 171 Progress in Brain Research*. Elsevier: Amsterdam, The Netherlands, 2008.
- 2 Antoniadis CA, Xu Z, Mason SL, Carpenter RH, Barker RA. Huntington's disease: changes in saccades and hand-tapping over 3 years. *J Neurol* 2010; **257**(11): 1890–1898.
- 3 Antoniadis CA, Buttery P, Fitzgerald JJ, Barker RA, Carpenter RH, Watts C. Deep brain stimulation: eye movements reveal anomalous effects of electrode placement and stimulation. *PLoS One* 2012; **7**(3): e32830.
- 4 Leigh RJ, Kennard C. Using saccades as a research tool in the clinical neurosciences. *Brain* 2004; **127**: 460–477.
- 5 Leigh RJ, Zee DS. *The Neurology of Eye Movements: New York*. Oxford University Press, 2006.
- 6 Kaufman LD, Pratt J, Levine B, Black SE. Antisaccades: a probe into the dorsolateral prefrontal cortex in Alzheimer's disease. A critical review. *J Alzheimers Dis* 2010; **19**(3): 781–793.
- 7 Hershey LA, Whicker Jr L, Abel LA, Dell'Osso LF, Tracis S, Grossniklaus D. Saccadic latency measurements in dementia. *Arch Neurol* 1983; **40**(9): 592–593.
- 8 Fletcher WA, Sharpe JA. Saccadic eye movement dysfunction in Alzheimer's disease. *Ann Neurol* 1986; **20**(4): 464–471.
- 9 Moser A, Kompf D, Olschinka J. Eye movement dysfunction in dementia of the Alzheimer type. *Dementia* 1995; **6**(5): 264–268.
- 10 Lueck KL, Mendez MF, Perryman KM. Eye movement abnormalities during reading in patients with Alzheimer disease. *Neuropsychiatry Neuropsychol Behav Neurol* 2000; **13**(2): 77–82.
- 11 Schewe HJ, Uebelhack R, Vohs K. Abnormality in saccadic eye movement in dementia. *Eur Psychiatry* 1999; **14**(1): 52–53.
- 12 Mosimann UP, Muri RM, Burn DJ, Felblinger J, O'Brien JT, McKeith IG. Saccadic eye movement changes in

- Parkinson's disease dementia and dementia with Lewy bodies. *Brain* 2005; **128**(Pt 6): 1267–1276.
- 13 Pirozzolo FJ, Hansch EC. Oculomotor reaction time in dementia reflects degree of cerebral dysfunction. *Science* 1981; **214**(4518): 349–351.
 - 14 Shafiq-Antonacci R, Maruff P, Masters C, Currie J. Spectrum of saccade system function in Alzheimer disease. *Arch Neurol* 2003; **60**(9): 1272–1278.
 - 15 Garbutt S, Matlin A, Hellmuth J, Schenk AK, Johnson JK, Rosen H *et al*. Oculomotor function in frontotemporal lobar degeneration, related disorders and Alzheimer's disease. *Brain* 2008; **131**(Pt 5): 1268–1281.
 - 16 Scinto LF, Daffner KR, Castro L, Weintraub S, Vavrik M, Mesulam MM. Impairment of spatially directed attention in patients with probable Alzheimer's disease as measured by eye movements. *Arch Neurol* 1994; **51**(7): 682–688.
 - 17 Abel LA, Unverzagt F, Yee RD. Effects of stimulus predictability and interstimulus gap on saccades in Alzheimer's disease. *Dement Geriatr Cogn Disord* 2002; **13**(4): 235–243.
 - 18 Currie J, Ramsden B, McArthur C, Maruff P. Validation of a clinical antisaccadic eye movement test in the assessment of dementia. *Arch Neurol* 1991; **48**(6): 644–648.
 - 19 Garbutt S, Matlin A, Hellmuth J, Schenk AK, Johnson JK, Rosen H *et al*. Oculomotor function in frontotemporal lobar degeneration, related disorders and Alzheimer's disease. *Brain* 2008; **131**(5): 1268–1281.
 - 20 Crawford TJ, Higham S, Renvoize T, Patel J, Dale M, Suriya A *et al*. Inhibitory control of saccadic eye movements and cognitive impairment in Alzheimer's disease. *Biological Psychiatry* 2005; **57**(9): 1052–1060.
 - 21 Heuer HW, Mirsky JB, Kong EL, Dickerson BC, Miller BL, Kramer JH *et al*. Antisaccade task reflects cortical involvement in mild cognitive impairment. *Neurology* 2013; **81**(14): 1235–1243.
 - 22 Hutton JT, Nagel JA, Loewenson RB. Eye tracking dysfunction in Alzheimer-type dementia. *Neurology* 1984; **34**(1): 99–102.
 - 23 Fletcher WA, Sharpe JA. Smooth pursuit dysfunction in Alzheimer's disease. *Neurology* 1988; **38**(2): 272–277.
 - 24 Kapoula Z, Yang Q, Otero-Millan J, Xiao S, Macknik SL, Lang A *et al*. Distinctive features of microsaccades in Alzheimer's disease and in mild cognitive impairment. *Age (Dordr)* 2014; **36**(2): 535–543.
 - 25 Otero-Millan J, Macknik SL, Serra A, Leigh RJ, Martinez-Conde S. Triggering mechanisms in microsaccade and saccade generation: a novel proposal. *Ann N Y Acad Sci* 2011; **1233**: 107–116.
 - 26 Boxer AL, Miller BL. Clinical features of frontotemporal dementia. *Alzheimer Dis Assoc Disord* 2005; **19**(Suppl 1): S3–S6.
 - 27 Basun H, Almkvist O, Axelman K, Brun A, Campbell TA, Collinge J *et al*. Clinical characteristics of a chromosome 17-linked rapidly progressive familial frontotemporal dementia. *Arch Neurol* 1997; **54**(5): 539–544.
 - 28 Neary D, Snowden JS, Gustafson L, Passant U, Stuss D, Black S *et al*. Frontotemporal lobar degeneration: a consensus on clinical diagnostic criteria. *Neurology* 1998; **51**(6): 1546–1554.
 - 29 Meyniel C, Rivaud-Pechoux S, Damier P, Gaymard B. Saccade impairments in patients with fronto-temporal dementia. *J Neurol Neurosurg Psychiatry* 2005; **76**(11): 1581–1584.
 - 30 Boxer AL, Garbutt S, Rankin KP, Hellmuth J, Neuhaus J, Miller BL *et al*. Medial Versus Lateral Frontal Lobe Contributions to Voluntary Saccade Control as Revealed by the Study of Patients with Frontal Lobe Degeneration. *J Neurosci* 2006; **26**(23): 6354–6363.
 - 31 Burrell JR, Hornberger M, Carpenter RH, Kiernan MC, Hodges JR. Saccadic abnormalities in frontotemporal dementia. *Neurology* 2012; **78**(23): 1816–1823.
 - 32 Sha S, Hou C, Viskontas IV, Miller BL. Are frontotemporal lobar degeneration, progressive supranuclear palsy and corticobasal degeneration distinct diseases? *Nat Clin Pract Neurol* 2006; **2**(12): 658–665.
 - 33 Boxer AL, Garbutt S, Seeley WW, Jafari A, Heuer HW, Mirsky J *et al*. Saccade abnormalities in autopsy-confirmed frontotemporal lobar degeneration and Alzheimer disease. *Arch Neurol* 2012; **69**(4): 509–517.
 - 34 Repka MX, Claro MC, Loupe DN, Reich SG. Ocular motility in Parkinson's disease. *J Pediatr Ophthalmol Strabismus* 1996; **33**(3): 144–147.
 - 35 DeJong JD, Jones GM. Akinesia, hypokinesia, and bradykinesia in the oculomotor system of patients with Parkinson's disease. *Exp Neurol* 1971; **32**(1): 58–68.
 - 36 Bronstein AM, Kennard C. Predictive ocular motor control in Parkinson's disease. *Brain* 1985; **108**(Pt 4): 925–940.
 - 37 Shibasaki H, Tsuji S, Kuroiwa Y. Oculomotor abnormalities in Parkinson's disease. *Arch Neurol* 1979; **36**(6): 360–364.
 - 38 White OB, Saint-Cyr JA, Tomlinson RD, Sharpe JA. Ocular motor deficits in Parkinson's disease. II. Control of the saccadic and smooth pursuit systems. *Brain* 1983; **106**(Pt 3): 571–587.
 - 39 Rascol O, Clanet M, Montastruc JL, Simonetta M, Soulier-Esteve MJ, Doyon B *et al*. Abnormal ocular movements in Parkinson's disease. Evidence for involvement of dopaminergic systems. *Brain* 1989; **112**(Pt 5): 1193–1214.
 - 40 Muller C, Wenger S, Fertl L, Auff E. Initiation of visual-guided random saccades and remembered saccades in parkinsonian patients with severe motor-fluctuations. *J Neur Transm* 1994; **7**(2): 101–108.
 - 41 Rottach KG, Riley DE, DiScenna AO, Zivotofsky AZ, Leigh RJ. Dynamic properties of horizontal and vertical eye movements in parkinsonian syndromes. *Ann Neurol* 1996; **39**(3): 368–377.
 - 42 Highstein S, Cohen B, Mones R. Changes in saccadic eye movements of patients with Parkinson's disease before and after L-dopa. *Trans Am Neurol Assoc* 1969; **94**: 277–279.
 - 43 Teravainen H, Calne DB. Studies of parkinsonian movement: 2. Initiation of fast voluntary eye movement during postural disturbance. *Acta Neurol Scand* 1980; **62**(3): 149–157.
 - 44 Crawford T, Goodrich S, Henderson L, Kennard C. Predictive responses in Parkinson's disease: manual keypresses and saccadic eye movements to regular stimulus events. *J Neurol Neurosurg Psychiatry* 1989; **52**(9): 1033–1042.
 - 45 Ventre J, Zee DS, Papageorgiou H, Reich S. Abnormalities of predictive saccades in hemi-Parkinson's disease. *Brain* 1992; **115**(Pt 4): 1147–1165.
 - 46 Crawford TJ, Henderson L, Kennard C. Abnormalities of nonvisually-guided eye movements in Parkinson's disease. *Brain* 1989; **112**(Pt 6): 1573–1586.
 - 47 Lueck CJ, Tanyeri S, Crawford TJ, Henderson L, Kennard C. Antisaccades and remembered saccades in

- Parkinson's disease. *J Neurol Neurosurg Psychiatry* 1990; **53**(4): 284–288.
- 48 Crevits L, De Ridder K. Disturbed striatoprefrontal mediated visual behaviour in moderate to severe parkinsonian patients. *J Neurol Neurosurg Psychiatry* 1997; **63**(3): 296–299.
- 49 Vermersch AI, Rivaud S, Vidailhet M, Bonnet AM, Gaymard B, Agid Y *et al.* Sequences of memory-guided saccades in Parkinson's disease. *Ann Neurol* 1994; **35**(4): 487–490.
- 50 Armstrong IT, Chan F, Riopelle RJ, Munoz DP. Control of saccades in Parkinson's disease. *Brain Cogn* 2002; **49**(2): 198–201.
- 51 MacAskill MR, Anderson TJ, Jones RD. Adaptive modification of saccade amplitude in Parkinson's disease. *Brain* 2002; **125**(Pt 7): 1570–1582.
- 52 Winograd-Gurvich C, Georgiou-Karistianis N, Fitzgerald PB, Millist L, White OB. Self-paced saccades and saccades to oddball targets in Parkinson's disease. *Brain Res* 2006; **1106**(1): 134–141.
- 53 Chan F, Armstrong IT, Pari G, Riopelle RJ, Munoz DP. Deficits in saccadic eye-movement control in Parkinson's disease. *Neuropsychologia* 2005; **43**(5): 784–796.
- 54 Hodgson TL, Bajwa A, Owen AM, Kennard C. The strategic control of gaze direction in the Tower-of-London task. *J Cogn Neurosci* 2000; **12**(5): 894–907.
- 55 Kennard C. Scanpaths: the path to understanding abnormal cognitive processing in neurological disease. *Ann N Y Acad Sci* 2002; **956**: 242–249.
- 56 Kitagawa M, Fukushima J, Tashiro K. Relationship between antisaccades and the clinical symptoms in Parkinson's disease. *Neurology* 1994; **44**(12): 2285–2289.
- 57 Dubois B, Pillon B, Sternin N, Lhermitte F, Agid Y. Age-induced cognitive disturbances in Parkinson's disease. *Neurology* 1990; **40**(1): 38–41.
- 58 Vidailhet M, Rivaud S, Gouider-Khouja N, Pillon B, Bonnet AM, Gaymard B *et al.* Eye movements in parkinsonian syndromes. *Ann Neurol* 1994; **35**(4): 420–426.
- 59 Briand KA, Strallow D, Hening W, Poizner H, Sereno AB. Control of voluntary and reflexive saccades in Parkinson's disease. *Exp Brain Res* 1999; **129**(1): 38–48.
- 60 Amador SC, Hood AJ, Schiess MC, Izor R, Sereno AB. Dissociating cognitive deficits involved in voluntary eye movement dysfunctions in Parkinson's disease patients. *Neuropsychologia* 2006; **44**(8): 1475–1482.
- 61 Rivaud-Pechoux S, Vidailhet M, Brandel JP, Gaymard B. Mixing pro- and antisaccades in patients with parkinsonian syndromes. *Brain* 2007; **130**(Pt 1): 256–264.
- 62 Michell AW, Xu Z, Fritz D, Lewis SJ, Foltyniec T, Williams-Gray CH *et al.* Saccadic latency distributions in Parkinson's disease and the effects of L-dopa. *Exp Brain Res* 2006; **174**(1): 7–18.
- 63 Yugeta A, Terao Y, Fukuda H, Ugawa Y. Effects of levodopa on saccade performance in Parkinson's disease. *Mov Disord* 2008; **23**(Suppl 1): S296.
- 64 Hood AJ, Amador SC, Cain AE, Briand KA, Al-Refai AH, Schiess MC *et al.* Levodopa slows prosaccades and improves antisaccades: An eye movement study in Parkinson's disease. *J Neurol Neurosurg Psychiatry* 2007; **78**: 565–570.
- 65 Temel Y, Visser-Vandewalle V, Carpenter RH. Saccadometry: a novel clinical tool for quantification of the motor effects of subthalamic nucleus stimulation in Parkinson's disease. *Exp Neurol* 2009; **216**(2): 481–489.
- 66 Sauleau P, Pollak P, Krack P, Courjon JH, Vighetto A, Benabid AL *et al.* Subthalamic stimulation improves orienting gaze movements in Parkinson's disease. *Clin Neurophysiol* 2008; **119**(8): 1857–1863.
- 67 Yugeta A, Terao Y, Fukuda H, Hikosaka O, Yokochi F, Okiyama R *et al.* Effects of STN stimulation on the initiation and inhibition of saccade in Parkinson disease. *Neurology* 2010; **74**(9): 743–748.
- 68 Rivaud-Pechoux S, Vermersch AI, Gaymard B, Ploner CJ, Bejjani BP, Damier P *et al.* Improvement of memory guided saccades in parkinsonian patients by high frequency subthalamic nucleus stimulation. *J Neurol Neurosurg Psychiatry* 2000; **68**(3): 381–384.
- 69 Straube A, Ditterich J, Oertel W, Kupsch A. Electrical stimulation of the posteroventral pallidum influences internally guided saccades in Parkinson's disease. *J Neurol* 1998; **245**(2): 101–105.
- 70 Wark HAC, Garell PC, Walker AL, Basso MA. A case report on fixation instability in Parkinson's disease with bilateral deep brain stimulation implants. *J Neurol Neurosurg Psychiatry* 2008; **79**(4): 443–447.
- 71 O'Sullivan JD, Maruff P, Tyler P, Peppard RF, McNeill P, Currie J. Unilateral pallidotomy for Parkinson's disease disrupts ocular fixation. *J Clin Neurosci* 2003; **10**(2): 181–185.
- 72 Cordato NJ, Halliday GM, McCann H, Davies L, Williamson P, Fulham M *et al.* Corticobasal syndrome with tau pathology. *Mov Disord* 2001; **16**(4): 656–667.
- 73 Averbuch-Heller L, Helmchen C, Horn AK, Leigh RJ, Buttner-Ennervier JA. Slow vertical saccades in motor neuron disease: correlation of structure and function. *Ann Neurol* 1998; **44**(4): 641–648.
- 74 Wenning GK, Jellinger K, Litvan I. Supranuclear gaze palsy and eyelid apraxia in postencephalitic parkinsonism. *J Neural Transm* 1997; **104**(8-9): 845–865.
- 75 Grant MP, Cohen M, Petersen RB, Halmagyi GM, McDougall A, Tusa RJ *et al.* Abnormal eye movements in Creutzfeldt-Jakob disease. *Ann Neurol* 1993; **34**(2): 192–197.
- 76 Rinne JO, Lee MS, Thompson PD, Marsden CD. Corticobasal degeneration. A clinical study of 36 cases. *Brain* 1994; **117**(Pt 5): 1183–1196.
- 77 Antoniadis CA, Carpenter RS, Barker RA. Diagnostic potential of saccadometry in progressive supranuclear palsy. *Biomark Med* 2007; **1**(4): 487–490.
- 78 Leigh RJ, Newman SA, Folstein SE, Lasker AG, Jensen BA. Abnormal ocular motor control in Huntington's disease. *Neurology* 1983; **33**(10): 1268–1275.
- 79 Hikosaka O, Takikawa Y, Kawagoe R. Role of the basal ganglia in the control of purposive saccadic eye movements. *Physiol Rev* 2000; **80**(3): 953–978.
- 80 Hikosaka O. Basal Ganglia Mechanisms of Reward-oriented Eye Movement. *Ann N Y Acad Sci* 2007; **1104**: 229–249.
- 81 Starr A. A disorder of rapid eye movements in Huntington's chorea. *Brain* 1967; **90**(3): 545–564.
- 82 Collewijn H, Went LN, Tamminga EP, Vegter-Van der Vlis M. Oculomotor defects in patients with Huntington's disease and their offspring. *J Neurol Sci* 1988; **86**(2-3): 307–320.
- 83 Rothlind JC, Brandt J, Zee D, Codori AM, Folstein S. Unimpaired verbal memory and oculomotor control in asymptomatic adults with the genetic marker for Huntington's disease. *Arch Neurol* 1993; **50**(8): 799–802.

- 84 Golding CVP, Danchoivijitr C, Hodgson TL, Tabrizi SJ, Kennard C. Identification of an oculomotor biomarker of preclinical Huntington disease. *Neurology* 2006; **67**: 485–487.
- 85 Blekher TJS, Marshall J, White K, Hui S, Weaver M, Gray J *et al.* Saccades in presymptomatic and early stages of Huntington disease. *Neurology* 2006; **67**: 394–399.
- 86 Antoniadou CA, Altham PM, Mason SL, Barker RA, Carpenter R. Saccadometry: a new tool for evaluating presymptomatic Huntington patients. *Neuroreport* 2007; **18**(11): 1133–1136.
- 87 Siemers E, Foroud T, Bill DJ, Sorbel J, Norton Jr JA, Hodes ME *et al.* Motor changes in presymptomatic Huntington disease gene carriers. *Arch Neurol* 1996; **53**(6): 487–492.
- 88 Kirkwood SC, Siemers E, Bond C, Conneally PM, Christian JC, Foroud T. Confirmation of subtle motor changes among presymptomatic carriers of the Huntington disease gene. *Arch Neurol* 2000; **57**(7): 1040–1044.
- 89 Kirkwood SC, Siemers E, Hodes ME, Conneally PM, Christian JC, Foroud T. Subtle changes among presymptomatic carriers of the Huntington's disease gene. *J Neurol Neurosurg Psychiatry* 2000; **69**(6): 773–779.
- 90 Bollen E, Reulen JP, Den Heyer JC, Van der Kamp W, Roos RA, Buruma OJ. Horizontal and vertical saccadic eye movement abnormalities in Huntington's chorea. *J Neurol Sci* 1986; **74**(1): 11–22.
- 91 Lasker AG, Zee DS, Hain TC, Folstein SE, Singer HS. Saccades in Huntington's disease: initiation defects and distractibility. *Neurology* 1987; **37**(3): 364–370.
- 92 Peltsch A, Hoffman A, Armstrong I, Pari G, Munoz DP. Saccadic impairments in Huntington's disease. *Exp Brain Res* 2008; **186**(3): 457–469.
- 93 Lasker AG, Zee DS, Hain TC, Folstein SE, Singer HS. Saccades in Huntington's disease: slowing and dysmetria. *Neurology* 1988; **38**(3): 427–431.
- 94 Tian JR, Zee DS, Lasker AG, Folstein SE. Saccades in Huntington's disease: predictive tracking and interaction between release of fixation and initiation of saccades. *Neurology* 1991; **41**(6): 875–881.
- 95 Lasker AG, Zee DS. Ocular motor abnormalities in Huntington's disease. *Vis Res* 1997; **37**(24): 3639–3645.
- 96 Lasker G, Adrian ZD. Ocular Motor abnormalities in Huntington's disease. *Vis Res* 1997; **37**(24): 3639–3645.
- 97 Blekher TM, Yee RD, Kirkwood SC, Hake AM, Stout JC, Weaver MR *et al.* Oculomotor control in asymptomatic and recently diagnosed individuals with the genetic marker for Huntington's disease. *Vis Res* 2004; **44**: 2729–2736.
- 98 Ali FR, Michell AW, Barker RA, Carpenter RH. The use of quantitative oculometry in the assessment of Huntington's disease. *Exp Brain Res* 2006; **169**(2): 237–245.
- 99 Avanzini G, Girotti F, Caraceni T, Spreafico R. Oculomotor disorders in Huntington's chorea. *J Neurol Neurosurg Psychiatry* 1979; **42**(7): 581–589.
- 100 Rubin AJ, King WM, Reinbold KA, Shoulson I. Quantitative longitudinal assessment of saccades in Huntington's disease. *J Clin Neuro Ophthalmol* 1993; **13**(1): 59–66.
- 101 Oyanagi K, Takeda S, Takahashi H, Ohama E, Ikuta F. A quantitative investigation of the substantia nigra in Huntington's disease. *Ann Neurol* 1989; **26**(1): 13–19.