

Ocular phototherapy

AD Singh

Abstract

Phototherapy can be translated to mean 'light or radiant energy-induced treatment.' Lasers have become the exclusive source of light or radiant energy for all applications of phototherapy. Depending on the wavelength, intensity, and duration of exposure, tissues can either absorb the energy (photocoagulation, thermotherapy, and photodynamic therapy (PDT)) or undergo ionization (photodisruption). For phototherapy to be effective, the energy has to be absorbed by tissues or more specifically by naturally occurring pigment (xanthophyll, haemoglobin, and melanin) within them. In tissues or tumours that lack natural pigment, dyes (verteporphin, Visudyne) with narrow absorption spectrum can be injected intravenously that act as focal absorbent of laser energy after they have preferentially localized within the tumour. Ocular phototherapy has broad applications in treatment of ocular tumours. Laser photocoagulation, thermotherapy, and PDT can be delivered with low rates of complications and with ease in the outpatient setting. Review of the current literature suggests excellent results when these treatments are applied for benign tumours, particularly for vascular tumours such as circumscribed choroidal haemangioma. For primary malignant tumours, such as choroidal melanoma, thermotherapy, and PDT do not offer local tumour control rates that are equivalent or higher than those achieved with plaque or proton radiation therapy. However, for secondary malignant tumours (choroidal metastases), thermotherapy and PDT can be applied as a palliative treatment. Greater experience is necessary to fully comprehend risks, comparative benefits, and complication of ocular phototherapy of ocular tumours.

Eye (2013) 27, 190–198; doi:10.1038/eye.2012.258; published online 14 December 2012

Keywords: phototherapy; tumour

Introduction

Phototherapy can be translated to mean 'light or radiant energy-induced treatment.' For the purpose of this review, the scope of phototherapy will be limited to photocoagulation, thermotherapy, and photodynamic therapy (PDT) as these three modalities are frequently used to treat a wide variety of ocular tumours.

Sources of light

Lasers (light amplification by stimulated emission of radiation) have become the exclusive source of light or radiant energy for all applications of phototherapy in treatment of ocular tumours.^{1,2} Inherent properties of laser such as monochromatic wavelength (single or narrow bandwidth), coherent waves, and non-divergence provide high-energy source that can be easily manipulated.³ Argon and krypton laser have wavelengths within the visible spectrum (400–700 nm). Nd-Yag laser and CO₂ laser emit infrared wavelengths. Excimer laser is in the ultraviolet range.³

Tissue interaction

Depending on the wavelength, intensity, and duration of exposure, tissues can either absorb the energy (photocoagulation, thermotherapy, and PDT) or undergo ionization (photodisruption).³ Ocular phototherapy applications for treatment of ocular tumours are based on principles of absorption of energy. However, the tissue reaction to absorbed energy vary from coagulation or denaturation (photocoagulation), tissue heat (thermotherapy), or release of singlet oxygen (PDT).⁴

Tissue pigments

The light or radiant energy can be easily applied to ocular surface or delivered to the intraocular structures through pupil across the clear media. For phototherapy to be effective, the energy has

Department of Ophthalmic Oncology, Cole Eye Institute, Cleveland Clinic, Cleveland, OH, USA

Correspondence: AD Singh, Department of Ophthalmic Oncology, Cleveland Clinic Cole Eye Institute, 9500 Euclid Avenue, Desk i32, Cleveland, OH 44195, USA
 Tel: +1 216 444 9479; Fax: +1 216 445 2226. E-mail: singha@ccf.org

Received: 8 October 2012
 Accepted: 11 October 2012
 Published online: 14 December 2012

to be absorbed by tissues or more specifically by naturally occurring pigment within them. Based on distribution and absorption spectrum of the pigment, laser source of a particular wavelength can be selected to achieve tissue-specific damage.

Natural pigments Xanthophyll, which is confined to the macula, has a narrow absorption spectrum confined to blue wavelengths. Haemoglobin mostly absorbs blue, green, and yellow wavelengths. Melanin offers least specificity as it has the broadest absorption spectrum that extends across blue, green, yellow, and red wavelengths (Figure 1).³

Injected pigments In tissues or tumours that lack natural pigment such as amelanotic melanoma or choroidal haemangioma, dyes with narrow absorption spectrum can be injected intravenously that act as focal absorbent of laser energy after they have preferentially localized within the tumour. Such targeted phototherapy is the underlying basis of PDT.

Commonly used photosensitizers in treatment of ocular tumours include indocyanine green (to enhance uptake in thermotherapy) and verteporphin (Visudyne).

Photocoagulation

General principles

Photocoagulation is the thermal denaturation of tissues. Tumours containing haemoglobin and melanin can readily absorb argon or krypton laser wavelengths and therefore, on theoretical grounds be considered for treatment of ocular tumours. Overall, the role of photocoagulation is limited because of concerns for tumour dissemination, tumour recurrences, and availability of more effective treatments.

Indications and results

Retinal tumours Small retinoblastoma (<3 mm in base, <2.0 mm in height) can be treated with photocoagulation mostly to the surrounding retina in an attempt to cutoff the vascular supply rather than direct photocoagulation because of concerns for dissemination retinoblastoma cells into the overlying vitreous cavity.⁵ With advent of thermotherapy for retinoblastoma, photocoagulation is used very infrequently.

Retinal capillary haemangioma (RCH; juxtapapillary and extrapapillary variants) have been treated with photocoagulation.^{6,7} Photocoagulation is applied as a combination of direct and feeder vessel occlusion technique.⁸ Overall the control rates vary between 75 and 90%. Photocoagulation is particularly effective in

controlling small extrapapillary tumours (1.5 mm or smaller; Figure 2).⁹ PDT is being increasingly used for treatment of juxtapapillary retinal haemangioma, because of risk of thermal optic nerve damage.¹⁰

Choroidal tumours Choroidal melanoma and choroidal haemangioma have been treated in the past with photocoagulation. As a result of concerns for the lack of efficacy (haemangioma)¹¹ and recurrences (melanoma) over the long term,¹² photocoagulation has been abandoned in favour of PDT (haemangioma) and radiation plaque therapy (melanoma).

Thermotherapy

General principles

Oosterhuis *et al*¹³ introduced the concept of transpupillary thermotherapy (TTT) in 1995. During TTT, the tumour is heated to a temperature of 60–65 °C by means of an infrared diode laser applied via the pupil. The rise in temperature causes cytotoxicity. As original descriptions, several publications have reported use of TTT treatment of retinoblastoma (with or without chemotherapy) and a variety of choroidal tumours (melanoma, haemangioma, and metastases).

Indications and results

Retinoblastoma TTT is generally used for relatively small tumours without associated vitreous or subretinal seeds and is used in conjunction with adjuvant chemotherapy (Figure 3). In a series of 188 tumours that had mean tumour diameter of 3.0 mm and thickness of 2.0 mm, tumour regression was achieved in 86% with a recurrence rate of 14%. Larger tumours are at greater risk for complications such as focal iris atrophy and focal paraxial lens opacity because they require more intense therapy as compared with smaller tumours.^{14,15}

Choroidal melanoma Several investigators have used TTT as primary or sole therapy for 'small' choroidal melanocytic lesions (melanomas <4 mm in height or high-risk naevi with or without documented growth).⁹ Complications of the TTT such as epiretinal membrane, retinal traction, retinal detachment, vascular occlusions, and absolute wedge-shaped scotoma have been reported.¹⁶ However, the main concern is of local tumour recurrence.^{17,18} The published local recurrence rates have ranged from 8 to 56% because of variable inclusion criteria and follow-up times. The pooled data (602 tumours and 100 recurrences), revealed a weighted mean tumour recurrence rate of 17% with median follow-up of 37 months. Of these, 7% were extrascleral (Figure 4).¹⁹

Alternative methods of management (other than observation) such as either proton or plaque radiotherapy offer tumour control rates exceeding 90%.²⁰ We consider it advisable to counsel the patient of a possibility of delayed tumour recurrence when proposing TTT as sole therapy for small choroidal melanoma. TTT is also used as adjunct in combination with plaque radiotherapy, particularly for tumours in

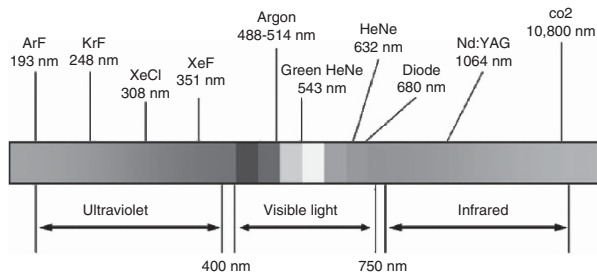

Figure 1 Absorption of visible wavelengths by three ocular pigments (melanin, haemoglobin, and xanthophyll). Modified with permission from Peyman *et al.*³

juxtapapillary location to minimize the risk of juxtapapillary recurrence.²¹

Other choroidal tumours TTT can be a convenient and cost effective treatment option in the management of small choroidal metastatic tumours (thickness <3.5 mm) providing local control.²² Similarly, TTT has also been used to treat circumscribed choroidal haemangioma. In a review of published studies, 42% cases showed complete regression with additional 53% demonstrating partial regression.²³ Complications such as cystoid macular oedema, preretinal fibrosis, focal iris atrophy, and retinal vascular occlusion²³ can be avoided with the use of PDT while achieving equally high response rate.

Photodynamic therapy

General principles

Verteporfin (Visudyne; Novartis; Basel, Switzerland) PDT is a non-thermal, photobiochemical procedure that offers

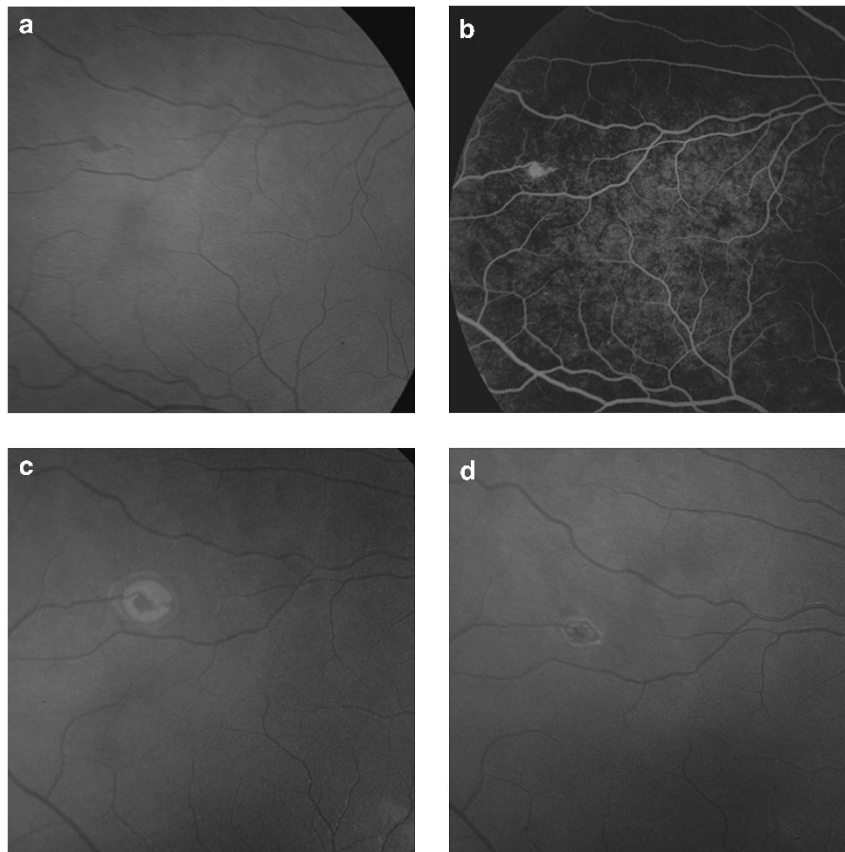

Figure 2 Small RCH observed on surveillance examination in a patient with VHL disease (a). The haemangioma could be visualized with fluorescein angiography (b). Appearance immediately after laser photocoagulation (c). Four weeks later, the haemangioma is partially regressed and surrounded by a chorioretinal scar (d). Reproduced with permission from: Singh AD, Schachat AP. Treatment of retinal capillary hemangioma. In *Ophthalmic Surgery: Principles and Practice* 4ed. Spaeth GL, Danesh-Meyer HV, Goldberg I, Kampik A (Eds). Elsevier-Saunders: Philadelphia; 2012. pp 622–623.

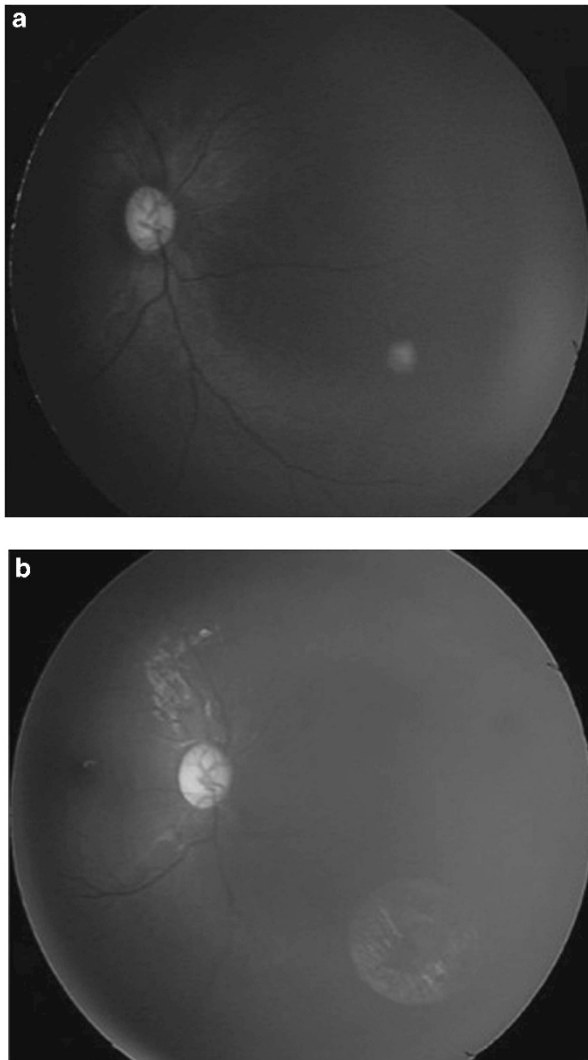

Figure 3 Fundus appearance immediately after thermotherapy of a 1 mm retinoblastoma (a). Four weeks later, the tumour is replaced by a chorio retinal scar (b).

site-specific vascular occlusion and tumour destruction with minimal damage to adjacent neural structures.^{24–26} The safety of PDT has been established treatment of choroidal neovascularization because of age-related macular degeneration.²⁷

Indications and results

Eyelid tumours PDT is used extensively in the field of dermatology for a variety of inflammatory conditions and premalignant and malignant tumours including basal cell carcinoma (BCC).²⁸ PDT has also been used for treatment of periocular BCC in a small number of cases. Preliminary experience suggests promising results without any complications.^{29,30}

Conjunctival tumours The preliminary results suggest that PDT may be an alternative treatment for ocular surface squamous neoplasia, particularly with diffuse presentation.^{31–33}

Retinal tumours PDT with verteporfin causes fewer side effects as it offers site-specific tumour destruction while sparing surrounding structures.²⁶ Moreover, red wavelength has deeper penetration into the haemangioma than laser photocoagulation.³⁴ Verteporfin has enhanced selectivity for tissues (including murine vascular tumourigenic cell lines) with upregulated low-density lipoprotein receptors.²⁶ In addition, intravenously injected verteporfin pools within the RCH, offering a site-specific target for PDT.²⁶ The vascular effects of PDT may include remodelling of the vascular wall with reduced permeability rather than vascular occlusion.^{26,34}

Retinal capillary haemangioma: For reasons outlined above, several investigators have reported their preliminary experience of treating RCH with PDT.^{26,34–36} Both extrapapillary²⁶ and juxtapapillary RCH^{10,34,35} have been treated with varying parameters of laser settings. Except in one case wherein the tumour response to PDT was transient,³⁵ the tumours showed sustained response to PDT including reduced perfusion, shrinkage, and resolution of subretinal fluid.^{10,26,34,36} Visual acuity improved or remained stable in the majority of eyes (67%).

Visually significant complications such as retinal vascular occlusion,²⁶ optic neuropathy,²⁶ vitreous haemorrhage,²⁶ and tractional retinal detachment^{10,36} are observed infrequently. The treatment parameters are based on settings of the TAP protocol or some modifications of it. Increased fluence ($100\text{ J}/\text{cm}^2$) appears to be associated with higher rate of complications especially in the juxtapapillary RCH.²⁶ In our own limited experience, PDT of RCH with TAP parameters is moderately effective in treatment of RCH.¹⁰

Retinal vasoproliferative tumour: As these tumours also have distinct vascular component, PDT can be used to achieve tissue sparing treatment.³⁷

Retinal astrocytic hamartoma: Retinal astrocytomas are benign gliocytic tumours occurring sporadically or in association with tuberous sclerosis. In the setting of tuberous sclerosis, the incidence of astrocytic hamartoma of the retina is about 50%, and these lesions are often bilateral and multiple.³⁸ Their vascular nature likely underlies at least some of the complications, including retinal serous and lipid exudation.^{39–41} Treatment with PDT in a few cases of exudative astrocytic hamartomas with encouraging results has been reported.^{42–44}

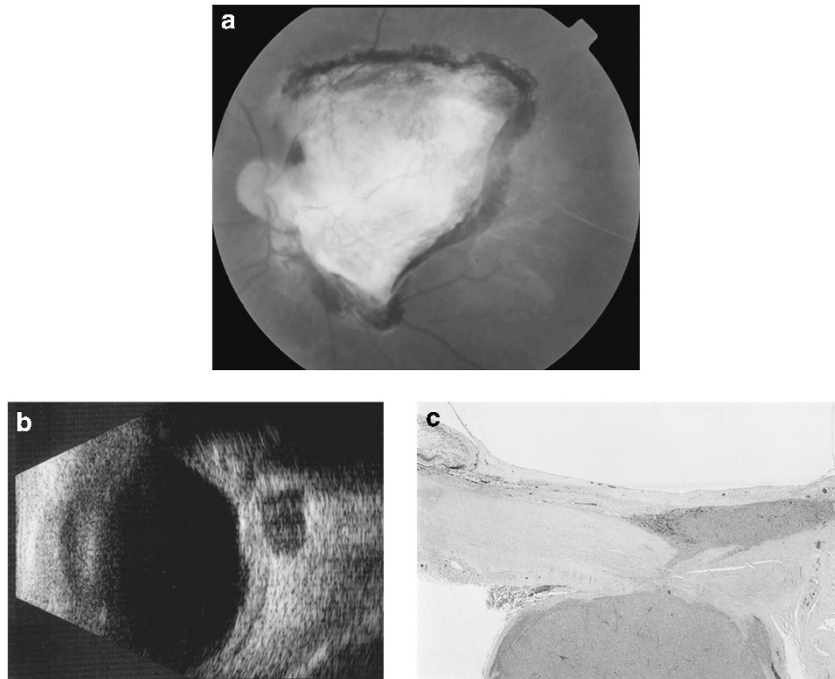

Figure 4 External recurrence following TTT. Fundus photograph showing fibrotic membrane with fine retinal neovascularization at the treated site of small choroidal melanoma following three sessions of TTT (a). B-scan ultrasonograph demonstrated a nodular extrascleral extension along the base of the original tumour (b). Photomicrograph of the posterior pole of the eye with an extensive chorioretinal scar at the site of thermotherapy. Residual deep choroidal tumour extends via a scleral canal to the extrascleral tumour nodule (c). Reproduced with permission from Singh *et al.*¹⁸

Circumscribed choroidal haemangioma Various treatment modalities including argon laser photocoagulation, cryotherapy, external beam radiotherapy, proton beam radiotherapy, episcleral plaque radiotherapy, and TTT have been tried with varying degrees of success in stabilizing or improving visual acuity.⁴⁵ The major limitation of these treatment modalities is the risk of damage to the overlying retina. As indicated above, PDT offers the advantage of tissue-specific treatment.

Overall, excellent anatomical and functional results have been reported (Figure 5).⁴⁵ The treatment technique has varied between investigators with some following TAP protocol^{46–48} and others favouring a bolus injection to compensate for altered haemodynamics within the choroidal haemangioma.^{49–52} We have preferred to use the standard TAP study protocol rather than a bolus injection because of greater experience with TAP study protocol and equally good results obtained in patients treated with either protocol.⁴⁵

Diffuse choroidal haemangioma

Tumour regression and resolution of subretinal fluid in the setting of diffuse choroidal haemangioma (Sturge–

Weber Syndrome) is generally treated with low-dose radiotherapy or proton beam radiotherapy.⁵³ Review of six published cases, suggests that PDT can also be effective.⁵⁴ However, there is a concern for exudative hyper response following PDT (Figure 6).⁵⁵

Choroidal melanoma

Although experimental studies have demonstrated evidence of melanoma regression following PDT⁵⁶ attempts at treatment of choroidal melanoma with PDT in the clinical setting have been disappointing.^{57,58}

Choroidal metastases

Limited clinical experience suggests that PDT is effective in treatment of symptomatic choroidal metastases that have failed chemotherapy.⁵⁹

Conclusions

Ocular phototherapy has broad applications in treatment of ocular tumours. Laser photocoagulation, thermotherapy, and PDT can be delivered with low rates of complications and with ease in the outpatient setting.

Review of the current literature suggests excellent results when these treatments are applied for benign tumours, particularly for vascular tumours such as circumscribed

choroidal haemangioma. For primary malignant tumours, such as choroidal melanoma, thermotherapy, and PDT do not offer local tumour control rates that are



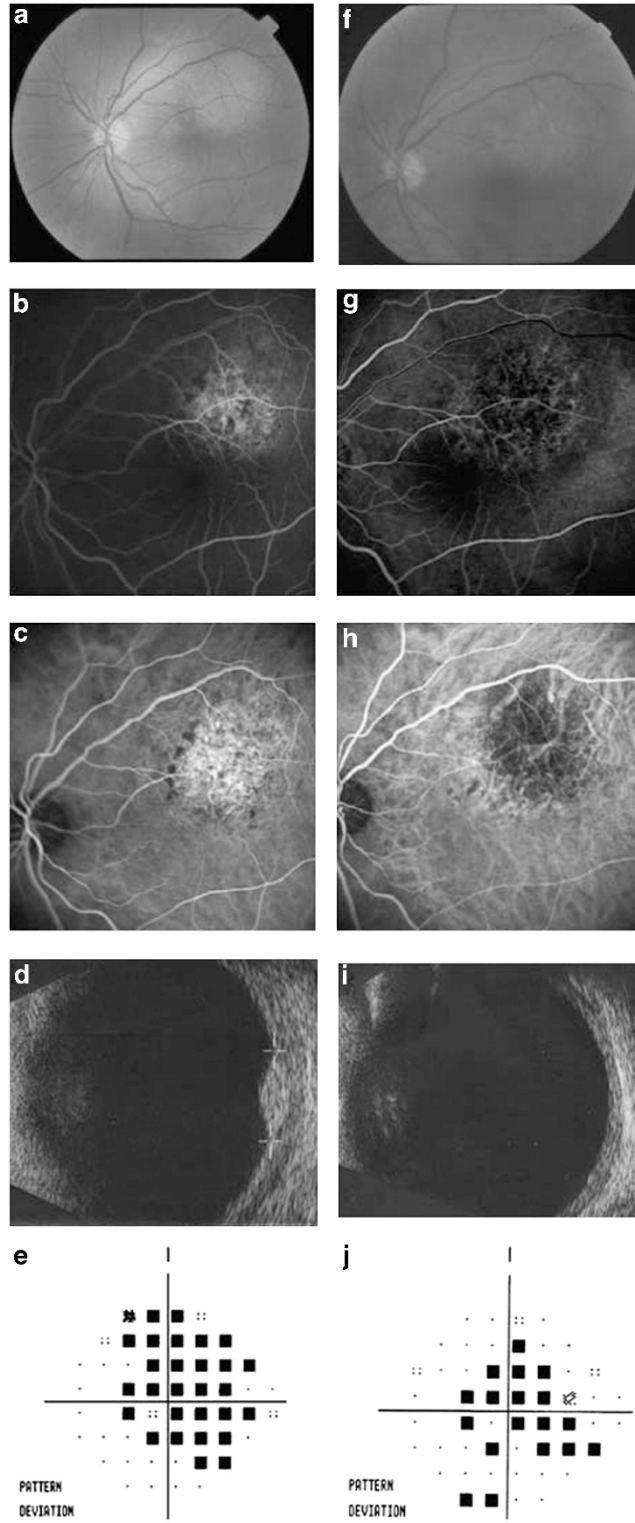

equivalent or higher than those achieved with plaque or proton radiation therapy. However, for secondary malignant tumours (choroidal metastases), thermotherapy and PDT can be applied as a

palliative treatment. Greater experience is necessary to fully comprehend risks, comparative benefits, and complication of ocular phototherapy of ocular tumours.

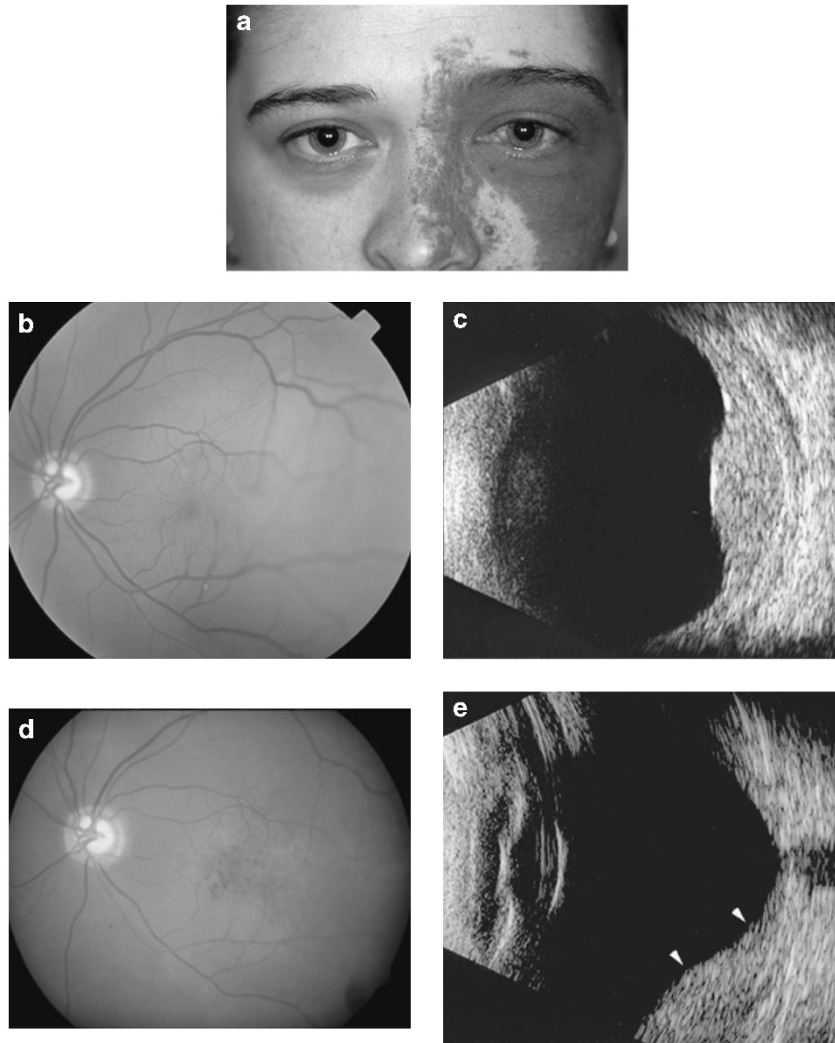

Figure 6 External photograph showing haemangioma distribution typical of Sturge–Weber syndrome (a). Fundus photograph showing diffuse choroidal thickening with a more prominent localized thickening in the temporal quadrant (b). B-scan ultrasonography (c). Note the dome-shaped choroidal mass that blends with the diffusely thickened choroid. Fundus photograph showing prominence of retinal pigmentation at the treatment site (d) with corresponding flattening of the choroidal haemangioma on B-scan ultrasonography (e). Note the flattening of the posterior aspect of choroidal haemangioma (between arrow heads). Reproduced with permission from Singh *et al.*⁵⁵

←
Figure 5 Fundus photograph of the left eye showing an amelanotic juxtafoveal circumscribed choroidal haemangioma (a). Fluorescein angiogram (b, arterio-venous phase). Note circumscribed hyperfluorescence corresponding to the location of the choroidal haemangioma. Indocyanine green angiogram showing hypervascularity and hyperfluorescence because of choroidal haemangioma (c). B-scan ultrasonograph of a dome-shaped choroidal lesion and high internal reflectivity (thickness 2.5 mm) (d). Central visual field defects documented before PDT (e). Post-treatment fundus appearance showing regression of haemangioma (f). Post-treatment fluorescein angiogram showing absence of pre-treatment hyperfluorescence (g). Post-treatment indocyanine green angiogram demonstrating that the choroidal haemangioma is replaced by an area of hypovascular choroid (h). Post-treatment B-scan ultrasonograph showing complete flattening of the choroidal haemangioma (i). Post-treatment central visual field. Note lack of progression of pre-treatment field defects (j). Reproduced with permission from Gupta *et al.*⁶⁰

Conflict of interest

The author declares no conflict of interest.

References

- 1 L'Esperance FJ. *Ophthalmic Lasers*. CV Mosby: St Louis, 1983.
- 2 Fankhauser F, Kwasniewska S. *Laser in Ophthalmology. Basic, Diagnostic and Surgical Aspects*. Kugler Publications: The Hague, 2003.
- 3 Peyman GA, Raichand M, Zeimer RC. Ocular effects of various laser wavelengths. *Surv Ophthalmol* 1984; **28**(5): 391–404.
- 4 Sacu S, Schmidt-Erfurth U. Principles of laser therapy. In: Singh AD, Damato BE, Pe'er J, Murphree AL, Perry JD (eds) *Clinical Ophthalmic Oncology*. Saunders-Elsevier: Philadelphia, 2007, pp 37–39.
- 5 Shields CL, Shields JA, Kiratli H, De Potter PV. Treatment of retinoblastoma with indirect ophthalmoscope laser photocoagulation. *J Pediatr Ophthalmol Strabismus* 1995; **32**(5): 317–322.
- 6 Lane CM, Turner G, Gregor ZJ, Bird AC. Laser treatment of retinal angiomas. *Eye (Lond)* 1989; **3**(Part 1): 33–38.
- 7 Schmidt D, Natt E, Neumann HP. Long-term results of laser treatment for retinal angiomatosis in von Hippel-Lindau disease. *Eur J Med Res* 2000; **5**(2): 47–58.
- 8 Blodi CF, Russell SR, Pulido JS, Folk JC. Direct and feeder vessel photocoagulation of retinal angiomas with dye yellow laser. *Ophthalmology* 1990; **97**(6): 791–795; discussion 796–797.
- 9 Shields CL, Shields JA, Perez N, Singh AD, Cater J. Primary transpupillary thermotherapy for small choroidal melanoma in 256 consecutive cases: outcomes and limitations. *Ophthalmology* 2002; **109**(2): 225–234.
- 10 Sachdeva R, Dadgostar H, Kaiser PK, Sears JE, Singh AD. Verteporfin photodynamic therapy of six eyes with retinal capillary haemangioma. *Acta Ophthalmol* 2010; **88**(8): e334–340.
- 11 Shields CL, Honavar SG, Shields JA, Cater J, Demirci H. Circumscribed choroidal hemangioma: clinical manifestations and factors predictive of visual outcome in 200 consecutive cases. *Ophthalmology* 2001; **108**(12): 2237–2248.
- 12 Brancato R, Menchini U, Pece A. Enucleation after argon laser photocoagulation for choroidal melanoma. *Ann Ophthalmol* 1988; **20**(8): 296–298.
- 13 Oosterhuis JA, Journee-de Korver HG, Kakebeeke-Kemme HM, Bleeker JC. Transpupillary thermotherapy in choroidal melanomas. *Arch Ophthalmol* 1995; **113**(3): 315–321.
- 14 Shields CL, Santos MC, Diniz W, Gunduz K, Mercado G, Cater JR *et al*. Thermotherapy for retinoblastoma. *Arch Ophthalmol* 1999; **117**(7): 885–893.
- 15 Abramson DH, Scheffler AC. Transpupillary thermotherapy as initial treatment for small intraocular retinoblastoma: technique and predictors of success. *Ophthalmology* 2004; **111**(5): 984–991.
- 16 Currie ZI, Rennie IG, Talbot JF. Retinal vascular changes associated with transpupillary thermotherapy for choroidal melanomas. *Retina* 2000; **20**(6): 620–626.
- 17 Zaldivar RA, Aaberg TM, Sternberg Jr, P, Waldron R, Grossniklaus HE. Clinicopathologic findings in choroidal melanomas after failed transpupillary thermotherapy. *Am J Ophthalmol* 2003; **135**(5): 657–663.
- 18 Singh AD, Rundle PA, Berry-Brincat A, Parsons MA, Rennie IG. Extrascleral extension of choroidal malignant melanoma following transpupillary thermotherapy. *Eye (Lond)* 2004; **18**(1): 91–93.
- 19 Singh AD, Kivela T, Seregard S, Robertson D, Bena JF. Primary transpupillary thermotherapy of "small" choroidal melanoma: is it safe? *Br J Ophthalmol* 2008; **92**(6): 727–728.
- 20 Seregard S, Damato B, Fleming P. Uveal malignant melanoma: management options – brachytherapy. In: Singh AD, Damato BE, Pe'er J, Murphree AL, Perry JD (eds) *Clinical Ophthalmic Oncology*. Elsevier-Saunders: Philadelphia, 2007, pp 241–247.
- 21 Sagoo MS, Shields CL, Mashayekhi A, Freire J, Emrich J, Reiff J *et al*. Plaque radiotherapy for juxtapapillary choroidal melanoma: tumor control in 650 consecutive cases. *Ophthalmology* 2011; **118**(2): 402–407.
- 22 Kiratli H, Bilgic S. Transpupillary thermotherapy in the management of choroidal metastases. *Eur J Ophthalmol* 2004; **14**(5): 423–429.
- 23 Gunduz K. Transpupillary thermotherapy in the management of circumscribed choroidal hemangioma. *Surv Ophthalmol* 2004; **49**(3): 316–327.
- 24 Schmidt-Erfurth U, Hasan T, Gragoudas E, Michaud N, Flotte TJ, Birngruber R. Vascular targeting in photodynamic occlusion of subretinal vessels. *Ophthalmology* 1994; **101**(12): 1953–1961.
- 25 Schmidt-Erfurth U, Hasan T, Schomacker K, Flotte T, Birngruber R. *In vivo* uptake of liposomal benzoporphyrin derivative and photothrombosis in experimental corneal neovascularization. *Lasers Surg Med* 1995; **17**(2): 178–188.
- 26 Schmidt-Erfurth UM, Kusserow C, Barbazetto IA, Laqua H. Benefits and complications of photodynamic therapy of papillary capillary hemangiomas. *Ophthalmology* 2002; **109**(7): 1256–1266.
- 27 Group Toa-rmdwptTS. Photodynamic therapy of subfoveal choroidal neovascularization in age-related macular degeneration with verteporfin: one-year results of 2 randomized clinical trials—TAP report. Treatment of age-related macular degeneration with photodynamic therapy (TAP) Study Group. *Arch Ophthalmol* 1999; **117**(10): 1329–1345.
- 28 Lee Y, Baron ED. Photodynamic therapy: current evidence and applications in dermatology. *Semin Cutan Med Surg* 2011; **30**(4): 199–209.
- 29 Kotimaki J. Photodynamic therapy of eyelid basal cell carcinoma. *J Eur Acad Dermatol Venereol* 2009; **23**(9): 1083–1087.
- 30 Puccioni M, Santoro N, Giansanti F, Ucci F, Rossi R, Lotti T *et al*. Photodynamic therapy using methyl aminolevulinic acid in eyelid basal cell carcinoma: a 5-year follow-up study. *Ophthalm Plast Reconstr Surg* 2009; **25**(2): 115–118.
- 31 Hirst LW. Treatment of conjunctival squamous cell carcinoma with photodynamic therapy. *Am J Ophthalmol* 2005; **139**(4): 759–760; author reply 760.
- 32 Barbazetto IA, Lee TC, Abramson DH. Treatment of conjunctival squamous cell carcinoma with photodynamic therapy. *Am J Ophthalmol* 2004; **138**(2): 183–189.
- 33 Sears KS, Rundle PR, Mudhar HS, Rennie IG. The effects of photodynamic therapy on conjunctival in situ squamous cell carcinoma—a review of the histopathology. *Br J Ophthalmol* 2008; **92**(5): 716–717.
- 34 Atebara NH. Retinal capillary hemangioma treated with verteporfin photodynamic therapy. *Am J Ophthalmol* 2002; **134**(5): 788–790.

- 35 Bakri SJ, Sears JE, Singh AD. Transient closure of a retinal capillary hemangioma with verteporfin photodynamic therapy. *Retina* 2005; **25**(8): 1103–1104.
- 36 Aaberg Jr TM, Aaberg Sr TM, Martin DF, Gilman JP, Myles R. Three cases of large retinal capillary hemangiomas treated with verteporfin and photodynamic therapy. *Arch Ophthalmol* 2005; **123**(3): 328–332.
- 37 Barbazetto IA, Smith RT. Vasoproliferative tumor of the retina treated with PDT. *Retina* 2003; **23**(4): 565–567.
- 38 Aronow ME, Nakagawa JA, Gupta A, Traboulsi EI, Singh AD. Tuberous sclerosis complex: genotype/phenotype correlation of retinal findings. *Ophthalmology* 2012; **119**(9): 1917–1923.
- 39 Atkinson A, Sanders MD, Wong V. Vitreous haemorrhage in tuberous sclerosis. Report of two cases. *Br J Ophthalmol* 1973; **57**(10): 773–779.
- 40 Vrabec TR, Augsburger JJ. Exudative retinal detachment due to small noncalcified retinal astrocytic hamartoma. *Am J Ophthalmol* 2003; **136**(5): 952–954.
- 41 Giles J, Singh AD, Rundle PA, Noe KP, Rennie IG. Retinal astrocytic hamartoma with exudation. *Eye (Lond)* 2005; **19**(6): 724–725.
- 42 Eskelin S, Tommila P, Palosaari T, Kivela T. Photodynamic therapy with verteporfin to induce regression of aggressive retinal astrocytomas. *Acta Ophthalmol* 2008; **86**(7): 794–799.
- 43 Mennel S, Hausmann N, Meyer CH, Peter S. Photodynamic therapy for exudative hamartoma in tuberous sclerosis. *Arch Ophthalmol* 2006; **124**(4): 597–599.
- 44 Shields CL, Materin MA, Marr BP, Krepostman J, Shields JA. Resolution of exudative retinal detachment from retinal astrocytoma following photodynamic therapy. *Arch Ophthalmol* 2008; **126**(2): 273–274.
- 45 Singh AD, Kaiser PK, Sears JE, Gupta M, Rundle PA, Rennie IG. Photodynamic therapy of circumscribed choroidal haemangioma. *Br J Ophthalmol* 2004; **88**(11): 1414–1418.
- 46 Madreperla SA. Choroidal hemangioma treated with photodynamic therapy using verteporfin. *Arch Ophthalmol* 2001; **119**(11): 1606–1610.
- 47 Landau IM, Steen B, Seregard S. Photodynamic therapy for circumscribed choroidal haemangioma. *Acta Ophthalmol Scand* 2002; **80**(5): 531–536.
- 48 Porrini G, Giovannini A, Amato G, Ioni A, Pantanetti M. Photodynamic therapy of circumscribed choroidal hemangioma. *Ophthalmology* 2003; **110**(4): 674–680.
- 49 Barbazetto I, Schmidt-Erfurth U. Photodynamic therapy of choroidal hemangioma: two case reports. *Graefes Arch Clin Exp Ophthalmol* 2000; **238**(3): 214–221.
- 50 Jurklies B, Anastassiou G, Ortman S, Schuler A, Schilling H, Schmidt-Erfurth U *et al*. Photodynamic therapy using verteporfin in circumscribed choroidal haemangioma. *Br J Ophthalmol* 2003; **87**(1): 84–89.
- 51 Schmidt-Erfurth UM, Michels S, Kusserow C, Jurklies B, Augustin AJ. Photodynamic therapy for symptomatic choroidal hemangioma: visual and anatomic results. *Ophthalmology* 2002; **109**(12): 2284–2294.
- 52 Verbraak FD, Schlingemann RO, Keunen JE, De Smet MD. Longstanding symptomatic choroidal hemangioma managed with limited PDT as initial or salvage therapy. *Graefes Arch Clin Exp Ophthalmol* 2003; **241**(11): 891–8.
- 53 Zografos L, Egger E, Bercher L, Chamot L, Munkel G. Proton beam irradiation of choroidal hemangiomas. *Am J Ophthalmol* 1998; **126**(2): 261–268.
- 54 Tsipursky MS, Golchet PR, Jampol LM. Photodynamic therapy of choroidal hemangioma in sturge-weber syndrome, with a review of treatments for diffuse and circumscribed choroidal hemangiomas. *Surv Ophthalmol* 2011; **56**(1): 68–85.
- 55 Singh AD, Rundle PA, Vardy SJ, Rennie IG. Photodynamic therapy of choroidal haemangioma associated with Sturge-Weber syndrome. *Eye (Lond)* 2005; **19**(3): 365–367.
- 56 Schmidt-Erfurth U, Bauman W, Gragoudas E, Flotte TJ, Michaud NA, Birngruber R *et al*. Photodynamic therapy of experimental choroidal melanoma using lipoprotein-delivered benzoporphyrin. *Ophthalmology* 1994; **101**(1): 89–99.
- 57 Barbazetto IA, Lee TC, Rollins IS, Chang S, Abramson DH. Treatment of choroidal melanoma using photodynamic therapy. *Am J Ophthalmol* 2003; **135**(6): 898–899.
- 58 Canal-Fontcuberta I, Salomao DR, Robertson D, Cantrill HL, Koozekanani D, Rath PP *et al*. Clinical and histopathologic findings after photodynamic therapy of choroidal melanoma. *Retina* 2012; **32**(5): 942–948.
- 59 Kaliki S, Shields CL, Al-Dahmash SA, Mashayekhi A, Shields JA. Photodynamic therapy for choroidal metastasis in 8 cases. *Ophthalmology* 2012; **119**(6): 1218–1222.
- 60 Gupta M, Singh AD, Rundle PA, Rennie IG. Efficacy of photodynamic therapy in circumscribed choroidal haemangioma. *Eye (Lond)* 2004; **18**(2): 139–142.