

Keywords: glioblastoma; IGF-IR; immunohistochemistry; biomarker; prognosis

IGF-IR: a new prognostic biomarker for human glioblastoma

C Maris¹, N D'Haene¹, A-L Trépant¹, M Le Mercier¹, S Sauvage², J Allard¹, S Rorive^{1,2}, P Demetter¹, C Decaestecker^{2,3} and I Salmon^{*,1,2}

¹Department of Pathology, Erasme University Hospital, Université Libre de Bruxelles (ULB), Brussels 1070, Belgium; ²DIAPath, Center for Microscopy and Molecular Imaging (CMMI), Académie Universitaire Wallonie-Bruxelles, Gosselies 6041, Belgium and ³Laboratories of Image, Signal processing and Acoustics (LISA), Brussels School of Engineering/Ecole Polytechnique de Bruxelles, Université Libre de Bruxelles (ULB), Brussels 1050, Belgium

Background: Glioblastomas (GBMs) are the most common malignant primary brain tumours in adults and are refractory to conventional therapy, including surgical resection, radiotherapy and chemotherapy. The insulin-like growth factor (IGF) system is a complex network that includes ligands (IGFI and IGFII), receptors (IGF-IR and IGF-IIR) and high-affinity binding proteins (IGFBP-1 to IGFBP-6). Many studies have reported a role for the IGF system in the regulation of tumour cell biology. However, the role of this system remains unclear in GBMs.

Methods: We investigate the prognostic value of both the IGF ligands' and receptors' expression in a cohort of human GBMs. Tissue microarray and image analysis were conducted to quantitatively analyse the immunohistochemical expression of these proteins in 218 human GBMs.

Results: Both IGF-IR and IGF-IIR were overexpressed in GBMs compared with normal brain ($P < 10^{-4}$ and $P = 0.002$, respectively). Moreover, with regard to standard clinical factors, IGF-IR positivity was identified as an independent prognostic factor associated with shorter survival ($P = 0.016$) and was associated with a less favourable response to temozolomide.

Conclusions: This study suggests that IGF-IR could be an interesting target for GBM therapy.

Glioblastoma (GBM) is the most common malignant primary brain tumour in adults, accounting for approximately 12–15% of all intracranial neoplasms (Louis *et al*, 2007). Despite the progress made in surgery, radiotherapy and chemotherapy, the overall survival of patients with GBM remains poor, with a 5-year survival rate of 3.3% (Bondy *et al*, 2008).

Several studies identified subtypes of GBM associated with different prognoses or responses to treatment (Phillips *et al*, 2006; Verhaak *et al*, 2010; Le Mercier *et al*, 2012). To develop novel targeted therapies and improve patient outcome, it is imperative to better understand the molecular mechanisms involved in GBM pathogenesis and to identify new biomarkers associated with prognostic values and/or predictive of the response to treatment.

The insulin-like growth factor (IGF) system has a crucial role in tumorigenesis owing to its involvement in apoptosis,

mitogenesis, cell migration, multidrug resistance and radioresistance (Guvakova, 2007; Samani *et al*, 2007). This system consists of soluble ligands (including IGFI and IGFII), cell surface transmembrane receptors (including IGFI receptor (IGF-IR) and IGFII receptor (IGF-IIR)) and soluble binding proteins (IGFBP1 (IGF binding protein-1) through IGFBP-6). The biological activities of IGFs are mediated by cell surface receptors and modulated by complex interactions with binding proteins (Le Roith, 2003; Denley *et al*, 2005; Sachdev and Yee, 2007).

Involvement of the IGF system in GBM pathogenesis is widely supported in the literature. The presence of IGF-IR and IGF-IIR in GBM cell lines has been demonstrated (Friend *et al*, 2001; Schlenska-Lange *et al*, 2008). *In vitro*, IGFs were shown to promote proliferation, survival and migration of GBM cell lines (Friend *et al*, 2001; Brockmann *et al*, 2003; Soroceanu *et al*, 2007;

*Correspondence: Professor I Salmon; E-mail: Isabelle.Salmon@erasme.ulb.ac.be

Received 4 March 2015; revised 2 June 2015; accepted 11 June 2015; published online 20 August 2015

© 2015 Cancer Research UK. All rights reserved 0007–0920/15

Rorive *et al*, 2008; Schlenska-Lange *et al*, 2008). However, reports on the expression of the members of the IGF system in human GBM samples are often limited to small series and thus have not yielded consistent results. Although IGFI expression was observed in the majority of GBMs (Antoniades *et al*, 1992; Sandberg-Nordqvist *et al*, 1993; Hirano *et al*, 1999) using *in situ* hybridisation (100%) or immunohistochemistry (75–100%), IGFI expression was less prevalent, detectable in only 6% of GBMs using *in situ* hybridisation (Soroceanu *et al*, 2007) and in 58% using immunohistochemistry (Suvasini *et al*, 2011). In contrast, Suvasini *et al* (2011) reported that IGFI and IGFI transcript levels evaluated by RT-qPCR do not change between normal brain samples and grade II astrocytomas, grade III astrocytomas and GBMs. Several studies demonstrated IGF-IR expression in the majority of GBM samples analysed by means of *in situ* hybridisation, binding assays or western blotting (Glick *et al*, 1989; Merrill and Edwards, 1990; Antoniades *et al*, 1992; Yin *et al*, 2010), whereas RT-qPCR demonstrated no significant difference in the transcript levels of normal brain samples and low- and high-grade astrocytomas (Suvasini *et al*, 2011). Literature data on IGF-IIR expression are scarce (Antoniades *et al*, 1992; Friend *et al*, 2001; Schlenska-Lange *et al*, 2008).

Considering the results of *in vitro* studies and the expression of IGF-IR in the majority of GBMs, it is surprising that little data are available concerning the clinical significance of the IGF system in GBM. To the best of our knowledge, only two studies have reported the prognostic value of the IGF system in GBM. Using gene expression analysis, Soroceanu *et al* (2007) identified a group of GBMs characterised by IGFI overexpression and belonging to a subclass associated with poor survival. Furthermore, a recent study showed an inverse correlation between IGF-IR gene and protein expression levels and survival (Zamykal *et al*, 2014). Therefore, our goal was to evaluate the prognostic value of the IGF ligands (IGFI and IGFI) and their receptors (IGF-IR and IGF-IIR) in a large series of GBMs using quantitative immunohistochemistry based on image analysis of tissue microarray (TMA) materials.

MATERIALS AND METHODS

Clinical and histopathological data. Two normal brain TMAs were manufactured using formalin-fixed and paraffin-embedded samples from nine *post mortem* adult human brains (without neuropathological alterations) obtained within 24 h of death. Six tissue cores (diameter: 600 μ m) were taken from six different areas per brain: grey and white matter from the cerebral hemispheres (frontal and occipital lobes), corpus callosum, and semioval center. A series of 218 GBMs was investigated in parallel. The series consisted of archival formalin-fixed and paraffin-embedded samples obtained from the Laboratory of Pathology of the Erasme University Hospital (Brussels, Belgium) that were collected between 1988 and 2006. All the samples were surgical specimens obtained by open surgical resection. Four TMAs that included three tissue cores (diameter: 600 μ m) per case and that targeted the tumour bulk were produced. All of the tumours were classified by two pathologists (SR/IS) according to the 2007 revised World Health Organisation classification system (Louis *et al*, 2007). This study received the approval of the Ethics Committee of the Université Libre de Bruxelles Hôpital Erasme. According to the Belgian law of December 2008 'Loi relative à l'obtention et à l'utilisation de matériel corporel humain destiné à des applications médicales humaines ou à des fins de recherche scientifique', no written informed consent was required. The Ethics Committee has thus waived the need for written informed consent from the participants.

The available clinical data for each patient included age, gender, multifocality of the tumour, date of surgery, extent of surgical resection, adjuvant treatment and follow-up (Table 1). The cancer-specific survival period was measured from the date of tumour surgery until the date of death due to tumour progression.

Immunohistochemistry. As previously described (Rorive *et al*, 2010), standard immunohistochemistry was performed on 5- μ m-thick sections (one per antibody) to assess the expression of IGFI, IGFI, IGF-IR and IGF-IIR, using a mouse monoclonal antibody (anti-IGFI; sc-74116; dilution 1:25, Santa Cruz Biotechnology, Santa Cruz, CA, USA), rabbit polyclonal antibodies (anti-IGFI; ab9574, dilution 1:400; Abcam, Cambridge, UK and anti-IGF-IIR; sc-25462; dilution 1:100; Santa Cruz Biotechnology), and a rabbit monoclonal antibody (anti-IGF-IR; 790-4346, RTU; Ventana Medical System, Tucson, AZ, USA).

Immunohistochemical staining was visualised using streptavidin-biotin-peroxidase complex kit reagents (BioGenex, San Ramon, CA, USA) with diaminobenzidine/H₂O₂ as chromogenic substrate. Counterstaining with hematoxylin concluded the processing. Negative controls were prepared by replacing the primary antibodies with non-immune serum (Dako, Glostrup, Denmark). As previously described (Battifora, 1991; Decaestecker *et al*, 2009), additional technical and fixative controls were carried out by staining the TMA slides with haematoxylin-eosin and anti-vimentin (V-9, dilution 1:100; BioGenex), respectively. The final validation stage (conducted by two pathologists (CM/SR)) aimed to confirm the adequacy of the specific tumour zones targeted and immunostaining compliance. Only the cores that satisfied all of the control staining tests were submitted for quantification (Decaestecker *et al*, 2009).

Evaluation of immunohistochemical staining. TMA core image acquisition and staining quantification were performed using SpotBrowser V2e (Alphelys, Plaisir, France) connected to a DXC-390 Sony camera and a motorised stage (Marzhaüser, Wetzlar-Steindorf, Germany) on a BX50 Olympus microscope (Olympus, Aartselaar, Belgium), as previously described (Decaestecker *et al*, 2009; Rorive *et al*, 2010). For each valid core, we measured the analysed (i.e., positive and negative) tissue area and the positive (i.e., stained) area. To characterise each normal or GBM case, we pooled all of the appropriate cores and computed the labelling index (LI), which is the percentage of the immunostained tissue area (Decaestecker *et al*, 2009). To discriminate between GBM showing no expression from those with expression, the cutoff value of 1% was used (i.e., negative LI < 1% vs positive LI \geq 1%). In addition, we took into account that using a higher cutoff decreases interobserver variability in the interpretation of immunohistochemical analysis and that 30% is a threshold relatively easy to interpret in clinical applications (Hameed *et al*, 2008). A refined three-class system was thus also used for IGF-IR LI: negative (LI < 1%), weakly positive (1% \leq LI < 30%), and strongly positive (LI \geq 30%).

To evaluate colocation of ligands and receptors in GBM samples, we analysed the expression of the different proteins inside the same TMA core and across the different sections submitted to immunohistochemistry. For this purpose, we selected the cores showing ligand (IGFI or IGFI) expression and satisfying all of the control staining tests for the expression of the two receptors (IGF-IR and IGF-IIR) to be able to evaluate the proportion of cores showing receptor expression.

Statistical analyses. All of the statistical analyses were performed using Statistica software (Statsoft, Tulsa, OK, USA). Comparisons between two independent groups of numerical data were performed using the non-parametric Mann-Whitney test. The association between two binary variables was assessed using the Exact Fisher test. Univariate survival analyses were performed

Table 1. Clinical data for 218 patients

Age (years)	
Median (range)	64 (21–81)
Gender	
Female/male	97/121
Multifocality	
No	162
Yes	45
Missing	11
Date of surgery	
Median (range)	1999 (1988–2006)
Surgical resection	
Complete	63
Partial	140
Missing	15
Adjuvant therapy	
No	4
Radiotherapy^a	142
Standard protocol (dose (Gy)/number of fractions) (median (range)): 60 (55–66)/30 (28–40)	81
Incomplete protocol ^b (dose (Gy)/number of fractions) (median (range)): 32 (20–54)/10.5 (10–27)	17
Missing	44
Radiotherapy + temozolomide^a	26
Radiotherapy	
Standard protocol (dose (Gy)/number of fractions) (median (range)): 60 (54–64)/30 (20–33)	21
Incomplete protocol ^b (dose (Gy)/number of fractions) (median (range)): 39.5 (39–40)/16.5 (13–20)	2
Missing	3
Temozolomide	
Concomitant (= every day during radiotherapy)	
Dose (mg m ⁻² day ⁻¹): 75	12
Missing	14
Adjuvant	
Dose (mg m ⁻² day ⁻¹)/number of cycle (median (range)): 187.5 (100–200)/3 (1–9)	15
Missing	11
Others ^c	11
Missing	35
Follow-up (months)	
Median (range)	8 (0–90)
Death	
Median survival (months)	10
The table displays the numbers (or percentage) of cases except when other features are indicated (such as median and range).	
^a Considered as standard therapies.	
^b For reasons such as clinical degradation of patients.	
^c Including non-standard therapies for GBM patients, such as chemotherapy alone or combined with radiotherapy or palliative management.	

using the standard Kaplan–Meier analysis and the log-rank test (or its generalisation for > 2 groups), except in cases of continuous variables, for which univariate Cox regression was used. We completed these analyses using multivariate Cox regression. Missing values were excluded from any analysis and *P*-values < 0.05 were considered as being significant.

RESULTS

IGF-IR and IGF-IIR are overexpressed in GBMs compared with normal brain tissue. Quantitative evaluations of the IGFI, IGFII, IGF-IR and IGF-IIR expression levels are shown in Figure 1, and the immunohistochemical stainings are illustrated in Figure 2.

The nine cases of normal adult brains (54 samples) presented negative expression (LI < 1%) for each of the four investigated markers (Figures 1A–D), although we observed scattered staining in the cytoplasm of a few neurons, microglial or endothelial cells.

The majority of the GBMs showed no expression of IGFI (159 out of 212, i.e., 75%; Figure 2A) and/or IGFII (160 out of 204, i.e., 78%; Figure 2C). For the 53 cases characterised by positive expression of IGFI, the LI ranged between 1% and 35%

(Figure 1A). Cytoplasmic IGFII staining was observed mainly in tumour cells and some endothelial cells (Figure 2B). IGFII expression was observed in 44 cases, with a LI ranged between 1% and 18% (Figure 1B). As was the case for the IGFI staining, cytoplasmic IGFII staining was detected in tumour cells (Figure 2D). These IGFII-positive tumour cells were often located in perinecrotic areas, that is, expressed by neoplastic cells just beside necrotic areas. In contrast to the IGFI staining results, we did not observe IGFII expression in endothelial cells. Given the small number of GBMs with positive staining for IGFI and/or IGFII, the IGFI and IGFII expression levels in the GBM tissues were not statistically different from those of normal brain tissue (Figures 1A and B).

Whereas a large majority of the GBM cases were IGFI- and IGFII-negative, 64% (139 out of 218) of them showed IGF-IR expression, with a LI ranged between 1% and 73% (Figure 1C). IGF-IR staining was detected in the cytoplasm of the tumour cells and membranous staining was observed in a few of them, whereas the endothelial cells were negative (Figure 2F). Cytoplasmic IGF-IIR staining was also observed in tumour cells (Figure 2H) in 51% (109 out of 213) of the GBMs, with a LI ranged between 1% and 43% (Figure 1D). Interestingly, we also observed cytoplasmic dot-like staining in endothelial cells. This staining pattern was

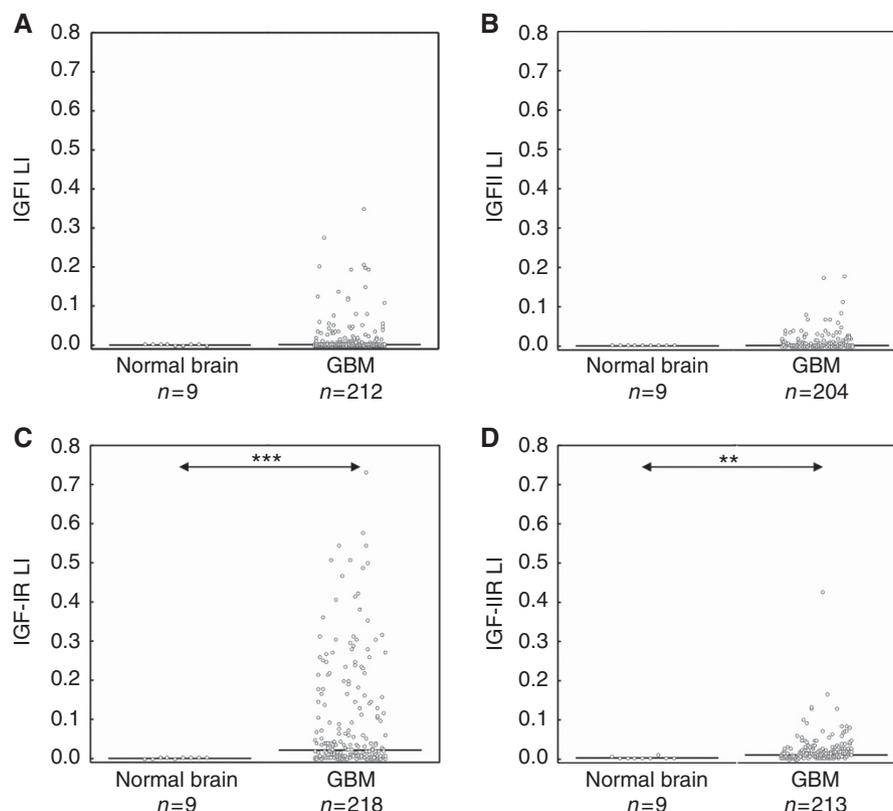

Figure 1. Quantitative evaluation of the tissue area exhibiting IGF1 (A), IGFII (B), IGF-IR (C) or IGF-IIR (D) immunopositivity (LI, labelling index) in normal brain and glioblastoma samples. Each dot shows the value associated with one case. The horizontal line corresponds to the median. Only the significant differences are indicated as $**P < 0.01$ and $***P < 0.001$.

detected mainly in tumour microvessels exhibiting endothelial proliferation (Figure 2G). The IGF-IR and IGF-IIR expression levels in the GBMs were significantly greater than those of normal brain tissue ($P < 10^{-4}$ and $P = 0.002$, respectively; Figures 1C and D). Concerning the colocation of ligand and receptor expression in GBM samples, among the cores showing IGF1 expression and analysable for receptor expression ($n = 76$), we observed 82% IGF-IR-positive cores (i.e., 62 out of 76), 59% IGF-IIR-positive cores (i.e., 45 out of 76) and 51% cores positive for both receptors (39 out of 76). IGFII expression was detected in 63 cores where both receptor expression levels were analysable. Of them, 51% (i.e., 32 out of 63) exhibited IGF-IR expression, 65% (41 out of 63) IGF-IIR expression and 33% (21 out of 63) the expression of both.

IGF-IR is a prognostic marker. First, we analysed the impact of the clinical factors (listed in Table 1) on the cancer-specific survival by means of univariate analyses (Table 2). As expected, older age was associated with a reduced median survival ($P = 0.0004$); macroscopically complete resection (based on radiology reports of first postoperative imaging) significantly improved the median survival of the patients (from 8.4 to 13.1 months; $P = 0.002$), as did the addition of TMZ to radiotherapy (from 10.6 to 14.9 months; $P = 10^{-5}$). No association was found between the quantitative immunostaining evaluation of the expression of IGF1, IGFII or IGF-IIR and the patient outcomes. In contrast, IGF-IR LI was negatively associated with cancer-specific survival ($P = 0.046$). We also evaluated the prognostic impact of these four markers after binarising the data (negative/positive, as described in Materials and Methods). Similar to the results of the quantitative immunostaining evaluation, only positive expression of IGF-IR was associated with significantly reduced survival, as shown in Figure 3A ($P = 0.02$). Interestingly, when the IGF-IR expression was categorised into three groups (i.e., negative, weakly positive and

strongly positive), the median survival of patients with strong expression of IGF-IR was observed to be dramatically reduced (4.5 months) compared with that of the GBM IGF-IR-negative patients (11.6 months) (three-group comparison $P = 0.01$; negative vs strongly positive $P = 0.007$; Figure 3B). A multivariate Cox regression analysis was then performed to test the prognostic contribution of IGF-IR expression in the presence of the prognostic clinical factors, that is, those for which the univariate results were significant (see Table 2). This model was established using 167 cases (excluding cases with missing values and the non-standard treatment category, see Table 1). We previously verified that the univariate results shown in Table 2 remain valid with this reduced series (except that the quantitative IGF-IR LI variable slightly lost in significance with $P = 0.057$), without impacting the selection of variables introduced in the Cox model. As detailed in Table 3, IGF-IR-positive staining ($P = 0.016$) as well as older age ($P = 0.003$), macroscopically partial resection ($P = 0.039$) and radiotherapy alone ($P = 0.003$) were independent prognostic factors associated with shorter survival.

IGF-IR expression modulates the response to adjuvant treatment. To examine whether IGF-IR expression correlates with the response to adjuvant treatment, we evaluated the efficacy of adding TMZ to radiotherapy in two distinct groups of GBM patients (IGF-IR-negative, i.e., $LI < 1\%$ and IGF-IR-positive, i.e., $LI \geq 1\%$). As shown in Figures 3C and D, the addition of TMZ to radiotherapy significantly improved the survival of GBM patients compared with that of patients receiving only radiotherapy in both groups (IGF-IR-negative: $n = 61$, $P = 0.002$; IGF-IR positive: $n = 107$, $P = 0.007$). However, the benefit of TMZ seems more important in the IGF-IR-negative group (Figure 3C). Indeed, this latter group showed a mortality risk reduction of 83% associated with the addition of TMZ (hazard ratio of 0.17), whereas the

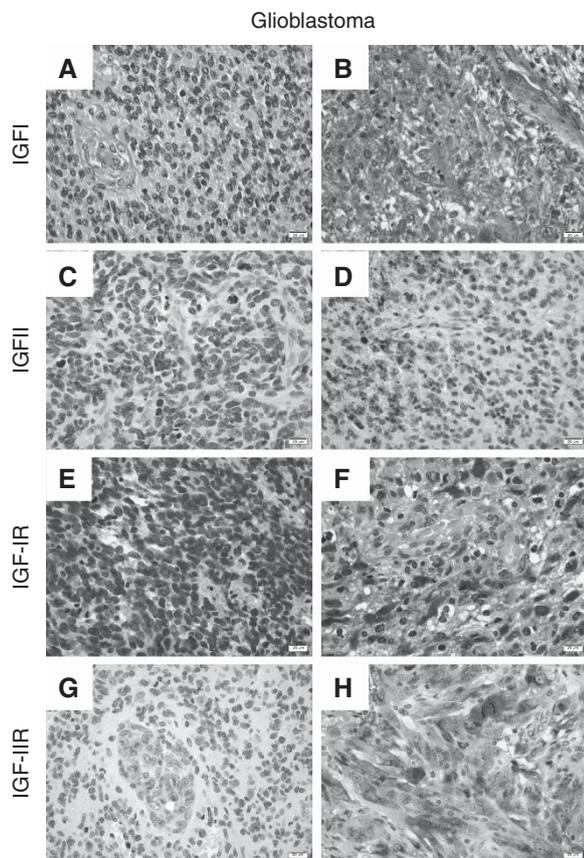

Figure 2. Immunohistochemical expression levels of IGFI (A and B), IGFII (C and D), IGF-IR (E and F) and IGF-IIR (G and H) in glioblastomas. Original magnification $\times 400$, scale bars = $20 \mu\text{m}$.

reduction was less (60%) in the IGF-IR-positive group (hazard ratio of 0.40). These data suggested that IGF-IR expression in GBMs might be associated with chemoresistance to TMZ.

DISCUSSION

Abundant data from cell cultures, animal models and human epidemiological studies suggest that the IGF system is implicated in the development of malignancies, including GBM (Pollak, 2004; Lonn *et al*, 2008). However, data on the expression of the members of the IGF system in GBM are limited and conflicting.

In the current study, we examined the expression of IGFI, IGFII, IGF-IR and IGF-IIR in the normal brain and in a large series of GBMs and correlated the results with clinical data. We detected IGFI expression in 25% of GBMs. This result is not consistent with those of previous studies (Antoniades *et al*, 1992; Sandberg-Nordqvist *et al*, 1993; Hirano *et al*, 1999). The discrepancy could be due essentially to the small number of immunohistochemically analysed cases in the other studies, that is, between 2 and 17 GBM samples, making the estimation of the proportions of positive cases less accurate. In contrast, we analysed 212 cases, that is, a series which better covers the known heterogeneity of GBMs and makes our estimation more accurate. Moreover, different primary antibodies were used across the different studies.

In the present work, while approximately 20% of the GBM cases were positive for the IGF ligands (IGFI and/or IGFII), most of them expressed the IGF receptors. IGF-IR and IGF-IIR staining was detected in the cytoplasm of the tumour cells. Although it would have been preferable to compare expression in the normal brain and GBM from the same patients, we noticed that IGF-IR

Table 2. Univariate survival analyses

	Median cancer-specific survival (months)	P-value
Age (years)* (n = 218)		0.0004
Multifocality (n = 207)		NS
No	7.9	
Yes	10.6	
Date of surgery* (n = 218)		NS
Surgical resection (n = 203)		0.002
Partial	8.4	
Complete	13.1	
Adjuvant therapy (n = 168)		10^{-5}
Radiotherapy	10.6	
Radiotherapy + temozolomide	14.9	
IGFI LI* (n = 212)		NS
IGFII LI* (n = 204)		NS
IGF-IR LI* (n = 218)		0.046
IGF-IIR LI* (n = 213)		NS
Binary scores		
IGFI (n = 212)		NS
Positive	8.7	
Negative	10.5	
IGFII (n = 204)		NS
Positive	8.8	
Negative	9.3	
IGF-IR (n = 218)		0.020
Positive	9.0	
Negative	11.6	
IGF-IIR (n = 213)		NS
Positive	10.3	
Negative	9.2	

Abbreviations: IGF = insulin-like growth factor; LI = labelling index; NS = not significant. Continuous variables were analysed using the univariate Cox regression (see asterisk (*)). The other binary variables were analysed using the log-rank test. For these latter variables, each category is characterised by the median cancer-specific survival time (in months). For IGFI, IGFII, IGF-IR and IGF-IIR, the cases labelled as positive correspond to LI $\geq 1\%$ and those labelled as negative to LI $< 1\%$. The n values indicate the total number of cases taken into account in the univariate analyses (excluding the missing values and certain non-standard clinical categories that are detailed in Table 1).

and IGF-IIR are overexpressed in GBM compared with normal brain tissue. Interestingly, we observed cytoplasmic dot-like staining of IGF-IIR in endothelial cells, particularly in tumour microvessels exhibiting endothelial proliferation. This pattern of expression suggests that IGF-IIR could be involved in angiogenesis. This hypothesis, which is supported by several *in vitro* studies indicating a pro-angiogenic effect of IGF-IIR through interactions with G proteins (Groskopf *et al*, 1997; Herr *et al*, 2003; Maeng *et al*, 2009), will be investigated in future work.

With regard to the colocation of ligand and receptor expression in GBM samples, while the majority of IGFI-positive cores was IGF-IR positive, IGFII was more often located with IGF-IIR. This data can be related to the high affinity of IGF-IR for both IGFI and IGFII, whereas IGF-IIR binds IGFII with high affinity but IGFI with very low affinity (Denley *et al*, 2005; Sachdev and Yee, 2007). Moreover, it is interesting to note that many cores expressed both receptors and that most of the observed IGFII positivity was located in perinecrotic areas, consistent with reports that IGFII expression is upregulated by hypoxia (Feldser *et al*, 1999; Mohlin *et al*, 2013). Concerning the clinical impact, we observed that, among the different IGF members, only IGF-IR expression has a prognostic value, being negatively associated with cancer-specific survival. Various studies have evaluated the prognostic significance of IGF-IR expression in other cancers. Although conflicting data were reported concerning breast (Railo *et al*, 1994; Fu *et al*, 2011; Hartog *et al*, 2011) and lung (Ludovini *et al*, 2009;

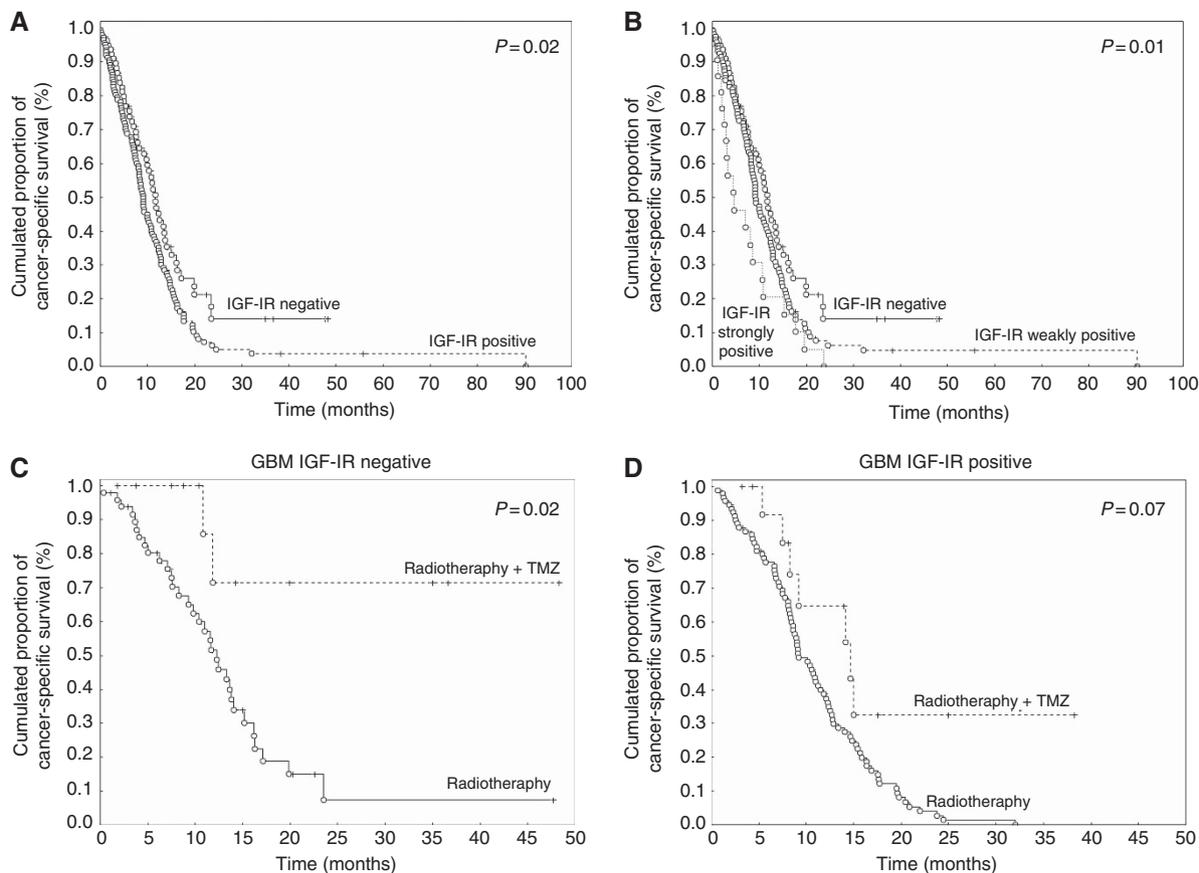

Figure 3. Kaplan–Meier survival curves of GBM patients according to the IGF-IR expression categorised as (A) negative (i.e., LI < 1%) or positive (i.e., LI ≥ 1%); (B) negative (i.e., LI < 1%), weakly positive (i.e., 1% ≤ LI < 30%) or strongly positive (i.e., LI ≥ 30%), and Kaplan–Meier survival curves of GBM patients according to the adjuvant treatment in IGF-IR-negative (i.e., LI < 1%) (C) or IGF-IR-positive (i.e., LI ≥ 1%) (D) cases. Each dot symbolises a death due to cancer and each cross indicates a survivor or a death not related to cancer (censored data).

Model/P-value	Prognostic factors	Hazard ratio	95% CI	P-value
< 10 ⁻⁵	Age	1.02	1.01–1.04	0.003
	Complete resection	0.67	0.45–0.98	0.039
	Radiotherapy + temozolomide	0.35	0.17–0.70	0.003
	IGF-IR positive	1.65	1.10–2.47	0.016

Abbreviations: CI = confidence interval; IGF = insulin-like growth factor. The 'Model/P-value' indicates the overall level of significance of the multivariate model. With the exception of 'Age', which is a quantitative variable, all of the others are binary. Resection distinguishes between partial and complete, adjuvant treatment between radiotherapy and radiotherapy + temozolomide and IGF-IR between positive (LI ≥ 1%) and negative (LI < 1%). The individual P-values represent the levels of significance of the independent contributions of each factor.

Cappuzzo *et al*, 2010) cancers, this biomarker is associated with a poor outcome in patients with oesophageal, gastric, oral or cervical carcinomas (Imsumran *et al*, 2007; Matsubara *et al*, 2008; Kalinina *et al*, 2010; Henriquez-Hernandez *et al*, 2011; Lara *et al*, 2011). So far, only one study has evaluated the prognostic impact of IGF-IR expression in GBM: using the Repository of Molecular Brain Neoplasia Data (REMBRANDT) of the National Cancer Institute, authors showed that GBM patients with upregulation of IGF-IR at the gene level carry a significantly worse prognosis than patients with relative downregulation of IGF-IR. They confirmed this inverse correlation between IGF-IR gene expression levels and survival at the protein level using a TMA of GBM samples (Zamykal *et al*, 2014). Our study confirms these data on a larger series of GBM. Furthermore, in our multivariate Cox regression, IGF-IR positivity was identified as an independent prognostic factor.

Currently, the standard treatment for GBM consists of maximal surgical resection, radiotherapy and concomitant and adjuvant TMZ chemotherapy (Stupp *et al*, 2009). TMZ is an alkylating agent that induces the formation of O⁶-methylguanine in DNA, which mispairs with thymidine during the following cycle of DNA replication, leading to the activation of apoptotic pathways (Darkes *et al*, 2002). Other mechanisms of action have also been described such as the induction of G2-M arrest or autophagy (Hirose *et al*, 2001; Kanzawa *et al*, 2004). Although the improvement in median survival caused by the addition of TMZ to radiotherapy is significant, it remains modest (Stupp *et al*, 2009). Indeed, there are inherent and acquired resistances conferred by multiple mechanisms (Zhang *et al*, 2012) such as the lack of expression of the DNA repair enzyme O⁶-guanine-DNA-methyl transferase, deficiencies in DNA mismatch repair and initiation of the base excision repair

system (Johannessen and Bjerkvig, 2012). In this context of resistance to TMZ, our study suggests that IGF-IR expression in GBM could be correlated with the response to adjuvant treatment. Nevertheless, it should be noted that these results might be interpreted with caution because of the small patients number in this subgroup analysis. Anyway other therapeutic modalities are needed.

IGF-IR is considered as a potential therapeutic target in cancer (Hewish et al, 2009). As reviewed by Trojan *et al* in 2007, multiple investigations targeting IGF-IR in GBM demonstrated antineoplastic activity in *in vitro* and *in vivo* models (Trojan *et al*, 2007). In the *in vivo* models, downregulation of IGF-IR using an antisense strategy (Resnicoff *et al*, 1994), triple-helix strategy (Rininsland *et al*, 1997), inhibitors such as picropodophyllin (Yin *et al*, 2010) or a dominant-negative mutant (D'Ambrosio *et al*, 1996) resulted in inhibition of tumour growth. Inhibition of IGF-IR causes apoptosis of tumour cells, inhibition of tumorigenesis and an immune antitumour response. All of these data motivated the first clinical trial involving the use of an antisense IGF-IR strategy for 12 patients with recurrent GBM or anaplastic astrocytoma (Andrews *et al*, 2001). This treatment was associated with a rather high rate of clinical and radiological improvement with two complete responses and four partial responses achieved. More recently, Zamykal *et al* (2014) investigated the effect of the IGF-IR blocking antibody IMC-A12 on *in vivo* GBM growth. They confirmed that IGF-IR may be an interesting therapeutic target in GBM.

Currently, there is a phase I/IIa study to investigate the safety, tolerability and antitumour efficacy of AXL1717 (picropodophyllin as an active agent formulated in an oral suspension) in patients with recurrent malignant astrocytomas (www.clinicaltrials.gov). Furthermore, studies in other tumour types have demonstrated that NVP-AEW541, a pyrrolo [2,3-d]pyrimidine derivative small molecular weight kinase inhibitor of the IGF-IR (with a high selectivity: IC50 = 0.086 μ M) (Garcia-Echeverria *et al*, 2004), produces synergistic growth inhibition when combined with other chemotherapeutic agents (Gotlieb *et al*, 2006; Mukohara *et al*, 2009).

Literature data provide clear evidence that GBMs constitute a heterogeneous group of tumours. In 2006, Philipps *et al* used gene expression to divide GBMs into 3 groups (i.e., proneural, proliferative and mesenchymal), which are associated with different prognoses (Phillips *et al*, 2006). In 2007, Soroceanu *et al* showed that IGFII is overexpressed in the proliferative group, which is characterised by a poor survival (Soroceanu *et al*, 2007). Verhaak *et al* (2010) proposed classifying GBMs into four groups (i.e., classical, mesenchymal, proneural and neural) based on genomic abnormalities such as IDH1 mutation, EGFR amplification, p53 mutation, NF1 deletion or mutation and PDGFRA amplification. These subtypes were associated with different responses to therapy. A recent study conducted in our laboratory defined a simplified classification based on immunohistochemistry. With this method, we identified two clinically relevant subtypes of GBM: the 'Classical-like subtype' (CL) characterised by EGFR-positive, p53-negative and PDGFRA-negative staining and the 'Proneural-like subtype' (PNL) characterised by p53- and/or PDGFRA-positive staining. The addition of TMZ to radiotherapy significantly improved the survival of patients with GBMs of the CL subtype but did not affect the survival of patients with GBMs of the PNL subtype (Le Mercier *et al*, 2012). Because 70 patients were common between the previous study and the present work, we evaluated whether IGF-IR expression is related to this recent classification system. Interestingly, the proportion of IGF-IR-positive cases was significantly higher in the PNL subtype (for which the addition of TMZ was evidenced as being ineffective), compared with the CL subtype (PNL: 31 out of 44, i.e., 70% vs CL: 12 out of 26, i.e., 46%; $P = 0.04$).

In conclusion, IGF-IR is overexpressed in the majority of GBMs compared with the normal brain. With regard to standard clinical factors, this overexpression is associated with an independent prognostic value in terms of cancer-specific survival and a less favourable response to TMZ. Our data suggest that IGF-IR could be an interesting target for GBM therapy. Additional studies are, however, needed to investigate the role of IGF-IR in the chemoresistance of GBMs and to determine which patients could benefit from combination therapy with TMZ and an IGF-IR inhibitor.

ACKNOWLEDGEMENTS

CD is a Senior Research Associate with the 'Fonds National de la Recherche Scientifique' (Brussels, Belgium). This work was supported by a doctoral grant from the 'Fonds National de la Recherche Scientifique' (to CM), the Fonds Erasme (to ALT) and by the Fonds Yvonne Boël (Brussels, Belgium). The CMMI is supported by the European Regional Development Fund and the Walloon Region.

CONFLICT OF INTEREST

The authors declare no conflict of interest.

REFERENCES

- Andrews DW, Resnicoff M, Flanders AE, Kenyon L, Curtis M, Merli G, Baserga R, Iliakis G, Aiken RD (2001) Results of a pilot study involving the use of an antisense oligodeoxynucleotide directed against the insulin-like growth factor type I receptor in malignant astrocytomas. *J Clin Oncol* **19**: 2189–2200.
- Antonades HN, Galanopoulos T, Neville-Golden J, Maxwell M (1992) Expression of insulin-like growth factors I and II and their receptor mRNAs in primary human astrocytomas and meningiomas; *in vivo* studies using *in situ* hybridization and immunocytochemistry. *Int J Cancer* **50**: 215–222.
- Battifora H (1991) Assessment of antigen damage in immunohistochemistry. The vimentin internal control. *Am J Clin Pathol* **96**: 669–671.
- Bondy ML, Scheurer ME, Malmer B, Barnholtz-Sloan JS, Davis FG, Il'yasova D, Kruchko C, McCarthy BJ, Rajaraman P, Schwartzbaum JA, Sadetzki S, Schlehofer B, Tihan T, Wiemels JL, Wrensch M, Buffler PA. Brain Tumor Epidemiology Consortium (2008) Brain tumor epidemiology: consensus from the Brain Tumor Epidemiology Consortium. *Cancer* **113**: 1953–1968.
- Brockmann MA, Ulbricht U, Gruner K, Fillbrandt R, Westphal M, Lamszus K (2003) Glioblastoma and cerebral microvascular endothelial cell migration in response to tumor-associated growth factors. *Neurosurgery* **52**: 1391–1399.
- Cappuzzo F, Tallini G, Finocchiaro G, Wilson RS, Ligorio C, Giordano L, Toschi L, Incarbone M, Cavina R, Terracciano L, Roncalli M, Alloisio M, Varella-Garcia M, Franklin WA, Santoro A (2010) Insulin-like growth factor receptor 1 (IGF1 R) expression and survival in surgically resected non-small-cell lung cancer (NSCLC) patients. *Ann Oncol* **21**: 562–567.
- D'Ambrosio C, Ferber A, Resnicoff M, Baserga R (1996) A soluble insulin-like growth factor I receptor that induces apoptosis of tumor cells *in vivo* and inhibits tumorigenesis. *Cancer Res* **56**: 4013–4020.
- Darkes MJM, Plosker GL, Jarvis B (2002) Temozolomide. A review of its use in the treatment of malignant gliomas, malignant melanoma and other advanced cancers. *Am J Cancer* **1**: 55–80.
- Decaestecker C, Lopez XM, D'Haene N, Roland I, Guendouz S, Duponchelle C, Berton A, Debeir O, Salmon I (2009) Requirements for the valid quantification of immunostains on tissue microarray materials using image analysis. *Proteomics* **9**: 4478–4494.
- Denley A, Cosgrove LJ, Booker GW, Wallace JC, Forbes BE (2005) Molecular interactions of the IGF system. *Cytokine Growth Factor Rev* **16**: 421–439.

- Feldser D, Agani F, Iyer NV, Pak B, Ferreira G, Semenza GL (1999) Reciprocal positive regulation of hypoxia-inducible factor 1 α and insulin-like growth factor 2. *Cancer Res* **59**: 3915–3918.
- Friend KE, Khandwala HM, Flyvbjerg A, Hill H, Li J, McCutcheon IE (2001) Growth hormone and insulin-like growth factor-I: effects on the growth of glioma cell lines. *Growth Horm IGF Res* **11**: 84–91.
- Fu P, Ibusuki M, Yamamoto Y, Yamamoto S, Fujiwara S, Murakami K, Zheng S, Iwase H (2011) Quantitative determination of insulin-like growth factor I receptor mRNA in formalin-fixed paraffin-embedded tissues of invasive breast cancer. *Breast Cancer* **19**: 321–328.
- García-Echeverría C, Pearson MA, Marti A, Meyer T, Mestan J, Zimmermann J, Gao J, Brueggen J, Capraro HG, Cozens R, Evans DB, Fabbro D, Furet P, Porta DG, Liebetanz J, Martiny-Baron G, Ruetz S, Hofmann F (2004) In vivo antitumor activity of NVP-AEW541-A novel, potent, and selective inhibitor of the IGF-IR kinase. *Cancer Cell* **5**: 231–239.
- Glick RP, Gettleman R, Patel K, Lakshman R, Tsibris JC (1989) Insulin and insulin-like growth factor I in brain tumors: binding and in vitro effects. *Neurosurgery* **24**: 791–797.
- Gotlieb WH, Bruchim I, Gu J, Shi Y, Camirand A, Blouin MJ, Zhao Y, Pollak MN (2006) Insulin-like growth factor receptor I targeting in epithelial ovarian cancer. *Gynecol Oncol* **100**: 389–396.
- Groskopf JC, Syu LJ, Saltiel AR, Linzer DI (1997) Proliferin induces endothelial cell chemotaxis through a G protein-coupled, mitogen-activated protein kinase-dependent pathway. *Endocrinology* **138**: 2835–2840.
- Guvakova MA (2007) Insulin-like growth factors control cell migration in health and disease. *Int J Biochem Cell Biol* **39**: 890–909.
- Hameed O, Adams AL, Baker AC, Balmer NE, Bell WC, Burford HN, Chhieng DC, Jhala NC, Klein MJ, Winokur T (2008) Using a higher cutoff for the percentage of HER2+ cells decreases interobserver variability in the interpretation of HER2 immunohistochemical analysis. *Am J Clin Pathol* **130**: 425–427.
- Hartog H, Horlings HM, van der Vegt B, Kreike B, Ajuouaou A, van de Vijver MJ, Marike Boezen H, de Bock GH, van der Graaf WT, Wesseling J (2011) Divergent effects of insulin-like growth factor-1 receptor expression on prognosis of estrogen receptor positive versus triple negative invasive ductal breast carcinoma. *Breast Cancer Res Treat* **129**: 725–736.
- Henríquez-Hernández LA, Lloret M, Pinar B, Bordón E, Rey A, Lubrano A, Lara PC (2011) BCL-2, in combination with MVP and IGF-1 R expression, improves prediction of clinical outcome in complete response cervical carcinoma patients treated by radiochemotherapy. *Gynecol Oncol* **122**: 585–589.
- Herr F, Liang OD, Herrero J, Lang U, Preissner KT, Han VK, Zygmunt M (2003) Possible angiogenic roles of insulin-like growth factor II and its receptors in uterine vascular adaptation to pregnancy. *J Clin Endocrinol Metab* **88**: 4811–4817.
- Hewish M, Chau I, Cunningham D (2009) Insulin-like growth factor 1 receptor targeted therapeutics: novel compounds and novel treatment strategies for cancer medicine. *Recent Pat Anticancer Drug Discov* **4**: 54–72.
- Hirano H, Lopes MB, Laws ER, Asakura T, Goto M, Carpenter JE, Karns LR, VandenBerg SR (1999) Insulin-like growth factor-1 content and pattern of expression correlates with histopathologic grade in diffusely infiltrating astrocytomas. *Neuro Oncol* **1**: 109–119.
- Hirose Y, Berger MS, Pieper RO (2001) Abrogation of the Chk1-mediated G(2) checkpoint pathway potentiates temozolomide-induced toxicity in a p53-independent manner in human glioblastoma cells. *Cancer Res* **61**: 5843–5849.
- Imsumran A, Adachi Y, Yamamoto H, Li R, Wang Y, Min Y, Piao W, Noshok K, Arimura Y, Shinomura Y, Hosokawa M, Lee CT, Carbone DP, Imai K (2007) Insulin-like growth factor-I receptor as a marker for prognosis and a therapeutic target in human esophageal squamous cell carcinoma. *Carcinogenesis* **28**: 947–956.
- Johannessen TC, Bjerkvig R (2012) Molecular mechanisms of temozolomide resistance in glioblastoma multiforme. *Expert Rev Anticancer Ther* **12**: 635–642.
- Kalinina T, Bockhorn M, Kaifi JT, Thielges S, Güngör C, Effenberger KE, Strelow A, Reichelt U, Sauter G, Pantel K, Izbicki JR, Yekebas EF (2010) Insulin-like growth factor-1 receptor as a novel prognostic marker and its implication as a cotarget in the treatment of human adenocarcinoma of the esophagus. *Int J Cancer* **127**: 1931–1940.
- Kanzawa T, Germano IM, Komata T, Ito H, Kondo Y, Kondo S (2004) Role of autophagy in temozolomide-induced cytotoxicity for malignant glioma cells. *Cell Death Differ* **11**: 448–457.
- Lara PC, Bordon E, Rey A, Moreno M, Lloret M, Henríquez-Hernández LA (2011) IGF-1 R expression predicts clinical outcome in patients with locally advanced oral squamous cell carcinoma. *Oral Oncol* **47**: 615–619.
- Le Mercier M, Hastir D, Moles Lopez X, De Nève N, Maris C, Trepant AL, Rorive S, Decaestecker C, Salmon I (2012) A simplified approach for the molecular classification of glioblastomas. *PLoS One* **7**: e45475.
- Le Roith D (2003) The insulin-like growth factor system. *Exp Diabetes Res* **4**: 205–212.
- Lonn S, Rothman N, Shapiro WR, Fine HA, Selker RG, Black PM, Loeffler JS, Hutchinson AA, Inskip PD (2008) Genetic variation in insulin-like growth factors and brain tumor risk. *Neuro Oncol* **10**: 553–559.
- Louis DN, Ohgaki H, Wiestler OD, Cavenee WK (2007) *WHO Classification of Tumours of the Central Nervous System*, 3rd edn. International Agency for Research on Cancer: Lyon, France, pp 33–49.
- Ludovini V, Bellezza G, Pistola L, Bianconi F, Di Carlo L, Sidoni A, Semeraro A, Del Sordo R, Tofanetti FR, Mameli MG, Daddi G, Cavaliere A, Tonato M, Crinò L (2009) High coexpression of both insulin-like growth factor receptor-1 (IGFR-1) and epidermal growth factor receptor (EGFR) is associated with shorter disease-free survival in resected non-small-cell lung cancer patients. *Ann Oncol* **20**: 842–849.
- Maeng YS, Choi HJ, Kwon JY, Park YW, Choi KS, Min JK, Kim YH, Suh PG, Kang KS, Won MH, Kim YM, Kwon YG (2009) Endothelial progenitor cell homing: prominent role of the IGF2-IGF2R-PLCbeta2 axis. *Blood* **113**: 233–243.
- Matsubara J, Yamada Y, Hirashima Y, Takahari D, Okita NT, Kato K, Hamaguchi T, Shirao K, Shimada Y, Shimoda T (2008) Impact of insulin-like growth factor type 1 receptor, epidermal growth factor receptor, and HER2 expressions on outcomes of patients with gastric cancer. *Clin Cancer Res* **14**: 3022–3029.
- Merrill MJ, Edwards NA (1990) Insulin-like growth factor-I receptors in human glial tumors. *J Clin Endocrinol Metab* **71**: 199–209.
- Mohlin S, Hamidian A, Pahlman S (2013) HIF2A and IGF2 expression correlates in human neuroblastoma cells and normal immature sympathetic neuroblasts. *Neoplasia* **15**: 328–334.
- Mukohara T, Shimada H, Ogasawara N, Wanikawa R, Shimomura M, Nakatsura T, Ishii G, Park JO, Jänne PA, Saijo N, Minami H (2009) Sensitivity of breast cancer cell lines to the novel insulin-like growth factor-1 receptor (IGF-1R) inhibitor NVP-AEW541 is dependent on the level of IRS-1 expression. *Cancer Lett* **282**: 14–24.
- Phillips HS, Kharbanda S, Chen R, Forrester WF, Soriano RH, Wu TD, Misra A, Nigro JM, Colman H, Soroceanu L, Williams PM, Modrusan Z, Feuerstein BG, Aldape K (2006) Molecular subclasses of high-grade glioma predict prognosis, delineate a pattern of disease progression, and resemble stages in neurogenesis. *Cancer Cell* **9**: 157–173.
- Pollak MN (2004) Insulin-like growth factors and neoplasia. *Novartis Found Symp* **262**: 84–98.
- Railo MJ, von Smitten K, Pekonen F (1994) The prognostic value of insulin-like growth factor-I in breast cancer patients. Results of a follow-up study on 126 patients. *Eur J Cancer* **30A**: 307–311.
- Resnicoff M, Sell C, Rubini M, Coppola D, Ambrose D, Baserga R, Rubin R (1994) Rat glioblastoma cells expressing an antisense RNA to the insulin-like growth factor-1 (IGF-1) receptor are nontumorigenic and induce regression of wild-type tumors. *Cancer Res* **54**: 2218–2222.
- Rininsland F, Johnson TR, Chernicky CL, Schulze E, Burfeind P, Ilan J (1997) Suppression of insulin-like growth factor type I receptor by a triple-helix strategy inhibits IGF-I transcription and tumorigenic potential of rat C6 glioblastoma cells. *Proc Natl Acad Sci USA* **94**: 5854–5859.
- Rorive S, Berton A, D'Haene N, Takacs CN, Debeir O, Decaestecker C, Salmon I (2008) Matrix metalloproteinase-9 interplays with the IGFBP2-IGFII complex to promote cell growth and motility in astrocytomas. *Glia* **56**: 1679–1690.
- Rorive S, Lopez XM, Maris C, Trepant AL, Sauvage S, Sadeghi N, Roland I, Decaestecker C, Salmon I (2010) TIMP-4 and CD63: new prognostic biomarkers in human astrocytomas. *Mod Pathol* **23**: 1418–1428.
- Sachdev D, Yee D (2007) Disrupting insulin-like growth factor signaling as a potential cancer therapy. *Mol Cancer Ther* **6**: 1–12.
- Samani AA, Yakar S, LeRoith D, Brodt P (2007) The role of the IGF system in cancer growth and metastasis: overview and recent insights. *Endocr Rev* **28**: 20–47.

- Sandberg-Nordqvist AC, Stahlbom PA, Reinecke M, Collins VP, von Holst H, Sara V (1993) Characterization of insulin-like growth factor 1 in human primary brain tumors. *Cancer Res* **53**: 2475–2478.
- Schlenska-Lange A, Knupfer H, Lange TJ, Kiess W, Knüpfer M (2008) Cell proliferation and migration in glioblastoma multiforme cell lines are influenced by insulin-like growth factor I in vitro. *Anticancer Res* **28**: 1055–1060.
- Soroceanu L, Kharbanda S, Chen R, Soriano RH, Aldape K, Misra A, Zha J, Forrest WF, Nigro JM, Modrusan Z, Feuerstein BG, Phillips HS (2007) Identification of IGF2 signaling through phosphoinositide-3-kinase regulatory subunit 3 as a growth-promoting axis in glioblastoma. *Proc Natl Acad Sci USA* **104**: 3466–3471.
- Stupp R, Hegi ME, Mason WP, van den Bent MJ, Taphoorn MJ, Janzer RC, Ludwin SK, Allgeier A, Fisher B, Belanger K, Hau P, Brandes AA, Gijtenbeek J, Marosi C, Vecht CJ, Mokhtari K, Wesseling P, Villa S, Eisenhauer E, Gorlia T, Weller M, Lacombe D, Cairncross JG, Mirimanoff RO. European Organisation for Research and Treatment of Cancer Brain Tumour and Radiation Oncology Groups/National Cancer Institute of Canada Clinical Trials Group (2009) Effects of radiotherapy with concomitant and adjuvant temozolomide versus radiotherapy alone on survival in glioblastoma in a randomised phase III study: 5-year analysis of the EORTC-NCIC trial. *Lancet Oncol* **10**: 459–466.
- Suvasini R, Shruti B, Thota B, Shinde SV, Friedmann-Morvinski D, Nawaz Z, Prasanna KV, Thennarasu K, Hegde AS, Arivazhagan A, Chandramouli BA, Santosh V, Somasundaram K (2011) Insulin growth factor-2 binding protein 3 (IGF2BP3) is a glioblastoma-specific marker that activates phosphatidylinositol 3-kinase/mitogen-activated protein kinase (PI3K/MAPK) pathways by modulating IGF-2. *J Biol Chem* **286**: 25882–25890.
- Trojan J, Cloix JF, Ardourel MY, Chatel M, Anthony DD (2007) Insulin-like growth factor type I biology and targeting in malignant gliomas. *Neuroscience* **145**: 795–811.
- Verhaak RG, Hoadley KA, Purdom E, Wang V, Qi Y, Wilkerson MD, Miller CR, Ding L, Golub T, Mesirov JP, Alexe G, Lawrence M, O’Kelly M, Tamayo P, Weir BA, Gabriel S, Winckler W, Gupta S, Jakkula L, Feiler HS, Hodgson JG, James CD, Sarkaria JN, Brennan C, Kahn A, Spellman PT, Wilson RK, Speed TP, Gray JW, Meyerson M, Getz G, Perou CM, Hayes DN. Cancer Genome Atlas Research Network (2010) Integrated genomic analysis identifies clinically relevant subtypes of glioblastoma characterized by abnormalities in PDGFRA, IDH1, EGFR, and NF1. *Cancer Cell* **17**: 98–110.
- Yin S, Girnita A, Stromberg T, Khan Z, Andersson S, Zheng H, Ericsson C, Axelson M, Nistér M, Larsson O, Ekström TJ, Girnita L (2010) Targeting the insulin-like growth factor-1 receptor by picropodophyllin as a treatment option for glioblastoma. *Neuro Oncol* **12**: 19–27.
- Zamykal M, Martens T, Matschke J, Günther HS, Kathagen A, Schulte A, Peters R, Westphal M, Lamszus K (2014) Inhibition of intracerebral glioblastoma growth by targeting the insulin-like growth factor 1 receptor involves different context-dependent mechanisms. *Neuro Oncol*; e-pub ahead of print 27 December 2014.
- Zhang J, Stevens MF, Bradshaw TD (2012) Temozolomide: mechanisms of action, repair and resistance. *Curr Mol Pharmacol* **5**: 102–114.

This work is published under the standard license to publish agreement. After 12 months the work will become freely available and the license terms will switch to a Creative Commons Attribution-NonCommercial-Share Alike 4.0 Unported License