

- Balta S, Demirkol S, Unlu M, Arslan Z, Celik T (2013) Comment on 'A derived neutrophil to lymphocyte ratio predicts clinical outcome in stage II and III colon cancer patients'. *Br J Cancer*; **109**(12): 3125–3126.
- Biyik M, Ucar R, Solak Y, Gungor G, Polat I, Gaipov A, Cakir OO, Ataseven H, Demir A, Turk S, Polat H (2013) Blood neutrophil-to-lymphocyte ratio independently predicts survival in patients with liver cirrhosis. *Eur J Gastroenterol Hepatol* **25**: 435–441.
- Buyukkaya E, Karakas MF, Karakas E, Akçay AB, Kurt M, Tanboga IH, Sen N (2012) Correlation of neutrophil to lymphocyte ratio with the presence and severity of metabolic syndrome. *Clin Appl Thromb Hemost* doi:10.1177/1076029612459675.
- Demirkol S, Balta S, Celik T, Arslan Z, Unlu M, Cakar M, Kucuk U, Demirbas S, Iyisoy A, Yokusoglu M (2013) Assessment of the relationship between red cell distribution width and cardiac syndrome X. *Kardiol Pol* **71**: 480–484.
- Gary T, Pichler M, Belaj K, Hafner F, Gerger A, Froehlich H, Eller P, Pilger E, Brodmann M (2013) Neutrophil-to-lymphocyte ratio and its association with critical limb ischemia in PAOD patients. *PLoS One* **8**: e56745.
- Pichler M, Hutterer GC, Stoeckigt C, Chromecki TF, Stojakovic T, Golbeck S, Eberhard K, Gerger A, Mannweiler S, Pummer K, Zigeuner R (2013a) Validation of the pre-treatment neutrophil-lymphocyte ratio as a prognostic factor in a large European cohort of renal cell carcinoma patients. *Br J Cancer* **108**: 901–907.
- Pichler M, Hutterer GC, Stojakovic T, Mannweiler S, Pummer K, Zigeuner R (2013b) High plasma fibrinogen level represents an independent negative prognostic factor regarding cancer-specific, metastasis-free, as well as overall survival in a European cohort of non-metastatic renal cell carcinoma patients. *Br J Cancer* **109**: 1123–1129.
- Proctor MJ, McMillan DC, Morrison DS, Fletcher CD, Horgan PG, Clarke SJ (2012) A derived neutrophil to lymphocyte ratio predicts survival in patients with cancer. *Br J Cancer* **107**: 695–699.
- Shiu YC, Lin JK, Huang CJ, Jiang JK, Wang LW, Huang HC, Yang SH (2008) Is C-reactive protein a prognostic factor of colorectal cancer? *Dis Colon Rectum* **51**: 443–449.
- Son HJ, Park JW, Chang HJ, Kim DY, Kim BC, Kim SY, Park SC, Choi HS, Oh JH (2013) Preoperative Plasma Hyperfibrinogenemia is Predictive of Poor Prognosis in Patients with Nonmetastatic Colon Cancer. *Ann Surg Oncol* **20**: 2908–2913.
- Stotz M, Gerger A, Eisner F, Szkandera J, Loibner H, L Ress A, Kornprat P, A Zoughbi W, Seggewies FS, Lackner C, Stojakovic T, Samonigg H, Hoefler G, Pichler M (2013) Increased neutrophil-lymphocyte ratio is a poor prognostic factor in patients with primary operable and inoperable pancreatic cancer. *Br J Cancer* **109**: 416–421.
- Szkandera J, Absenger G, Liegl-Atzwanger B, Pichler M, Stotz M, Samonigg H, Glehr M, Zacherl M, Stojakovic T, Gerger A, Leithner A (2013) Elevated preoperative neutrophil/lymphocyte ratio is associated with poor prognosis in soft-tissue sarcoma patients. *Br J Cancer* **4**: 1–7.
- Tamhane UU, Aneja S, Montgomery D, Rogers EK, Eagle KA, Gurm HS (2008) Association between admission neutrophil to lymphocyte ratio and outcomes in patients with acute coronary syndrome. *Am J Cardiol* **102**: 653–657.



This work is licensed under the Creative Commons Attribution-NonCommercial-Share Alike 3.0 Unported License. To view a copy of this license, visit <http://creativecommons.org/licenses/by-nc-sa/3.0/>

BJC

British Journal of Cancer (2013) 109, 3127–3129 | doi: 10.1038/bjc.2013.651

Comment on 'Histopathologic evaluation of liver metastases from colorectal cancer in patients treated with FOLFOXIRI plus bevacizumab'

F Bibeau^{*1}, H Gil¹, F Castan² and F Boissière-Michot¹

¹Pathology Department, Institut régional du Cancer Montpellier, 208 rue des Apothicaires, 34298 Montpellier Cedex 5, France and
²Biostatistics Unit, Institut régional du Cancer Montpellier, 208 rue des Apothicaires, 34298 Montpellier Cedex 5, France

Sir,

We read with interest the article by Loupakis *et al* (2013) entitled 'Histopathologic evaluation of liver metastases from colorectal cancer in patients treated with FOLFOXIRI plus bevacizumab' published in the June 2013 issue of the *British*

Journal of Cancer. This paper clearly underlines the positive impact of FOLFOXIRI plus bevacizumab, on the extent of both tumour regression and necrosis, in resected liver metastases from colorectal cancer (CRC). The authors conclude that the addition of bevacizumab leads to a high 'histopathologic activity' as compared

*Correspondence: Dr F Bibeau; E-mail: Frederic.Bibeau@icm.unicancer.fr



to FOLFOXIRI or XELOXIRI alone. These data are important as pathologic response is considered as a new outcome end point by some authors, representing a prognostic parameter and a marker of sensitivity to preoperative treatments (Rubbia-Brandt *et al*, 2007; Blazer *et al*, 2008). Indeed, the higher the histopathologic response, the longer the survival (Rubbia-Brandt *et al*, 2007; Blazer *et al*, 2008). In this setting, we would like to mention several points that may be clinically relevant. First of all, pathologic complete response (pCR) was defined, in the study by Loupakis *et al* (2013), as the absence of tumour cells replaced by fibrosis and/or necrosis. This pCR definition corresponds to the grade 0 of the classification proposed by Blazer *et al* (2008), which is based exclusively on the percentage of residual tumour cells whatever the type of regression. However, in the Tumour Regression Grade (TRG) classification as proposed by Rubbia-Brandt *et al* (2007), fibrosis, but not necrosis, is considered as a characteristic feature of cellular response. According to these authors, the necrosis seen in CRC liver metastases is linked to spontaneous evolution of the tumour, involving insufficient vascular supply, and not to the treatment itself, thus excluding this characteristic from the TRG. In contrast, Li Chang *et al* (2012) recently showed a particular type of necrosis, so-called 'infarct-like necrosis' (ILN), characterised by large confluent areas of eosinophilic cytoplasmic remnants, located centrally within a lesion and surrounded by a rim of fibrosis with foamy macrophages (Li Chang *et al*, 2012). This necrosis is morphologically different from the so-called 'dirty necrosis', usually seen in CRC, containing nuclear debris in a patchy distribution. In this study, ILN was only seen in preoperatively treated CRC liver metastases and never observed in untreated patients who underwent primary resection of CRC liver metastases. In addition, Li Chang *et al* (2012) also noticed that ILN was significantly associated with chemotherapy plus bevacizumab treatment, although this feature was not specific and was also encountered with chemotherapy alone. Moreover, progression-free survival and overall survival were longer in patients with CRC whose liver metastases showed ILN as compared with CRC patients whose metastases lacked this feature. Besides the well-designed work by Loupakis *et al* (2013), several studies concerning preoperative treatment of liver metastases have already reported a higher percentage of necrotic areas in tumours treated with bevacizumab (Klinger *et al*, 2010; Wicherts *et al*, 2011). However, the precise type of necrosis involved in tumour response was not reported.

Our team recently confirmed the previous findings of Li Chang *et al* (2012), but on a larger population of bevacizumab-treated patients and in the setting of first-line metastatic treatment. We retrospectively reviewed archival liver CRC metastases from 91 patients who underwent secondary resection after preoperative treatment. On the basis of tumour availability, three groups of patients with liver metastases were identified: a control group of chemo-naïve metastases ($n=29$), a group with metastases treated with chemotherapy (CT) alone ($n=31$) and a group with metastases treated with CT and bevacizumab ($n=31$). The frequency of ILN was statistically different among the three groups ($P<0.001$, Table 1). Infarct-like necrosis was observed in 53% of liver metastases of treated patients (CT only and CT + bevacizumab), but never in those of untreated patients ($P<0.001$). Moreover, the rate of ILN lesions was much higher in the CT plus bevacizumab group than in the CT group (68% vs 39%, $P=0.02$). The histologic features observed in our series of ILN cases were similar to those described in the study by Li Chang *et al* (2012) (Figure 1). Taken together, these data indicate that ILN is a particular feature of tumour response induced by the preoperative treatment. Therefore, it would be interesting, in the study by Loupakis *et al* (2013), to determine which type of necrosis is present in the liver metastases of the control arm (i.e., without any preoperative treatment) and to confirm that ILN might be a 'bevacizumab-related effect'.

Table 1. Frequency of ILN in liver metastases from colorectal cancer according to treatment

	No treatment, N=29	CT only, N=31	CT + Beva, N=31	P-value ^a
Presence of ILN	0 (0%)	12 (39%)	21 (68%)	$P<0.001$
Lack of ILN	29 (100%)	19 (61%)	10 (32%)	

Abbreviations: Beva = bevacizumab; CT = chemotherapy; ILN = infarct-like necrosis.
^a χ^2 -test.

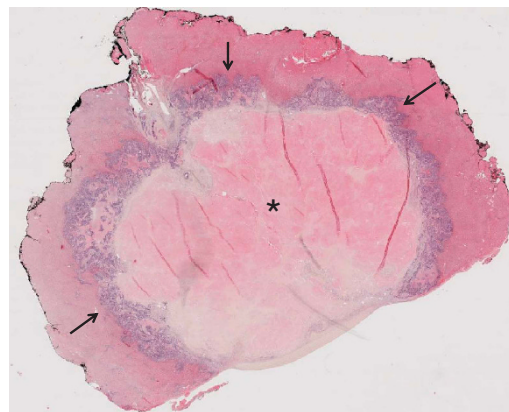

Figure 1. Subcapsular liver metastasis resected after preoperative treatment combining chemotherapy and bevacizumab. Typical well-limited lesion with central infarct-like necrosis (*), surrounded by fibrosis and residual tumour (arrows).

Finally, we would like to point out the correlation established between the histologic features and the radiologic patterns of CRC liver metastases after preoperative treatment, and skilfully discussed by Loupakis *et al* (2013). Indeed, size criteria do not seem to be accurate enough to properly evaluate the radiologic impact of treatment combining chemotherapy and bevacizumab, and morphologic characteristics are thought to be more useful parameters (Chun *et al*, 2009). In this setting, Maru *et al* (2010) suggested measuring the tumour thickness at the tumour–normal liver interface as a novel pathologic indicator of chemotherapy response in liver CRC metastases. They found that tumour thickness correlated better with radiologic response, according to morphologic characteristics than by RECIST criteria. Tumour thickness also correlated with pathologic response assessed according to the Blazer classification. In addition, greater thickness predicted shorter recurrence-free survival and this parameter remained statistically significant in multivariate analysis. Interestingly, tumour thickness was significantly smaller in patients treated with bevacizumab than in patients who were not.

In conclusion, this promising work by Loupakis *et al* (2013) highlights the impact of intensive preoperative treatments on the pathologic response of CRC liver metastases. Moreover, it equally strengthens the need for more precise and rational classification of this response, especially with anti-angiogenic therapies. Indeed, identifying ILN may represent an important contribution from pathologists when assessing chemotherapy and targeted treatment response in both clinical and research settings.

ACKNOWLEDGEMENTS

We would like to acknowledge the editorial assistance of Nikki Sabourin and Julie Courraud.

CONFLICT OF INTEREST

The authors declare no conflict of interest.

REFERENCES

- Blazer 3rd DG, Kishi Y, Maru DM, Kopetz S, Chun YS, Overman MJ, Fogelman D, Eng C, Chang DZ, Wang H, Zorzi D, Ribero D, Ellis LM, Glover KY, Wolff RA, Curley SA, Abdalla EK, Vauthey JN (2008) Pathologic response to preoperative chemotherapy: a new outcome end point after resection of hepatic colorectal metastases. *J Clin Oncol* **26**: 5344–5351.
- Chun YS, Vauthey JN, Boonsirikamchai P, Maru DM, Kopetz S, Palavecino M, Curley SA, Abdalla EK, Kaur H, Charnsangavej C, Loyer EM (2009) Association of computed tomography morphologic criteria with pathologic response and survival in patients treated with bevacizumab for colorectal liver metastases. *JAMA* **302**: 2338–2344.
- Klinger M, Tamandl D, Eipeldauer S, Hacker S, Herberger B, Kaczirek K, Dorfmeister M, Gruenberger B, Gruenberger T (2010) Bevacizumab improves pathological response of colorectal cancer liver metastases treated with XELOX/FOLFOX. *Ann Surg Oncol* **17**: 2059–2065.
- Li Chang HH, Leeper R, Chan G, Quan D, Driman DK (2012) Infarct-like necrosis: a distinct form of necrosis seen in colorectal carcinoma liver metastases treated with perioperative chemotherapy. *Am J Surg Pathol* **36**: 570–576.

Loupakis F, Schirripa M, Caparello C, Funel N, Pollina L, Vasile E, Cremolini C, Salvatore L, Morvillo M, Antoniotti C, Marmorino F, Masi G, Falcone A (2013) Histopathologic evaluation of liver metastases from colorectal cancer in patients treated with FOLFOXIRI plus bevacizumab. *Br J Cancer* **108**: 2549–2556.

Maru D, Kopetz S, Boonsirikamchai P, Agarwal A, Chun YS, Wang H, Abdalla EK, Kaur H, Charnsangavej C, Vauthey JN, Loyer EM (2010) Tumour thickness at the tumour-normal interface: a novel pathologic indicator of chemotherapy response in hepatic colorectal metastases. *Am J Surg Pathol* **34**: 1287–1294.

Rubbia-Brandt L, Giostra E, Brezault C, Roth AD, Andres A, Audard V, Sartoretti P, Dousset B, Majno PE, Soubrane O, Chaussade S, Mentha G, Terris B (2007) Importance of histological tumour response assessment in predicting the outcome in patients with colorectal liver metastases treated with neo-adjuvant chemotherapy followed by liver surgery. *Ann Oncol* **18**: 299–304.

Wichert DA, de Haas RJ, Sebah M, Saenz Corrales E, Gorden DL, Levi F, Paule B, Azoulay D, Castaing D, Adam R (2011) Impact of bevacizumab on functional recovery and histology of the liver after resection of colorectal metastases. *Br J Surg* **98**: 399–407.



This work is licensed under the Creative Commons Attribution-NonCommercial-Share Alike 3.0 Unported License. To view a copy of this license, visit <http://creativecommons.org/licenses/by-nc-sa/3.0/>

BJC

British Journal of Cancer (2013) 109, 3129–3130 | doi: 10.1038/bjc.2013.652

Reply: Comment on 'Histopathologic evaluation of liver metastases from colorectal cancer patients treated with FOLFOXIRI plus bevacizumab'

M Schirripa¹, F Loupakis^{*1}, L Pollina², C Cremolini¹, G Pasquini¹ and A Falcone¹

¹Unit of Medical Oncology 2, Azienda Ospedaliero-Universitaria Pisana, via Roma 57, 56126 Pisa, Italy and ²Unit of Pathology 2, Department of Laboratory Medicine and Molecular Diagnosis, Azienda Ospedaliero-Universitaria Pisana, via Roma 57, 56126 Pisa, Italy

Sir,

We would like to thank Bibeau *et al* (2013) for their constructive comment on our article. We acknowledge that the question raised is of crucial interest and, as the evaluation of infarct-like necrosis (ILN) was not planned in our analyses, we went back to our samples in order to investigate it.

We adopted the definition of ILN previously proposed (Chang *et al*, 2012) and we found 24 (37%) out of 65 patients showing ILN, characterised by large confluent areas of eosinophilic cytoplasmic remnants, located centrally within a lesion and surrounded by a rim of fibrosis with foamy macrophages (Figure 1). Infarct-like necrosis was observed in 1 (5%) out of 28 patients in the control

*Correspondence: Dr F Loupakis; E-mail: fotiosloupakis@gmail.com

Published online 24 October 2013

© 2013 Cancer Research UK. All rights reserved 0007–0920/13



BJC
OPEN