

Clinicopathologic significance of sialyl Le^x expression in advanced gastric carcinoma

N Futamura¹, S Nakamura², M Tatematsu³, Y Yamamura⁴, R Kannagi⁵ and H Hirose¹

¹First Department of Surgery, Gifu University School of Medicine; ²Department of Pathology and Clinical Laboratories, Aichi Cancer Center Hospital; ³Laboratory of Pathology I, Aichi Cancer Center Research Institute; ⁴Department of Gastroenterological Surgery, Aichi Cancer Center Hospital; ⁵Laboratory of Pathology II, Aichi Cancer Center Research Institute

Summary Sialyl Lewis^x antigen (SLX) is a carbohydrate antigen that serves as a ligand for selectin, an adhesion molecule expressed on vascular endothelial cells. The expression of SLX in 245 patients with advanced gastric carcinoma was examined immunohistochemically, and its clinicopathologic significance was analysed. We classified the patients with advanced gastric carcinoma into 91 with differentiated type and 154 with undifferentiated type. SLX expressed in 135 of 245 patients (55%), comprising 68 (75%) patients with differentiated carcinoma and 67 (44%) with undifferentiated carcinoma. The positive rate for SLX expression was significantly higher among patients with differentiated carcinoma than among those in undifferentiated carcinoma ($P < 0.0001$). With differentiated carcinoma, the incidence of lymph node metastasis, advanced tumour stage (stage III and IV) and liver recurrence was significantly higher in SLX-positive patients than in SLX-negative ones ($P < 0.0001$, $P = 0.0065$ and $P = 0.028$, respectively). Moreover, the prognoses were better in patients with SLX-negative tumours than in those with SLX-positive tumours ($P = 0.019$). With undifferentiated carcinoma, there were no significant correlations between SLX expression and any clinicopathological features or prognoses. The clinicopathologic significance of SLX expression in gastric carcinoma patients depends on histologic type. SLX expression may be of great relevance in predicting liver metastases in patients with differentiated carcinoma. © 2000 Cancer Research Campaign <http://www.bjcancer.com>

Keyword: gastric carcinoma; sialyl Le^x; SNH-3; immunohistochemistry

The incidence of gastric carcinoma is high among Japanese. The recent development of early diagnostic methods has improved the prognoses of patients with gastric carcinoma. However, prognoses remain unsatisfactory in patients with advanced gastric carcinoma.

There are many histological classifications of gastric carcinoma. Gastric carcinomas were classified into the intestinal type and the diffuse type by Lauren (1965), and into papillary adenocarcinoma (PAP), tubular adenocarcinoma (TUB), poorly differentiated adenocarcinoma (POR), signet-ring cell carcinoma (SIG) and mucinous adenocarcinoma (MUC) in the Japanese Classification of Gastric Carcinoma (1995). To evaluate the biological role of sialyl Lewis^x antigen (SLX) depending on histologic subtype in the present study, we classified gastric carcinomas into differentiated type and undifferentiated type as follows: differentiated carcinoma consisted of PAP, TUB and MUC which arose from PAP or TUB, and undifferentiated carcinoma of POR, SIG and MUC which arose from POR or SIG. Differentiated carcinoma corresponds to the intestinal type according to Lauren, and undifferentiated carcinoma to the diffuse type. The proportions of both men and older patients are greater among the differentiated carcinoma patients than the undifferentiated carcinoma patients (Lauren, 1965; Wronkowsky et al, 1977). With respect to the metastatic pattern, differentiated carcinoma tends to metastasize to

the liver, and undifferentiated carcinoma to the peritoneum (Ignacio and Osvaldo, 1981; Rhombert and Gruber, 1989; Esaki et al, 1990; Mori et al, 1995).

Carbohydrate antigens including SLX and sialyl Lewis^x antigen have been used as tumour markers of many carcinomas, including gastric carcinoma. It was reported that these carbohydrate antigens are ligands for selectin, an adhesion molecule expressed on the vascular endothelial cells (Lowe et al, 1990; Phillips et al, 1990; Walz et al, 1990; Takada et al, 1991). In vitro study showed that these carbohydrates were involved in the adhesion of tumour cells from gastric carcinoma, colon carcinoma, hepatoma, pancreatic carcinoma and lung carcinoma to E-selectin, which is present on cytokine-activated human endothelial cells (Takada et al, 1993). It was also reported that colon carcinoma cells which were highly metastatic to the liver expressed relatively more SLX structures than their corresponding low metastatic counterparts, and that the increased expression of SLX correlated with strong adherence to vascular endothelial cells with E-selectin (Saitoh et al, 1992; Sawada et al, 1992; Izumi et al, 1995; Bresalier et al, 1996). These findings suggest that SLX play important roles during haematogenous tumour metastasis. However, regarding the mechanism of peritoneal dissemination, Nakashio et al (1997) suggested that SLX was not involved in peritoneal dissemination.

In recent years, correlations between the expression of these carbohydrates and outcomes have been reported for various tumours, although some studies have yielded conflicting results (Nakagoe et al, 1993; Nakamori et al, 1993, 1997; Narita et al, 1993; Ogawa et al, 1994; Jorgensen et al, 1995; Nakayama et al, 1995; Amado et al, 1998). Information regarding the significance

Received 14 January 2000

Revised 5 July 2000

Accepted 14 August 2000

Correspondence to: Naoki Futamura

of SLX expression in gastric carcinoma is limited (Nakamori et al, 1997; Ura et al, 1997; Amado et al, 1998). These studies did not satisfactorily mention the differences based on the histologic types.

In the present study, we evaluated the clinicopathologic significance of SLX in patients with advanced gastric carcinoma, who had undergone gastric resections between January, 1980 and December, 1981. We classified gastric carcinomas into differentiated type, in which liver metastasis was more common, and undifferentiated type, which had more frequent peritoneal dissemination. Based on the hypothesis that the influence of SLX expression may have been obscured by distinct biological roles depending on histologic subtypes, we also analysed the clinicopathologic significance of SLX expression in subsets of patients with differentiated and undifferentiated carcinoma.

MATERIALS AND METHODS

Patients

We studied 245 patients with advanced gastric carcinoma who underwent consecutive gastrectomies at Aichi Cancer Center Hospital between January, 1980 and December, 1981. They were followed well for 10 years. Histologically, they were divided into 91 patients with differentiated carcinoma and 154 with undifferentiated carcinoma. Tumour stage and curative potential of the gastric resection were classified by the Japanese Classification of Gastric Carcinoma (1995). In this study, tumour stages III and IV were regarded as advanced tumour stages. Lymphadenectomy was performed on 242 patients.

The proportions of men and older patients were greater among cases of differentiated than undifferentiated carcinomas ($P < 0.0001$ and $P < 0.0001$, respectively). Moreover, the incidence of invasion to the serous membrane was significantly lower with differentiated carcinoma than with undifferentiated carcinoma ($P = 0.0002$). The incidence of synchronous liver metastases at surgery was significantly higher ($P = 0.021$) among differentiated than among undifferentiated carcinoma patients, while the

incidence of synchronous peritoneal dissemination at surgery was significantly lower ($P = 0.023$) among differentiated than among undifferentiated carcinoma patients (Table 1). Gastric resections for 198 patients were regarded as potentially curative (Resection A and Resection B according to the Japanese Classification of Gastric Cancer (1995)), and for 47 patients as noncurative (Resection C according to the Japanese Classification of Gastric Cancer (1995)). Of 198 patients who underwent potentially curative resection, 91 patients died of a recurrence of the gastric carcinoma and 20 of some other disease.

Antibody

Immunostaining was performed using SNH-3, a monoclonal antibody against SLX (IgM, kindly supplied by Dr Sen-itiroh Hakomori, Pacific Northwest Research Foundation, Seattle, WA, USA).

Immunohistochemical staining and evaluation

The tissue specimens were fixed in 10% neutral-buffered formaldehyde solution, embedded in paraffin, and cut into 5 μ m sections. An avidin-biotin complex technique was used. Each reaction was carried out at room temperature. In brief, endogenous peroxidase activity was blocked by 0.3% hydrogen peroxide in methanol. Tissue specimens were reacted with SNH-3 antibody for 1 hour in a moist chamber. Subsequently, tissue specimens were reacted with anti-mouse IgG, avidin-biotin complex (Vectastain ABC kit, Vector, Burlingame, CA), and 3,3'-diaminobenzidine tetrahydrochloride. The specimens were counterstained with haematoxylin. The stained tissue specimens were evaluated by 2 of the authors. Based on the ratio of SLX-positive cells, the positivity of the tumour cells was classified as follows:

- (-): less than 10% of tumour cells were positive for SLX;
- (+): 10% or more of tumour cells were positive for SLX.

Staining of elastic fibres

To evaluate the presence of venous invasion, Victoria blue stain (Tsutsumi et al, 1990) was used to stain elastic fibres.

Table 1 Clinicopathological features of 245 patients with advanced gastric carcinoma

	Total n = 245 (%)	Differentiated carcinoma n = 91 (%)	Undifferentiated carcinoma n = 154 (%)	P value
Average age	56.9 \pm 12.0	63.4 \pm 9.5	53.1 \pm 12.0	$P < 0.0001$
Sex				
Male	163 (67)	76 (84)	87 (56)	$P < 0.0001$
Female	82 (33)	15 (16)	67 (44)	
Serosal invasion				
Positive	136 (56)	36 (40)	100 (65)	$P = 0.0002$
Lymph node metastasis				
Positive	173/242 (71)	1/90 (68)	112/152 (74)	$P = 0.40$
Venous invasion				
Positive	118 (48)	49 (54)	69 (45)	$P = 0.22$
Liver metastasis				
Positive	7 (3)	6 (7)	1 (0.6)	$P = 0.021$
Peritoneum dissemination				
Positive	30 (12)	5 (5)	25 (16)	$P = 0.023$
Stage				
I (Ia + Ib)	48 (20)	22 (24)	26 (17)	$P = 0.11$
II	45 (18)	21 (23)	24 (16)	
III (IIIa + IIIb)	97 (40)	33 (36)	64 (42)	
IV (IVa + IVb)	55 (22)	15 (16)	40 (26)	

Statistical analysis

Respective factors were compared by the χ^2 test or Student's *t*-test. Survival rates were calculated by the Kaplan-Meier method, and statistical significance was tested with a generalized Wilcoxon test.

RESULTS

Relationship between recurrent site and histologic types

Of the 79 patients with differentiated carcinoma who underwent potentially curative resection, 34 patients died of gastric carcinoma recurrence and 11 of other diseases. The initial diagnoses of recurrent tumors were as follows: liver metastasis in 13 (38%) patients, peritoneal dissemination in 11 (32%) patients, and recurrent tumour from other sites in 10 (29%) patients. Of the 119 patients with undifferentiated carcinoma who underwent potentially curative resection, 57 patients died of a recurrence of gastric carcinoma and 9 of other diseases. The initial diagnoses of recurrent tumours were as follows: peritoneal dissemination in 37 (65%) patients, liver metastasis in one (1%) patient, and recurrent tumour from other sites in 19 (33%) patients. Statistical analysis revealed that the incidence of recurrence in the liver was significantly higher ($P < 0.0001$) among patients with differentiated carcinoma than among those with undifferentiated carcinoma, while the incidence of recurrence in the peritoneum was significantly higher ($P < 0.0096$) among patients with undifferentiated carcinoma than among those with differentiated carcinoma (Table 2).

Expression of SLX

In cancerous gastric tissue, positive staining for SLX was mainly observed in cell membranes and cytoplasm (Figure 1). Positive SLX staining was sometimes obtained in the extracellular mucus.

Relationship between SLX expression and clinicopathologic features in patients with advanced gastric carcinoma

The correlations of SLX expression with different clinicopathologic features are shown in Table 3. Among 245 patients with advanced gastric carcinoma, SLX was positive in 135 (55%) patients, including 68 (75%) with differentiated carcinoma and 67 (44%) with undifferentiated carcinoma. The rate of positive SLX expression was significantly higher among differentiated carcinoma patients than among undifferentiated carcinoma patients ($P < 0.0001$). The incidence of differentiated carcinoma, venous invasion and lymph node metastasis was significantly higher ($P < 0.0001$, $P = 0.016$ and $P = 0.0037$, respectively) in SLX-positive patients than in SLX-negative ones. No significant correlations were found between SLX expression and the other clinicopathologic features.

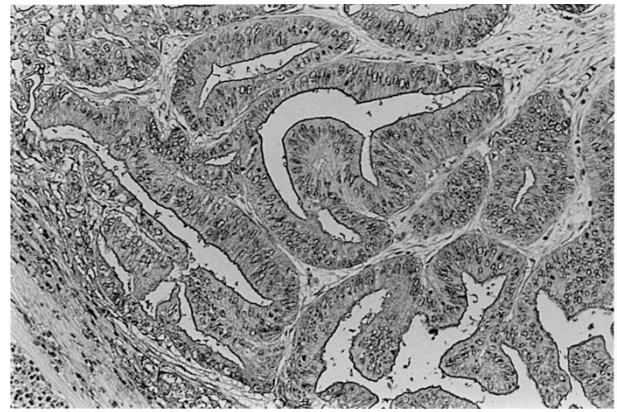

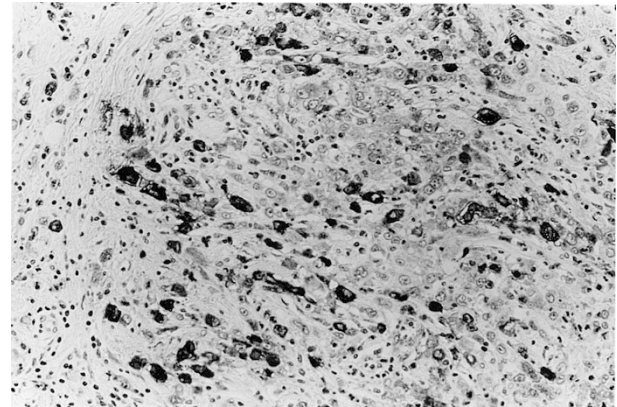

Figure 1 In cancerous gastric tissue, SLX expression was located mainly on the cell membrane and in the cytoplasm. (A) differentiated carcinoma, (B) undifferentiated carcinoma (original magnification $\times 100$)

Relationship between SLX expression and clinicopathologic features in patients with differentiated carcinoma

The correlations of SLX expression with different clinicopathologic features are shown in Table 4. SLX was positive in 68 (75%) of 91 patients with differentiated carcinoma. The incidence of lymph node metastasis and advanced tumour stage were significantly higher ($P < 0.0001$ and $P = 0.0065$, respectively) in SLX-positive patients than in SLX-negative ones. No significant correlations were found between SLX expression and the other clinicopathologic features. The 6 patients with synchronous liver metastasis at surgery were all positive for SLX.

Relationship between SLX expression and clinicopathologic features in patients with undifferentiated carcinoma

The correlations of SLX expression with different clinicopathologic features are shown in Table 5. SLX was positive in 67 (44%)

Table 2 Postoperative liver metastasis and peritoneal dissemination in patients with curative resection

	Total <i>n</i> = 198 (%)	Differentiated carcinoma <i>n</i> = 79 (%)	Undifferentiated carcinoma <i>n</i> = 119 (%)	<i>P</i> value
Liver metastasis	14 (7)	13 (16)	1 (1)	$P < 0.0001$
Peritoneal dissemination	48 (24)	11 (14)	37 (31)	$P = 0.0096$

Table 3 Relationship between SLX staining status and clinicopathologic features in patients with advanced gastric carcinoma

	SLX (-) <i>n</i> = 110 (%)	SLX (+) <i>n</i> = 135 (%)	<i>P</i> value
Age			
≥57	52 (47)	72 (53)	<i>P</i> = 0.41
57>	58 (53)	63 (47)	
Sex			
Male	69 (63)	94 (70)	<i>P</i> = 0.24
Female	41 (37)	41 (30)	
Histologic type			
Differentiated type	23 (21)	68 (50)	<i>P</i> < 0.0001
Undifferentiated type	87 (79)	67 (50)	
Serosal invasion			
Positive	64 (58)	71 (53)	<i>P</i> = 0.46
Venous invasion			
Positive	44 (40)	76 (56)	<i>P</i> = 0.016
Lymph node metastasis			
Positive	68 (62)	105/132 (80)	<i>P</i> = 0.0037
Liver metastasis			
Positive	1 (0.9)	6 (4)	<i>P</i> = 0.21
Peritoneum dissemination			
Positive	15 (14)	15 (11)	<i>P</i> = 0.69
Stage			
I + II	48 (44)	45 (33)	<i>P</i> = 0.13
III + IV	62 (56)	90 (67)	
Curability of resection			
Potentially curative	88 (80)	110 (71)	<i>P</i> = 0.90
Noncurative	22 (20)	25 (19)	

Table 4 Relationship between SLX staining status and clinicopathologic features in patients with differentiated carcinoma

	SLX (-) <i>n</i> = 23 (%)	SLX (+) <i>n</i> = 68 (%)	<i>P</i> value
Age			
≥65	16 (70)	31 (46)	<i>P</i> = 0.08
65>	7 (30)	37 (54)	
Sex			
Male	21 (91)	55 (81)	<i>P</i> = 0.40
Female	2 (9)	13 (19)	
Serosal invasion			
Positive	6 (26)	30 (44)	<i>P</i> = 0.24
Venous invasion			
Positive	10 (43)	39 (57)	<i>P</i> = 0.36
Lymph node metastasis			
Positive	7 (30)	54/67 (81)	<i>P</i> < 0.0001
Liver metastasis			
Positive	0	6 (9)	<i>P</i> = 0.32
Peritoneal dissemination			
Positive	0	5 (7)	<i>P</i> = 0.42
Stage			
I + II	17 (74)	26 (38)	<i>P</i> = 0.0065
III + IV	6 (26)	42 (62)	
Curability of resection			
Potentially curative	23 (100)	56 (82)	<i>P</i> = 0.07
Noncurative	0	12 (18)	

of 154 patients with undifferentiated carcinoma. There was no significant difference between SLX expression and any clinicopathologic features.

Relationship between SLX expression and survival

In survival analysis with advanced gastric carcinoma (*n* = 245), there was no significant difference between SLX expression and survival (Figure 2). 44 (49%) of 110 SLX-negative patients and 84

(62%) of 135 SLX-positive ones died of gastric carcinoma, indicating no significant difference in mortality from gastric carcinoma between SLX-negative and SLX-positive patients.

With differentiated carcinoma (*n* = 91), the prognoses of SLX-positive patients were significantly poorer than those of SLX-negative patients (*P* = 0.019, Figure 3). 4 (17%) of 23 SLX-negative patients and 42 (62%) of 68 SLX-positive ones died of gastric carcinoma, indicating that mortality from gastric carcinoma was significantly higher in the latter than in the former (*P* = 0.0006).

Table 5 Relationship between SLX staining status and clinicopathologic features in patients with undifferentiated carcinoma

	SLX (-) <i>n</i> = 87 (%)	SLX (+) <i>n</i> = 67 (%)	<i>P</i> value
Age			
≥54	40 (46)	39 (58)	<i>P</i> = 0.18
54>	47 (54)	28 (42)	
Sex			
Male	48 (55)	39 (58)	<i>P</i> = 0.83
Female	39 (45)	28 (42)	
Serosal invasion			
Positive	58 (67)	42 (63)	<i>P</i> = 0.73
Venous invasion			
Positive	34 (39)	37 (55)	<i>P</i> = 0.067
Lymph node metastasis			
Positive	61 (70)	51/65 (78)	<i>P</i> = 0.33
Liver metastasis			
Positive	1 (1)	0	<i>P</i> = 0.90
Peritoneal dissemination			
Positive	15 (7)	10 (15)	<i>P</i> = 0.87
Stage			
I + II	31 (36)	19 (28)	<i>P</i> = 0.43
III + IV	56 (64)	48 (72)	
Curability of resection			
Potentially curative	65 (75)	54 (81)	<i>P</i> = 0.50
Noncurative	22 (25)	13 (19)	

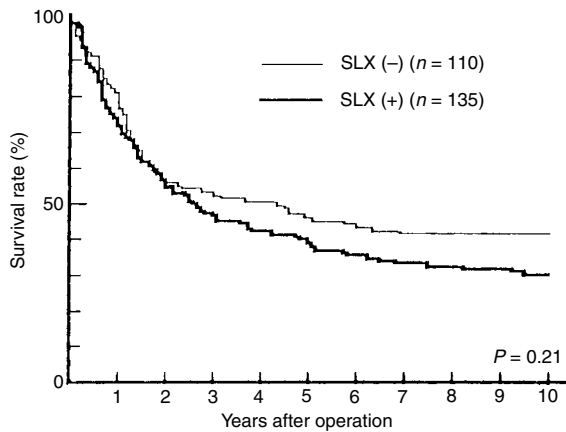

**Figure 2** Survival curves of patients with advanced gastric carcinoma, subdivided according to SLX antigen expression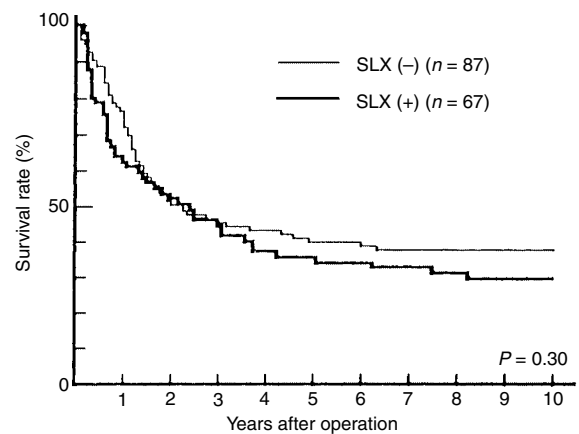 **Figure 4** Survival curves of patients with undifferentiated carcinoma, subdivided according to SLX antigen expression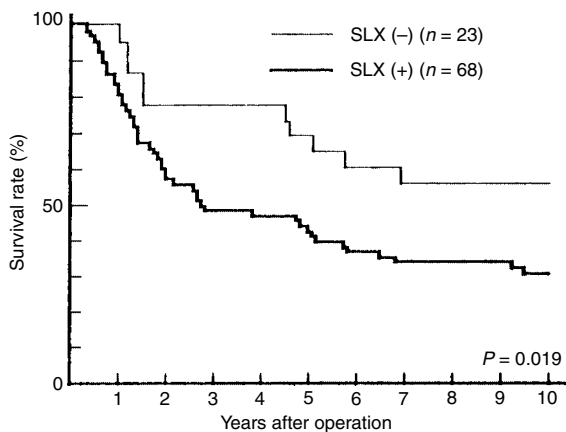 **Figure 3** Survival curves of patients with differentiated carcinoma, subdivided according to SLX antigen expression

With undifferentiated carcinoma (*n* = 154), there was no significant difference between SLX expression and survival (Figure 4). 50 (57%) of 87 SLX-negative patients and 42 (63%) of 67 SLX-positive ones died of gastric carcinoma, indicating no significant difference in mortality from gastric carcinoma between SLX-negative and SLX-positive patients.

Evaluation of SLX expression in patients who underwent potentially curative resection and developed recurrent tumour in the liver or in the peritoneum

Among 198 patients with advanced gastric carcinoma who underwent potentially curative resection, the incidence of recurrence in the liver was significantly higher in SLX-positive patients than in SLX-negative ones (*P* = 0.0084). However, there was no

Table 6 Relationship between SLX staining status and postoperative liver metastasis and peritoneal dissemination in patients with curative resection

(a) Advanced gastric carcinoma	SLX(-) n = 88 (%)	SLX (+) n = 110 (%)	P value
Liver metastasis	1 (1)	13 (23)	<i>P</i> = 0.0084
Peritoneal dissemination	21 (24)	27 (25)	<i>P</i> = 0.96
(b) Differentiated carcinoma	SLX (-) n = 23 (%)	SLX(+) n = 56 (%)	P value
Liver metastasis	0	13 (23)	<i>P</i> = 0.028
Peritoneal dissemination	3 (13)	8 (14)	<i>P</i> = 0.83
(c) Undifferentiated carcinoma	SLX (-) n = 65 (%)	SLX(+) n = 54 (%)	P value
Liver metastasis	1 (2)	0	<i>P</i> = 0.93
Peritoneal dissemination	18 (28)	19 (35)	<i>P</i> = 0.50

significant difference in the incidence of recurrence in the peritoneum between SLX-positive and SLX-negative patients.

Among the 79 patients with differentiated carcinoma who underwent potentially curative resection, no recurrence in the liver was observed in 23 SLX-negative patients, while recurrence in the liver was observed in 13 (23%) of 56 SLX-positive patients, demonstrating a significantly higher incidence of liver recurrence in SLX-positive patients than in SLX-negative ones (*P* = 0.028). There was no significant difference in the incidence of recurrence in the peritoneum between SLX-negative and SLX-positive patients.

Among the 119 patients with undifferentiated carcinoma who underwent potentially curative resection, there were no significant differences in the incidence of recurrence in the liver or in the peritoneum between SLX-negative and SLX-positive patients (Table 6).

DISCUSSION

The present study demonstrated that differentiated carcinoma tended to metastasize to the liver and undifferentiated carcinoma to the peritoneum, which was consistent with previous studies (Ignasio and Osvaldo, 1981; Rhomberg and Gruber, 1989; Esaki et al, 1990; Mori et al, 1995).

Previous studies regarding the significance of SLX expression in gastric carcinoma are limited and have yielded conflicting results (Nakamori et al, 1997; Ura et al, 1997; Amado et al, 1998). Nakamori et al (1997) reported that SLX expression in gastric carcinoma was not correlated with any clinicopathologic features. However, Ura et al (1997) reported that SLX expression correlated with increased risk of metastases and poor prognosis in gastric carcinoma, and Amado et al (1998) reported that SLX expression in gastric carcinoma was correlated with venous invasion and poor outcome. These studies did not adequately mention the differences based on the histologic types. The purpose in this study was to determine whether the differentiated and undifferentiated types of gastric carcinoma have different patterns in clinicopathologic significance of SLX expression.

Regarding the relationship between SLX positivity and histologic type, only a few studies have been found in English literatures, and yielded conflicting results (Dohi et al, 1989; Ikeda et al, 1996; Nakamori et al, 1997; Ura et al, 1997; Amado et al, 1998). In the present study, the frequency of SLX positivity was significantly higher among patients with differentiated carcinoma than among those with undifferentiated carcinoma (*P* < 0.0001).

There were distinct differences in the clinicopathologic significance of SLX expression between cases of differentiated and undifferentiated carcinoma. With differentiated carcinoma, there were significant correlations between SLX expression and lymph node metastasis, tumour stage, prognosis and tumour recurrence in the liver. However, with undifferentiated carcinoma, there were no significant correlations between the SLX expression and clinicopathologic features.

The incidence of lymph node metastasis with differentiated carcinoma were 30% and 81% in SLX-negative and SLX-positive patients, respectively, indicating a significant difference between the two (*P* < 0.0001). Although the biological significance of SLX in lymph node metastasis remains unknown, this observation suggests that SLX may play an important role in this type of metastasis especially in cases of differentiated carcinoma.

Notably, with differentiated carcinoma, SLX was positive in all 19 patients with synchronous liver metastasis and liver recurrence. The incidence of liver recurrence was significantly higher in SLX-positive patients than in SLX-negative ones (*P* = 0.028). These results were consistent with the results of previous animal and in vitro reports, which stated that SLX was a ligand carbohydrate of selection and played an important role during haematogenous metastasis (Saitoh et al, 1992; Sawada et al, 1992; Takada et al, 1993; Izumi et al, 1995; Bresalier et al, 1996). The present study revealed that the frequencies of SLX positivity, synchronous liver metastasis and liver recurrence were significantly higher with differentiated carcinoma than with undifferentiated carcinoma (*P* < 0.0001, *P* = 0.021 and *P* = 0.028, respectively). Therefore, this high SLX expression appears to be closely related with the higher frequency of liver metastasis in differentiated carcinoma.

The survival rate of patients with SLX-positive tumours was significantly lower (*P* = 0.019) than that of patients with SLX-negative tumours in cases of differentiated carcinoma. The high incidence of lymph node metastasis and liver metastasis may result in poor outcome of SLX-positive patients with differentiated carcinoma.

Peritoneal dissemination was a main metastatic pattern of undifferentiated carcinomas. The present study showed no significant correlations between SLX expression and peritoneal dissemination in patients with advanced, differentiated or undifferentiated gastric carcinomas. Several reports have recently been published which deal with the mechanism of this dissemination. Using ovarian carcinoma cells, Cannistra et al (1993) reported that CD44H was involved in the adhesion of tumour cells to peritoneal mesothelial cells. Some authors have subsequently described that CD44H

plays an important role in peritoneal dissemination of a gastric carcinoma (Nishimura et al, 1996; Nakashio et al, 1997). Using a gastric carcinoma cell line which was established from undifferentiated carcinoma (Akiyama et al, 1988) and had a high potential for peritoneal dissemination, Nakashio et al (1997) indicated that both CD44H and β_1 integrin were involved in peritoneal dissemination. Interestingly, their flow-cytometric analysis indicated that SLX expression was weak in the gastric carcinoma cells with a high potential for peritoneal dissemination, and that peritoneal dissemination was not inhibited by anti-SLX antibody. SLX expression may not influence the development of peritoneal dissemination.

In conclusion, the clinicopathologic significance of SLX expression in gastric carcinoma depended on histologic type. With differentiated carcinoma, differences in SLX expression were associated with lymph node metastasis, tumour stage, liver recurrence and prognosis. Expression of SLX may be of great relevance in predicting the liver metastasis in patients with differentiated carcinoma. But there were no significant correlations between the SLX expression and any clinicopathologic features in patients with undifferentiated carcinoma.

REFERENCES

- Akiyama S, Amo H, Watanabe T, Matsuyama M, Sakamoto J, Imaizumi M, Ichihashi H, Kondo T and Takagi H (1988) Characteristics of three human gastric cell lines. NU-GC-2, NU-GC-3 and NU-GC-4. *Jpn J Surg* **18**: 438–446
- Amado M, Carneiro F, Seixas M, Clausen H and Sobrinho-Simoes M (1998) Dimeric sialyl-Le^x expression in gastric carcinoma correlates with venous invasion and poor outcome. *Gastroenterology* **114**: 462–470
- Bresalier RS, Ho SB, Schoepner HL, Kim YS, Sleisenger MH, Brodt P and Byrd JC (1996) Enhanced sialylation of mucin-associated carbohydrate structures in human colon cancer metastasis. *Gastroenterology* **110**: 1354–1367
- Cannistra SA, Kansas GS, Niloff J, Defranzo B, Kim Y and Ottensmeier C (1993) Binding of ovarian cancer cells to peritoneal mesothelium in vivo is partly mediated by CD44H. *Cancer Res* **53**: 3830–3838
- Dohi T, Abe K and Ohshiba S (1989) Immunohistochemical study of carbohydrate antigen expression in gastric carcinoma. *Gastroenterol Jpn* **24**: 239–245
- Esaki Y, Hirayama R and Hirokawa K (1990) A comparison of patterns of metastasis in gastric cancer by histologic type and age. *Cancer* **65**: 2086–2090
- Ignacio D and Osvaldo L (1981) Patterns of metastases in intestinal and diffuse types of carcinoma of the stomach. *Hum Pathol* **12**: 237–242
- Ikeda Y, Mori M, Kajiyama K, Haraguchi Y, Sasaki O and Sugimachi K (1996) Immunohistochemical expression of sialyl Tn, sialyl Lewis^x, sialyl Lewis^{a+b} and sialyl Lewis^x in primary tumor and metastatic lymph nodes in human gastric cancer. *J Surg Oncol* **62**: 171–176
- Izumi Y, Taniguchi Y, Tsuji T, Smith CW, Nakamori S, Fidler IJ and Irimura T (1995) Characterization of human colon carcinoma variant cells selected for sialyl Le^x carbohydrate antigen: Liver colonization and adhesion to vascular endothelial cells. *Exp Cell Res* **216**: 215–221
- Japanese Research Society for Gastric Cancer (1995) *Japanese Classification of Gastric Carcinoma* (First English ed). Kanehara & Co., Ltd, Tokyo.
- Jorgensen T, Berner A, Kaalhus O, Tveter KJ, Danielsen HE and Bryne M (1995) Up-regulation of the oligosaccharide sialyl Lewis^x: a new prognostic parameter in metastatic prostate cancer. *Cancer Res* **55**: 1817–1819
- Lauren P (1965) The two histological main types of gastric carcinoma: diffuse and so-called intestinal type carcinoma. *Acta Path et Microbiol Scandinav* **64**: 31–49
- Lowe JB, Stoolman LM, Nair RP, Larsen RD, Berhend TL and Marks RM (1990) ERAM-1-dependent cell adhesion to vascular endothelium determined by a transfected human fucosyltransferase cDNA. *Cell* **63**: 475–484
- Ming S (1977) Gastric carcinoma: a clinicopathological classification. *Cancer* **39**: 2475–2485
- Mori M, Sakaguchi H, Akazawa K, Tsuneyoshi M, Sueishi K and Sugimachi K (1995) Correlation between metastatic site, histologic type and serum tumour markers of gastric carcinoma. *Hum Pathol* **26**: 504–508
- Nagayo T and Komagoe T (1961) Histological studies of gastric mucosal cancer with special reference to relationship of histological pictures between mucosal cancer and the cancer-bearing gastric mucosa. *Gann* **52**: 109–119
- Nakagoe T, Fukushima K, Hirota M, Kusano H, Ayabe H, Tomita M and Kamihara S (1993) Immunohistochemical expression of sialyl Lewis^x antigen in relation to survival of patients with colorectal carcinoma. *Cancer* **72**: 2323–2330
- Nakamori S, Kameyama M, Imaoka S, Furukawa H, Ishikawa O, Sasaki Y, Kabuto T, Iwanaga T, Matsushita Y and Irimura T (1993) Increased expression of sialyl Lewis^x antigen correlates with poor survival in patients with colorectal carcinoma: clinicopathological and immunohistochemical study. *Cancer Res* **53**: 3632–3637
- Nakamori S, Furukawa H, Iwanaga T, Imaoka S, Ishikawa O, Kabuto T, Sasaki Y, Kameyama M, Ishiguro S and Irimura T (1997) Expression of carbohydrate antigen sialyl Le^x: a new functional prognostic factor in gastric cancer. *J Clin Oncol* **15**: 816–825
- Narita T, Funahashi H, Satoh Y, Watanabe T, Sakamoto J and Takagi H (1993) Association of expression of blood group-related carbohydrate antigens with prognosis in breast cancer. *Cancer* **71**: 3044–3053
- Phillips ML, Nudelman E, Gaeta FCA, Perez M, Singhal AK, Hakomori S and Paulson JC (1990) ELAM-1 mediates cell adhesion by recognition of a carbohydrate ligand, sialyl Le^x. *Science* **250**: 1130–1132
- Rhomberg W and Gruber U (1989) Liver metastasis in cancer of the stomach and its dependence on the histology of the primary tumor: an autopsy study on 102 cases. *Clin Expl Metastasis* **7**: 585–590
- Saitoh O, Wang WL, Lotan R and Fukuda M (1992) Differential glycosylation and cell surface expression of lysosomal membrane glycoproteins in sublines of a human colon cancer exhibiting distinct metastatic potentials. *J Biol Chem* **267**: 5700–5711
- Sawada R, Tsuboi S and Fukuda M (1992) Differential E-selectin-dependent adhesion efficiency in sublines of a human colon cancer exhibiting distinct metastatic potentials. *J Biol Chem* **269**: 1425–1431
- Takada A, Ohmori K, Takahashi N, Tsuyuoka K, Yago K, Zenita K, Hasegawa A and Kannagi R (1991) Adhesion of human cancer cells to vascular endothelium mediated by a carbohydrate antigen, sialyl Lewis A. *A Biol Biophys Res Comm* **179**: 713–719
- Takada A, Ohmori K, Yoneda T, Tsuyuoka K, Hasegawa A, Kiso M and Kannagi R (1993) Contribution of carbohydrate antigens sialyl Lewis A and sialyl Lewis X to adhesion of human cancer cells to vascular endothelium. *Cancer Res* **53**: 354–361
- Tsutsumi Y, Onda N and Osamura Y (1990) Victoria blue-hematoxylin and eosin staining: a useful routine stain for demonstration of venous invasion by cancer cells. *J Histotechnol* **13**: 271–274
- Ura H, Denno R, Hirata K, Yamaguchi K, Yasoshima T and Shishido T (1997) Close correlation between increased sialyl-Lewis^x expression and metastasis in human gastric carcinoma. *World J Surg* **21**: 773–776
- Walz G, Aruffo A, Kolanus W, Bevilacqua M and Seed B (1990) Recognition by ELAM-1 of the sialyl-Le^x determinant on myeloid and tumor cells. *Science* **250**: 1132–1135
- Wronkowsky Z, Stemmermann G and Rellahan W (1977) Stomach carcinoma among Hawaiians and Caucasians in Hawaii. *Cancer* **39**: 2310–2316