

Short Communication

Lack of complex I is associated with oncocyctic thyroid tumours

FA Zimmermann^{1,3}, JA Mayr^{1,3}, D Neureiter², R Feichtinger¹, B Alinger², ND Jones¹, W Eder¹, W Sperl¹ and B Kofler^{*,1}¹Department of Paediatrics, University Hospital Salzburg, Paracelsus Medical University, Muellner Hauptstrasse 48, A-5020 Salzburg, Austria;²Department of Pathology, Paracelsus Medical University, Muellner Hauptstrasse 48, A-5020 Salzburg, Austria

Oncocyctic tumours are characterised by hyperproliferation of mitochondria. We immunohistochemically analysed all enzymes of the oxidative phosphorylation system in 19 oncocyctic thyroid tumours. A specific lack of complex I was detected, which was expressed at <5% of the level determined in surrounding non-cancerous tissue.

British Journal of Cancer (2009) **100**, 1434–1437. doi:10.1038/sj.bjc.6605028 www.bjcancer.com

Published online 7 April 2009

© 2009 Cancer Research UK

Keywords: complex I deficiency; oncocyctic thyroid tumour; respiratory chain

Oncocyctic tumours and oncocytomas are benign or malignant tumours consisting of oxyphilic cells, characterised histologically by a fine granular eosinophilic cytoplasm and an increase in the number of mitochondria ultrastructurally (Tallini, 1998). Although oncocyctic tumours are most frequently found in the thyroid gland, kidney and salivary glands, they have also been reported in various other organs, such as the brain (Gallina *et al*, 2006) and the skin (Jih *et al*, 2004).

An association between mitochondrial DNA (mtDNA) mutations and oncocyctic thyroid tumours was reported in several studies (Tallini *et al*, 1994; Maximo *et al*, 2002; Bonora *et al*, 2006). A study on 45 oncocyctic thyroid tumours identified potentially pathogenic mutations in subunits of complex I (NADH-ubiquinone oxidoreductase) in 53% of the investigated samples (Gasparre *et al*, 2007). However, the effects of the observed mutations on complex I enzyme activity and protein content have not been shown particularly for the remaining cases in which clear evidence for complex I deficiency could not be shown. In contrast, we identified a loss of complex I enzyme activity and protein in 100% of renal oncocytomas (Mayr *et al*, 2008). We hypothesised that thyroid oncocytomas would exhibit a similar deficiency.

In this study, we investigated oncocyctic thyroid tumours by immunohistochemical staining to elucidate changes in the mitochondrial energy metabolism in this tumour.

MATERIALS AND METHODS

Patients

Human oncocyctic thyroid tumour ($n=19$) and follicular thyroid adenoma ($n=4$) specimens were obtained from the Department of Pathology, Paracelsus Private Medical University, Salzburg. The study was carried out in accordance with the guidelines of the local

research ethics committee. Clinical parameters are summarised in Table 1.

Immunohistochemical staining and analysis

For immunohistochemical staining, the following antibodies were used: mouse monoclonal anti-complex I subunit NDUFS4 (1:1000; Abcam, Cambridge, UK), mouse monoclonal anti-complex II subunit 70 kDa (1:3000; Mitosciences, Eugene, OR, USA), mouse monoclonal anti-complex III subunit core 2 (1:1500; Mitosciences), mouse monoclonal anti-complex IV subunit I (1:1000; Mitosciences), mouse monoclonal anti-complex V subunit- α (1:2000; Mitosciences) and mouse monoclonal anti-porin 31HL (1:3000; Mitosciences). All antibodies were diluted in Dako antibody diluent with background reducing components (Dako, Glostrup, Denmark).

Tissue sections (5 μ m) were deparaffinised by three changes of xylene, rehydrated in three changes of absolute 2-propanol followed by heat-induced epitope retrieval in TE-T buffer (10 mM Tris pH 9.0, 1 mM EDTA, 0.05% Tween 20) for 40 min at 95°C and 20 min at room temperature. Sections were washed in distilled H₂O and equilibrated with phosphate-buffered saline containing 0.5% Tween 20 (PBS-T pH 7.4). Staining was carried out using the Envision Detection System (Dako) according to the manufacturer's instructions followed by visualisation with diaminobenzidine (DAB) for 10 min. Slides were counterstained with haematoxylin.

To quantify differences in expression levels between tumour tissue and the adjacent normal tissue, a scoring system for the staining intensity (0: no staining; 1: weak staining; 2: moderate staining; 3: strong staining) multiplied by the mean percentage of immunopositive cells per high power fields was used. Quantification was carried out independently by two different persons and mean values are displayed.

Statistical analysis

For statistical analysis, the Wilcoxon matched-pair signed-rank test was used for equality of distributions. The distribution of complex I and complex V were compared between normal tissue

*Correspondence: Professor B Kofler; E-mail: b.kofler@salk.at

³These authors contributed equally to this work

Received 7 January 2009; revised 13 March 2009; accepted 17 March 2009; published online 7 April 2009

and the corresponding tumour tissue, respectively. The distribution of complex I was also compared to complex V in normal tissue.

Table 1 Clinical parameters of the patients with oncocyctic thyroid tumours

Parameter	Determined	Values: mean (range)
Age	19/19	55.6 years (27.6–83.8)
Gender	19/19	
Male	3/19	
Female	16/19	
Diagnosis	19/19	
Adenoma	17/19	
Carcinoma	2/19	
Tumour size	19/19	2.6 cm (1–5.3)
Endocrine situation	18/19	
Hypothyroid	1/18	
Euthyroid	14/18	
Hyperthyroid	3/18	
Goitre	15/19	
Yes	15/15	
No	0/15	
Immune thyroiditis	16/19	
Yes	4/16	
No	12/16	

Analysis of mtDNA

Two 10 μm sections were collected and deparaffinised by two changes of xylene and absolute ethanol. After evaporation of ethanol, tissues were treated with 200 μl of PCRK (2 mg ml⁻¹ Proteinase K, 75 mM Tris-HCl pH 8.8, 20 mM (NH₄)₂SO₄, 0.01% Tween 20) at 60°C for 24 h followed by 95°C for 10 min. Sequence analysis of the mtDNA was carried out as described previously (Mayr *et al*, 2008).

RESULTS

Immunohistochemical staining

Oncocyctic thyroid tumour cells were negative or greatly reduced for the complex I subunit, NDUFS4, when compared with the surrounding non-cancerous tissue in all investigated specimens (Figure 1). Immunopositivity for complex II subunit 70 kDa, complex III subunit core 2, complex IV subunit I, complex V subunit- α and the mitochondrial membrane protein porin was increased in all tumour samples compared with adjacent normal tissue (Figure 1). These changes were detected in all 17 oncocyctic adenomas and the two cases of oncocyctic thyroid carcinomas. Follicular thyroid adenomas showed substantial staining for all respiratory chain enzymes and porin (Supplementary Figure 1).

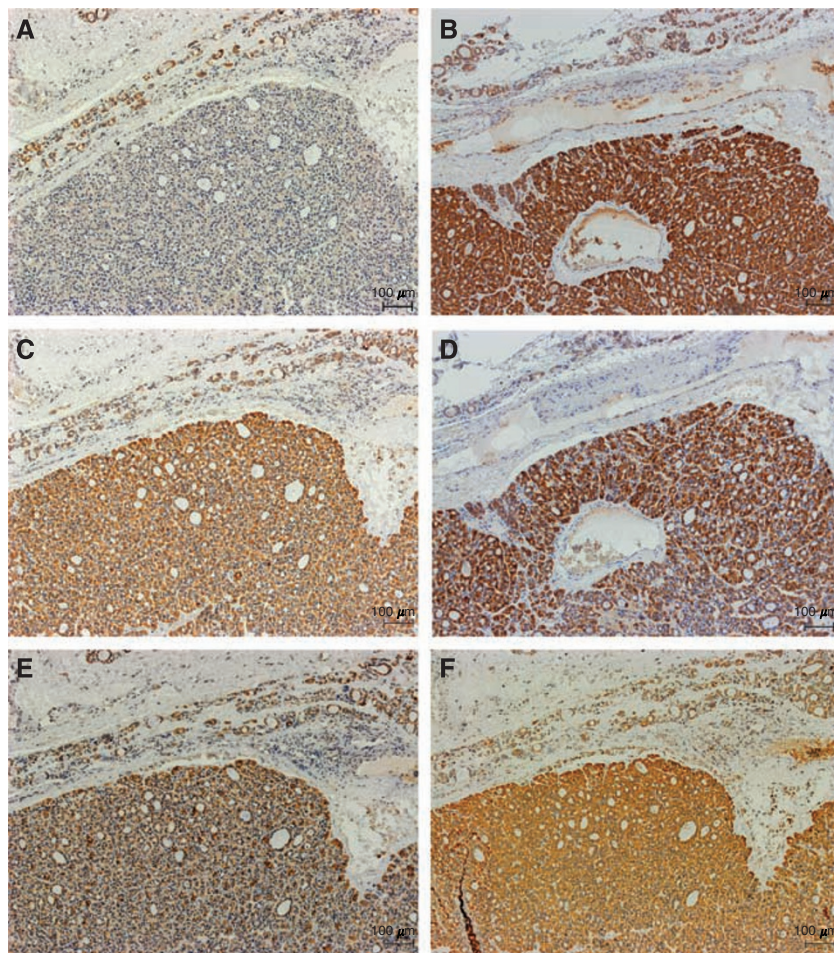

Figure 1 Representative immunohistochemical staining of all respiratory chain enzyme complexes and porin of an oncocyctic thyroid adenoma. (A) Positive staining for complex I subunit NDUFS4 in normal thyroid tissue (upper part) and immunonegative staining in oncocyctic tumour tissue (lower part). (B–E) Increased expression of respiratory chain complex II subunit 70 kDa (B), complex III subunit core 2 (C), complex IV subunit I (D) and complex V subunit- α (E) in oncocyctic tumour compared with adjacent normal tissue. (F) Immunohistochemical staining of porin reveals the characteristic upregulation of mitochondria in oncocyctic tumour cells compared with normal thyroid tissue.

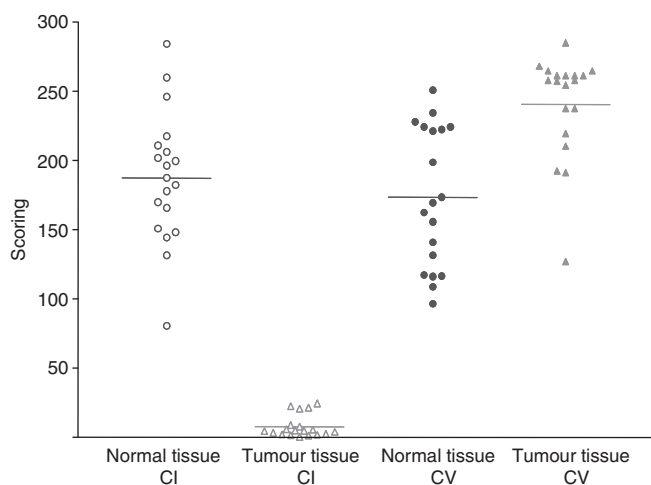

Figure 2 Score values for staining intensity of immunopositive cells in normal and tumour tissues of 19 patients with oncocytic thyroid tumours with complex I and complex V antibodies, respectively.

Statistical analysis

All investigated oncocytic thyroid tumours showed a significant downregulation of 95% of the complex I subunit NDUFS4, when compared with the adjacent normal tissue ($P < 0.0001$; Figure 2). Complex V subunit- α showed significant upregulation of 40% ($P < 0.0003$) in the tumour tissue (Figure 2). There was no significant difference in normal tissue between complex I and complex V ($P = 1.000$). Loss of complex I staining was independent of clinical features, such as endocrine situation, tumour size and histology of the tumour tissues.

Follicular thyroid adenomas showed no statistically significant difference between complex I and complex V staining in the tumour tissues, compared with the adjacent normal tissue (Supplementary Figure 2).

Mutation analysis of the mitochondrial genome

All seven mitochondrially encoded complex I subunits were sequenced in 18 oncocytic thyroid tumours. Disruptive mutations were found in the complex I genes *ND1*, *ND4*, *ND4L*, *ND5* and *ND6*. Six cases harboured frameshift mutations (3571_3572insC, 10477delT/10952_10953insC, 13235_13236insT, 14339_14340insA, 14603_14604insT), one case of a nonsense mutation (12539G>A) and three cases of mutations causing amino-acid changes in highly conserved domains (3392G>A, 3917A>G and 3946G>A). In eight cases, no potentially pathogenic mutation was found.

DISCUSSION

Here, we provide strong evidence for an association between specific loss of respiratory chain complex I and oncocytic thyroid tumours. Mutations of mtDNA had previously been identified in oncocytic thyroid tumours; 26.7% of specimens showed disruptive mutations. Additional 26.7% had potentially deleterious missense mutations in one of the seven mitochondrial genes coding for subunits of complex I (Gasparre *et al*, 2007). Similar results were obtained in our samples, where 33% had frameshift mutations, 6% stop mutations and 17% potentially pathogenic point mutations. We cannot exclude mutations in one of the 39 nuclear-encoded subunits. An earlier study has already reported heterozygous mutations in *GRIM-19* (Maximo *et al*, 2005), a subunit of mitochondrial complex I, which is also necessary for assembly.

On account of the heterogeneous composition of thyroid tumours, it is difficult to prepare pure tumour homogenates for enzyme measurements or western blot analysis. Gasparre *et al* (2007) were, therefore, not able to report biochemical results of their specimens. It is known from cell culture studies (Hofhaus and Attardi, 1993) and from patients with complex I defects (Ugalde *et al*, 2004a) that severe mutations in different subunits of complex I result in reduced stability or incomplete assembly of the enzyme complex. Moreover, non-mutant subunits of complex I exhibit variable stability (Ugalde *et al*, 2004b). For example, the NDUFS4 subunit is particularly unstable and its stability depends on the presence of the preassembled complex I. Because of this instability of unassembled NDUFS4, we used immunohistochemical staining with an NDUFS4 antibody as a measure of complex I content.

Complex I is an integral component of different apoptotic pathways (Ricci *et al*, 2004; Martinvalet *et al*, 2008). Thus, deficiency of complex I could play a role in tumour formation by interrupting apoptotic pathways. Besides its function as part of the respiratory chain, complex I can be transformed to a potent enzyme of reactive oxygen species (ROS) formation. It was shown that the NDUFS1 subunit of complex I can be proteolytically cleaved by caspase-3, which results in a truncated enzyme complex disposed for ROS production (Ricci *et al*, 2004). In a second, caspase-independent apoptotic pathway granzyme A specifically cleaves subunit NDUFS3 of complex I. This again results in increased generation of ROS, disruption of the mitochondrial transmembrane potential and cell death (Martinvalet *et al*, 2008). Lack of complex I, as identified in oncocytic thyroid tumours, may, therefore, prevent tumour cells from undergoing apoptosis through these pathways.

The clinical parameters shown in Table 1 are typical for the diagnosis oncocytoma and the complex I deficiency was independent of age, gender, tumour size, histology and endocrine situation. All investigated thyroid oncocytomas showed complex I deficiency and most had a benign clinical course; however, 2 of the 19 tumours in this study were carcinomas. Renal oncocytoma, another type of oncocytic tumour with a benign course, was recently found to be associated with complex I deficiency (Gasparre *et al*, 2008; Mayr *et al*, 2008). The oncocytic tumour cell line XTC.UC1, which is derived from a metastasis of a Hürthle cell carcinoma, shows both an insertion mutation in the gene encoding ND1 subunit of complex I and a reduction in complex I activity (Bonora *et al*, 2006). Ishikawa *et al* (2008) reported complex I deficiency caused by mutations in the ND6 gene of complex I in non-oncocytic mouse lung tumours. Interestingly, these mutations increased the metastatic potential of the tumours (Ishikawa *et al*, 2008), whereas complex I deficiency in oxyphilic tumours does not seem to be associated with metastasis. For that reason, complex I deficiency is not considered as a specific feature of benign oncocytic tumours.

To establish that isolated complex I deficiency is a characteristic of oncocytic thyroid tumours, but not a general feature of thyroid tumours, we analysed four follicular thyroid adenoma samples. In contrary to oncocytomas, follicular thyroid adenomas displayed no significant reduction of respiratory chain enzymes.

Loss of complex I was found in all investigated oncocytic thyroid tumour samples. Because of the strict dependence of such tumours on glycolytic metabolism, this unique feature could enable the development of novel targeted therapies for this disease.

ACKNOWLEDGEMENTS

This study was supported by the Salzburger Krebshilfe, the Vereinigung zur Förderung der pädiatrischen Forschung und

Fortbildung Salzburg, the Children's Cancer Foundation Salzburg and the OeNB Jubiläumsfonds project-number 12568.

Supplementary Information accompanies the paper on British Journal of Cancer website (<http://www.nature.com/bjc>)

REFERENCES

- Bonora E, Porcelli AM, Gasparre G, Biondi A, Ghelli A, Carelli V, Baracca A, Tallini G, Martinuzzi A, Lenaz G, Rugolo M, Romeo G (2006) Defective oxidative phosphorylation in thyroid oncocyctic carcinoma is associated with pathogenic mitochondrial DNA mutations affecting complexes I and III. *Cancer Res* **66**: 6087–6096
- Gallina P, Buccoliero AM, Mariotti F, Mennonna P, Di Lorenzo N (2006) Oncocyctic meningiomas: cases with benign histopathological features and a favorable clinical course. *J Neurosurg* **105**: 736–738
- Gasparre G, Hervouet E, de Laplanche E, Demont J, Pennisi LF, Colombel M, Mege-Lechevallier F, Scoazec JY, Bonora E, Smeets R, Smeitink J, Lazar V, Lespinasse J, Giraud S, Godinot C, Romeo G, Simonnet H (2008) Clonal expansion of mutated mitochondrial DNA is associated with tumor formation and complex I deficiency in the benign renal oncocyctoma. *Hum Mol Genet* **17**: 986–995
- Gasparre G, Porcelli AM, Bonora E, Pennisi LF, Toller M, Iommarini L, Ghelli A, Moretti M, Betts CM, Martinelli GN, Ceroni AR, Curcio F, Carelli V, Rugolo M, Tallini G, Romeo G (2007) Disruptive mitochondrial DNA mutations in complex I subunits are markers of oncocyctic phenotype in thyroid tumors. *Proc Natl Acad Sci USA* **104**: 9001–9006
- Hofhaus G, Attardi G (1993) Lack of assembly of mitochondrial DNA-encoded subunits of respiratory NADH dehydrogenase and loss of enzyme activity in a human cell mutant lacking the mitochondrial ND4 gene product. *EMBO J* **12**: 3043–3048
- Ishikawa K, Takenaga K, Akimoto M, Koshikawa N, Yamaguchi A, Imanishi H, Nakada K, Honma Y, Hayashi J (2008) ROS-generating mitochondrial DNA mutations can regulate tumor cell metastasis. *Science* **320**: 661–664
- Jih DM, Morgan MB, Bass J, Tuthill R, Somach SC (2004) Oncocyctic metaplasia occurring in melanoma. *Semin Cutan Med Surg* **23**: 73–79
- Martinvalet D, Dykxhoorn DM, Ferrini R, Lieberman J (2008) Granzyme A cleaves a mitochondrial complex I protein to initiate caspase-independent cell death. *Cell* **133**: 681–692
- Maximo V, Botelho T, Capela J, Soares P, Lima J, Taveira A, Amaro T, Barbosa AP, Preto A, Harach HR, Williams D, Sobrinho-Simoes M (2005) Somatic and germline mutation in GRIM-19, a dual function gene involved in mitochondrial metabolism and cell death, is linked to mitochondrion-rich (Hurthle cell) tumours of the thyroid. *Br J Cancer* **92**: 1892–1898
- Maximo V, Soares P, Lima J, Cameselle-Teijeiro J, Sobrinho-Simoes M (2002) Mitochondrial DNA somatic mutations (point mutations and large deletions) and mitochondrial DNA variants in human thyroid pathology: a study with emphasis on Hurthle cell tumors. *Am J Pathol* **160**: 1857–1865
- Mayr JA, Meierhofer D, Zimmermann F, Feichtinger R, Kogler C, Ratschek M, Schmeller N, Sperl W, Köfler B (2008) Loss of complex I due to mitochondrial DNA mutations in renal oncocyctoma. *Clin Cancer Res* **14**: 2270–2275
- Ricci JE, Munoz-Pinedo C, Fitzgerald P, Bailly-Maitre B, Perkins GA, Yadava N, Scheffler IE, Ellisman MH, Green DR (2004) Disruption of mitochondrial function during apoptosis is mediated by caspase cleavage of the p75 subunit of complex I of the electron transport chain. *Cell* **117**: 773–786
- Tallini G (1998) Oncocyctic tumours. *Virchows Arch* **433**: 5–12
- Tallini G, Ladanyi M, Rosai J, Jhanwar SC (1994) Analysis of nuclear and mitochondrial DNA alterations in thyroid and renal oncocyctic tumors. *Cytogenet Cell Genet* **66**: 253–259
- Ugalde C, Janssen RJ, van den Heuvel LP, Smeitink JA, Nijtmans LG (2004a) Differences in assembly or stability of complex I and other mitochondrial OXPHOS complexes in inherited complex I deficiency. *Hum Mol Genet* **13**: 659–667
- Ugalde C, Vogel R, Huijbens R, Van Den Heuvel B, Smeitink J, Nijtmans L (2004b) Human mitochondrial complex I assembles through the combination of evolutionary conserved modules: a framework to interpret complex I deficiencies. *Hum Mol Genet* **13**: 2461–2472