

SCIENTIFIC REPORTS



OPEN

Histomorphometric and ultrastructural analysis of the tendon-bone interface after rotator cuff repair in a rat model

Received: 02 June 2016
Accepted: 01 September 2016
Published: 20 September 2016

Tomonoshin Kanazawa^{1,2}, Masafumi Gotoh², Keisuke Ohta¹, Hirokazu Honda², Hiroki Ohzono², Hisao Shimokobe², Naoto Shiba² & Kei-ichiro Nakamura¹

Successful rotator cuff repair requires biological anchoring of the repaired tendon to the bone. However, the histological structure of the repaired tendon-bone interface differs from that of a normal tendon insertion. We analysed differences between the normal tendon insertion and the repaired tendon-bone interface after surgery in the mechanical properties, histomorphometric analysis, and 3-dimensional ultrastructure of the cells using a rat rotator cuff repair model. Twenty-four adult Sprague-Dawley (SD) rats underwent complete cuff tear and subsequent repair of the supraspinatus tendon. The repaired tendon-bone interface was evaluated at 4, 8, and 12 weeks after surgery. At each time point, shoulders underwent micro-computed tomography scanning and biomechanical testing (N = 6), conventional histology and histomorphometric analysis (N = 6), and ultrastructural analysis with focused ion beam/scanning electron microscope (FIB/SEM) tomography (N = 4). We demonstrated that the cellular distribution between the repaired tendon and bone at 12 weeks after surgery bore similarities to the normal tendon insertion. However, the ultrastructure of the cells at any time point had a different morphology than those of the normal tendon insertion. These morphological differences affect the healing process, partly contributing to re-tearing at the repair site. These results may facilitate future studies of the regeneration of a normal tendon insertion.

A rotator cuff (RC) tear is a common soft tissue injury of the shoulder joint. Although surgical repair has become a primary treatment for RC tears, the failure rate of RC repair ranges from 20–70%, and most failures require surgical revision^{1–4}. The repaired tendon-bone interface has been identified as a mechanical weak point, which may contribute to re-tearing^{5,6}.

A normal tendon insertion attaches to the bone via fibrocartilage tissue, which consists of four zones: tendon, fibrocartilage, mineralised cartilage, and bone^{7,8}. These structures functionally transfer the stress between dissimilar materials⁹. Transitions from mineralised cartilage to tendon are gradual and continuous, and there are no clearly-defined boundaries between the zones, even on an ultrastructural level¹⁰. Moreover, the transition zone, composed of mineralised cartilage and fibrocartilage, acts as a shock absorber by reducing the stiffness gradient between solid tissue (bone) and elastic tissue (tendon)¹¹. These structures also contribute to the reduction in the tendon angulation that is necessary to prevent further shear stress¹².

In contrast, repaired tendon anchors to the bone via fibro-vascular tissue; a fibrocartilaginous transition is rarely seen. The interface between the repaired tendon and bone has been found to be intermediated with disorganised scar tissue with type III collagen; these are gradually replaced with type I collagen without the type II form¹³. Overall, this indicates a poor healing response to injury, with only partial recreation of the normal tendon insertion¹⁴.

However, many factors affecting the healing process at the tendon-bone interface remain unknown. Therefore, the differences between the repaired tendon-bone interface and a normal tendon insertion need to be clarified using innovative analysis.

¹Division of Microscopic and Development Anatomy, Department of Anatomy, Kurume University School of Medicine, Kurume, 830-0011, Japan. ²Department of Orthopaedic surgery, Kurume University School of Medicine, Kurume, 830-0011, Japan. Correspondence and requests for materials should be addressed to T.K. (email: tomochan@med.kurume-u.ac.jp)

	Ultimate load-to-failure (N)	Ultimate stress (Mpa)	Linear stiffness (N/mm)	Cross Sectional Area (mm ²)	Young's modulus (Mpa)	Bone Mineral Density (mg/cm ³)
Normal tendon insertion	34.6 ± 3.5 ^b	4.7 ± 0.7 ^{b,c,d}	61.5 ± 7.3 ^{b,c,d}	7.2 ± 0.5	20.0 ± 1.4 ^{b,c,d}	672.8 ± 19.5
4 weeks	17.2 ± 3.2	1.4 ± 0.5	11.1 ± 2.0	17.9 ± 4.5 ^a	2.1 ± 1.0	648.6 ± 23.1
8 weeks	26.3 ± 1.6 ^b	1.5 ± 0.1	21.5 ± 2.4 ^b	18.0 ± 2.0 ^a	3.0 ± 0.3	740.6 ± 2.7 ^{a,b}
12 weeks	36.5 ± 7.7	1.7 ± 0.5	21.3 ± 5.2	23.0 ± 2.4 ^a	3.8 ± 1.1	774.2 ± 8.9 ^{a,b,c}

Table 1. Mechanical properties and bone mineral density. All values are mean ± standard error. Significant difference relative to ^aNormal tendon insertion and ^b4 weeks, ^c8 weeks, and ^d12 weeks after rotator cuff repair; $p < 0.05$.

In this study, we analysed the histomorphometric differences between the normal tendon insertion and the repaired tendon-bone interface after surgery, including the cellular distribution and 3-dimensional (3D) ultrastructure of the cells, using a rat RC repair model. Differences in the mechanical properties, amount of chondroid formation, and maturation of collagen bundles were also examined.

Results

Mechanical properties and bone mineral density. During the biomechanical testing, all specimens in the repaired group failed at the tendon-bone interface. In contrast, 5 of 6 specimens in the control group failed at the humeral head avulsion, while only one specimen failed at the supraspinatus tendon insertion site. The ultimate load-to-failure increased at each time point from 4 weeks to 12 weeks after surgery (4W: 17.2 ± 3.2 N, 8W: 26.3 ± 1.6 N, 12W: 36.5 ± 7.7 N). The linear stiffness (Normal: 61.5 ± 7.3 N/mm, 4W: 11.1 ± 2.0 N/mm, 8W: 21.5 ± 2.4 N/mm, 12W: 21.3 ± 5.2 N/mm) was significantly greater at the normal insertion compared to the repaired tendon-bone interface at all time points after surgery. Cross sectional area (Normal: 7.2 ± 0.5 mm², 4W: 17.9 ± 4.5 mm², 8W: 18.0 ± 2.0 mm², 12W: 23.0 ± 2.4 mm²) was significantly smaller at the normal insertion compared to the repaired tendon-bone interface at any time point after surgery. Ultimate stress (Normal: 4.7 ± 1.7 MPa, 4W: 1.4 ± 0.5 MPa, 8W: 1.5 ± 0.1 MPa, 12W: 1.7 ± 0.5 MPa) and Young's modulus (Normal: 20.0 ± 1.4 MPa, 4W: 2.1 ± 1.0 MPa, 8W: 3.0 ± 0.3 MPa, 12W: 3.8 ± 1.1 MPa) were significantly greater at the normal insertion compared to the repaired tendon-bone interface at any time point after surgery. Bone mineral density (BMD) increased significantly at each time point from 4 weeks to 12 weeks (4W: 648.6 ± 23.1 mg/cm³, 8W: 740.6 ± 2.7 mg/cm³, 12W: 774.2 ± 8.9 mg/cm³) and was significantly greater at the normal insertion (672.8 ± 19.5 mg/cm³) compared to the repaired tendon-bone interface at any time point. These data are summarised in Table 1. The cross sectional area displayed a significant positive correlation with BMD ($r = 0.62$, $p < 0.05$) (Supplementary Figure S1). Other mechanical properties (ultimate load-to-failure, linear stiffness, ultimate stress, and Young's modulus) were not significantly correlated with BMD.

Histology. At the normal supraspinatus tendon insertion, each layer of the four zones (tendon, fibrocartilage, mineralised fibrocartilage, and bone) was observed. In particular, the boundaries between the mineralised fibrocartilage and the bone were evident. Although the boundaries between the fibrocartilage and mineralised fibrocartilage were not evident, the nuclei of the fibrocartilage could be distinguished from those of the mineralised fibrocartilage. Fibrocartilage and mineralised fibrocartilage were located in a columnar formation; simultaneously, matured collagen bundles were running between these cells (Fig. 1a). At 4 weeks after surgery, fibrovascular tissue intervened between the repaired tendon and bone, and inflammatory cells were rarely seen between the repaired tendon and the bone. The cellular arrangement and collagen organization were immature compared to 8 and 12 weeks after surgery. Most of the nuclei of these cells were spindle-shaped (Fig. 1b). The perforating fibres between the tendon and bone were immature (Fig. 1c). At 8 weeks after surgery, a chondroid cell layer was observed between the repaired tendon and the bone. At this time point, the collagen organization and cellular arrangement had become more organized compared to 4 weeks. Additionally, perforating fibres to the bone were observed (Fig. 1d). At 12 weeks post-surgery, the collagen organization and cellular arrangement had become even more organized compared to 8 weeks (Fig. 1e); the number of perforating fibres also increased (Fig. 1f). In particular, chondroid cells could be observed on the articular side. However, the entire morphology of each cell could not be observed with conventional histology.

Metachromasia. The fraction of fibrocartilage area between the repaired tendon and the bone was analysed using safranin O staining. The fraction of fibrocartilage area was significantly greater at 8 and 12 weeks compared to 4 weeks. However, there were no significant differences between 8 and 12 weeks (4W: 2.1 ± 0.4%, 8W: 21.3 ± 3.8%, 12W: 24.3 ± 2.8%). The fraction of fibrocartilage area at the normal insertion (9.3 ± 1.7%) was greater compared to the repaired tendon-bone interface at 4 weeks after surgery; there were no significant differences between the normal insertion and the repaired tendon-bone interface at 8 or 12 weeks (Fig. 2a).

Collagen organization. Collagen organization at the tendon attachment sites was analysed using picrosirius red staining. The collagen birefringence was as follows: 4W, 29.0 ± 1.4 grey scale units; 8W, 60.8 ± 2.4 grey scale units; and 12W, 84.8 ± 3.0 grey scale units. Birefringence increased significantly at each time point from 4 weeks to 12 weeks. However, it was significantly greater at the normal insertion (109. ± 5.5 grey scale units) compared to the repaired tendon-bone interface at any time point (Fig. 2b).

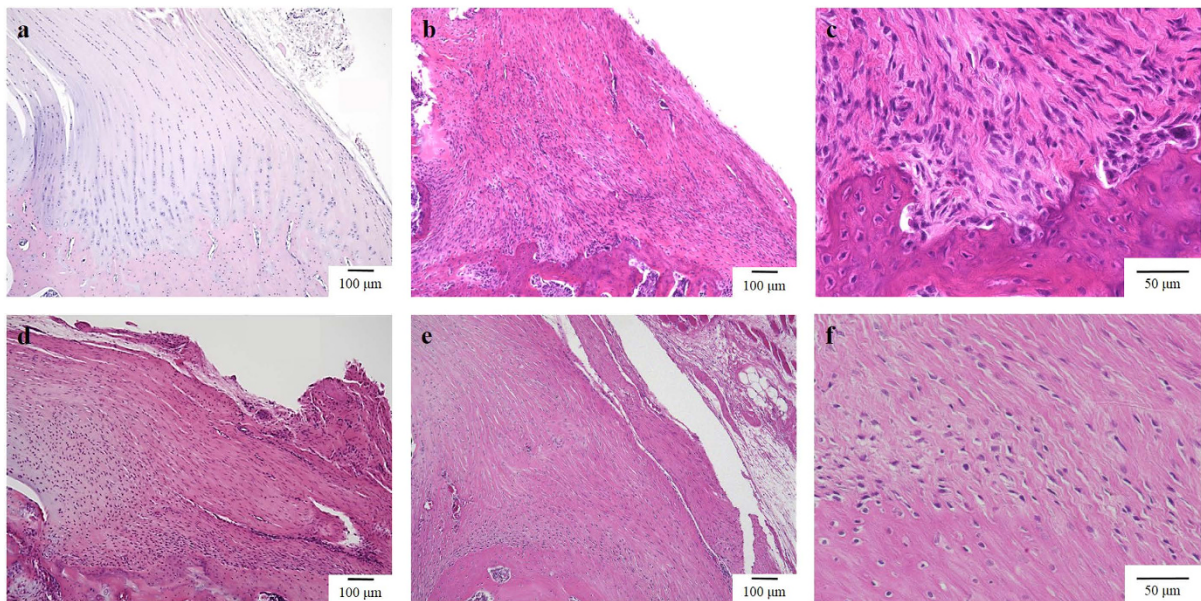

Figure 1. Histology of the tendon attachment site in a normal control specimen (a) $\times 100$), and specimens from the rat rotator cuff repair model at 4 weeks (b) $\times 100$) (c) $\times 400$), 8 weeks (d) $\times 100$), and 12 weeks (e) $\times 100$) (f) $\times 400$) post-surgery. At 12 weeks post-surgery, chondroid cells could be observed on the articular side. However, the entire shape of each cell could not be observed with light microscopy.

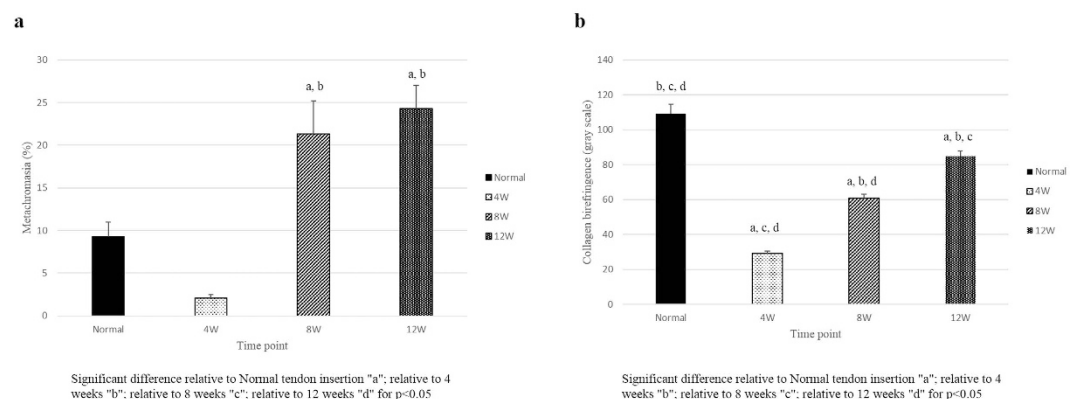

Figure 2. (a) Histogram showing metachromasia in the normal control and rotator cuff repair model at each time point post-surgery. Error bars represent the standard error. (b) Histogram showing collagen organization in the normal control and rotator cuff repair model at each time point post-surgery. Error bars represent the standard error.

Analysis of cellular distribution. Observation of the cellular distribution in the bone baseline area showed decreasing total cell numbers at each time point. As shown in Fig. 3a, at 4 weeks post-surgery, the number of cells (y-axis) increased until approximately $200\ \mu\text{m}$ from the bone baseline (x-axis), and was maintained at approximately 130 cells every $50\ \mu\text{m}$ for the remaining distances. However, at 8 weeks post-surgery, the number of cells decreased until a distance of approximately $200\ \mu\text{m}$ and was maintained at approximately 80 cells every $50\ \mu\text{m}$ after this distance. At 12 weeks post-surgery, there was no difference in the number of cells at each distance compared to that of the normal insertion. Similarly, observation of the cellular distribution in the tendon insertion area showed a decreasing number of cells at each time point. As depicted in Fig. 3b, at 4 weeks post-surgery the number of cells at each distance from the articular edge was maintained at approximately 40 cells every $50\ \mu\text{m}$. At 8 weeks post-surgery, the number decreased until $200\ \mu\text{m}$, but was maintained at approximately 20 cells every $50\ \mu\text{m}$ beyond this distance. At 12 weeks post-surgery, the number of cells at each distance was similar to that of the normal insertion, and the cell number varied with distance more than it did at 4 and 8 weeks. The number of cells at both sides of the tendon edge was greater than the number in the central portion of the insertion.

Ultrastructural analysis using focused ion beam/scanning electron microscope (FIB/SEM) tomography. In the control specimens, most of the cells at the supraspinatus tendon insertion were

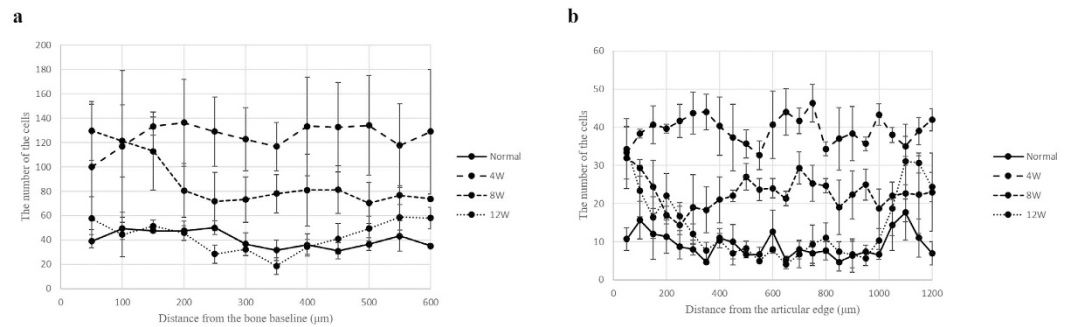

Figure 3. (a) Histogram showing the cellular distribution in the bone baseline area. Error bars represent the standard error. At 12 weeks post-surgery, there was no difference between the number of cells in the repaired tendon-bone interface and the normal insertion. (b) Histogram showing the cellular distribution in the tendon insertion area. Error bars represent the standard error. At 12 weeks post-surgery, the number of cells at the repaired tendon-bone interface was almost similar to that of the normal insertion.

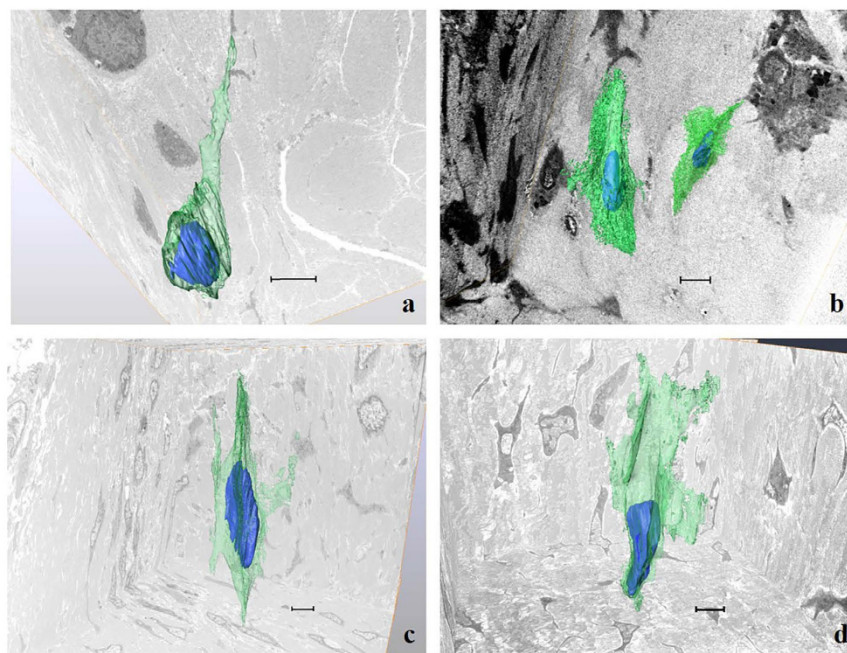

Figure 4. 3D reconstructed images of the cells at the tendon attachment site of the normal control (a), at 4 weeks (b), 8 weeks (c), and 12 weeks (d) post-surgery. Scale bar represents 5 μm . The cellular ultrastructure of the tendon-bone interface at all time points after rotator cuff repair is different from that of the normal tendon insertion. (blue: cell nucleus; green: cell cytoplasm).

chondroid-shaped. These cells were located between mature collagen bundles and arranged with their cell processes parallel to the bundles. 3D-reconstructed images showed that the processes of these cells were oriented in the same direction as the adjacent collagen bundles. No cell-to-cell connections via the processes were observed (Fig. 4a). At 4 weeks after surgery, apparent boundaries separating the fibro-vascular tissue from the bone were observed. Most of these cells were ellipsoidal in shape. However, some of the cells passed their processes over the interface between the fibro-vascular tissue and bone (Fig. 4b). At 8 weeks after surgery, the cells at the tendon attachment site were located between the mature collagen bundles. Most of the cells were ellipsoidal in shape and irregularly extended their cell processes, contacting each other (Fig. 4c). At 12 weeks after surgery, most of the cells were ellipsoidal, and their cellular processes were more regularly extended in a consistent direction compared to the cells at 4 and 8 weeks. In addition, the cellular processes were broader and flattened compared to those at 4 weeks, 8 weeks, and the normal insertion (Fig. 4d).

Discussion

The present study investigated the initial healing process at the tendon-bone interface following RC repair by integrating various evaluation techniques. We demonstrated that the cellular distribution at the repaired insertion

site becomes similar to the normal tendon insertion at 12 weeks after surgery, although the ultrastructure of the cells is quite different between the repaired and control groups at all time points after surgery.

First, we examined the repaired tendon-bone interface using conventional methods (mechanical properties, H&E, safranin O, and picrosirius red staining). These analyses demonstrated that the ultimate load-to-failure increased with time post-surgery in a manner that was dependent on the cross sectional area. The ultimate load-to-failure was equivalent between the control and repaired specimens at 8 and 12 weeks, though most control specimens failed at the humeral head rather than the tendon insertion. In contrast, linear stiffness, ultimate stress, and Young's modulus did not reach the values of the normal tendon insertion by 12 weeks post-surgery. Thus, post-surgical mechanical properties could not fully recover to those of a normal tendon insertion, even after 12 weeks. These findings are consistent with previous studies^{15–19}. In addition, the formation of fibrocartilage (data from safranin O staining) and the collagen organization (data from picrosirius red staining) at 12 weeks after surgery were not equivalent to the normal tendon insertion. The formation of fibrocartilage and collagen organization in this study are similar to the results of previous reports of repaired tendon-bone interfaces up to 8 weeks after surgery^{16,19–23}.

Since cellular distribution is an important factor for re-establishing a normal tendon insertion, we examined the cellularity at the repaired tendon-bone interface. Our data showed that the number of cells between the repaired tendon and bone at 4 weeks after surgery initially increased; at 12 weeks after surgery, this number decreased to that of the normal tendon insertion. The number of the cells close to the frontline of the mineralization was larger than the number of cells in the tendon substance. In addition, the number of cells on both sides of the intervening tissue was larger than the number in the mid-portion area. Eventually, the cellular distribution at 12 weeks post-surgery almost mirrored that of the normal tendon insertion; the cells were located in a columnar formation.

Numerous histological analyses of tendon-to-bone healing have been performed in previous studies^{6,13,20,21,24–35}. However, it was impossible to analyse the 3D ultrastructure of the cells between the tendon and bone after surgery at the transmission electron microscopic level. The advent of FIB/SEM tomography is revolutionary in its ability to analyse the 3D ultrastructure of cells with the high resolution of a transmission electron microscope^{10,36–40}. Utilizing this method, we successfully determined the 3D ultrastructure of the cells between the repaired tendon and bone, and then correlated the whole ultrastructure of the cells with collagen bundles.

In the 3D ultrastructure, most of the cells at the normal tendon insertion were chondroid-shaped and had a few cell processes, which were oriented in the same direction as the adjacent collagen bundles, as previously reported¹⁰. These cells were also located between mature collagen bundles, and their cell processes were spindle-shaped. In contrast, after RC repair, the cells became ellipsoidal in shape; they possessed many cell processes, which were irregularly extended and in contact with each other. These cell processes were also broad and flat. As a result, even at 12 weeks after surgery, most of the cells between the repaired tendon and bone were different from the cells at the normal tendon insertion. Previously, we described the development of the normal tendon insertion using FIB/SEM tomography⁴⁰ and revealed that the morphology of the cells was drastically transformed at 4 weeks post birth. Comparing the tendon-to-bone healing after surgery with the development of the normal tendon insertion, the process of transformation of the cells at the tendon attachment site is also different. These results strongly suggest that these morphological differences greatly affect the healing process, partly contributing to re-tearing at the repaired site.

In the present study, the cross sectional area and BMD were positively correlated. Previous studies have shown that the application of various factors for bone regeneration could affect the ultimate load-to-failure between the repaired tendon and bone^{41–44} our data are consistent with these reports. These phenomena indicate that the mineralisation activity on the bone side could influence the production of the intervening tissue between the repaired tendon and bone. On the contrary, other factors (ultimate load-to-failure, ultimate stress, linear stiffness, and Young's modulus) were not significantly affected by BMD, indicating that activity at the bone side did not affect the maturation of the intervening tissue (in particular, organization of the collagen bundles) between the repaired tendon and bone. The influence of the biological environment at the bone on the regeneration of the repaired insertion remains to be clarified.

Although the presence of perforating fibres between repaired tendons and bones has been reported, the production process of these fibres has not been clarified^{6,9,13}. In the present study, perforating fibres were seen at 4 weeks after surgery using FIB/SEM tomography, and we detected cells passing over the interface between the fibro-vascular tissue and the bone at the repaired site, possibly associated with the establishment of the perforating fibres. The perforating fibres produced by these cells could play a crucial role in the regeneration of the tendon-bone interface.

This study has several limitations. First, the findings obtained from these data may differ from those involving human subjects. Although rat RC repair has been utilised as a standard model to evaluate tendon-to-bone healing following RC repair, and previous reports have shown that the rat shoulder closely approximates the human shoulder in terms of anatomy⁴⁵, we must keep these differences in mind before applying these data clinically. Second, the sample size was limited. The mechanical analysis largely served to investigate the validity of the study design. We determined that the sample size was appropriate based on the statistically significant differences in the mechanical properties. In the histomorphometric analyses, including metachromasia, collagen organization, and cellular distribution, we present these results with an emphasis on the histological tendencies rather than statistical differences. We believe that these histomorphometric data are pertinent for clarifying tendon-to-bone healing. Further studies with larger sample sizes are required to quantitatively verify the histological changes involving the repaired tendon-bone interface. Third, we used qualitative rather than quantitative analysis for the 3D ultrastructural analyses. Although FIB/SEM tomography has a higher resolution than conventional histology with light microscopy, the area of acquisition with FIB/SEM tomography was small to analyse quantitatively. Thus, further studies are necessary to perform a quantitative analysis with the resolution of an electron microscope. Finally,

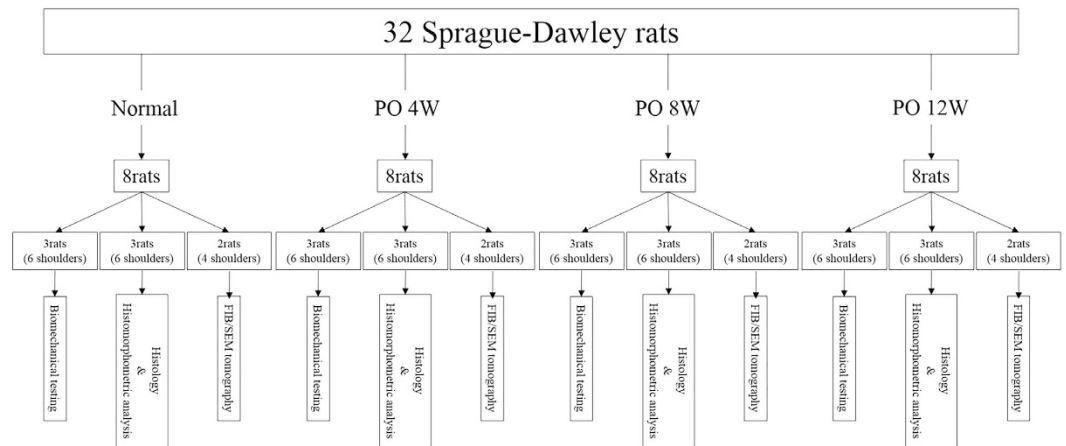

Figure 5. Flow diagram of the study design, illustrating how the rats were divided into groups for the three time points and the control group.

this study is a comparative study of the initial tendon-to-bone healing following RC repair using a rat model. Therefore, we did not utilize any applications to accelerate or regenerate the tendon-bone interface. However, we believe our findings benefit future studies that intend to evaluate tendon-to-bone healing utilising various applications.

In summary, our study describes the initial healing process between the repaired tendon and bone after RC surgical repair. The cellular distribution between the repaired tendon and bone at 12 weeks was similar to that of a normal tendon insertion. However, the 3D ultrastructure of the cells was completely different from that of the normal tendon insertion. This information may facilitate upcoming studies on the regeneration of a normal tendon insertion. Further studies are necessary to clarify the natural healing process between repaired tendons and bones, in order to regenerate a normal tendon insertion between these structures.

Materials and Methods

Study Design. All experiments were performed in accordance with the National Institutes of Health Guidelines for animal research. This study was approved by the ethics review board of the Kurume University Animal Care Centre. Thirty-two adult Sprague-Dawley (SD) rats (mean body weight, 429.4 ± 72.9 g) were used in this study: 24 rats underwent complete cuff tear and subsequent repair of the supraspinatus tendon, and 8 served as normal controls. The repaired supraspinatus tendon-bone interface was evaluated at 4, 8, and 12 weeks after surgery. At each time point, 6 shoulders underwent micro-computed tomography (CT) scanning and biomechanical testing to evaluate their bone mineral density (BMD) and mechanical properties. Six shoulders were subjected to conventional histology and histomorphometric analysis using haematoxylin and eosin (H&E), safranin O, and picosirius red staining. The remaining 4 shoulders underwent ultrastructural analysis using FIB/SEM tomography. The supraspinatus tendon insertions of 8 age-matched adult SD rats were used as normal controls (Fig. 5).

RC repair model. Each rat was anaesthetized with isoflurane under high flow oxygen, and supraspinatus tendon repair was subsequently performed. A midline skin incision was made and the subcutaneous tissues were divided. After the deltoid was divided to expose the shoulder joint, the supraspinatus tendon insertion was excised at the bone attachment site with a #11 scalpel blade. A suture was passed through the free end of the supraspinatus tendon using the Krackow technique. Using a 0.5-mm drill bit, the remaining normal tendon insertions were debrided. Two small bone tunnels for pull-out were created from the bone attachment site to the greater tuberosity; the sutures were pulled out to the bone tunnels and firmly secured to the lateral cortex under suitable pressure. The wound was then closed in layers. The animals were allowed to move freely in their cages after the operation (Fig. 6a).

Bone mineral density using micro-computed tomography. The BMD of the supraspinatus tendon attachment site in the humerus was assessed using micro-CT (R-mCT2, Rigaku Corporation, Japan); at each time point, 6 specimens underwent micro-CT before biomechanical testing. All specimens were tested immediately after sacrifice. Soft tissues over the humerus were removed except for the repaired supraspinatus tendon-humerus complex. The sutures that had been used to fix the repaired tendon to the bone were cut before testing. The repaired tendon was secured in a screw grip using sandpaper and ethyl cyanoacrylate. Micro-CT was performed on the day of sacrifice, with the specimens in saline. Each sample was placed in the holder and scanned at 90 kV and 160 μ A. Phantom images of a bone reference material were also acquired for calibration. The acquired images were analysed with BMD analysis software (TRI/3D-BON, Ratoc System Engineering CO, Japan). The images were thresholded 5 mm from the proximal end of the humerus head (Supplementary Figure S2a). The bone volume (BV) is the total number of thresholded bone voxels within the total volume (TV) of the volume of interest (VOI). After thresholding, the total bone mineral content, BV fraction (BV/TV), and BMD were calculated for

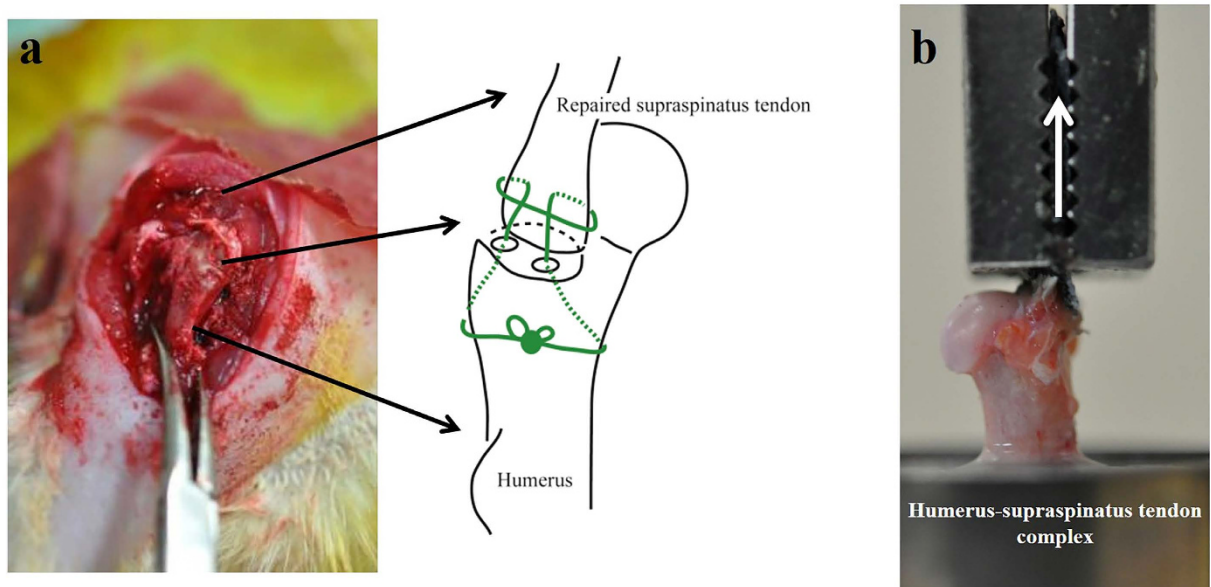

Figure 6. (a) Photographs and scheme showing the supraspinatus tendon repair conducted on a rat shoulder. (b) Photographs showing the mechanical testing. The repaired tendon-humerus complex was positioned to allow tensile loading in the longitudinal direction of the repaired tendon-humerus interface.

the VOI at the supraspinatus tendon attachment site. For analysis of the bone mineral, the threshold was set to 350 Hounsfield units. Each specimen immediately underwent biomechanical testing after scanning.

Biomechanical testing. Following micro-CT scanning, the specimens were placed into a tensile testing machine (TENSILON RTE-1210; Orientec) (Fig. 6b). The humerus was secured in a custom-designed pod using a capping compound^{46,47}. The repaired tendon-humerus complex was positioned to allow tensile loading in the longitudinal direction of the repaired tendon-humerus interface. The specimens were preloaded to 0.1 N for 5 minutes, followed by 5 cycles of loading and unloading at a cross head speed of 5 mm/min, and then loaded to failure at a rate of 1 mm/min; the mechanical properties were then calculated. Failure modes were recorded for each specimen. Ultimate load-to-failure was recorded as the peak load before failure. Linear stiffness was calculated by determining the slope of the linear portion of the load-elongation curve. Ultimate stress was calculated by dividing the ultimate load-to-failure by the cross sectional area of the repaired tendon-bone interface, obtained from the axial section of the micro-CT image (Supplementary Figure S2b). Young's modulus was calculated by determining the slope of the linear portion of the stress-strain curve. The strain was calculated by dividing the elongation by the initial length obtained from the coronal section of the micro-CT image. This testing protocol was similar to that described previously^{20,21}.

Conventional histology and histomorphometric analysis. At each time point, the specimens were fixed in 10% buffered formalin and then decalcified with Kalkitox solution (Wako Pure Chemical Industries, Ltd., Osaka, Japan). Tissues were processed for paraffin embedding. Longitudinal sections with a thickness of 5 μ m at the centreline of the repaired tendon-bone interface were placed on glass slides and stained with H&E, safranin O, and picrosirius red. The specimens were visualized under a light microscope (BZ-X710; Keyence, Osaka, Japan) and a polarized light microscope (OLYMPUS BX50; OLYMPUS, Tokyo, Japan), and photomicrographs were obtained.

Metachromasia. The fibrocartilage areas at the tendon attachment sites were analysed using safranin O staining. Six slides for each time point were randomly selected, and the images were obtained at 4 \times magnification. The fibrocartilage areas were carefully outlined and measured using ImageJ software (NIH, Bethesda, MD). All images were analysed in a blinded fashion by two independent investigators. For the normal control samples, a total of 4 photomicrographs were taken and analysed, given the limited sample size.

Collagen organization. Collagen organization at the tendon attachment sites was analysed using picrosirius red staining^{15,16,21,22,48}. At each time point, 5 glass slides were randomly selected for semi-quantitative analysis; 3 photomicrographs were taken at 100 \times magnification for each slide. A total of 45 photomicrographs (15 photomicrographs at each time point) at the tendon attachment site after surgery were digitized (8-bit) using ImageJ software at a resolution of 1360 \times 1024 pixels. For the normal control group, 5 photomicrographs were taken and analysed, because the normal supraspinatus tendon insertions were much smaller compared to the repaired tendon-bone interfaces after surgery.

Analysis of cellular distribution. For cellular distribution analysis, 3 glass slides were randomly selected from each time point, and photomicrographs were taken at 10× magnification. The whole image of the normal tendon insertion or repaired tendon-bone interface was trimmed to 2 areas: 1) bone baseline area, and 2) tendon insertion area. To determine the bone baseline area, the boundary between the bone and mineralised cartilage layer was manually plotted, and a fitted line (bone baseline) was made. Utilising this as the bottom line, a square image of 1000 × 1000 pixels was trimmed. To determine the tendon insertion area, the articular edge and bone baseline were plotted, and a fitted line was similarly made. By employing these lines as the width and height, a rectangular image of 1920 × 266 pixels was trimmed. Following this, the nuclei of the cells were manually thresholded, and the centroid of each cell was calculated (Supplementary Figure S3). All calculated data were sorted by their distance from the base line at every 50 μm (1: from bone baseline, 2: from articular edge); a histogram was created for the number of cells (y-axis) versus the distance from the base line (x-axis), and each time point was compared in terms of this cellular distribution (Fig. 3a,b).

Ultrastructural analysis using FIB/SEM tomography. The ultrastructure of the cells at each time point was analysed using FIB/SEM tomography, a new scanning electron microscopy method^{10,36–40}. For each time point, rats were anaesthetised with diethyl ether and sodium pentobarbital, which was transcatheterially perfused through the left ventricle with heparin-containing saline, and then fixed in half Karnovsky solution (2% paraformaldehyde, 2.5% glutaraldehyde, 2 mM CaCl₂ in a 0.1 M cacodylate buffer). After perfusion, the repaired tendon-humerus complexes were further immersed in the same fixative. After decalcification, the specimens were cut and further fixed with ferrocyanate and 1% osmium tetroxide (OsO₄). Subsequently, the specimens were treated with 1% thiocarbohydrazide and were then immersed in a 1% OsO₄ solution. For en bloc staining, the specimens were immersed in a solution of 4% uranyl acetate solution overnight and washed with distilled water. The specimens were further stained with Walton's lead aspartate solution and dehydrated with a graded ethanol series, infiltrated with an epoxy resin mixture, and polymerised at 60 °C for 72 h. The surface of each embedded specimen was exposed with a diamond knife, and the resin blocks were trimmed and placed on an appropriate holder. Each specimen was fixed to the stage of the FIB/SEM machinery (Quanta 3DFEG; FEI, Hillsboro, OR, USA). Serial images of the block face were acquired by repeated cycles of sample surface milling using a focused gallium ion beam (milling step: 100 nm, 700 cycles) and by image acquisition using SEM as a compositional contrast image from secondary electrons (landing energy, 2.5 keV). The reconstructed images covered the supraspinatus tendon insertion or repaired tendon-attachment site to the bone. Approximately 700 block face images could be obtained per specimen. The morphology of the cells was evaluated after 3D reconstruction using Amira 5.5 software (FEI). The 3D morphology of the cells was extracted using a semi-manual procedure^{10,39,40}. Briefly, all image stacks were normalised using a histogram-based image filter, and a median filter was applied to prepare for threshold segmentation. The cellular regions were selected using the threshold method; irregular regions in the selected regions were manually removed.

Statistical analysis. Statistical analysis was performed using JMP version 11 (SAS Institute INC., Cary, NC). Data were expressed as the mean and standard error. The Kruskal-Wallis and Wilcoxon tests were used to evaluate the normal tendon insertion and repaired tendon-bone interface at each time point by comparing their BMD, mechanical properties, and histomorphometric values. The Spearman correlation rank test was used to evaluate the relationship between the mechanical properties and BMD. Differences with $p < 0.05$ were considered significant.

References

- Huijsmans, P. E. *et al.* Arthroscopic rotator cuff repair with double-row fixation. *J. Bone Joint Surg. Am.* **89**, 1248–1257 (2007).
- Galatz, L. M., Ball, C. M., Teefey, S. A., Middleton, W. D. & Yamaguchi, K. The outcome and repair integrity of completely arthroscopically repaired large and massive rotator cuff tears. *J. Bone Joint Surg. Am.* **86-A(2)**, 219–224 (2004).
- Oh, J. H. *et al.* Prognostic factors affecting anatomic outcome of rotator cuff repair and correlation with functional outcome. *Arthroscopy* **25**, 30–39 (2009).
- Yamaguchi, K. *et al.* The demographic and morphological features of rotator cuff disease. A comparison of asymptomatic and symptomatic shoulders. *J. Bone Joint Surg. Am.* **88**, 1699–1704 (2006).
- Thomopoulos, S., Genin, G. M. & Galatz, L. M. The development and morphogenesis of the tendon-to-bone insertion - what development can teach us about healing. *J. Musculoskelet. Neuronal. Interact.* **10**, 35–45 (2010).
- Rodeo, S. A., Arnoczky, S. P., Torzilli, P. A., Hidaka, C. & Warren, R. F. Tendon-healing in a bone tunnel. A biomechanical and histological study in the dog. *J. Bone Joint Surg. Am.* **75**, 1795–1803 (1993).
- Cooper, R. R. & Misol, S. Tendon and ligament insertion. A light and electron microscopic study. *J. Bone Joint Surg. Am.* **52**, 1–20 (1970).
- Benjamin, M., Evans, E. J. & Copp, L. The histology of tendon attachments to bone in man. *J. Anat.* **149**, 89–100 (1986).
- Lu, H. H. & Thomopoulos, S. Functional attachment of soft tissues to bone: development, healing, and tissue engineering. *Annu. Rev. Biomed. Eng.* **15**, 201–226 (2013).
- Kanazawa, T., Gotoh, M., Ohta, K., Shiba, N. & Nakamura, K. Novel characteristics of normal supraspinatus insertion in rats: an ultrastructural analysis using three-dimensional reconstruction using focused ion beam/scanning electron microscope tomography. *Muscles Ligaments Tendons J.* **4**, 182–187 (2014).
- Messner, K. Postnatal development of the cruciate ligament insertions in the rat knee. morphological evaluation and immunohistochemical study of collagens types I and II. *Acta Anat. (Basel)* **160**, 261–268 (1997).
- Schneider, H. Zur struktur der sehnenansatzzonen. *Z Anat Entwicklungsgesch* **119**, 431–456 (1956).
- Tabuchi, K., Soejima, T., Kanazawa, T., Noguchi, K. & Nagata, K. Chronological changes in the collagen-type composition at tendon-bone interface in rabbits. *Bone Joint Res.* **1**, 218–224 (2012).
- Thomopoulos, S. The localized expression of extracellular matrix components in healing tendon insertion sites: an *in situ* hybridization study. *J Orthop. Res.* **20**, 454–463 (2002).
- Hettrich, C. M. *et al.* The effect of mechanical load on tendon-to-bone healing in a rat model. *Am. J. Sports Med.* **42**, 1233–1241 (2014).
- Hettrich, C. M. *et al.* The effect of rhPTH on the healing of tendon to bone in a rat model. *J. Orthop. Res.* **30**, 769–774 (2011).

17. Galatz, L. M. *et al.* Delayed repair of tendon to bone injuries leads to decreased biomechanical properties and bone loss. *J. Orthop. Res.* **23**, 1441–1447 (2005).
18. Galatz, L. M. *et al.* Characteristics of the rat supraspinatus tendon during tendon-to-bone healing after acute injury. *J. Orthop. Res.* **24**, 541–550. (2006).
19. Zhao, S. *et al.* Effect of the Interposition of Calcium Phosphate Materials on Tendon-Bone Healing During Repair of Chronic Rotator Cuff Tear. *Am. J. Sports Med.* **42**, 1920–1929 (2014).
20. Gulotta, L. V., Kovacevic, D., Packer, J. D., Deng, X. H. & Rodeo, S. A. Bone marrow-derived mesenchymal stem cells transduced with scleraxis improve rotator cuff healing in a rat model. *Am. J. Sports Med.* **39**, 1282–1289 (2011).
21. Gulotta, L. V. *et al.* Application of bone marrow-derived mesenchymal stem cells in a rotator cuff repair model. *Am. J. Sports Med.* **37**, 2126–2133 (2009).
22. Hettrich, C. M., Rodeo, S. A., Hannafin, J. A., Ehteshami, K. & Shubin Stein, B. E. The effect of muscle paralysis using Botox on the healing of tendon to bone in a rat model. *J. Shoulder Elbow Surg.* **20**, 688–697 (2011).
23. Plate, J. F. *et al.* Advanced age diminishes tendon-to-bone healing in a rat model of rotator cuff repair. *Am. J. Sports Med.* **42**, 859–868 (2014).
24. Lovric, V. *et al.* Effects of demineralized bone matrix on tendon-bone healing in an intra-articular rodent model. *Am. J. Sports Med.* **40**, 2365–2374 (2012).
25. Mutsuzaki, H., Sakane, M., Nakajima, H. & Ochiai, N. Calcium phosphate-hybridised tendon graft to reduce bone-tunnel enlargement after ACL reconstruction in goats. *Knee* **19**, 455–460 (2011).
26. Li, Y. G., Wei, J. N., Lu, J., Wu, X. T. & Teng, G. J. Labeling and tracing of bone marrow mesenchymal stem cells for tendon-to-bone tunnel healing. *Knee Surg. Sports Traumatol. Arthrosc.* **19**, 2153–2158 (2011).
27. Mutsuzaki, H., Sakane, M., Hattori, S., Kobayashi, H. & Ochiai, N. Firm anchoring between a calcium phosphate-hybridized tendon and bone for anterior cruciate ligament reconstruction in a goat model. *Biomed. Mater.* **4**, 045013 (2009).
28. Thomopoulos, S., Mutsuzaki, H., Zaegel, M., Gelberman, R. H. & Silva, M. J. Alendronate prevents bone loss and improves tendon-to-bone repair strength in a canine model. *J. Orthop. Res.* **25**, 473–479 (2007).
29. Yamazaki, S., Yasuda, K., Tomita, F., Minami, A. & Tohyama, H. The effect of intraosseous graft length on tendon-bone healing in anterior cruciate ligament reconstruction using flexor tendon. *Knee Surg. Sports Traumatol. Arthrosc.* **14**, 1086–1093 (2006).
30. Kanazawa, T. *et al.* An immunohistological study of the integration at the bone-tendon interface after reconstruction of the anterior cruciate ligament in rabbits. *J. Bone Joint Surg. Br.* **88**, 682–687 (2006).
31. Ouyang, H. W., Goh, J. C. & Lee, E. H. Use of bone marrow stromal cells for tendon graft-to-bone healing: histological and immunohistochemical studies in a rabbit model. *Am. J. Sports Med.* **32**, 321–327 (2004).
32. Lim, J. K. *et al.* Enhancement of tendon graft osteointegration using mesenchymal stem cells in a rabbit model of anterior cruciate ligament reconstruction. *Arthroscopy* **20**, 899–910 (2004).
33. Yamazaki, S. The effect of graft-tunnel diameter disparity on intraosseous healing of the flexor tendon graft in anterior cruciate ligament reconstruction. *Am. J. Sports Med.* **30**, 498–505 (2002).
34. Yamakado, K. *et al.* The influence of mechanical stress on graft healing in a bone tunnel. *Arthroscopy* **18**, 82–90 (2002).
35. Goradia, V. K., Rochat, M. C., Grana, W. A., Rohrer, M. D. & Pradas, H. S. Tendon-to-bone healing of a semitendinosus tendon autograft used for ACL reconstruction in a sheep model. *Am. J. Knee Surg.* **13**, 143–151 (2000).
36. Ichimura, K. *et al.* Three-dimensional architecture of podocytes revealed by block-face scanning electron microscopy. *Sci. Rep.* **5**, 8993 (2015).
37. Ohta, K. *et al.* Beam deceleration for block-face scanning electron microscopy of embedded biological tissue. *Micron* **43**, 612–620 (2012).
38. Schneider, P., Meier, M., Wepf, R. & Muller, R. Serial FIB/SEM imaging for quantitative 3D assessment of the osteocyte lacuno-canalicular network. *Bone* **49**, 304–311 (2011).
39. Hirashima, S. *et al.* Anchoring structure of the calvarial periosteum revealed by focused ion beam/scanning electron microscope tomography. *Sci. Rep.* **5**, 17511 (2015).
40. Kanazawa, T., Gotoh, M., Ohta, K. & Nakamura, K. I. Three-dimensional ultrastructural analysis of development at the supraspinatus insertion by using focused ion beam/scanning electron microscope tomography in rats. *J. Orthop. Res.* **34**, 969–976 (2015).
41. Martinek, V. *et al.* Enhancement of tendon-bone integration of anterior cruciate ligament grafts with bone morphogenetic protein-2 gene transfer: a histological and biomechanical study. *J. Bone Joint Surg. Am.* **84-A**, 1123–1131 (2002).
42. Scott, A. R. Use of recombinant human bone morphogenetic protein-2 to enhance tendon healing in a bone tunnel. *Am. J. Sports Med.* **27**, 476–488 (1999).
43. Walsh, W. R. *et al.* Effects of low-intensity pulsed ultrasound on tendon-bone healing in an intra-articular sheep knee model. *Arthroscopy* **23**, 197–204 (2007).
44. Lipner, J. *et al.* *In vivo* evaluation of adipose-derived stromal cells delivered with a nanofiber scaffold for tendon-to-bone repair. *Tissue Eng. Part A* **21**, 2766–2774 (2015).
45. Soslowky, L. J., Carpenter, J. E., DeBano, C. M., Banerji, I. & Moalli, M. R. Development and use of an animal model for investigations on rotator cuff disease. *J. Shoulder Elbow Surg.* **5**, 383–392 (1996).
46. Honda, H. *et al.* Effects of lidocaine on torn rotator cuff tendons. *J. Orthop. Res.* (2016).
47. Nakamura, H. *et al.* Effects of corticosteroids and hyaluronic acid on torn rotator cuff tendons *in vitro* and in rats. *J. Orthop. Res.* **33**, 1523–1530 (2015).
48. Cohen, D. B., Kawamura, S., Ehteshami, J. R. & Rodeo, S. A. Indomethacin and celecoxib impair rotator cuff tendon-to-bone healing. *Am. J. Sports Med.* **34**, 362–369 (2006).

Acknowledgements

We thank Mr. Akinobu Togo for providing technical assistance. This study was supported by the Japan Society for the Promotion of Science (JSPS) KAKENHI 7305-24791573 [Grant-in-Aid for Young Scientists (B)].

Author Contributions

T.K. planned the study design, performed and analysed the mechanical and histological data, reconstructed the 3D images, and wrote the manuscript. M.G. supervised the study design and data analysis. K.O. supervised the analysis of the electron microscopy and 3D reconstruction. H.H., H.O. and H.S. constructed the rat rotator cuff repair model and supported data analysis. N.S. and K.-I.N. supervised the manuscript writing.

Additional Information

Supplementary information accompanies this paper at <http://www.nature.com/srep>

Competing financial interests: The authors declare no competing financial interests.

How to cite this article: Kanazawa, T. *et al.* Histomorphometric and ultrastructural analysis of the tendon-bone interface after rotator cuff repair in a rat model. *Sci. Rep.* **6**, 33800; doi: 10.1038/srep33800 (2016).



This work is licensed under a Creative Commons Attribution 4.0 International License. The images or other third party material in this article are included in the article's Creative Commons license, unless indicated otherwise in the credit line; if the material is not included under the Creative Commons license, users will need to obtain permission from the license holder to reproduce the material. To view a copy of this license, visit <http://creativecommons.org/licenses/by/4.0/>

© The Author(s) 2016