scientific reports

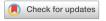

OPEN Reliability and accuracy of straightforward measurements for liver volume determination in ultrasound and computed tomography compared to real volumetry

D. Seppelt¹¹, M. L. Kromrey², T. Ittermann³, C. Kolb¹, A. Haubold¹, N. Kampfrath⁴, D. Fedders¹, P. Heiss⁵, S. Hoberück⁶, R. T. Hoffmann¹ & J. P. Kühn¹

To evaluate the suitability of volume index measurement (VI) by either ultrasound (US) or computed tomography (CT) for the assessment of liver volume. Fifty-nine patients, 21 women, with a mean age of 66.8 ± 12.6 years underwent US of the liver followed immediately by abdominal CT. In US and CT imaging dorsoventral, mediolateral and craniocaudal liver diameters in their maximum extensions were assessed by two observers. VI was calculated by multiplication of the diameters divided by a constant (3.6). The liver volume determined by a manual segmentation in CT ("true liver volume") served as gold standard. True liver volume and calculated VI determined by US and CT were compared using Bland–Altman analysis. Mean differences of VI between observers were - 34.7% (- 90.1%; 20.7%) for the US-based and 1.1% (-16.1%; 18.2%) for the CT-based technique, respectively. Liver volumes determined by semi-automated segmentation, US-based VI and CT-based VI, were as follows: 1.500 ± 347cm³; 863 ± 371cm³; 1.509 ± 432cm³. Results showed a great discrepancy between US-based VI and true liver volume with a mean bias of 58.3 ± 66.9%, and high agreement between CT-based VI and true liver volume with a low mean difference of 4.4 ± 28.3%. Volume index based on CT diameters is a reliable, fast and simple approach for estimating liver volume and can therefore be recommended for clinical practice. The usage of US-based volume index for assessment of liver volume should not be used due to its low accuracy of US in measurement of liver diameters.

An accurate assessment of liver size and volume plays an important role in the clinical routine. The actual size of the liver correlates very well with body size and lifestyle factors like alcohol consumption¹. An increase in liver size constitutes a decisive indicator for different liver pathologies like fatty liver disease or steatohepatitis. In addition, monitoring the course of liver size is used for the evaluation of treatment success^{2,3}. This may in particular play a role in the evaluation of the course of disease of infections such as mononucleosis⁴ or in the evaluation of changes in the context of dietary food conversions⁵. Estimating liver volume is also crucial for effective surgical planning^{6,7}, necessary for interventional therapy, e.g. selective internal radiation therapy (SIRT), as well as for the evaluation of liver hypertrophy after portal vein embolization or split liver approach. In addition, the liver size and its change can be used for preoperative monitoring to reduce the risk of liver failure and postoperative complications⁸.

¹Institute and Policlinic for Diagnostic and Interventional Radiology, University Hospital Carl-Gustav-Carus, TU Dresden, Fetscherstrasse 74, 01307 Dresden, Germany. ²Department of Diagnostic Radiology and Neuroradiology, University Medicine Greifswald, Greifswald, Germany. ³Institute for Community Medicine, University Medicine Greifswald, Greifswald, Germany. ⁴Medical Department I, University Hospital Carl-Gustav-Carus, TU, Dresden, Germany. ⁵Department of Diagnostic Radiology, University Medical Center Regensburg, Regensburg, Germany. ⁶Department of Nuclear Medicine, Dresden University Hospital, Dresden, Germany. [⊠]email: danilo.seppelt@uniklinikum-dresden.de

There are several methods available for assessing liver size. Although in clinical routine examinations liver size is approximated by percussion and auscultation, these techniques do not provide reliable information about the actual liver volume^{9,10} with nearly half of normal sized livers classified as enlarged and vice versa¹¹. Apart from these unreliable clinical investigations, the size of the liver can be estimated by imaging techniques like ultrasound (US), computed tomography (CT) and magnetic resonance imaging (MRI). Their availability, costs and investigation times vary notably.

To date accuracy of volumetry of the liver using cross-sectional imaging has been validated in many studies^{12,13} and it is seen as gold standard for liver volume assessment. However, aside from the investigation itself, the volumetric post-processing with often manually performed organ segmentation is time-consuming and the necessary technical equipment is frequently not available¹⁴.

As an alternative to liver volumetry, volume indices based on simple maximum diameter measurements in all three planes on cross-sectional imaging can estimate the liver size¹⁵. Previous investigations demonstrated an excellent agreement between VI determined by MRI and true liver volume¹⁵. Likewise, ultrasound, as a fast and inexpensive method with real-time imaging and high availability in clinical settings, may also be suited for evaluation of liver diameters, especially if frequent controls at short intervals are necessary to monitor the development of liver changes.

Therefore, the purpose of this study was to investigate the suitability of volume indices based on either US or CT to determine liver volume in clinical routine.

Material and methods

Study population. Between June 2017 and August 2018, 66 patients (38 men and 22 women, mean age 66.8 ± 12.6 years, range 19–88 years, 6 exclusions) underwent a clinically indicated CT scan of the liver as well as ultrasonography.

The Ethics Committee of the University of Dresden approved the prospective study and it conforms to the Declaration of Helsinki. Written informed consent was obtained from all study participants.

The decisive inclusion criterion was a complete image of the liver within an examination phase of the CT scan. Patients were not selected at baseline for morphological or anatomical liver changes in order to achieve the greatest possible variation in liver size in the study group. One exclusion criterion for patients was poor conditions for ultrasound examination, such as inadequate inspiration compliance, which resulted in the edges of the liver not being fully visible (6 patients). Other exclusion criteria were the infeasibility of an ultrasound examination because of medical reasons or because an ultrasound examination would have led to an unacceptable delay in therapy.

Patients' age, height, weight and Body Mass Index (BMI), as well as liver-specific laboratory data (alanine aminotransferase (ALAT), aspartate aminotransferase (ASAT), gamma-glutamyl transferase (GGT), bilirubin and platelet count) were collected from the electronic database and correlated with the volumetric results. The thickness of subcutaneous fat tissue in CT was measured in each patient, correlating to the region in which the ultrasound was performed. Fibrosis-4 score (FIB-4) was determined in order to draw conclusions about the degree of fibrosis of the liver¹⁶ as follows¹⁷:

$$FIB - 4 \text{ Score} = (Age * AST) / (Platelets * \sqrt{(ALT)}).$$

Image acquisition. The ultrasound examination was carried out directly before CT scan and thus before application of oral contrast agent. Ultrasound examinations were performed with a convex transducer (5 GHz) of the ultrasonic device (Phillips Affiniti 50G, Philips Healthcare, Germany) in supine position by a trained radiology resident with 4 years experience. Additionally, 10 patients were examined by a trained specialist for internal medicine with 2 years of experience in ultrasonography. Both examiners were blinded to each other's measurements and to the results of the CT examination. Image acquisition was performed using subcostal and intercostal positions of the ultrasound probe. The measurements were standardized in strictly sagittal, coronal and transverse orientation to ensure the best possible comparability with the planes reconstructed in CT. Within the selected plane, the liver was fanned out in a structured manner by tilting and sliding while avoiding rotation of the ultrasound probe. Several measurements were taken within each orientation to ensure that the longest diameter could be determined at the level of the maximum transverse (mediolateral, USmaxML), sagittal (dorsoventral, USmaxDV) and coronal (craniocaudal, USmaxCC) diameter in all patients (Fig. 1).

In cases where a diameter could not be measured in a single ultrasound window, the measurements within one plane were combined using anatomical landmarks (portal vein or hepatic vein) and the measured diameters were added together. In all three dimensions, the borders of the liver had to be clearly visible. All measurements were carried out during apnea at the end of deep inspiration of the patient. This simplified reproducible detection of anatomic structures for the investigator and maintained the position for the patient during the measurement. Volume indices were calculated following the description above, using the formula:

indices were calculated following the description above, using the formation

Volume index (US) = (USmaxML \times USmaxDV \times USmaxCC)/3.6

as described by Roloff et al.¹⁵.

CT examinations were performed with a 128-slice CT scanner (Somatom Definition AS +, Siemens Healthcare, Germany) with a collimation of 128×0.6 mm and a gantry rotation time of 0.28 s. CT data were acquired in the caudocranial direction and within one breath hold. In all examinations, the liver was completely covered, regardless of whether intravenous contrast medium administration was necessary or in which contrast medium phase the liver was examined.. Image reconstruction was done in transverse slices with a thickness of 3 mm.

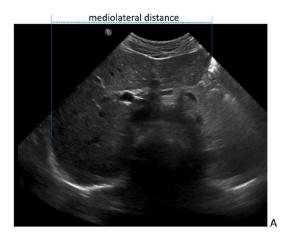

craniocaudal distance

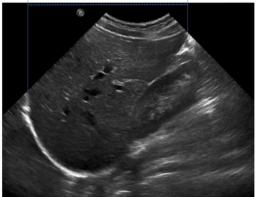

dorsoventral distance

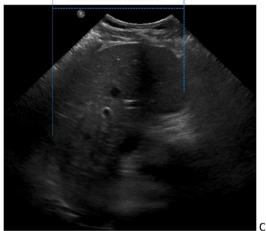

Figure 1. Example of a representative measurement of diameters in ultrasonography. Images were taken during the measurement of maximum diameters in (**A**) mediolateral (USmaxML), (**B**) craniocaudal (USmaxCC) and (**C**) dorsoventral direction (USmaxDV).

B

Measurements of CT diameters were performed using a picture archiving and communication system (PACS, IMPAX EE R 20, Agfa Healthcare, Mortsel, Belgium). In CT axial slices and coronal reconstructions were used to measure the maximum diameter in the mediolateral (CTmaxML), dorsoventral (CTmaxDV) and craniocaudal (CTmaxCC) direction by two trained observers, one radiologist with more than 4 years of experience in abdominal imaging and a trained medical student (Fig. 2), respectively. Both evaluators performed the reading independently and were blinded to each other's results as well as to the results from the ultrasound. Thereafter, we measured the volume index based on CT diameters as follows:

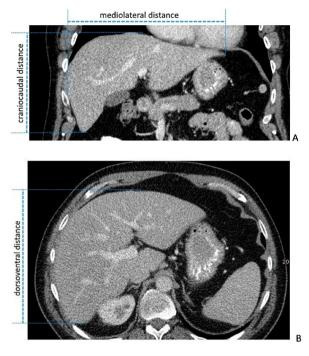

Figure 2. Representative measurement of maximum diameters in CT. Measurements were taken in the three standard dimensions (**A**) mediolateral (CTmaxML) + craniocaudal (CTmaxCC) and (**B**) dorsoventral (CTmaxDV).

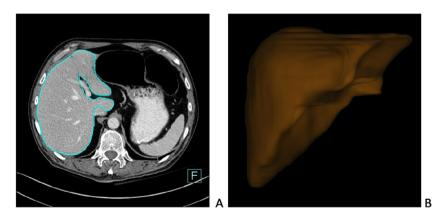

Figure 3. Refined contour of the liver after semi-automatic extraction of the liver parenchyma from abdominal CT-image in Syngo.Via and excluding the hepatic and portal vein (**A**) 3D model of the liver after post-processed liver shape (**B**).

Volume index (CT) = (CTmaxML \times CTmaxDV \times CTmaxCC) /3.6

as described by Roloff et al.¹⁵.

Standard of reference. Liver segmentation following the assessment of the total liver volume was defined as gold standard. It was performed in transverse CT slices with a thickness of 3 mm. Quantitative analysis was carried out with a semiautomatic volumetric program (Siemens Syngo.Via Multimodality Workplace; Version VB30A_HF01, Siemens, Germany) to segment the liver from the surrounding tissue by using HU-based thresholding. After pre-processing for complete liver segmentation, manual corrections for the determination of the contour of the liver were done if necessary and big vessels including the portal and hepatic vein were excluded (Fig. 3). The segmentation was performed by the same readers that measured liver diameters. They were independent of each other and blinded to the results of diameter measurement, ultrasound examination and clinical data.

Statistical analysis. Maximum diameters measured in US and CT were presented as means and standard deviations. Quality management was performed via double reading by two observers of diameters in US in 10, and CT in all patients. For inter-rater reliability mean differences in percentages and standard deviations were calculated. Intraclass correlation for inter-rater variability was performed to compare VI and the diameter determinations in the different planes both in CT and in US.

The maximum diameters measured in US and CT were compared using Bland–Altman analysis referenced to the CT volumetry as gold standard. Mean bias and corresponding 95% confidence intervals (CI) were calculated¹⁸.

The volume indices from US and CT were analyzed in comparison to liver volume from segmentation with linear regression, and coefficient of determination (r^2) was calculated. The correlation coefficient was interpreted according to Evans' classification as very weak $(r^2 = 0.00 - 0.19)$, weak $(r^2 = 0.20 - 0.39)$, moderate $(r^2 = 0.40 - 0.59)$, strong $(r^2 = 0.60 - 0.79)$ and very strong $(r^2 = 0.80 - 1.00)^{19}$. In addition, we performed Bland–Altman analysis to compare volume index of US, respectively CT with the gold standard.

Multivariable linear regression was applied for comparison of the calculated and the true liver volume in 59 patients. Therefore, we used the difference between the calculated and the true liver volume as outcome and age, sex, BMI, thickness of the subcutaneous fat layer, laboratory data and the Fib-4 score as potential predictor²⁰. A backward selection algorithm was applied keeping only predictors with a p < 0.1. as potential predictors.

All evaluations were done with IBM SPSS Statistics 25 (IBM Corporation, Armonk, NY).

Results

The inter-rater reliability of VI based on diameter measurements using US showed a mean difference of -34.7% (CI -90.1, 20.7%). The highest agreement between the two raters was found in the measurements of the diameter in the mediolateral direction (-2.7%; CI -29.8, 24.4%), whereas the dorsoventral (-13.3%; CI -32.0, 5.4%) and craniocaudal (-19.5%; CI -45.7, 6.8%) orientation showed a much higher deviation. In contrast, there was an excellent inter-rater reliability of VI based on CT diameters showing a low mean difference of 1.1% (CI -16.1, 18.2%). CT diameters revealed the smallest deviations between the raters for the mediolateral direction (2.3%; CI -16.5, 21.1%) and a higher deviation in the dorsoventral (3.2%; CI -9.2, 15.7%) and craniocaudal (-5.3%; CI -25.2, 14.6%) orientation.

Bland–Altman analysis showed a moderate agreement between the maximum diameters measured in ultrasound and CT (Fig. 4). The highest correlation was found in mediolateral orientation and the lowest in craniocaudal direction. Mean values and standard deviation are shown in Table 1.

The mean difference was low for the mediolateral direction (-0.6 cm; CI -6.7, 5.6 cm), and larger (underestimated) for the dorsoventral (-4.1 cm; CI -10.3, 2.1 cm) and craniocaudal direction (-3.6 cm; CI -10.5, 3.3 cm). The results of the intraclass correlation are summarized in Table 2.

Using CT volumetry, the average total liver volume was measured as 1.500 ± 347 cm³, showing a strong correlation between the volume indices calculated from diameter measurement and the true liver volume (r^2 =0.751, Fig. 5). With $4.4 \pm 28.3\%$ (Fig. 5) (1.509 ± 432 cm³ vs. 1.500 ± 347 cm³) the mean bias was small. The largest differences between the results of volumetry and those of VI were found in patients with significantly enlarged right lobe or pronounced liver parenchyma changes.

There is a strong correlation (r^2 = 0.751) between the calculated volume indices from maximum diameters measured in computed tomography (LV CT) and the true liver volume extracted from manual segmentation. There is only a small bias between the calculated volume indices from maximum diameters measured in CT (LV CT) and the true liver volume extracted from manual segmentation.

In contrast, US revealed an average total volume of the liver of 863 ± 371 cm³ with a weak correlation between the calculated liver volume from US and the true liver volume ($r^2 = 0.247$, Fig. 6). In comparison to true liver volume, measurement of liver volume using US demonstrated a mean difference of $58.29 \pm 66.91\%$ (Fig. 6). Thus, the total volume from ultrasound underestimates the true liver volume severely.

There is only weak correlation between the calculated volume indices from maximum diameters measured in ultrasound (LV US) and the true liver volume extracted from manual segmentation. A high bias was seen between the calculated volume indices from maximum diameters measured in CT (LV CT) compared to the true liver volume extracted from manual segmentation.

Correlation analysis did not show any dependency between the actual liver size and body mass index, the measured thickness of subcutaneous fat or the different laboratory values. However, there was a correlation between an increased Fib-4 Score and a lowered inter-rater agreement of the measured diameters in the CT (β = 59.1, 39.8–78.4; *p* < 0.001). The patients' characteristics and laboratory data are summarized in Table 3.

Discussion

To the best of our knowledge, our study is the first, which investigated the accuracy of a simple technique to estimate liver volume by the calculation of VI on the basis of routine US and CT examination data. The results of our study showed that only the calculated volume indices based on diameter measurements derived from CT are a valid approach for the estimation of liver volume, which underlines previous research¹⁵.

Determination of liver size using simple and reliable techniques is clinically warranted. Different approaches to asses liver volume in ultrasound have been presented based on the measurement of liver diameters in one²¹⁻²³ and more than one dimensions²⁴. In our opinion, the determination of the liver volume based on the measurement in one plane is questionable due to the high susceptibility to errors caused by possible anatomical variations or potential measurement inaccuracies. In a clinical setting, it is accepted that liver volume is enlarged if the craniocaudal distance measured by US in the midclavicular line exceeds 16 cm²¹. This observation must be critically questioned since no results for reliability were reported and our data clearly show a poor inter-rater agreement for diameter measurement using ultrasound. However, our own data demonstrated high inter-rater

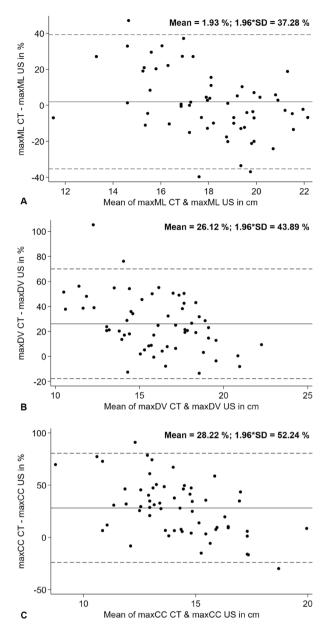

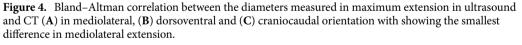

	Ultrasonography	Computed tomography	True liver volume
maxML(cm)	18.2±3.4	18.2 ± 2.4	
maxDV(cm)	13.9±3.4	17.9±2.7	
maxCC(cm)	12.3±2.9	16.0 ± 2.1	
Mean liver volume (cm ³)	863.4±371.8	1454.7±414.4	1500 ± 347.8

Table 1. Mean and standard deviations of maximum diameters measured in ultrasound, computedtomography and true liver volume extracted from manual liver segmentation.

	Volume index	Craniocaudal diameter	Dorsoventral diameter	Mediolateral diameter
CT	0.94	0.88	0.96	0.86
US	0.29	0.48	0.76	0.72

 Table 2. Intraclass correlation coefficients for inter-rater variability.

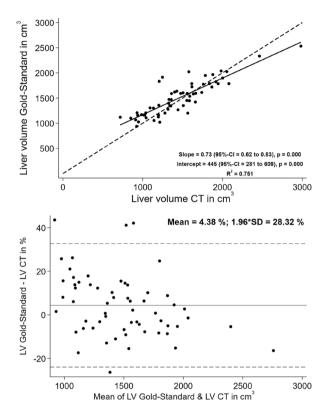

Figure 5. Linear correlation and Bland–Altman correlation between calculated VI from CT and true liver volume.

repeatability of CT diameters. Therefore, the estimation of liver volume using one dimension is possible if the diameter is reliably assessed, for example using cross-sectional imaging. This fact needs to be further explored.

The calculation of the volume index to predict liver volume is another simple approach based on the measurement of liver diameters in more than one dimension. Various formulas for estimating the liver volume using volume indices have been presented so far. An approach by Boscaini et al. used the product of measuring three diameters (length, width, height) and divided this by 27²⁵. This approach saw the liver in the form of a cube, which explains the lack of accuracy. A further development of this approach was provided by Marchesini et al.²⁶ and Zoli et al.²⁷ by comparing volume calculations with CT-based volume determinations. However, the authors described difficulties in comparability and therefore proposed a calibration to eliminate them. Muggli et al.²⁸ followed an approach to determine liver volume on the basis of diametric measurements, however, patients with changes in liver parenchyma were excluded. For this reason, the results appear to show clear limitations for clinical practice. These could also be the reason why the results of the calculated VI appear slightly better in comparison to the actual volume than in our study.

This assumption is supported by the fact that our results showed a decreased interobserver agreement in the calculated VI in patients with an increased fib-4 score, which explains a lower accuracy of VI in presents of liver parenchyma changes.

In previous research, a calibration of volume index determined by the three diameters in their maximum orientation divided by the factor 3.6 was introduced. Using this factor, the volume index and the true liver volume are comparable. However, an accurate estimation of liver volume using volume indices requires also a reliable and robust assessment of liver diameters. As shown in our study results, we found excellent inter-rater reliability if liver diameters are determined in CT images, but not for US. This is also in line with the results from Verma et al., which showed good inter-rater reliability for measurements of diameters using cross-sectional imaging like MRI and a good correlation to hepatic volume²⁹. In addition, the result seems plausible, since in CT the measurements are based on an identical data set, whereas in sonography the measurements of the two raters are based on different images that they acquire themselves.

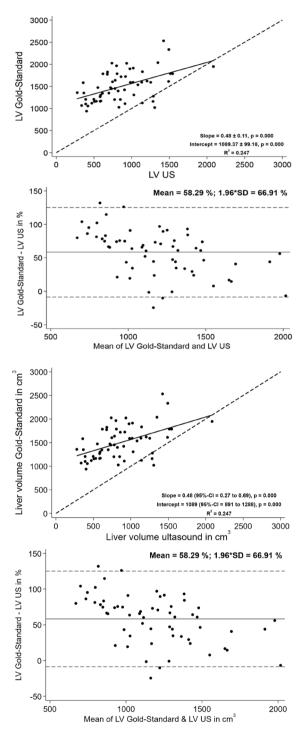

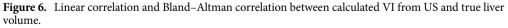

It must be critically noted that the variability of the differences between VI from CT and volumetry is relatively high, which can be attributed to the fact that volumetry based on segmentation is more adaptable to anatomical variabilities of the liver than the method of diameter measurement. This has to be considered in particular against the background that the highest deviations between volumetry and VI were found in patients who showed a significant enlargement of the right hepatic lobe (riedel's lobe³⁰) or pronounced changes of the liver parenchyma as in liver cirrhosis.

A further clear advantage of volumetry by segmentation is that it can also be performed for only partial areas of the liver, which plays an important role in preoperative planning prior to liver resection. Good results in the agreement of the volumetrically determined volume both in MRI and CT with the actual postoperative liver

Patients characteristics / Laboratory data	Mean ± standard deviation	
Age	66.8 ± 12.6 years	
Height	1.71 ±0.1 m	
Weight	79.8 ± 17.6 years	
Body mass index	$26.9 \pm 5 \text{ kg/m}^2$	
thickness of subcutaneous layer from ventral	17.0 ± 8.9 cm	
thickness of subcutaneous layer from lateral	12.7±8.1 cm	
ALAT	$0.44 \pm 0.25 \ \mu mol/(s^{*}L)$	
ASAT	$0.55 \pm 0.54 \ \mu mol/(s^{*}L)$	
GGT	$1.08 \pm 2.04 \ \mu mol/(s^{*}L)$	
Bilirubin	9.01 ± 4.93 μmol/L	
Platelet count	227.33±88.96	
Fib-4 score	2.11 ± 1.6 (N = 23 < 1.45, N = 7 > 3.75 and N = 24 in between)	

Table 3. Patients characteristics and laboratory data.

volume could be shown in the work of Karlo et al.³¹. These partial volume measurements are clearly limited when determining the liver volume on the basis of VI.

Our study results further demonstrated a worse agreement of liver diameters if they were assessed using US. We could exclude possible objective reasons for that, such as patient's body constitution (investigated by body mass index and size of the subcutaneous fat layer) as well as variations of the liver itself such as parenchymal liver diseases (investigated by liver volume, Fib4-score, laboratory data). Using our correlation, we cannot clarify for sure the reason for the lower inter-rater reliability for measurements of diameters using US with the exception of the methodological influences such as the cooperation of the patient during inspiration or the measurement inaccuracies resulting from the different posture of the ultrasound probe.

This is supported in particular by the fact that a significantly poorer correlation can be seen in measurements within the craniocaudal plane. In addition to the fact that the ultrasound conditions were most clearly impaired in this plane due to anatomical features such as the costal arch and the resulting restricted freedom of movement of the ultrasound transducer, this can be explained in particular by the respiration-dependent changes, particularly in this plane, and the associated changes in the position of the liver, lungs and diaphragm. In the other two dimensions, there is a much better correlation between the raters, indicating that the patient's influence on the measurements is less pronounced. In addition, a good and almost good correlation between the raters in dorsoventral and mediolateral suggests a proper training.

A further potential source of error can be suspected in cases where the diameters were not determined within one position of the ultrasonic probe but had to be calculated on the basis of two positions. In this case, despite the greatest care, it cannot be guaranteed that the second setting will exactly match the plane of the first setting, which is an additional source of error.

A possible improvement approach in the future could be the use of 3D ultrasound. This method, which is widely used in gynecological imaging³², does not yet play a clinical role in imaging the liver. However, there are already first diagnostic approaches to use it for imaging the liver surface in parenchymatous diseases³³ and for monitoring during interventional procedures^{34,35}. Regarding correlation of liver measurements with clinical parameters, we found only a correlation between the FIB-4 and the inter-rater reliability in the diameter measurement in CT. Among other things, this could be due to the change of the liver surface, which can lead to deviations in the measurements due to the difficulty in determining the exact maximum diameter in case of irregularities of the liver surface in cirrhosis.

Consistently, our study shows a significant poorer inter-rater reliability in US compared to CT and results further suggest that the volume of the liver using US-based calculated VI does not lead to a valid result. In our opinion, calculation of volume index based on measurement of liver diameters using CT is an excellent, simple approach to predict liver volume. This simple technique is ready for clinical setting.

There are some limitations in our study. Study patients underwent CT exclusively for clinical reasons. As such, a clinically healthy control group was missing for comparison. However, in previous research, the excellent accuracy of calibrated volume indices to estimate liver volume in a cohort of volunteers¹⁵ was confirmed. In this study, we intentionally focus on a patient cohort to demonstrate that our approach is applicable in clinical practice. A further limitation of the study is that among the subjects included, no one had previously undergone liver surgery. A statement regarding the value of VI, for example after hemihepatectomy, is still to be investigated. In addition, it is a known obstacle in ultrasound to obtain exact orientations within a plane. Nevertheless, despite rigorous efforts (multiple control of the measurement level) and extensive previous training, there may have been measurement inaccuracies by distortions, which may have influenced the results. Furthermore, the level of experience of the examiners, especially in such an examiner-dependent procedure as ultrasound, must be considered as a possible cause for the low inter-rater agreement.

In conclusion, the volume index is an excellent approach to estimate liver volume very fast using a routinely available data set. However, an accurate estimation of liver volume requires a robust and reliable assessment of liver diameters as provided by cross-sectional imaging, such as CT. US cannot reliably measure maximum liver diameters, wherefore the usage of US-based volume indices should not be used due to its low accuracy.

Data availability

The datasets used and analysed during the current study are available from the corresponding author on reasonable request.

Received: 4 January 2022; Accepted: 14 July 2022 Published online: 21 July 2022

References

- 1. Andersen, V. *et al.* The volume of the liver in Patients correlates to body weight an alcohol consumption. *Alcohol* **35**, 531–532 (2000).
- Stoffey, R.D., Jondal, D.E. Diagnostic Ultrasound, 4th ed. Diagnostic Ultrasound, 4th ed. (two-volume set) Edited by Carol M. Rumack, Stephanie R. Wilson, J. William Charboneau, and Deborah Levine. Philadelphia, PA: Mosby, 2192 pp., 2011. \$355 hardcover (ISBN: 978–0323053976). Am. J. Roentgenol. 198: W317–W317 (2012).
- 3. Fritschy, P. et al. Measurement of liver volume by ultrasound and computed tomography. J. Clin. Ultrasound 11, 299-303 (1983).
- 4. Dommerby, H. *et al.* Hepatosplenomegaly in infectious mononucleosis, assessed by ultrasonic scanning. J. Laryngol. Otol. 100, 573–579 (1986).
- Lewis, M. et al. Change in liver size and fat content after treatment with optifast^{*}. Very Low Calorie Diet. Obes. Surg. 16, 697–701 (2006).
- Frericks, B. B. et al. 3D CT modeling of hepatic vessel architecture and volume calculation in living donated liver transplantation. Eur. Radiol 14, 326–333 (2004).
- 7. Ishifuro, M. *et al.* Use of multidetector row CT with volume renderings in right lobe living liver transplantation. *Eur. Radiol.* **12**, 2477–2483 (2002).
- 8. Choi, S. H. *et al.* Measurement of liver volumes by portal vein flow by doppler ultrasound in living donor liver transplantation. *Clin. Transplant* **31**, e13050 (2017).
- 9. Meidl, E. J. & Ende, J. Evaluation of liver size by physical examination. J. Gen. Intern. Med. 8, 635–637 (1993).
- 10. Zoli, M. et al. Physical examination of the liver: is it still worth it?. Am. J. Gastroenterol. 90, 1428-1432 (1995).
- 11. Blendis, L. M. *et al.* Observer variation in the clinical and radiological assessment of Hepatosplenomegaly. *Br. Med. J.* **1**, 727–730 (1970).
- 12. Schiano, T. D. & Mesngadm, C. B. Accuracy and significance of computed tomographic scan assessment of hepatic volume in patients undergoing liver transplantation. *Transplantation* **69**, 545–550 (2000).
- 13. Zhou, J.-Y. *et al.* Liver tumour segmentation using contrast-enhanced multi-detector CT data: Performance benchmarking of three semiautomated methods. *Eur. Radiol.* **20**, 1738–1748 (2010).
- 14. Gotra, A. et al. Liver segmentation: indications, techniques and future directions. Insights Imag. 8, 377-392 (2017).
- Roloff, A. M. et al. Accuracy of simple approaches to assessing liver volume in radiological imaging. Abdom. Radiol. 41, 1293–1299 (2016).
- 16. Yang, X.-Z. et al. Diagnostic value of various noninvasive indexes in the diagnosis of chronic hepatic fibrosis. Eur. Rev. Med. Pharmacol. Sci. 22, 479–485 (2018).
- Sterling, R. K. et al. Development of a simple noninvasive index to predict significant fibrosis in patients with HIV/HCV coinfection. Hepatology 43, 1317–1325 (2006).
- 18. Bland, J. M. & Altman, D. G. Measuring agreement in method comparison studies. Stat. Methods Med. Res. 8, 135-160 (1999).
- 19. Divaris, K. *et al.* Examining the accuracy of caregivers' assessments of young children's oral health status. *J. Am. Dent. Assoc.* **143**, 1237–1247 (2012).
- Linnet, K. Evaluation of regression procedures for methods comparison studies. Clin Chem;39 Available from: http://clinchem. aaccjnls.org/content/39/3/424.long. 1993. Accessed August 21, 2018.
- 21. Kratzer, W. et al. Factors affecting liver size. J. Ultrasound Med. 22, 1155-1161 (2003).
- 22. Gosink, B. B. & Leymaster, C. E. Ultrasonic determination of hepatomegaly. J. Clin. Ultrasound 9, 37-41 (1981).
- 23. Niederau, C. *et al.* Sonographic measurements of the normal liver, spleen, pancreas, and portal vein. *Radiology* **149**, 537–540 (1983).
- 24. Sapira, J. D. & Williamson, D. L. How big is the normal liver?. Arch. Intern. Med. 139, 971 (1979).
- 25. Boscaini, M. & Pietri, H. Determination of a hepatic volumetric index by ultrasonic scanning. Surg. Endosc. 1, 103–107 (1987).
- 26. Marchesini, G. et al. Galactose elimination capacity and liver volume in aging man. *Hepatology* **8**, 1079–1083 (1988).
- 27. Zoli, M. et al. A rapid method for the in vivo measurement of liver volume. Liver 9, 159-163 (2008).
- Muggli, D. *et al.* A simple method to approximate liver size on cross-sectional images using living liver models. *Clin Radiol* 64, 682–689 (2009).
- 29. Verma, S. K. *et al.* Simple linear measurements of the normal liver: Interobserver agreement and correlation with hepatic volume on MRI. *Clin. Radiol.* **65**, 315–318 (2010).
- 30. Yano, K. et al. Riedel's lobe of the liver evaluated by multiple imaging modalities. Intern. Med. 39, 136-138 (2000).
- Karlo, C. et al. CT- and MRI-based volumetry of resected liver specimen: Comparison to intraoperative volume and weight measurements and calculation of conversion factors. Eur. J. Radiol. 75, e107–e111 (2010).
- 32. Turkgeldi, E., Urman, B. & Ata, B. Role of three-dimensional ultrasound in Gynecology. J. Obstet. Gynaecol. India 65, 146–154 (2015).
- Meisner, S. & Pischke, S. 3D hepatic ultrasonography—a detailed imaging modality. Dtsch Aerzteblatt https://doi.org/10.3238/ arztebl.2017.0338 (2017).
- Polaków, J. et al. Value of three-dimensional sonography in biopsy of focal liver lesions. J. Hepatobiliary Pancreat Surg. 10, 87–89 (2003).
- 35. Neshat, H. et al. A 3D ultrasound scanning system for image guided liver interventions. Med. Phys. 40, 112903 (2013).

Author contributions

S.D. - Data collection, data analysis, writing of the manuscriptI.T. - Statistical analysisK.M.L., F.D., H.P., H.S.-Data interpretation, drafting of the manuscriptH.A., K.C., K.N. - Data collection and interpretationK.J.P., H.R.T. - Project development and supervisionAll authors reviewed the manuscript.

Funding

Open Access funding enabled and organized by Projekt DEAL.

Competing interests

The authors declare no competing interests.

Additional information

Correspondence and requests for materials should be addressed to D.S.

Reprints and permissions information is available at www.nature.com/reprints.

Publisher's note Springer Nature remains neutral with regard to jurisdictional claims in published maps and institutional affiliations.

Open Access This article is licensed under a Creative Commons Attribution 4.0 International License, which permits use, sharing, adaptation, distribution and reproduction in any medium or format, as long as you give appropriate credit to the original author(s) and the source, provide a link to the Creative Commons licence, and indicate if changes were made. The images or other third party material in this article are included in the article's Creative Commons licence, unless indicated otherwise in a credit line to the material. If material is not included in the article's Creative Commons licence and your intended use is not permitted by statutory regulation or exceeds the permitted use, you will need to obtain permission directly from the copyright holder. To view a copy of this licence, visit http://creativecommons.org/licenses/by/4.0/.

© The Author(s) 2022