SCIENTIFIC REPORTS

Received: 10 September 2018 Accepted: 1 February 2019 Published online: 05 March 2019

OPEN Shared and unique genomic structural variants of different histological components within testicular germ cell tumours identified with mate pair sequencing

Alan H. Bryce 1^{,2,3}, Jan B. Egan³, James B. Smadbeck³, Sarah H. Johnson³, Stephen J. Murphy¹, Faye R. Harris³, Geoffrey C. Halling³, Simone B. S. P. Terra⁴, John Cheville⁴, Lance Pagliaro⁵, Brad Leibovich⁶, Brian A. Costello⁵ & George Vasmatzis^{3,7}

Post-pubertal testicular germ-cell tumours (TGCTs) can present with a variety of distinct histologies which are nevertheless lineage related and often co-occurring. The exact lineage relationships and developmental pathways leading to the different histologies is debated. In order to investigate the relationship of histologic populations, mate-pair sequencing (MPseq) and exome sequencing (ExomeSeg) were conducted on different histological populations within the same tumour. Ten TGCTs with 1–3 histologic types/tumour were sequenced. Junctions of somatic chromosomal rearrangements were identified on a per genome basis, with germ cell neoplasia in situ possessing the least (median 1, range 0-4) and embryonal carcinoma the most (median 8.5, range 6-12). Copy number variation revealed gains and losses, including isoform 12p (i12p) (10/10 samples), and chromosomes 7, 8, and 21 gains (7/10 samples). Mapping of shared junctions within a tumour revealed lineage relationships, but only i12p was shared between patients. ExomeSeq from two cases demonstrated a high level of copy-neutral loss of heterozygosity. Parallel assessment of separate histologies within a single TGCT demonstrated cumulative and divergent changes, suggesting the importance of parallel sequencing for detection of relevant biomarkers.

Post-pubertal testicular germ cell tumours (TGCTs) are the most common malignancy of men in their 20's and 30's. TGCTs are clinically unique amongst metastatic malignancies in their exquisite sensitivity to platinum-based therapy such that advanced disease still carries a cure rate of approximately 80%¹. Furthermore, TGCTs are also notable for the frequency of mixed histologic types on presentation, with seminoma as one major histology, versus the non-seminomatous histologies of embryonal carcinoma, yolk sac tumour, choriocarcinoma, and teratoma. While these various histologies are thought to derive from a common malignant stem cell, the ultimate lineage relationship amongst the components is still a matter of debate. Germ cell tumours by definition must derive from a stem cell since the healthy precursor tissue is the primordial germ cell (PGC), but whether the malignant components emerge in a linear fashion before or after the devolution to malignant disease is as yet unclear. In an era of genomically directed research and therapy, the possibility of diverse genetic signatures between different histologic components of disease carries significant clinical implications.

¹Division of Hematology and Medical Oncology, Mayo Clinic, Phoenix, Arizona, USA. ²Mayo Clinic Cancer Center, Phoenix, Arizona, USA. ³Center for Individualized Medicine, Mayo Clinic, Rochester, Minnesota, USA. ⁴Department of Laboratory Medicine and Pathology, Mayo Clinic, Rochester, Minnesota, USA. ⁵Division of Medical Oncology, Mayo Clinic, Rochester, Minnesota, USA. ⁶Department of Urology, Mayo Clinic, Rochester, Minnesota, USA. ⁷Department of Molecular Medicine, Mayo Clinic, Rochester, Minnesota, USA. Correspondence and requests for materials should be addressed to A.H.B. (email: bryce.alan@mayo.edu)

Age range (median)	16-53 (28.5)						
Tumour types (n = 10)							
Embryonal Carcinoma	2 (20%)						
Seminoma	2 (20%)						
Yolk Sac Tumour, Teratoma	2 (20%)						
Mixed Embryonal Carcinoma, Seminoma	1 (10%)						
Mixed Embryonal Carcinoma, Teratoma	1 (10%)						
Mixed Embryonal Carcinoma, Yolk Sac Tumour	1 (10%)						
Teratoma	1 (10%)						
Tumour components collected (from n = 10 tumo	ours)						
Germ Cell Neoplasia in situ	5 (50%)						
Teratoma	4 (40%)						
Embryonal Carcinoma	4 (40%)						
Seminoma	3 (30%)						
Normal Testicular Tissue	3 (30%)						
Yolk Sac Tumour	2 (20%)						

Table 1. Patient demographics.

.....

Post-pubertal TGCTs are known to carry pathognomonic gains of chromosome arm 12p along with near universal aneuploidy^{2–6}. It is hypothesized that early germ cells undergo abnormal division that results in polyploidization followed by the formation of isochromosome 12p and invasion. *TP53* is nearly always wild type, which is a striking observation given that damaging mutations of *TP53* are the most common across all adult malignancies⁷. Amplification of *KIT* at 4q12 leading to overexpression as well as activating *KIT* mutations are well described, with these being most prevalent in seminomas^{6,8,9}. The overall mutational burden in TGCTs is known to be relatively low at approximately 0.5 mutations per MB¹⁰ compared to the pan cancer rate of approximately 4.0 mutations per MB¹¹. In addition, loss of heterozygosity (LOH) has been demonstrated^{4,12} with seminoma components of mixed tumours observed to have higher frequencies of LOH than pure seminomas¹³.

Data on the genomic characterization of germ cell neoplasia *in situ* (GCNIS) and of TGCTs, are accumulating, but most studies have characterized newly diagnosed TGCTs as a whole entity without parallel sequencing of the separate histologic components, or even specificity regarding which component was selected for analysis^{4,14–17}. Recently, genomics, epigenomics, transcriptomics and proteomics have been utilized to assess different TGCT histological types present as the pure or major histological type in different patient tumours⁶. Our group previously leveraged Mate pair sequencing (MPseq) to identify genomic structural variants and to define lineage relationships in multifocal lung adenocarcinoma^{18–21}. Here, we conduct parallel genomic characterization of distinct histological types within the same TGCT and between TGCTs from different patients for the purpose of defining the lineage relationships between different histologic populations.

Results

Patient demographics and tumour samples are presented in Table 1. Different histological types were separated from each patient's tumour with germ cell neoplasia *in situ* (GCNIS) representing the most commonly collected component (50% of the patients' tumours), and with yolk sac tumour the least common (20% of the patients' tumours) (Table 1). Details of the components collected from each patient can be found in Supplementary Table S1. Three tumours contained only one histological type (Patients 3, 6, and 10) while the others were mixed, containing 2–3 histologic types within the same tumour.

An average of 90 million fragments were obtained for each sample with an average of 91% concordant fragments (Supplementary Table S2). The average fragment size was 3700 base pairs. After filtering of junctions, which removed those with less than 7 supporting fragments, tumour samples were found to contain an average of 21 junctions per sample and normal samples (n = 3) an average of 5 junctions per sample. These normal tissue junctions were considered germline events and removed for lineage analysis, which tracks relatedness of samples using somatic junctions. After this germline junction filtering, germ cell neoplasia *in situ* possessed the fewest junctions per genome (median 1, range 0–4) and embryonal carcinoma the most (median 8.5, range 6–12) while yolk sac and teratoma each had a median of 6 junctions with a range of 2–10 and 3–13 respectively.

The junctions reported in the samples showed that some tumours shared common junctions between the different histologic types, while others shared none (Fig. 1A). Three tumours contained a single histology (Fig. 1, Patients 3, 6 and 10) while seven tumours had mixed histologic types. Of the patients with normal tissue available for sequencing (patients 4, 5 and 6), only patients 4 and 5 had more than one histologic type collected in addition to normal tissue. Germline junctions allowed the assessment of background junctions that are not unique to the tumour or its histologic types. Furthermore, the presence of germline data can confirm the samples came from the same patient tissue, thus serving as an internal control in the absence of other lineage markers. While germline junctions were observed in each of the normal patient samples, none of these germline junctions were shared between the normal patient samples of patients 4, 5, and 6.

The relationships of junctions between components from the same patient are seen in Fig. 1B with details of the observed junctions in Supplementary Table S3. There were 144 interchromosomal and 117 intrachromosomal junctions detected across all samples. The embryonal cell populations had the largest shift towards

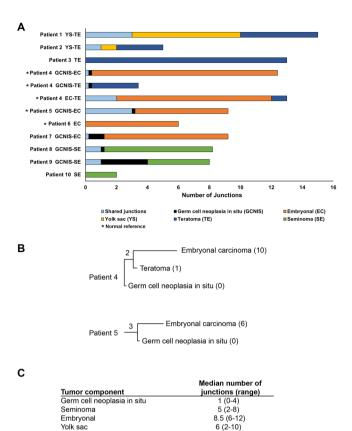

Figure 1. Shared and unique junctions present in different histologic types. (**A**) Number of shared and unique junctions found in different histologic types present in each patient's tumour. Light blue boxes with a value <1 indicate no junctions shared by compared components and black boxes with value <1 indicate no junctions were unique to GCNIS. Patient 4 presented with three different tumour components, thus comparison between these components has been divided to accurately reflect shared and unique elements. (**B**) Dendrogram indicating lineage between components for patients 4 and 5. Numbers in parentheses indicate unique junctions, while numbers without parentheses indicate shared junctions. (**C**) Number of junctions observed in each tumour component.

6 (3-13)

Teratoma

interchromosomal with 67 interchromosomal junctions detected vs. 26 intrachromosomal junctions detected. The other histologies were either split evenly between intra- and interchromosomal or were mostly intrachromosomal. A slight majority of the intrachromosomal junctions were <300 kb (50.4%) and likely germline with an overall median size of 270Kb. Interestingly, the GCNIS in patient 5 shared a common lineage with the associated embryonal carcinoma, but in contrast, the GCNIS from patient 4 shared no common lineage with the associated embryonal carcinoma and teratoma, although the latter two shared a common lineage. Similar to patient 4, the GCNIS component of patient 7 shared no common lineage with its embryonal carcinoma component. In contrast, the GCNIS components of patients 8 and 9 both shared a common lineage with their seminoma components. Of note, the only component lacking detectable junctions in a subset of samples was the GCNIS.

Analysis of the samples for common copy number variant (CNV) features revealed a considerable aneuploidy with whole-arm or whole-chromosome gains or losses, demonstrating chromosomal instability across the samples (Figs 2 and S1). With the exception of GCNIS, which show little variation in general, this aneuploidy was observed in all histologies and most often included chromosomal gains. The only CNV observed in all histological types and across patient tumours was a multiple gain (3N-5N) in chromosome arm 12p, which is a known pathognomonic feature of post-pubertal TGCTs that we detected in all 10 cases (Fig. 2). Of note, the 12p gain was not observed in four of the five GCNIS samples, but was present in adjacent embryonal carcinoma, seminoma or teratoma present in the same tumour (Figs 3B and S2). Additionally, gains in chromosomes 7, 8, and 21 were observed in 7/10 cases. We did not observe a single case with an amplification of KIT at 4q12, which has been described in 17-21% of seminomas^{9,22} and 9% of nonseminomas⁹. In addition to the shared 12p gain observed globally, when CNV were compared between particular histological types additional shared CNV were observed. No shared CNV were observed between the GCNIS and seminoma histologic types. While patient 5 had shared copy number gains in chromosomes 7, 8 and 21 as well as shared copy number loss in chromosomes 10, 11 and 18 between GCNIS and embryonal carcinoma, patients 4 and 7 did not share CNV between the GCNIS and embryonal carcinoma. Yolk sac and teratoma shared gains in chromosomes 1, 7, 8, 17, and 21 in patients 1 and 2 as well as copy number loss for patient 2 in chromosomes 11, 13, 16 and 18. Patient 4 whose tumour possessed Α

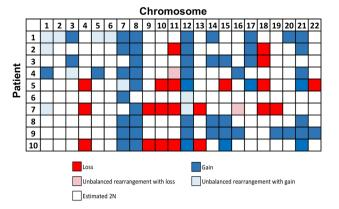

в

Chromosome

Patient	Histological type	1	2	3	4	5	6	7	8	9	10	11	12	13	14	15	16	17	18	19	20	21	2
1	Yolk sac	+q	+p	3N	2N	+q	+p	3N	3N	2N	2N	2N	>4N	2N	3N	2N	2N	3N	2N	2N	3N	3N	2
	Teratoma	3N	+p	3N	2N	+q	+p	3N	3N	2N	2N	2N	>4N	2N	3N	+q	2N	3N	2N	2N	3N	3N	2
0	Yolk sac	+q	2N	2N	2N	2N	2N	3N	3N	2N	2N	1N	>4N	1N	2N	2N	-q	3N	1N	2N	2N	3N	2
2	Teratoma	+q	2N	2N	2N	2N	+p	3N	4N	1N	2N	1N	>4N	1N	2N	2N	-q	3N	1N	2N	2N	3N	2
3	Teratoma	2N	2N	3N	2N	2N	2N	2N	3N	2N	2N	2N	>4N	2N	3N	3N	2N	3N	1N	2N	2N	2N	2
4	GCNIS	2N	2N	2N	2N	2N	2N	2N	2N	2N	2N	2											
	Embyronal carcinoma	3N	2N	+q	2N	3N	2N	4N	3N	2N	2N	-q	>4N	2N	2N	2N	3N	2N	2N	2N	2N	3N	2
	Teratoma	3N	2N	+q	2N	3N	2N	4N	3N	2N	2N	-q	>4N	2N	3N	2							
-	GCNIS	2N	2N	2N	2N	2N	2N	3N	3N	2N	-р	1N	>4N	2N	2N	3N	2N	2N	1N	2N	2N	3N	2
5	Embyronal carcinoma	2N	2N	2N	-q	2N	-q	3N	3N	1N	1N	1N	>4N	2N	2N	1N	2N	3N	1N	2N	2N	3N	1
6	Embyronal carcinoma	2N	2N	3N	2N	+q	2N	3N	2N	2N	2N	2N	>4N	2N	+q	2N	2						
7	GCNIS	2N	2N	2N	2N	2N	2N	2N	2N	2N	2N	2											
/	Embyronal carcinoma	+p	2N	2N	1N	2N	2N	2N	3N	1N	1N	1N	>4N	1N	2N	2N	-q	2N	1N	1N	2N	2N	2
8	GCNIS	2N	2N	2N	2N	2N	2N	2N	2N	2N	2N	2											
	Seminoma	2N	+p	2N	2N	2N	2N	3N	3N	2N	+q	2N	>4N	2N	3N	3N	2N	2N	2N	2N	2N	3N	2
•	GCNIS	2N	2N	2N	2N	2N	2N	2N	2N	2N	2N	2											
9	Seminoma	+q	3N	3N	2N	2N	2N	3N	3N	3N	2N	2N	>4N	2N	3N	3N	3N	2N	2N	3N	3N	3N	3
10	Seminoma	2N	2N	2N	1N	2N	2N	4N	3N	1N	1N	1N	3N	1N	2N	3N	2N	2N	1N	2N	2N	3N	2

+q/-q indicates gain/loss respectively of at least 80% of q arm

Figure 2. Copy number variations. (**A**) Global aneuploidy and chromosomal instability across chromosomes and patient samples. (**B**) Aneuploidy of specific histological types across chromosomes and patient samples.

embryonal carcinoma as well as teratoma shared copy number gains in chromosomes 1, 3, 5, 7, 8, and 21 as well as loss of 11q in these components.

For further expansion of the genomic relationships between histologically distinct tumour components described through the MPseq analysis, Exome sequencing (ExomeSeq) was performed in the GCNIS and embryonal carcinoma from two of the cases (Patients 4 and 5). As observed in MPseq, the GCNIS component for Patient 5 shared 7 somatic mutations with the embryonal carcinoma (Supplementary Table S4). This demonstrated a close relationship between the two histologically distinct tumour components. In contrast for patient 4, there were no shared junctions between the embryonal carcinoma and the GCNIS and only one shared missense mutation.

In addition to the mutational analysis, the ExomeSeq data enabled an analysis of copy-neutral loss of heterozygosity (cnLOH) events where the physical copy number of a chromosome remains at 2 N, but both copies contain the same allele. For Patient 5 there were two whole-chromosome cnLOH events on chromosomes 10 and 22 (Fig. 3). For Patient 4 there were six whole-chromosome cnLOH events on chromosomes 4, 9, 10, 18, 19, and 20. The high level of cnLOH in these two patients is consistent with recent reports in the literature.

Discussion

In some ways, TGCTs with mixed histology represent a visible manifestation of the universal issue of tumour clonality. TGCTs have the advantage that the phenomenon of clonality is already integrated into the treatment paradigms, with risk classification and the use of radiation therapy being dependent on histology²³. Furthermore, the World Health Organization (WHO) recommends the use of the term germ cell neoplasia *in situ* (GCNIS) for precursor lesions of invasive germ cell tumours and established a classification of testicular tumours based on whether a tumour originated from GCNIS or not because dividing tumours based solely on morphological characteristics could place tumours with very different pathogeneses in the same class²⁴. GCNIS-derived tumours share similar morphologic characteristics and amplification of chromosome arm 12p²⁴. Previous data suggests that while seminoma can arise directly from GCNIS, the non-seminoma histologic types, teratoma, yolk sac tumour, and choriocarcinomas arise from embryonal carcinoma²⁵. We contend that parallel analysis of the different components of TGCTs represents a logical extension of characterizing TGCTs by their various histologic components for at least two reasons. First, lineage analyses can help validate the competing models of development of TGCTs (Fig. 4). Second, molecular classifiers of cancer are now being incorporated into clinical guidelines for other cancers, for example RAS/RAF and microsatellite instability (MSI) testing in colon cancer²⁶.

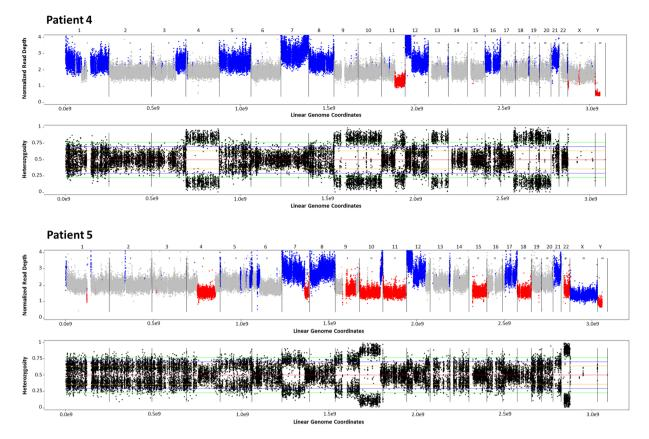

Figure 3. Copy neutral loss of heterozygosity in patients 4 and 5. Top image presents the normalized read depth. Blue indicates copy number gain, red copy number loss, and grey indicates the region is at the expected 2N level. Bottom image shows allelic percentage for positions identified as SNPs in the normal sample. Areas of the genome with LOH or structural loss or gain will show deviation from the expected allelic percentage (=0.5) for the reference nucleotide.

We hypothesize that molecular classification of TGCTs holds the potential to better identify treatment resistant (and thus potentially life threatening) TGCTs. If the hypothesis is correct, then parallel analysis of different histologic components is likely to be undeniably important since a single treatment resistant clone will necessarily drive clinical outcomes over any mass of treatment sensitive clones.

Our data supports the early divergence of the different histological components in testicular germ cell tumours with the accumulation of structural variants, including the 12p isoform, and increasing mutation burden in the invasive component. Our junction data supports the common lineage of GCNIS and seminoma histologic types (patients 8 and 9) (Fig. 4). While embryonal carcinoma derivation from GCNIS has been documented^{1,25} whether it can derive directly from GCNIS or via seminoma remains to be determined²⁵. Tumours from patients 4, 5 and 7 all possessed GCNIS and embryonal carcinoma, but only patient 5's tumour had shared junctions between these components, as well as copy number loss while tumours from patients 4 and 7 do not possess any shared junctions or CNVs between GCNIS and embryonal carcinoma. However, the ExomeSeq data from patient 4 identified a single, shared missense mutation in the RELN gene between GCNIS and embryonal carcinoma. Thus, the evidence supporting the lineage between GCNIS and embryonal carcinoma is inconclusive in this cohort (Fig. 4). Tumours with seminomatous components (patients 8 and 9) had no embryonal carcinoma present, thus potential lineage of embryonal carcinoma from seminoma could not be assessed (Fig. 4). In contrast, the lineage of embryonal carcinoma and teratoma is well established^{1,25,27,28,30}, and this shared lineage was observed in the only tumour (patient 4) in this cohort with embryonal carcinoma and teratoma components (Fig. 4). A possible shared lineage between yolk sac and teratoma has been suggested¹, and is supported by this data as tumours from patients 1 and 2 contained yolk sac and teratoma histologies with shared junctions and CNV.

Despite the model predicting linear evolution from GCNIS to embryonal carcinoma and more aggressive components, it is common that precursor components can be missing from mixed nonseminomatous TGCT. Tumours from patients 8 and 9 had GCNIS and seminoma components while patient 10 had only seminoma without evidence of GCNIS. One tumour with only teratoma (patient 3) and two tumours containing yolk sac and teratoma (patients 1 and 2) did not contain an embryonal carcinoma in the tumour. It is not clear from this data whether these intermediate steps can be bypassed, if they are present in undetected low volumes, or have previously regressed.

Junctions with one or both breakpoints hitting gene locations were compared against the Catalog of Somatic Mutations in Cancer (COSMIC) database³¹ to identify potentially deleterious events. Only four junctions fell within genes in the COSMIC gene list. Each junction had <7 supporting reads which fell below the cut-off of

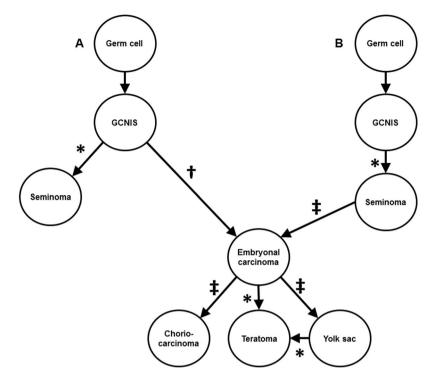

Figure 4. Models of germ cell tumour evolution with evidence from this study. Germ cell neoplasia *in situ* (GCNIS) develops from a normal germ cell. However, the exact genomic events that lead to GCNIS and subsequent invasive TGCT are not well understood. It is believed that seminoma and embryonal carcinoma may derive directly from GCNIS (**A**), or embryonal carcinoma may derive in a linear fashion from seminoma (**B**)^{1,25,27,28,40,41}. Teratoma, yolk sac and choriocarcinoma histological types have been demonstrated to arise from embryonal carcinoma^{1,25,27-30}. Symbols: *study evidence supports this relationship, [†]study evidence inconclusive, [‡]study unable to assess relationship.

7 supporting fragments used for determining high quality junctions in lineage analysis. Thus, analysis of these junctions was not conducted. Close breakpoints such as deletions and tandem duplications, occur commonly within human germline genomes and are generally considered innocuous, thus these were excluded from analysis in the absence of a normal control. No known tumour suppressors were determined to have been impacted by the presence of junctions or copy number changes in this dataset which raises the question of whether this avoidance of alterations in tumour suppressors could contribute to the less aggressive nature of TGCTs.

The interpretation of the data is limited by the heterogeneity of the histological types present in the tumours, limited availability of normal samples, and the small sample size. In addition, ExomeSeq could only be conducted on samples from two patients, thus the data was unable to capture copy number trends in LOH between the histologic types studied in this work. A larger sampling of tumours sharing the same histological components and with accompanying normal samples for comparison may have rendered more definitive lineage associations to support or refute the currently accepted lineage model.

Understanding the relationship between primary tumours and chemorefractory recurrent disease can help develop rationale hypotheses for clinically impactful investigation. Identification of prognostic and predictive markers remains a major clinical goal of genomic analyses. The current approach to the management of recurrent TGCTs is to continue to rely on platinum based chemotherapy combinations, with later escalation to more aggressive regimens for relapsed disease, including the use of high dose chemotherapy and autologous stem cell transplantation in the second or in the third line²³. Consequently, identification of markers of resistance to first line therapy may provide a rational basis for early intensification of therapy, whether with high dose chemotherapy or other regimens, if a biomarker could be tested for in the primary tumour. The variability observed between histological types within the same tumour in this dataset supports the idea that genomic characterization of only one component of mixed TGCTs will necessarily miss additional abnormalities present elsewhere in the tumour. The lack of definitive linearity in evolution also precludes a strategy of simply characterizing any single histology with the idea that it represents the latest step in a linear evolution which would thus be inclusive of all accumulated genetic aberrations. Since prediction of chemoresistance is dependent on the detection of the chemoresistant cell population, even a valid predictive biomarker could fail if a patient has chemoresistant disease in an unanalysed portion of his tumour.

In conclusion, this work demonstrates that many unique genomic structural variants are present in different histological tumour components and these structural variants differ between patients. Further study of testicular germ cell lineage is needed to better define the disease evolution and how that may impact treatment decisions.

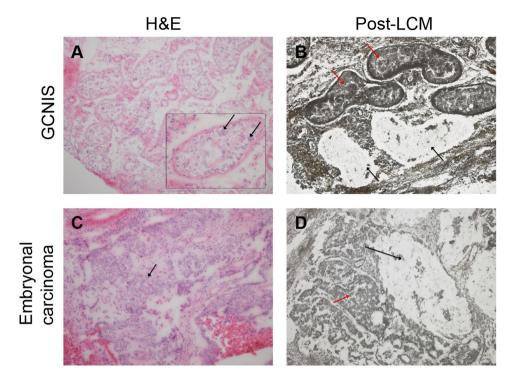

Figure 5. Representative images of tissues and their associated pathology. (**A**) Haematoxylin and Eosin (H&E) stain of frozen GCNIS tissue. Arrows indicate GCNIS with large neoplastic cells within the tubules. (**B**) Unstained GCNIS tissue section following laser capture microdissection (LCM). Black arrows indicate tubules with GCNIS captured by LCM. Red arrows indicate intact tubules. (**C**) H&E stain of frozen embryonal carcinoma tissue indicated by arrow. (**D**) Unstained embryonal carcinoma tissue post-LCM. Black arrow indicates intact tubules.

Methods

Patient selection and sample collection. Informed consent was obtained for tissue collection under the Biomarker Discovery Program Frozen Tissue Collection protocol (IRB# 17-001218) and approved for use by the Mayo Clinic Institutional Review Board as part of the Genitourinary Clinical Genomics Project (IRB# 15-001429). All available samples of testicular GCTs in the Frozen Tissue Collection were utilized for this protocol. Adjacent normal tissue was available and collected in Patients 4, 5 and 6. Methods were carried out in accordance with the relevant institutional guidelines.

Isolation of DNA and Mate-Pair Sequencing. The tissue was first reviewed by a urologic pathologist (JC) for histology and tumour content and the histologic components were isolated using laser capture microdissection (LCM) (Arcturus instrument) from unstained fresh-frozen tissues sections (10 μ m). Representative images of tissues and their associated pathology are presented in Fig. 5. DNA was amplified directly from captured cells using a previously described modified Repli-g protocol^{18–21}. Indexed libraries were prepared from the whole genome amplified DNA using the Illumina Mate-Pair (MP) Kit following the manufacturer's instructions and sequenced as two libraries per lane on the Illumina HiSeq2000 platform (2 × 101bp)^{18–21}.

Structural Variant Analysis. The BMD Structural Variant Pipeline (BMD SV Pipeline) analyses Mate-Pair sequencing (MPseq) data to identify and report structural variants. The structural variants reported include: (1) junctions of chromosomal rearrangements greater than 30 kb, with the junctions identifying the reunion of the breaks occurring in chromosomal rearrangements such as deletions, inversions, or translocations and (2) copy number variants (CNVs). Analysis is a two-step process: mapping MPseq fragments and structural variant calling. Sequencing data was mapped to the reference genome GRCh38 using the binary indexing mapping algorithm, BIMA³², and passed to structural variant analysis with SVAtools. SVAtools consists of a junction detection step³³, a CNV detection step³⁴, followed by integration of the results from both steps to improve detection sensitivity and breakpoint resolution. The junction detection step returns the two breakpoints of a junction and the number of MPseq fragments supporting each junction. For lineage assessment, a quality threshold of ≥ 7 supporting MPseq fragments was applied for filtering reported junctions. If a junction was identified with ≥ 7 supporting MP fragments, then the other samples were manually checked for the presence of this junction with at least 3 supporting fragments. Additionally, in the absence of a normal control, intrachromosomal junctions were required to be larger than 50Kb to avoid common polymorphisms such as insertion-deletions, and duplications. If the intrachromosomal junctions were between 50Kb and 100Kb, then they were manually investigated to determine if they fell in known genomic regions or in non-genic regions. Those falling in non-genic regions were removed. Junctions from different samples were considered the same if the distances between both breakpoints of the junction were within 10Kb. After filtering, lineage was assessed by comparing the shared and unique junctions of each histological type within a single tumour, excluding junctions present in the normal tissue. The CNV detection step segments the genome and determines whether there is a loss or gain of genetic material in each segmented region. These losses and gains are either a result of a chromosomal rearrangement and have a corresponding supporting junction or result from a whole-arm or whole-chromosome gain or loss and no junction is present. The whole genome data was visualized using the Genome U-Plot³⁵.

Exome Sequencing. Exome sequencing (ExomeSeq) was performed on the same whole genome amplified DNA as utilized for MPseq from each histological component isolated from two cases. ExomeSeq libraries were sequenced as four libraries per lane on the Illumina HiSeq2000 platform (2×101 bp). In this study, the Mayo Clinic GenomeGPS 4.0 pipeline was utilized for exome data analysis. It includes three steps: alignment, single nucleotide variant (SNV) and small insertion/deletion (Indel) variant calling, and structural variation annotation. All tools were run under default configuration unless otherwise specified. FASTQ files were aligned to the GRCh38 reference genome using BWA 0.7.10 with the BWA-MEM algorithm for short read alignment^{36,37}. Realignment was performed using GATK Version 3.4³⁸ and all variants reported. Variant coding regions were functionally annotated using the BioR Version 2.5 annotation engine developed at Mayo Clinic³⁹. Coverage limits of \geq 20 supporting reads in both normal and tumour samples were used to remove mutations that were not sufficiently covered in the sequencing as well as the removal of mutations that did not impact the final protein product (intronic, untranslated, and synonymous mutations), as these are more likely sources of false positives than mutations that do impact the final protein product.

Data Availability

The data generated and analysed during the current study are available in the Sequence Read Archive (SRA) repository, https://www.ncbi.nlm.nih.gov/bioproject/PRJNA523142.

References

- Hanna, N. H. & Einhorn, L. H. Testicular cancer-discoveries and updates. N Engl J Med 371, 2005–2016, https://doi.org/10.1056/ NEJMra1407550 (2014).
- Rajpert-De Meyts, E., McGlynn, K. A., Okamoto, K., Jewett, M. A. & Bokemeyer, C. Testicular germ cell tumours. *Lancet* 387, 1762–1774, https://doi.org/10.1016/S0140-6736(15)00991-5 (2016).
- 3. Howitt, B. E. & Berney, D. M. Tumors of the Testis: Morphologic Features and Molecular Alterations. Surg Pathol Clin 8, 687–716, https://doi.org/10.1016/j.path.2015.07.007 (2015).
- Taylor-Weiner, A. et al. Genomic evolution and chemoresistance in germ-cell tumours. Nature 540, 114–118, https://doi. org/10.1038/nature20596 (2016).
- Woldu, S. L., Amatruda, J. F. & Bagrodia, A. Testicular germ cell tumor genomics. Curr Opin Urol 27, 41–47, https://doi.org/10.1097/ MOU.00000000000347 (2017).
- Shen, H. et al. Integrated Molecular Characterization of Testicular Germ Cell Tumors. Cell Rep 23, 3392–3406, https://doi. org/10.1016/j.celrep.2018.05.039 (2018).
- Heidenreich, A. et al. Immunohistochemical and mutational analysis of the p53 tumour suppressor gene and the bcl-2 oncogene in primary testicular germ cell tumours. APMIS 106, 90–99; discussion 99–100 (1998).
- Kemmer, K. et al. KIT mutations are common in testicular seminomas. Am J Pathol 164, 305–313, https://doi.org/10.1016/S0002-9440(10)63120-3 (2004).
- McIntyre, A. et al. Amplification and overexpression of the KIT gene is associated with progression in the seminoma subtype of testicular germ cell tumors of adolescents and adults. Cancer Res 65, 8085–8089, https://doi.org/10.1158/0008-5472.CAN-05-0471 (2005).
- Litchfield, K. et al. Whole-exome sequencing reveals the mutational spectrum of testicular germ cell tumours. Nat Commun 6, 5973, https://doi.org/10.1038/ncomms6973 (2015).
- Lawrence, M. S. et al. Mutational heterogeneity in cancer and the search for new cancer-associated genes. Nature 499, 214–218, https://doi.org/10.1038/nature12213 (2013).
- Miyai, K. et al. Allelotyping analysis suggesting a consecutive progression from intratubular germ cell neoplasia to seminoma and then to embryonal carcinoma of the adult testis. Hum Pathol 44, 2312–2322, https://doi.org/10.1016/j.humpath.2013.05.013 (2013).
- Miyai, K., Ito, K., Nakanishi, K. & Tsuda, H. Seminoma component of mixed testicular germ cell tumor shows a higher incidence of loss of heterozygosity than pure-type seminoma. *Hum Pathol*, https://doi.org/10.1016/j.humpath.2018.09.007 (2018).
- Flor, I. et al. Expression of microRNAs of C19MC in Different Histological Types of Testicular Germ Cell Tumour. Cancer Genomics Proteomics 13, 281–289 (2016).
- Mohamed, G. H. *et al.* Genomic characterization of testis cancer: association of alterations with outcome of clinical stage 1 mixed germ cell nonseminomatous germ cell tumor of the testis. *Urology* 80, 485 e481–485, https://doi.org/10.1016/j.urology.2012.02.026 (2012).
- Biermann, K. et al. Genome-wide expression profiling reveals new insights into pathogenesis and progression of testicular germ cell tumors. Cancer Genomics Proteomics 4, 359–367 (2007).
- Kraggerud, S. M. et al. Genome profiles of familial/bilateral and sporadic testicular germ cell tumors. Genes Chromosomes Cancer 34, 168–174, https://doi.org/10.1002/gcc.10058 (2002).
- Murphy, S. J. et al. Genomic rearrangements define lineage relationships between adjacent lepidic and invasive components in lung adenocarcinoma. Cancer Res 74, 3157–3167, https://doi.org/10.1158/0008-5472.CAN-13-1727 (2014).
- 19. Murphy, S. J. *et al.* Mate pair sequencing of whole-genome-amplified DNA following laser capture microdissection of prostate cancer. *DNA Res* **19**, 395–406, https://doi.org/10.1093/dnares/dss021 (2012).
- Murphy, S. J. et al. Identification of independent primary tumors and intrapulmonary metastases using DNA rearrangements in non-small-cell lung cancer. J Clin Oncol 32, 4050–4058, https://doi.org/10.1200/JCO.2014.56.7644 (2014).
- Kovtun, I. V. et al. Lineage relationship of Gleason patterns in Gleason score 7 prostate cancer. Cancer Res 73, 3275–3284, https:// doi.org/10.1158/0008-5472.CAN-12-2803 (2013).
- Goddard, N. C. et al. KIT and RAS signalling pathways in testicular germ cell tumours: new data and a review of the literature. Int J Androl 30, 337–348; discussion 349, https://doi.org/10.1111/j.1365-2605.2007.00769.x (2007).
- 23. Motzer, R. J. et al. Testicular cancer. J Natl Compr Canc Netw 10, 502-535 (2012).
- Moch, H., Cubilla, A. L., Humphrey, P. A., Reuter, V. E. & Ulbright, T. M. The 2016 WHO Classification of Tumours of the Urinary System and Male Genital Organs-Part A: Renal, Penile, and Testicular Tumours. *Eur Urol* 70, 93–105, https://doi.org/10.1016/j. eururo.2016.02.029 (2016).

- Spiller, C. M. & Bowles, J. Germ cell neoplasia in situ: The precursor cell for invasive germ cell tumors of the testis. Int J Biochem Cell Biol 86, 22–25, https://doi.org/10.1016/j.biocel.2017.03.004 (2017).
- Benson, A. B. III. et al. NCCN Guidelines Insights: Colon Cancer, Version 2.2018. J Natl Compr Canc Netw 16, 359–369, https://doi. org/10.6004/jnccn.2018.0021 (2018).
- 27. Sheikine, Y. et al. Molecular genetics of testicular germ cell tumors. Am J Cancer Res 2, 153-167 (2012).
- Masters, J. R. & Koberle, B. Curing metastatic cancer: lessons from testicular germ-cell tumours. Nat Rev Cancer 3, 517–525, https:// doi.org/10.1038/nrc1120 (2003).
- 29. Horwich, A., Shipley, J. & Huddart, R. Testicular germ-cell cancer. Lancet 367, 754–765, https://doi.org/10.1016/S0140-6736(06)68305-0 (2006).
- 30. Ueno, T. *et al.* Spectrum of germ cell tumors: from head to toe. *Radiographics* 24, 387–404, https://doi.org/10.1148/rg.242035082 (2004).
- Tate, J. G. et al. COSMIC: the Catalogue Of Somatic Mutations In Cancer. Nucleic Acids Res 47, D941–D947, https://doi.org/10.1093/ nar/gky1015 (2019).
- Drucker, T. M. et al. BIMA V3: an aligner customized for mate pair library sequencing. *Bioinformatics* 30, 1627–1629, https://doi.org/10.1093/bioinformatics/btu078 (2014).
- Johnson, S. H. et al. SVAtools for junction detection of genome-wide chromosomal rearrangements by mate-pair sequencing (MPseq). Cancer Genetics 221, 1–18, https://doi.org/10.1016/j.cancergen.2017.11.009. (2018).
- 34. Smadbeck, J. B. et al. Copy number variant analysis using genome-wide mate-pair sequencing. Genes Chromosomes & Cancer 57, 459–470, https://doi.org/10.1002/gcc.5 (2018).
- Gaitatzes, A., Johnson, S. H., Smadbeck, J. B. & Vasmatzis, G. Genome U-Plot: A Whole Genome Visualization. *Bioinformatics*, https://doi.org/10.1093/bioinformatics/btx829 (2017).
- Harrow, J. et al. GENCODE: the reference human genome annotation for The ENCODE Project. Genome Res 22, 1760–1774, https:// doi.org/10.1101/gr.135350.111 (2012).
- Li, H. & Durbin, R. Fast and accurate long-read alignment with Burrows-Wheeler transform. *Bioinformatics* 26, 589–595, https:// doi.org/10.1093/bioinformatics/btp698 (2010).
- McKenna, A. et al. The Genome Analysis Toolkit: a MapReduce framework for analyzing next-generation DNA sequencing data. Genome Res 20, 1297–1303, https://doi.org/10.1101/gr.107524.110 (2010).
- Kocher, J. P. et al. The Biological Reference Repository (BioR): a rapid and flexible system for genomics annotation. *Bioinformatics* 30, 1920–1922, https://doi.org/10.1093/bioinformatics/btu137 (2014).
- 40. Blanco, L. & Tirado, C. A. Testicular Germ Cell Tumors: A Cytogenomic Update. J Assoc Genet Technol 44, 128-133 (2018).
- Cheng, L., Lyu, B. & Roth, L. M. Perspectives on testicular germ cell neoplasms. *Hum Pathol* 59, 10–25, https://doi.org/10.1016/j. humpath.2016.08.002 (2017).

Acknowledgements

Support provided by the Mayo Clinic Center for Individualized Medicine.

Author Contributions

Sample preparation and sequencing: F.R.H., G.C.H., S.B.S.P.T. Conceived experiments: A.H.B., G.V. Data analysis: J.B.S., S.H.J., S.J.M. Manuscript preparation: A.H.B., J.B.E., J.B.S., S.H.J., S.J.M., F.R.H., G.C.H., S.B.S.P.T., J.C., L.P., B.L., B.A.C., G.V.

Additional Information

Supplementary information accompanies this paper at https://doi.org/10.1038/s41598-019-39956-y.

Competing Interests: The authors declare no competing interests.

Publisher's note: Springer Nature remains neutral with regard to jurisdictional claims in published maps and institutional affiliations.

Open Access This article is licensed under a Creative Commons Attribution 4.0 International License, which permits use, sharing, adaptation, distribution and reproduction in any medium or format, as long as you give appropriate credit to the original author(s) and the source, provide a link to the Creative Commons license, and indicate if changes were made. The images or other third party material in this article are included in the article's Creative Commons license, unless indicated otherwise in a credit line to the material. If material is not included in the article's Creative Commons license and your intended use is not permitted by statutory regulation or exceeds the permitted use, you will need to obtain permission directly from the copyright holder. To view a copy of this license, visit http://creativecommons.org/licenses/by/4.0/.

© The Author(s) 2019