

# Differential microRNA expression profiles between malignant rhabdoid tumor and epithelioid sarcoma: *miR193a-5p* is suggested to downregulate *SMARCB1* mRNA expression

Kenichi Kohashi<sup>1</sup>, Hidetaka Yamamoto<sup>1</sup>, Reiko Kumagai<sup>1</sup>, Yuichi Yamada<sup>1</sup>, Yuka Hotokebuchi<sup>1</sup>, Tomoaki Taguchi<sup>2</sup>, Yukihide Iwamoto<sup>3</sup> and Yoshinao Oda<sup>1</sup>

<sup>1</sup>Department of Anatomic Pathology, Graduate School of Medical Sciences, Kyushu University, Higashi-ku, Fukuoka, Japan; <sup>2</sup>Department of Pediatric Surgery, Graduate School of Medical Sciences, Kyushu University, Higashi-ku, Fukuoka, Japan and <sup>3</sup>Department of Orthopaedic Surgery, Graduate School of Medical Sciences, Kyushu University, Higashi-ku, Fukuoka, Japan

Malignant rhabdoid tumor and epithelioid sarcoma are classified as tumors of uncertain differentiation. However, it is controversial whether these tumors are distinct entities because they share similar histological and immunohistochemical features such as the existence of rhabdoid cells or complete loss of *SMARCB1* protein expression. MicroRNAs are small non-coding RNAs, and it is suggested that knowledge of microRNA expression profiles in cancer may have substantial value for diagnostics. We first analyzed microRNA expression profiles in 13 frozen materials (five malignant rhabdoid tumors, two proximal type epithelioid sarcomas, and six conventional type epithelioid sarcomas) and subsequently examined the specific microRNA expressions in 29 paraffin-embedded materials (8 malignant rhabdoid tumors, 13 proximal type epithelioid sarcomas, and 8 conventional type epithelioid sarcomas) and 13 previously described frozen materials by quantitative RT–PCR. According to the unsupervised hierarchical clustering of microRNA, proximal type epithelioid sarcoma and conventional type epithelioid sarcoma were classified into the same category, whereas malignant rhabdoid tumor was a distinct category from both types of epithelioid sarcoma. In addition, when malignant rhabdoid tumor with *SMARCB1* gene alterations and proximal type and conventional type epithelioid sarcoma with no *SMARCB1* gene alterations were compared, 56 microRNAs were isolated as being significantly different (ANOVA,  $P < 0.05$ ). Among them, quantitative RT–PCR using frozen and paraffin-embedded materials demonstrated that expression levels of *miR193a-5p* ( $P = 0.002$ ), which has been suggested to downregulate *SMARCB1* mRNA expression, showed statistically different expression levels between malignant rhabdoid tumor and epithelioid sarcoma with no *SMARCB1* gene alterations. These results suggest that epithelioid sarcoma, especially proximal type epithelioid sarcoma, and malignant rhabdoid tumor are distinct tumors with respect to the microRNA expression profiles and that *miR193a-5p* may have an important role in the inhibition of *SMARCB1* mRNA expression.

*Modern Pathology* (2014) 27, 832–839; doi:10.1038/modpathol.2013.213; published online 29 November 2013

**Keywords:** epithelioid sarcoma; malignant rhabdoid tumor; microRNA

Malignant rhabdoid tumor and epithelioid sarcoma are rare tumors of uncertain differentiation as defined by WHO classification.<sup>1,2</sup> Malignant

rhabdoid tumor was originally described in 1978 as a rhabdomyosarcomatoid variant of Wilms' tumor. Malignant rhabdoid tumor arises in varying anatomical locations such as soft tissue, liver, or the central nervous system of infancy or childhood<sup>3,4</sup> while epithelioid sarcoma is a distinctive soft-tissue sarcoma that typically occurs in the distal extremities of adolescents and young adults.<sup>1</sup> In 1997, a large cell variant (proximal type) of epithelioid sarcoma was first described.<sup>1</sup> Proximal type epithelioid sarcoma often arises in the body

Correspondence: Professor Y Oda, MD, PhD, Department of Anatomic Pathology, Pathological Sciences, Graduate School of Medical Sciences, Kyushu University, Maidashi 3-1-1, Higashi-ku, Fukuoka 812-8582, Japan.

E-mail: oda@surgpath.med.kyushu-u.ac.jp

Received 22 July 2013; revised 1 October 2013; accepted 1 October 2013; published online 29 November 2013

trunk, such as the pelvis, perineum, and genital tract of young to middle-aged adults, and often pursues a rather more aggressive clinical course than the so-called conventional type epithelioid sarcoma.<sup>1,4</sup>

Epithelioid sarcoma, especially proximal type epithelioid sarcoma, shows rhabdoid features and epithelial differentiation demonstrated by immunohistochemical expression of epithelial markers, such as cytokeratin and epithelial membrane antigen, and loss of SMARCB1 protein expression. These features resemble those of malignant rhabdoid tumor.<sup>5,6</sup> Some data exist regarding the histological and immunohistochemical differences between proximal type epithelioid sarcoma and malignant rhabdoid tumor,<sup>7</sup> but such findings are not yet conclusive.

MicroRNAs are small non-coding RNAs of 20–22 nucleotides, typically excised from 60- to 110-nucleotide foldback RNA precursor structures.<sup>8</sup> MicroRNAs exert multiple biological functions by negatively regulating the expression of their target genes involved in development, differentiation, apoptosis, and cell proliferation.<sup>9</sup> It is suggested that knowledge of microRNA expression profiles in cancer may have substantial value for diagnostic and prognostic determinations, as well as for eventual therapeutic intervention, because the microRNA expression profiles potentially reflect the developmental lineage and differentiation state of cancer.<sup>10</sup>

In the present study, we analyzed genome-wide microRNA expressions in malignant rhabdoid tumor and epithelioid sarcoma to test whether these sarcomas are distinct tumor entities and that may have a role in the downregulation of SMARCB1 microRNA expression.

## Materials and methods

### Patients

Malignant rhabdoid tumor and epithelioid sarcoma in the present study were selected from among more than 17 000 cases of bone and soft-tissue tumors registered in the Department of Anatomic Pathology, Graduate School of Medical Sciences, Kyushu University, Fukuoka, Japan between 1978 and 2012. In all, 42 specimens (malignant rhabdoid tumor, 13 cases; proximal type epithelioid sarcoma, 15 cases; conventional type epithelioid sarcoma, 14 cases) were available. These diagnoses were based on light microscopic examination with hematoxylin and eosin staining according to the most recent WHO classification (malignant rhabdoid tumor and epithelioid sarcoma).<sup>1,2</sup> Moreover, immunoperoxidase procedures using the streptavidin-biotin-peroxidase method were carried out in all cases to confirm the diagnosis. In addition, all cases showed a complete loss of SMARCB1 protein expression, and most cases were previously analyzed for SMARCB1 gene alterations by our group.<sup>6,11</sup> Each sample was prepared from a different patient.

MicroRNA microarray analysis was performed in 13 frozen samples (malignant rhabdoid tumor, five cases; proximal type epithelioid sarcoma, two cases; conventional type epithelioid sarcoma, six cases) (Figure 1 and Table 1) and 3 frozen samples of surrounding non-tumorous skeletal muscle that were collected from patients with various types of sarcoma as controls, and quantitative RT-PCR analysis was carried out in all 42 samples: 29 paraffin-embedded materials (8 malignant rhabdoid tumors, 13 proximal type epithelioid sarcomas and 8 conventional-type epithelioid sarcomas) and the 13 frozen samples described above. SMARCB1 gene alteration analyses were not available in three paraffin-embedded malignant rhabdoid tumor cases because of the small amount of material, whereas the remaining nine malignant rhabdoid tumor cases demonstrated SMARCB1 gene alteration causing loss of SMARCB1 protein expression. Two cases of paraffin-embedded proximal type epithelioid sarcoma had SMARCB1 gene alteration causing the loss of SMARCB1 protein expression (Table 2), but the remaining 23 epithelioid sarcoma cases showed no such SMARCB1 gene alterations.

### MicroRNA Microarray

Total RNAs, including microRNAs, were extracted from frozen and paraffin-embedded samples using the miRNeasy Mini Kit (Qiagen in Japan, Tokyo, Japan) according to the manufacturer's instructions.

Extracted total RNA was labeled with Hy5 using the miRCURY LNA Array miR labeling kit (Exiqon, Vedbaek, Denmark). Labeled RNAs were hybridized onto 3D-Gene Human miRNA Oligo chips containing 837 anti-sense probes printed in duplicate spots (Toray, Kamakura, Japan). The annotation and oligonucleotide sequences of the probes conformed to the miRBase miRNA database (<http://microrna.sanger.ac.uk/sequences/>). The chips were carefully washed, and fluorescent signals were scanned with the ScanArray Lite Scanner (PerkinElmer, Waltham, MA) and analyzed using GenePix Pro version 5.0 (Molecular Devices, Sunnyvale, CA). The raw data of each spot were normalized by substitution with the mean intensity of the background signal determined by all blank spots' signal intensities of 95% confidence intervals. Measurements of both duplicate spots with the signal intensities > 2 s.d. of the background signal intensity were considered to be valid. The relative expression level of a given microRNA was calculated by comparing the signal intensities of the averaged valid spots with their mean value throughout the microarray experiments after normalization by their median values adjusted equivalently.

### Quantitative RT-PCR

RNAs isolated from frozen or paraffin-embedded materials were reverse transcribed and PCR amplified



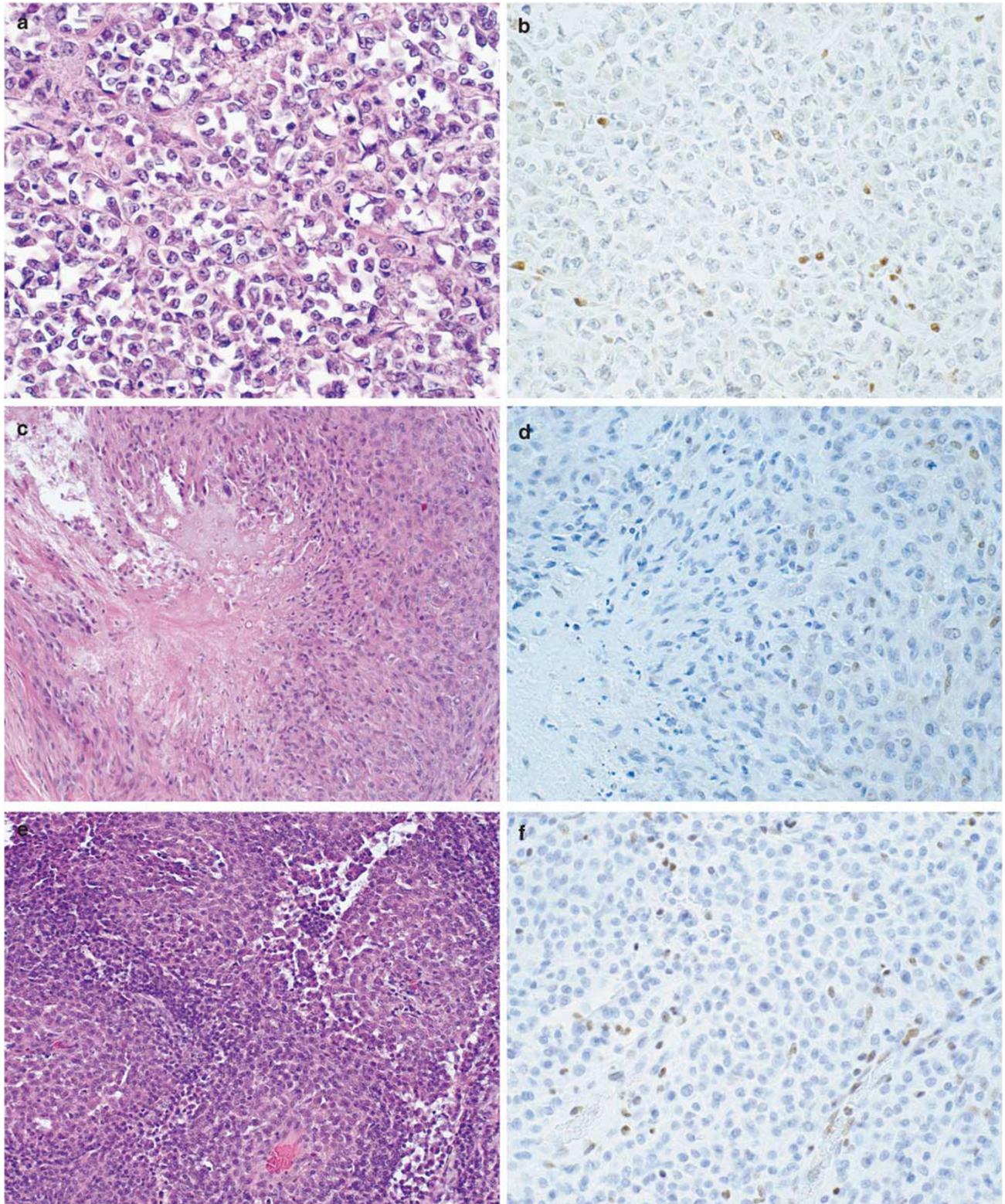

**Figure 1** Hematoxylin and eosin histologic features and SMARCB1 immunoreactivities in malignant rhabdoid tumor and epithelioid sarcoma cases. (a and b) Malignant rhabdoid tumor case (MRT-5 at Table 1). (c and d) Conventional type epithelioid sarcoma case (CES-4 in Table 1). (e and f) Proximal type epithelioid sarcoma case (PES-3 in Table 1). Immunohistochemically, in the cases with loss of SMARCB1 protein expression, no nuclear expression is observed in tumor cells, whereas infiltrating lymphocytes or vascular endothelial cells show immunoreactivity (b, d and f).

**Table 1** Profiles of frozen samples using microRNA microarray analysis

Diagnosis	Age	Sex	Site	Prognosis	SMARCB1 immunoreactivity	SMARCB1 gene alteration
MRT <sup>a</sup> -3	0 years 5 months	F	Neck	12 DOD <sup>b</sup>	No expression	Homozygous deletion (exon 1–9)
MRT-4	0 years 0 months 0 days	F	Retroperitoneum	2 DOD	No expression	Nonsense mutation (exon 4, codon 128)
MRT-5	2 years	M	rt. kidney	82 NED <sup>c</sup>	No expression	Homozygous deletion (exon 1–6)
MRT-6	0 years 5 months	M	rt. kidney	75 NED	No expression	Homozygous deletion (exon 1–9)
MRT-7	0 years 4 months	M	Liver	12 DOD	No expression	Homozygous deletion (exon 1–9)
PES <sup>d</sup> -2	33 years	M	lt. buttock	54 NED	No expression	No alteration
PES-3	40 years	M	rt. groin	47 NED	No expression	No alteration
CES <sup>e</sup> -1	71 years	F	rt. thigh	64 NED	No expression	No alteration
CES-2	34 years	M	rt. forearm	166 NED	No expression	No alteration
CES-3	62 years	F	rt. forearm	115 NED	No expression	No alteration
CES-4	22 years	F	rt. forearm	71 NED	No expression	No alteration
CES-5	58 years	M	lt. hand	37 AWD <sup>f</sup>	No expression	No alteration
CES-6	33 years	M	lt. hand	10 DOD	No expression	No alteration

<sup>a</sup>Malignant rhabdoid tumor.<sup>b</sup>Dead of disease.<sup>c</sup>No evidence of disease.<sup>d</sup>Proximal type epithelioid sarcoma.<sup>e</sup>Conventional type epithelioid sarcoma.<sup>f</sup>Alive with disease.**Table 2** MicroRNA expression values of proximal type epithelioid sarcoma with *SMARCB1* gene alteration and these mean values of malignant rhabdoid tumor, proximal type epithelioid sarcoma, and conventional type epithelioid sarcoma

	<i>miR-19a/SNORD25</i>	<i>miR-193a-5p/SNORD25</i>
<i>Two proximal type epithelioid sarcoma with SMARCB1 gene alteration cases</i>		
Case 3, Table 4 <sup>a</sup> (2 bp deletion, exon 3)	17.8	4.8
Case 5, Table 4 <sup>a</sup> (1 bp deletion, exon 9)	18.3	6.1
Mean value of malignant rhabdoid tumor	10.2	3.1
Mean value of proximal type epithelioid sarcoma	12.1	23.7
Mean value of conventional type epithelioid sarcoma	4.7	14.6

<sup>a</sup>Previously reported cases in our article.<sup>6</sup>

with the miScript II RT kit and miScript SYBR PCR kit (Qiagen, Valencia, CA, USA) using an ABI Prism 7500 Sequence Detection system (Applied Biosystems) following the manufacturer's protocols. Quantitations for *miR-19a* and *miR193a-5p* were performed using predeveloped miScript reagents (*miR-19a*, MS00003192; *miR193a-5p*, MS00008932). A small non-coding RNA gene (*SNORD25*, MS00014007) was used for normalization. Relative expression levels were calculated following the comparative threshold cycle method: final numerical value = *miR-19a* or *miR193a-5P* value/*SNORD25* value.

## Results

### MicroRNA Expression Profiles in Malignant Rhabdoid Tumor and Epithelioid Sarcoma

An unsupervised hierarchical clustering based on the relative expression of microRNAs with valid duplicate spots showed distinctive expression profiles for each sample type, and non-tumorous skeletal muscle, malignant rhabdoid tumor, and

epithelioid sarcoma groups examined were properly clustered into the specific tissue type category. However, the microRNA profiles in the proximal type epithelioid sarcoma group and conventional type epithelioid sarcoma group were intermingled (Figure 2).

To identify the microRNAs that were differentially expressed among malignant rhabdoid tumor, proximal type epithelioid sarcoma and conventional type epithelioid sarcoma, we compared the expression levels of microRNAs among the three groups using ANOVA ( $P < 0.05$ ). As shown in Figure 3, 56 microRNAs were differentially expressed. Three of these 56 microRNAs were identified as microRNAs with the potential of *SMARCB1* mRNA inhibition according to the MicroCosm Targets Version 5 (<http://www.ebi.ac.uk/enright-srv/microcosm/htdocs/targets/v5>): namely *miR-19a*, *miR-193a-5p*, and *miR-486-5p*. However, the possibility of a function with *INI1* mRNA inhibition was unlikely for *miR-486-5p* because the mean expression value of *miR-486-5p* was much higher in non-tumorous skeletal muscle (507.5) than in malignant rhabdoid tumor (32.7), conventional type epithelioid sarcoma

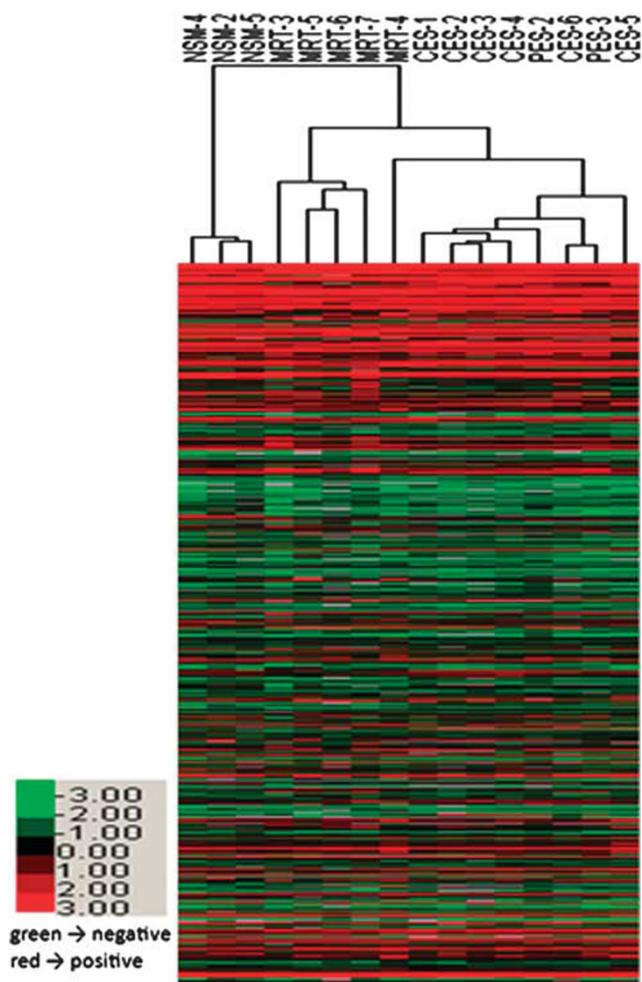

**Figure 2** Global microRNA expression and unsupervised hierarchical clustering of malignant rhabdoid tumor (MRT), proximal type epithelioid sarcoma (PES), conventional type epithelioid sarcoma (CES), and non-tumorous skeletal muscle (NSM).

(27.3), or proximal type epithelioid sarcoma (59.3) (Table 3).

### MiR-19a and miR-193a-5p Expressions

The results of microRNA expressions are summarized in Table 2 and Figure 4. The mean *MiR-19a* expression values of malignant rhabdoid tumor, proximal type epithelioid sarcoma with no *SMARCB1* gene alterations, and conventional type epithelioid sarcoma with no *SMARCB1* gene alterations were 10.2, 12.1, and 4.7, respectively (Figure 4a). However, none of the differences were statistically significant (malignant rhabdoid tumor vs proximal type epithelioid sarcoma vs conventional type epithelioid sarcoma,  $P = 0.09$ ; malignant rhabdoid tumor vs proximal type epithelioid sarcoma,  $P = 0.65$ ; malignant rhabdoid tumor vs conventional type epithelioid sarcoma,  $P = 0.12$ ; proximal type epithelioid sarcoma vs conventional type

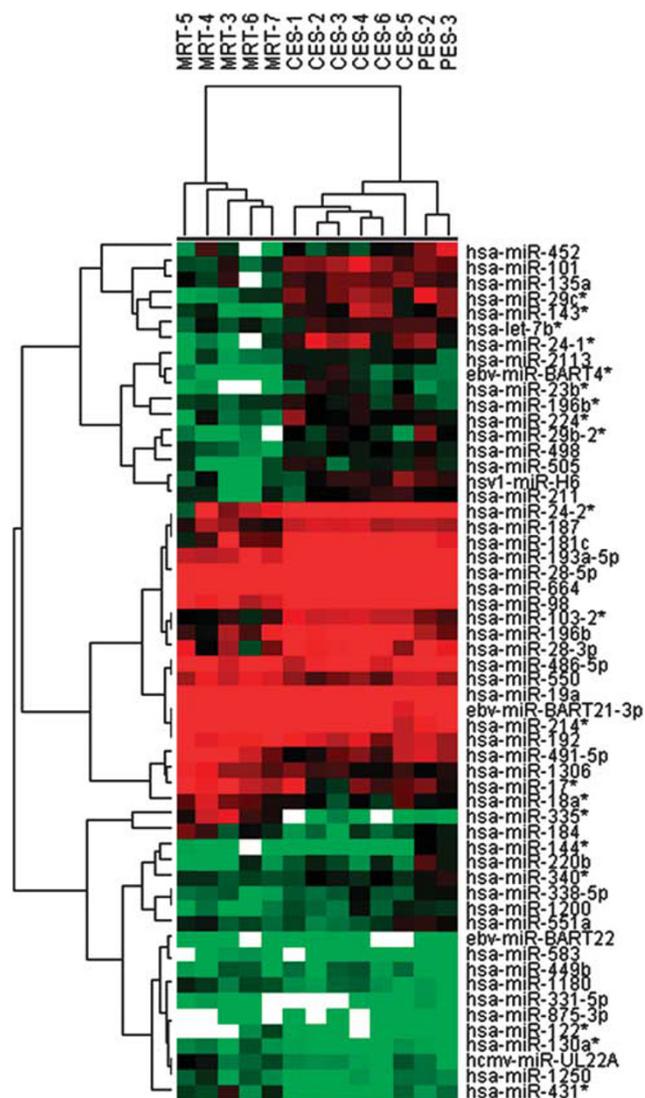

**Figure 3** Fifty-six microRNAs showing significant differences between malignant rhabdoid tumor (MRT), proximal type epithelioid sarcoma (PES) and conventional type epithelioid sarcoma (CES) by ANOVA ( $P < 0.05$ ).

epithelioid sarcoma,  $P = 0.13$ ). The mean *MiR-193a-5p* expression values of malignant rhabdoid tumor, proximal type epithelioid sarcoma with no *SMARCB1* gene alterations, and conventional type epithelioid sarcoma with no *SMARCB1* gene alterations were 3.1, 23.7, and 14.6, respectively (Figure 4b). The mean *MiR-193a-5p* expression values in epithelioid sarcoma with no *SMARCB1* gene alterations, both proximal type epithelioid sarcoma and conventional type epithelioid sarcoma, were significantly higher than that in malignant rhabdoid tumor (malignant rhabdoid tumor vs proximal type epithelioid sarcoma vs conventional type epithelioid sarcoma,  $P = 0.002$ ; malignant rhabdoid tumor vs proximal type epithelioid sarcoma,  $P = 0.002$ ; malignant rhabdoid tumor vs conventional

**Table 3** MicroRNA expression ratios of non-tumorous skeletal muscle, malignant rhabdoid tumor, conventional type epithelioid sarcoma, and proximal type epithelioid sarcoma in microarray analysis

	NSM <sup>a</sup> -2	NSM-4	NSM-5	MRT <sup>b</sup> -3	MRT-4	MRT-5	MRT-6	MRT-7	CES <sup>c</sup> -1	CES-2	CES-3	CES-4	CES-5	CES-6	PES <sup>d</sup> -2	PES-3
<i>miR-486-5p</i>	529.1	475.6	517.9	17.9	52.8	27.4	31.6	33.9	16.4	23.2	31.7	28.1	37.1	18.2	63.7	54.8
	Mean; 507.5			Mean; 32.7						Mean; 27.3			Mean; 59.3			
<i>miR-19a</i>	106.7	61.4	36.1	261.5	199.9	214.6	163.5	187.8	125.4	41.4	64.9	63.8	54.9	65.9	87.1	52.5
	Mean; 68.1			Mean; 205.5						Mean; 70.1			Mean; 69.8			
<i>miR-193a-5p</i>	14.5	14.6	12.1	16.9	16.5	17.2	29.8	18.4	42.8	50.9	51.1	47.9	52.9	38.1	52.9	35.0
	Mean; 13.7			Mean; 19.8						Mean; 49.1			Mean; 44			

<sup>a</sup>Non-tumorous skeletal muscle.<sup>b</sup>Malignant rhabdoid tumor.<sup>c</sup>Conventional type epithelioid sarcoma.<sup>d</sup>Proximal type epithelioid sarcoma.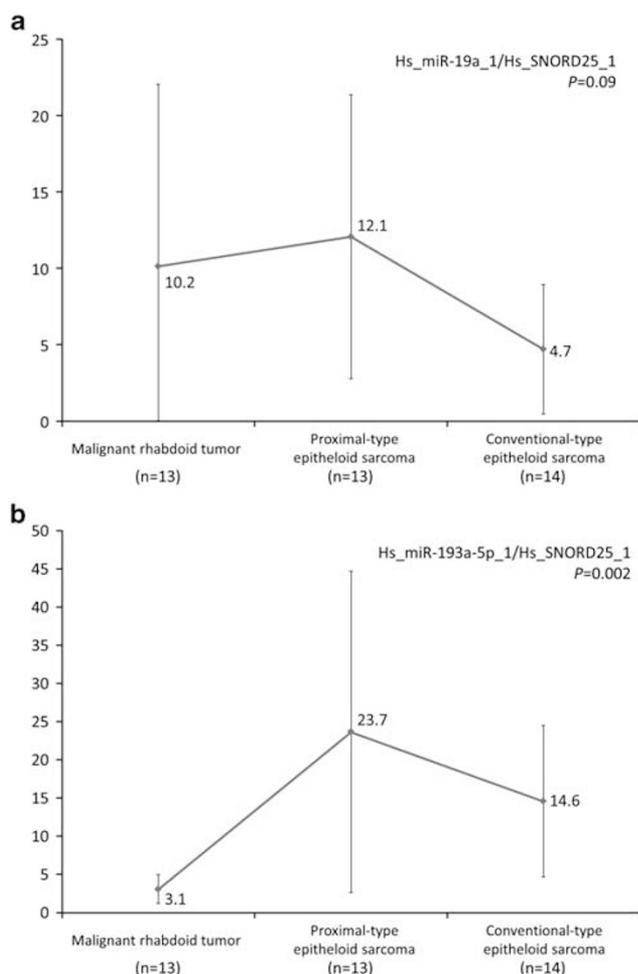 **Figure 4** The expression values of *miR-19a* (a) and *miR193a-5p* (b) in malignant rhabdoid tumor, proximal type epithelioid sarcoma with no *SMARCB1* gene alterations, and conventional type epithelioid sarcoma with no *SMARCB1* gene alterations. There were statistically significant differences among the three groups with respect to expression levels of *miR193a-5p* ( $P=0.002$ ) but not *miR-19a* ( $P=0.09$ ).

type epithelioid sarcoma,  $P=0.0004$ ; proximal type epithelioid sarcoma vs conventional type epithelioid sarcoma,  $P=0.16$ ).

The microRNA expression values of the two proximal type epithelioid sarcoma samples with

*SMARCB1* gene alteration are also exhibited in Table 2. In the two proximal type epithelioid sarcoma samples with *SMARCB1* gene alteration, the *MiR-193a-5p* expression values (4.8, 6.1) were closer to that of malignant rhabdoid tumor (3.1) than to that of the proximal type epithelioid sarcoma samples with no *SMARCB1* gene alterations (23.7).

## Discussion

The histological features of malignant rhabdoid tumor particularly resemble proximal type epithelioid sarcoma rather than conventional type epithelioid sarcoma; however, several factors distinguishing malignant rhabdoid tumor from epithelioid sarcoma have been reported.<sup>4</sup> Clinically, the peak age for the incidence of proximal type epithelioid sarcoma is early adulthood and adolescence; patients younger than 10 years are rare. In contrast, malignant rhabdoid tumor usually occurs in infancy or childhood. Furthermore, the biological behavior of proximal type epithelioid sarcoma is less aggressive than that of malignant rhabdoid tumor. Immunohistochemically, approximately half of all epithelioid sarcoma cases are positive for CD34 and dysadherin, whereas malignant rhabdoid tumor cases reveal no immunoreactivities for these markers.<sup>12</sup> By contrast, glypican-3 immunoreactivity is found in about half of malignant rhabdoid tumor cases.<sup>7</sup> However, microRNA expression profiles in malignant rhabdoid tumor and epithelioid sarcoma have never been investigated.

In terms of microRNA expression profiles of our current study, malignant rhabdoid tumor and epithelioid sarcoma were significantly different, but no significant difference was found between proximal type and conventional type epithelioid sarcoma. Histologically, conventional type epithelioid sarcoma shows a characteristic pseudo-glandular pattern and a proliferation of eosinophilic epithelioid and spindle-shaped cells exhibiting slight nuclear atypia, vesicular nuclei, and small nucleoli with central necrosis,<sup>1</sup> whereas proximal type epithelioid sarcoma shows a multinodular growth pattern and consists of large

epithelioid carcinoma-like cells having marked cytological atypia, vesicular nuclei, and prominent nucleoli; these two histologies have obvious differences.<sup>1</sup> However, our current results for microRNA expression profiles support the present WHO classification in which conventional type and proximal type epithelioid sarcoma are in the same category, whereas malignant rhabdoid tumor and epithelioid sarcoma are different.<sup>1,2</sup>

SMARCB1 is one of the evolutionarily conserved core subunits in the ATP-dependent SWI/SNF complex and is ubiquitously expressed in the nuclei of all normal cells.<sup>13,14</sup> Complete loss of SMARCB1 immunorexpression has been detected in all malignant rhabdoid tumor cases except in rare examples and in almost all epithelioid sarcoma cases.<sup>5,7</sup> About 20% of malignant rhabdoid tumor cases with complete loss of SMARCB1 protein expression have no alterations sufficient to suppress the expression of gene products at either the DNA or RNA level.<sup>15,16</sup> Meanwhile, in proximal type epithelioid sarcoma, there were discrepancies in the frequency of *SMARCB1* gene alteration between the investigations of Modena *et al* (100%), that of Papp *et al* (19%: rate of biallelic alteration explaining the loss of SMARCB1 function in both types of epithelioid sarcoma), that of Sullivan *et al* (100%), and that of our previous report (25%).<sup>6,17–19</sup> Whatever the causes, no mechanism for the inactivation of the *SMARCB1* gene product in malignant rhabdoid tumor and epithelioid sarcoma cases with no gene alteration has ever been clarified, and the possibility of regulation by specific microRNA and/or more factors has been considered likely.

The results of our present study suggest that *miR-193a-5p* can have the role of negatively regulating *SMARCB1* mRNA because the mean *mi-193a-5p* expression value of microarray analysis in epithelioid sarcomas with no *SMARCB1* gene alterations (conventional-type; 49.1, proximal type; 44.0) was higher than that in non-tumorous skeletal muscle (13.7), and the *miR-193a-5p* expression value in epithelioid sarcoma with no *SMARCB1* gene alterations was significantly higher than that in malignant rhabdoid tumor (malignant rhabdoid tumor vs proximal type epithelioid sarcoma,  $P = 0.002$ ; malignant rhabdoid tumor vs conventional type epithelioid sarcoma,  $P = 0.0004$ ; proximal type epithelioid sarcoma vs conventional type epithelioid sarcoma,  $P = 0.16$ ). In addition, the *miR193a-5p* expression values of two cases of proximal type epithelioid sarcoma with *SMARCB1* gene alteration (4.8, 6.1) were closer to that of malignant rhabdoid tumor (3.1) than those of epithelioid sarcoma with no *SMARCB1* gene alteration (proximal type epithelioid sarcoma, 23.7; conventional type epithelioid sarcoma, 14.6). The function of *miR-193a-5p* in *SMARCB1* mRNA inhibition has not yet been reported. However, it was previously reported that *miR-193a-5p* might be involved in the mechanism of a predictive tool for ifosfamide response in

osteosarcoma or as a target of the YY1-APC regulatory axis in human endometrioid endometrial adenocarcinoma.<sup>20,21</sup> The present study concentrated on analysis in clinical samples, and we did not conduct a verification test using cell lines. Therefore, we cannot confirm absolutely the role of *miR-193a-5p*.

In summary, we analyzed microRNA expressions in malignant rhabdoid tumor and epithelioid sarcoma. In microarray analysis, conventional type and proximal type epithelioid sarcoma showed almost the same microRNA expression profiles, but both types of epithelioid sarcoma had different profiles from malignant rhabdoid tumor. Accordingly, epithelioid sarcoma, especially proximal type epithelioid sarcoma, and malignant rhabdoid tumor are suggested to be distinct tumors, and both types of epithelioid sarcoma are suggested to be involved in the same category. In addition, the *miR193a-5p* expression value in malignant rhabdoid tumor was significantly higher than those in proximal type and conventional type epithelioid sarcoma with no *SMARCB1* gene alterations ( $P = 0.002$ ). Therefore, it is suggested that *miR193a-5p* may have the potential to inhibit *SMARCB1* mRNA.

## Acknowledgments

This study was supported by a Grant-in-Aid for Scientific Research (B) (No. 25293088) and Young Scientists (B) (No.24790352) from the Japan Society for the Promotion of Science, and for Clinical Research from the Ministry of Health Labour and Welfare, Tokyo, Japan. The English used in this article was revised by KN International (<http://www.kninter.com/>).

## Disclosure/conflict of interest

The authors declare no conflict of interest.

## References

- Oda Y, Dal Cin P, Laskin WB. Epithelioid sarcoma, In: Fletcher CDM, Bridge JA, Hogendoorn P, Mertens F(eds). World Health Organization Classification of Tumours: Pathology and Genetics of Tumours of Soft Tissue and Bone. IARC Press: Lyon, France; 2013, pp 216–218.
- Oda Y, Biegel JA. Extrarenal rhabdoid tumour, In: Fletcher CDM, Bridge JA, Hogendoorn P, Mertens F (eds). World Health Organization Classification of Tumours: Pathology and Genetics of Tumours of Soft Tissue and Bone. IARC Press: Lyon, France; 2013, pp 228–229.
- Beckwith JB, Palmer NF. Histopathology and prognosis of Wilms tumors: results from the First National Wilms' Tumor Study. *Cancer* 1978;41:1937–1948.
- Oda Y, Tsuneyoshi M. Extrarenal rhabdoid tumors of soft tissue: clinicopathological and molecular genetic

- review and distinction from other soft-tissue sarcomas with rhabdoid features. *Pathol Int* 2006;56:287–295.
- 5 Hollmann TJ, Hornick JL. INI1-deficient tumors: diagnostic features and molecular genetics. *Am J Surg Pathol* 2011;35:e47–e63.
  - 6 Kohashi K, Izumi T, Oda Y, *et al*. Infrequent SMARCB1/INI1 gene alteration in epithelioid sarcoma: a useful tool in distinguishing epithelioid sarcoma from malignant rhabdoid tumor. *Hum Pathol* 2009;40:349–355.
  - 7 Kohashi K, Nakatsura T, Kinoshita Y, *et al*. Glypican 3 expression in tumors with loss of SMARCB1/INI1 protein expression. *Hum Pathol* 2013;44:526–533.
  - 8 Calin GA, Croce CM. MicroRNA signatures in human cancers. *Nat Rev Cancer* 2006;6:857–866.
  - 9 Hisaoka M, Matsuyama A, Nagao Y, *et al*. Identification of altered MicroRNA expression patterns in synovial sarcoma. *Genes Chromosomes Cancer* 2011;50:137–145.
  - 10 Subramanian S, Lui WO, Lee CH, *et al*. MicroRNA expression signature of human sarcomas. *Oncogene* 2008;27:2015–2026.
  - 11 Kohashi K, Oda Y, Yamamoto H, *et al*. Highly aggressive behavior of malignant rhabdoid tumor: a special reference to SMARCB1/INI1 gene alterations using molecular genetic analysis including quantitative real-time PCR. *J Cancer Res Clin Oncol* 2007;133:817–824.
  - 12 Izumi T, Oda Y, Hasegawa T, *et al*. Prognostic significance of dysadherin expression in epithelioid sarcoma and its diagnostic utility in distinguishing epithelioid sarcoma from malignant rhabdoid tumor. *Mod Pathol* 2006;19:820–831.
  - 13 Guidi CJ, Sands AT, Zambrowicz BP, *et al*. Disruption of Ini1 leads to peri-implantation lethality and tumorigenesis in mice. *Mol Cell Biol* 2001;21:3598–3603.
  - 14 Wilson BG, Roberts CW. SWI/SNF nucleosome remodellers and cancer. *Nat Rev Cancer* 2011;11:481–492.
  - 15 Kohashi K, Oda Y, Yamamoto H, *et al*. SMARCB1/INI1 protein expression in round cell soft tissue sarcomas associated with chromosomal translocations involving EWS: a special reference to SMARCB1/INI1 negative variant extraskeletal myxoid chondrosarcoma. *Am J Surg Pathol* 2008;32:1168–1174.
  - 16 Sigauke E, Rakheja D, Maddox DL, *et al*. Absence of expression of SMARCB1/INI1 in malignant rhabdoid tumors of the central nervous system, kidneys and soft tissue: an immunohistochemical study with implications for diagnosis. *Mod Pathol* 2006;19:717–725.
  - 17 Modena P, Lualdi E, Facchinetti F, *et al*. SMARCB1/INI1 tumor suppressor gene is frequently inactivated in epithelioid sarcomas. *Cancer Res* 2005;65:4012–4019.
  - 18 Papp G, Changchien YC, Péterfia B, *et al*. SMARCB1 protein and mRNA loss is not caused by promoter and histone hypermethylation in epithelioid sarcoma. *Mod Pathol* 2013;26:393–403.
  - 19 Sullivan LM, Folpe AL, Pawel BR, *et al*. Epithelioid sarcoma is associated with a high percentage of SMARCB1 deletions. *Mod Pathol* 2013;26:385–392.
  - 20 Gougelet A, Pissaloux D, Besse A, *et al*. Micro-RNA profiles in osteosarcoma as a predictive tool for ifosfamide response. *Int J Cancer* 2011;129:680–690.
  - 21 Yang Y, Zhou L, Lu L, *et al*. A novel miR-193a-5p-YY1-APC regulatory axis in human endometrioid endometrial adenocarcinoma. *Oncogene* 2012;32:3432–3442.