

SHORT REPORT

De novo PIK3R2 variant causes polymicrogyria, corpus callosum hyperplasia and focal cortical dysplasia

Gaetano Terrone^{1,9,10}, Norine Voisin^{2,9,10}, Ali Abdullah Alfaiz^{2,3,4,5}, Gerarda Cappuccio¹, Giuseppina Vitiello¹, Nicolas Guex^{2,3}, Alessandra D'Amico⁶, A James Barkovich⁷, Nicola Brunetti-Pierri^{1,8}, Ennio Del Giudice^{1,11} and Alexandre Reymond^{*,2,11}

We report an 8-year-old boy with a complex cerebral malformation, intellectual disability, and complex partial seizures. Whole-exome sequencing revealed a yet unreported *de novo* variant in the *PIK3R2* gene that was recently associated with megalencephaly–polymicrogyria–polydactyly–hydrocephalus (MPPH) syndrome and bilateral perisylvian polymicrogyria (BPP). Our patient showed cerebral abnormalities (megalencephaly, perisylvian polymicrogyria, and mega corpus callosum) that were consistent with these conditions. Imaging also showed right temporal anomalies suggestive of cortical dysplasia. Until now, only three variants (c.1117G > A (p.(G373R)), c.1126A > G (p.(K376E)) and c.1202T > C (p.(L401P))) affecting the SH2 domain of the *PIK3R2* protein have been reported in MPPH and BPP syndromes. In contrast to the variants reported so far, the patient described herein exhibits the c.1669G > C (p.(D557H)) variant that affects a highly conserved residue at the interface with the PI3K catalytic subunit α . The phenotypic spectrum associated with variants in this gene and its pathway are likely to continue to expand as more cases are identified.

European Journal of Human Genetics (2016) 24, 1359–1362; doi:10.1038/ejhg.2016.7; published online 10 February 2016

INTRODUCTION

Megalencephaly-related (MEG) syndromes are overgrowth disorders presenting with increased brain volume, cortical malformations, developmental vascular anomalies, benign mesenchymal masses, and distal limb malformations.¹ Somatic-activating variants in the PI3K–AKT–mTOR pathway have been recently recognized as causative of these overgrowth disorders.² Postzygotic *de novo* variants in *PIK3CA* are responsible for the PIK3CA-related overgrowth spectrum (PROS), including the megalencephaly–capillary malformation syndrome (MCAP) and hemimegalencephaly (HMEG) syndrome.^{3,4} *De novo* germline variants in *PIK3R2* and *AKT3* genes, which are upstream components of the mTOR pathway, have been found in patients with megalencephaly–polymicrogyria–polydactyly–hydrocephalus syndrome (MPPH).^{2,5} More recently, *de novo* variants in *Cyclin D2* (*CCND2*), a gene downstream of the PI3K–AKT pathway were reported in patients with MPPH,⁶ whereas germline and somatic variants in *PIK3R2* were reported from patients affected by bilateral perisylvian polymicrogyria (BPP).⁵ Although the phenotypes of these syndromes largely overlap, they can be distinguished based on somatic features because, in contrast to MCAP, MPPH lacks skin vascular malformations, somatic overgrowth, connective tissue dysplasia, and syndactyly.² Somatic *PIK3CA* variants are also a common cause of isolated lymphatic malformations in patients without brain involvement.⁷ The only somatic features reported in MPPH include postaxial polydactyly, found in ~41% of patients, and mild facial dysmorphic features such as prominent forehead, low nasal bridge,

and hypertelorism, that are likely secondary to the increased brain volume.¹ Additional brain abnormalities reported in these patients include cerebellar tonsillar ectopia (Chiari 1 malformation), whereas increased thickness of corpus callosum was observed in ~7% of cases.¹

Here, we report a patient with MPPH syndrome harboring a previously unreported *de novo* variant in *PIK3R2* gene detected by whole-exome sequencing.

SUBJECT AND METHODS

Patient

The reported patient of Italian origin was diagnosed at the Department of Translational Medicine, Section of Pediatrics and the Department of Diagnostic Imaging, Neuroradiology Unit, Federico II University, Naples, Italy. His parents gave written informed consent for this study.

Methods

To uncover genetic variants associated with the abnormalities shown by the patient, we performed whole-exome sequencing of DNA extracted from blood of the proband, both his parents and his unaffected brother (Supplementary Figure S1) as previously described.^{8,9} Briefly, exomes were captured using the Agilent SureSelect Human All Exon V4 enrichment kit (Agilent, Santa Clara, CA, USA) and sequenced on an Illumina HiSeq platform. Variants were filtered based on adherence to either an autosomal recessive inheritance pattern or as being *de novo* in the proband. Further filtering was based on functional candidates among the 33 remaining genes using GeneOntology and OMIM databases. Variants with MAF < 0.1 in control populations of European descent and predicted to be deleterious by SIFT¹⁰ and/or PolyPhen-2¹¹ were prioritized.

¹Department of Translational Medicine, Section of Pediatrics, Federico II University, Naples, Italy; ²Center for Integrative Genomics, University of Lausanne, Lausanne, Switzerland; ³Swiss Institute of Bioinformatics (SIB), Lausanne, Switzerland; ⁴Bioinformatics Section, King Abdullah International Medical Research Center (KAIMRC), Riyadh, Kingdom of Saudi Arabia; ⁵King Saud Bin Abdulaziz University for Health Sciences, Riyadh, Kingdom of Saudi Arabia; ⁶Department of Diagnostic Imaging, Neuroradiology Unit, Federico II University, Naples, Italy; ⁷Department of Radiology and Biomedical Imaging, University of California, San Francisco, CA, USA; ⁸Telethon Institute of Genetics and Medicine, Pozzuoli, Naples, Italy

⁹These authors contributed equally to this work.

¹⁰Co-first authors.

¹¹Co-senior authors.

*Correspondence: Dr A Reymond, Center for Integrative Genomics, University of Lausanne, Genopode building, Lausanne CH-1015, Switzerland. Tel: +41 21 692 39 60; Fax: +41 21 692 39 65; E-mail: alexandre.reymond@unil.ch

Received 29 September 2015; revised 8 December 2015; accepted 16 December 2015; published online 10 February 2016

PCR and Sanger sequencing were used to validate their proper segregation in the family. The model of PIK3R2/PIK3CA interaction was obtained using UNIPROT entry O00459 and Swiss-PdbViewer-DeepView v4.1. All PIK3R2 variants mentioned in the text are described according to transcript NM_005027.3 and protein NP_005018.1. The newly identified PIK3R2 variant was deposited in the Leiden Open Variation Database.

RESULTS

Clinical findings

The patient presented with reduced mobility of his left upper arm, developmental delay, and macrocephaly (occipitofrontal circumference (OFC) 48 cm; >98th centile; Supplementary Figure S2A) at 8 months. At 2 years, he showed a left spastic hemiplegia and dysmorphic features (Supplementary Figure S2B), including synophrys, depressed nasal bridge, anteverted nares, *pectus excavatum*, broad thumb and hallux. A brain MRI, at age 3, revealed hyperplasia of corpus callosum (Figure 1) and asymmetrical bilateral polymicrogyria (PMG; Figure 1a and Supplementary Figure S3A). Reduced myelination of the underlying white matter of the anterior right temporal lobe was suggestive of a focal cortical dysplasia (FCD) type I (Figure 1b). A thick cortical infolding and blurring of a single sulcus of the anterior right insula suggested FCD type IIa; lateral to this lesion, a cyst was identified in the frontal right operculum cortex (Figure 1c and Supplementary Figure S3C). It was unclear how (if) the cystic area was related to the dysplasia. The right thalamus and right cerebral peduncle/brain stem were reduced in size (Supplementary Figure S3B). The left hemisphere had coarse PMG involving perisylvian and suprasylvian cortex (Supplementary Figure S3D). By 4 years of age, the patient developed complex partial seizures characterized by leftward gaze deviation, reduction of muscle tone and loss of consciousness with falls during prolonged epileptic discharges. Antiepileptic therapy with valproic acid, topiramate and clobazam resulted in good seizure control. Interictal-EEG revealed bursts of slow spike/polyspike-and-wave complexes worsening during sleep, especially in right temporal-occipital regions (Supplementary Figure S4).

Genetic findings

Exome sequencing resulted in five variants that complied with the above filtering (Supplementary Table S1). While we identified in the proband homozygous variants in *PSPN* and *TSEN54*, and compound heterozygous variants in *CCDC41* that complied with an autosomal recessive inheritance, we also uncovered a *de novo* variant in the *PIK3R2* gene, a gene previously found in patients with MCAP and MPPH.² The identified variant is a G to C substitution in exon 13 of the *PIK3R2* gene (chr19:18,278,049 [hg19]), which modifies a highly conserved aspartic acid (Supplementary Figure S5) into a histidine residue at the amino acid position 557 [NM_005027.3: c.1669G>C; NP_005018.1: p.(D557H)]. Although somatic variants in components of the PI3K-AKT3-mTOR pathway were previously shown to cause hemimegalencephaly,⁴ the almost 50:50 proportion of G and C nucleotides at position chr19:g.18,278,049 in both high throughput and Sanger sequencing is consistent with a *bona fide* germline variant. Specifically, we obtained 41 (57%) and 31 (43%) Illumina sequencing reads corresponding to the reference and the alternative (*de novo*) allele, respectively, whereas the Sanger chromatogram shows equal size peaks (Supplementary Figure S1).

Structural modeling

The PI3K kinase complex is composed of a catalytic moiety, encoded by the *PIK3CA*, *PIK3CB* or *PIK3CD* gene, and one of five different regulatory subunits, such as PIK3R2 (Supplementary Figure S6A). In

contrast to the already reported *PIK3R2* variants associated with this disorder, (c.1117G>A (p.(G373R)), c.1126A>G (p.(K376E)) and c.1202T>C (p.(L401P)))^{2,5,12,13} which are positioned within the region encoding the first Src homology 2 (SH2) domain of the protein, the c.1669G>C (p.(D557H)) lies within another interface between the two subunits of the kinase (Figure 1e; Supplementary Figure S6A and B). Both the D557 and the neighboring N561 residues of PIK3R2 generate H-bonds with the side-chain nitrogen atom of the N345 residue of PIK3CA (Figure 1f and Supplementary Figure S6C). It is expected that the c.1669G>C (p.(D557H)) variant would fit nicely in this environment (Supplementary Figure S6D). We hypothesize that the lack of a negative charge does not perturb the interaction as there are no positively charged residues in this portion of the α -catalytic unit. It appears, however, that an ~311 cubic angstroms (Å) groove that could accommodate a small compound is present between the two subunits of the kinase (Figure 1g). Consistent with this hypothesis, in the 4l2y crystal structure, a molecule of glycerol is located at the entry of this groove. The direct contact by the tip of the D557 side chain with the surface of the groove (Figure 1g), as well as the negative charge of this residue could be essential in positioning an adaptor molecule that acts in between the two kinase units *in vivo*. We hypothesize that a slightly larger and neutral or positively charged histidine variant at this position would result into a smaller groove, as well as altered hydrogen bonds with an adaptor molecule.

DISCUSSION

Although normocephalic patients with *PIK3R2* variants were reported,⁵ our patient shares MEG, bilateral perisylvian PMG, mega corpus callosum, intellectual disability, abnormal muscle tone, spasticity, and epilepsy with the 12 previously described MPPH syndrome patients with *PIK3R2* variants.^{2,12} Cortical brain malformations were also reported in PROS, particularly in MCAP syndrome with megalencephaly its most consistent feature (OFC>2.5–10 SD).¹ Our patient showed a mild asymmetric brain overgrowth, a feature more frequently observed in PROS than MPPH.

The most common pattern of PMG reported in MCAP and MPPH patients is bilateral perisylvian PMG that often extends beyond the perisylvian region.¹⁴ Other patterns occur such as focal PMG or PMG involving bilateral frontal lobes.^{1,14} Although the extent of PMG involvement is bilateral, many patients show a mildly asymmetric presentation, as observed in our case.⁵ The proband's brain MRI revealed PMG with broad cerebral involvement extending to the frontoparietal cortex; in addition a sulcus with cortical-white matter blurring in the anterior right insula and abnormal white matter signal in right anterolateral temporal lobe, and an infolding of thick cortex with cortical blurring in the right frontal operculum are consistent with FCD,¹⁵ a malformation not yet described in MPPH. Nevertheless, FCD was observed in PROS, highlighting the overlap between these clinical entities.³ Brain-mosaic-activating variants of PI3K-AKT-mTOR were identified in patients with isolated FCD type II, HMEG, MEG and intractable epilepsy without MRI-identifiable lesions.^{16,17} The patient brain MRI also revealed a small area with cyst-like appearance, adjacent to the region of dysplastic cortex in the frontal right operculum that could represent either a small dysembryoplastic neuroepithelial tumor or other cyst, a feature not reported in previous cases. Considering the risk of brain cancer,² an ongoing surveillance should be considered.

Epilepsy is another distinctive phenotypic characteristic of MPPH syndrome. A wide spectrum of seizures was reported ranging from complex partial seizures to infantile spasms.⁵ The

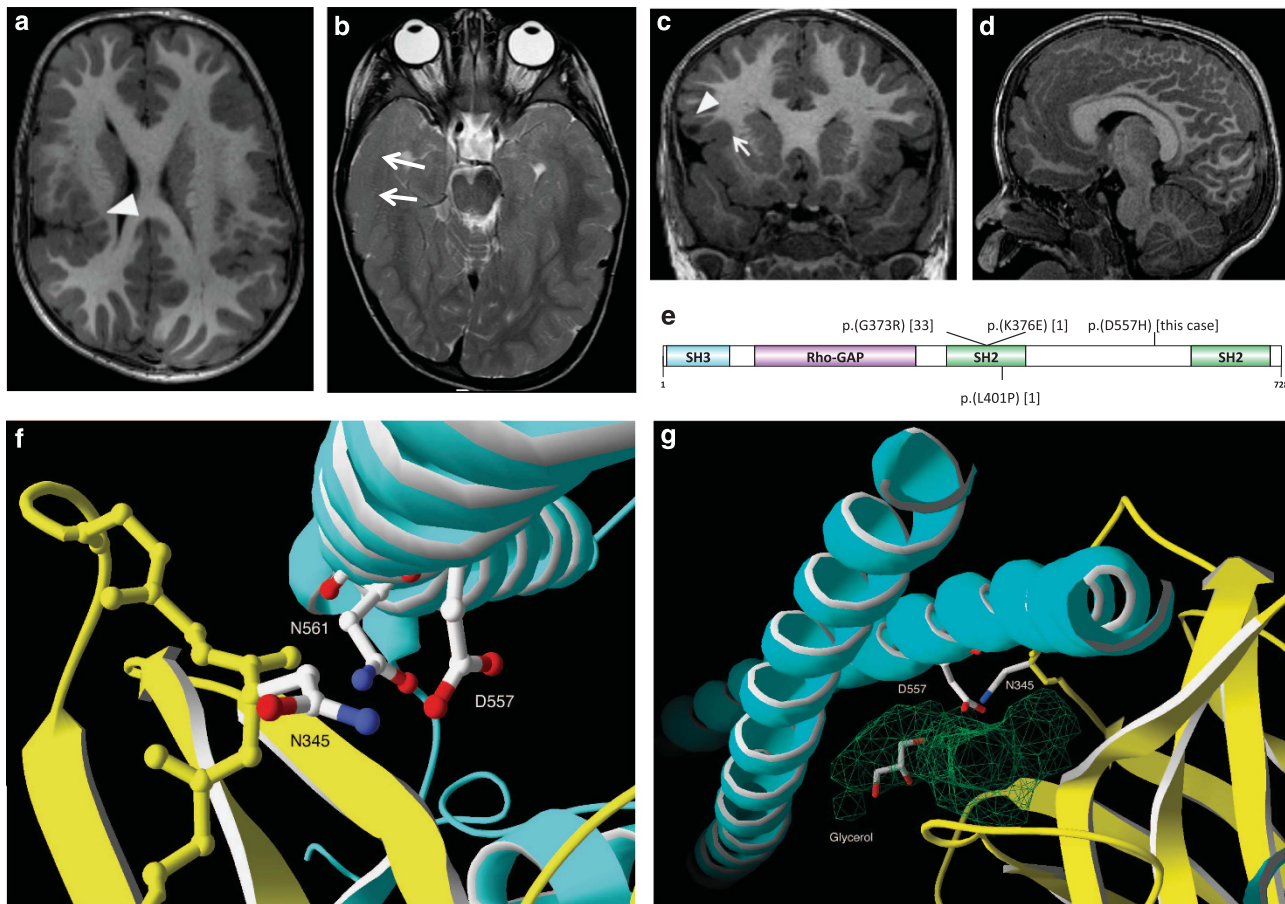

Figure 1 Brain MRI, localization and modeling of PIK3R2-mutated residue. (a–d) Brain MRI of the patient. (a) T1-weighted axial image: bilateral frontoparietal polymicrogyria and incomplete perisylvian opercularization of the right hemisphere (white arrowhead). (b) T2-weighted axial image: thickness and blurring of the cortex-white matter junction in the right temporal cortex (white arrows) with diminished myelination of the underlying white matter and hypoplasia of right cortico-spinal tract. (c) T1-weighted coronal image shows thick cortical folding with subtle cortical-white matter blurring in the anterior right insula (white arrow) and a cystic lesion in the right frontal operculum (white arrowhead). (d) T1-weighted mid-sagittal image: increased thickness of corpus callosum. Additional brain MRI images are shown in Supplementary Figure S3. (e) Schematic representation of the PIK3R2 protein domains and positions of the variants reported in literature. Thirty-three cases with c.1117G>A (p.(G373R)) *de novo* and mosaic variants, one case with a *de novo* c.1126A>G (p.(K376E)) variant and one case with a p.(L401P) *de novo* variant^{2,5,12,13} were reported beside the c.1669G>C (p.(D557H)) patient described here. SH3, Src homology 3 domain; Rho-GAP, Rho GTPase-activating protein domain; SH2, Src homology 2 domain. (f, g) Context of the c.1669G>C (p.(D557H)) variant. The PIK3CA (uniprot P42336) and PIK3R2 (uniprot O00459) are shown in yellow and cyan ribbon diagrams according to the PDB entry 4I2y model, respectively. (f) Detail view of the interaction showing PIK3R2 D557 and PIK3CA N345 forming an H-bond. (g) Groove of ~311 Å³ (in green) with a glycerol molecule present in the pdb entry complex showing PIK3R2 D557 residue in direct contact with its surface. A general view of the interaction between PIK3R2 and PIK3CA and positioning of H557 is shown in Supplementary Figure S6.

seizure presentation is predominantly focal, even if no clear recurrent epilepsy pattern is described. In fact, atypical absences, myoclonic jerks, generalized tonic–clonic or complex febrile seizures are reported in these individuals.^{5,14} Our patient showed focal seizures characterized by dyscognitive features with a critical onset in the right hemisphere. As described in asymmetrical bilateral PMG, our case had epilepsy laterality with more severe and difficult-to-treat seizures.¹⁸

In absence of consistent dysmorphic features in MPPH syndrome, it is worthwhile pinpointing phenotypic characteristics, including synophrys, broad-looking thumbs, large great toes, shared by our patient with two cases recently described.⁵

Although the PIK3R2 *de novo* variant identified in the proband does not lie within the SH2 domain, whose variants were previously associated with this disorder, it is the most likely causative variant as it affects a highly conserved residue at the interface with PIK3CA. This

variant putatively modifies the size and shape of the groove separating the two kinase subunits.

This case extends the spectrum of MPPH syndrome and highlights the role of the interface domain of PIK3R2.

CONFLICT OF INTEREST

The authors declare no conflict of interest.

ACKNOWLEDGEMENTS

Authors thank the family for its contribution and the members of the Lausanne Genomic Technologies Facility. AAA is recipient of a scholarship from the Saudi Arabian National Guard Health Affairs. This work was supported by a grant of the Swiss National Science Foundation 31003A_160203 and the Lithuanian-Swiss Cooperation Programme (AR). The funders had no role in study design, data collection and analysis, decision to publish, or preparation of the manuscript.

NOTE ADDED IN PROOF

During the revision of this manuscript, Mirzaa *et al.*⁵ reported *PIK3R2* variants in BPP, we modified our manuscript to discuss our results in view of these recently published data to help potential readers getting a complete view of current knowledge.

- 1 Mirzaa GM, Riviere JB, Dobyns WB: Megalencephaly syndromes and activating mutations in the PI3K-AKT pathway: MPPH and MCAP. *Am J Med Genet C Semin Med Genet* 2013; **163C**: 122–130.
- 2 Riviere JB, Mirzaa GM, O’Roak BJ *et al*: De novo germline and postzygotic mutations in AKT3, PIK3R2 and PIK3CA cause a spectrum of related megalencephaly syndromes. *Nat Genet* 2012; **44**: 934–940.
- 3 Keppler-Noreuil KM, Rios JJ, Parker VE *et al*: PIK3CA-related overgrowth spectrum (PROS): diagnostic and testing eligibility criteria, differential diagnosis, and evaluation. *Am J Med Genet A* 2015; **167A**: 287–295.
- 4 Lee JH, Huynh M, Silhavy JL *et al*: De novo somatic mutations in components of the PI3K-AKT3-mTOR pathway cause hemimegalencephaly. *Nat Genet* 2012; **44**: 941–945.
- 5 Mirzaa GM, Conti V, Timms AE *et al*: Characterisation of mutations of the phosphoinositide-3-kinase regulatory subunit, PIK3R2, in perisylvian polymicrogyria: a next-generation sequencing study. *Lancet Neurol* 2015; **14**: 1182–1195.
- 6 Mirzaa GM, Parry DA, Fry AE *et al*: De novo CCND2 mutations leading to stabilization of cyclin D2 cause megalencephaly-polymicrogyria-polydactyly-hydrocephalus syndrome. *Nat Genet* 2014; **46**: 510–515.
- 7 Luks VL, Kamitaki N, Vivero MP *et al*: Lymphatic and other vascular malformative/overgrowth disorders are caused by somatic mutations in PIK3CA. *J Pediatr* 2015; **166**: 1048–1054, e1041-1045.
- 8 Alfaiz AA, Micale L, Mandriani B *et al*: TBC1D7 mutations are associated with intellectual disability, macrocrania, patellar dislocation, and celiac disease. *Hum Mutat* 2014; **35**: 447–451.
- 9 Borck G, Hog F, Dentici ML *et al*: BRF1 mutations alter RNA polymerase III-dependent transcription and cause neurodevelopmental anomalies. *Genome Res* 2015; **25**: 609.
- 10 Kumar P, Henikoff S, Ng PC: Predicting the effects of coding non-synonymous variants on protein function using the SIFT algorithm. *Nat Protoc* 2009; **4**: 1073–1081.
- 11 Adzhubei IA, Schmidt S, Peshkin L *et al*: A method and server for predicting damaging missense mutations. *Nat Methods* 2010; **7**: 248–249.
- 12 Nakamura K, Kato M, Tohyama J *et al*: AKT3 and PIK3R2 mutations in two patients with megalencephaly-related syndromes: MCAP and MPPH. *Clin Genet* 2014; **85**: 396–398.
- 13 Tapper WJ, Foulds N, Cross NC *et al*: Megalencephaly syndromes: exome pipeline strategies for detecting low-level mosaic mutations. *PLoS ONE* 2014; **9**: e86940.
- 14 Mirzaa GM, Conway RL, Gripp KW *et al*: Megalencephaly-capillary malformation (MCAP) and megalencephaly-polydactyly-polymicrogyria-hydrocephalus (MPPH) syndromes: two closely related disorders of brain overgrowth and abnormal brain and body morphogenesis. *Am J Med Genet A* 2012; **158A**: 269–291.
- 15 Blumcke I, Thom M, Aronica E *et al*: The clinicopathologic spectrum of focal cortical dysplasias: a consensus classification proposed by an ad hoc Task Force of the ILAE Diagnostic Methods Commission. *Epilepsia* 2011; **52**: 158–174.
- 16 Jansen LA, Mirzaa GM, Ishak GE *et al*: PI3K/AKT pathway mutations cause a spectrum of brain malformations from megalencephaly to focal cortical dysplasia. *Brain* 2015; **138**: 1613–1628.
- 17 Lim JS, Kim WI, Kang HC *et al*: Brain somatic mutations in MTOR cause focal cortical dysplasia type II leading to intractable epilepsy. *Nat Med* 2015; **21**: 395–400.
- 18 Shain C, Ramgopal S, Fallil Z *et al*: Polymicrogyria-associated epilepsy: a multicenter phenotypic study from the Epilepsy Phenome/Genome Project. *Epilepsia* 2013; **54**: 1368–1375.

Supplementary Information accompanies this paper on European Journal of Human Genetics website (<http://www.nature.com/ejhg>)