

SHORT REPORT

Primary coenzyme Q₁₀ deficiency presenting as fatal neonatal multiorgan failure

Maria Andrea Desbats^{1,2}, Annalisa Vetro³, Ivan Limongelli^{4,5}, Giada Lunardi^{1,2}, Alberto Casarin^{1,2}, Mara Doimo^{1,2}, Marco Spinazzi⁶, Corrado Angelini^{6,7}, Giovanna Cenacchi⁸, Alberto Burlina⁹, Maria Angeles Rodriguez Hernandez¹⁰, Lino Chiandetti¹¹, Maurizio Clementi^{1,2}, Eva Trevisson^{1,2}, Placido Navas¹⁰, Orsetta Zuffardi^{*,5,12} and Leonardo Salviati^{*,1,2}

Coenzyme Q₁₀ deficiency is a clinically and genetically heterogeneous disorder, with manifestations that may range from fatal neonatal multisystem failure, to adult-onset encephalopathy. We report a patient who presented at birth with severe lactic acidosis, proteinuria, dicarboxylic aciduria, and hepatic insufficiency. She also had dilation of left ventricle on echocardiography. Her neurological condition rapidly worsened and despite aggressive care she died at 23 h of life. Muscle histology displayed lipid accumulation. Electron microscopy showed markedly swollen mitochondria with fragmented cristae. Respiratory-chain enzymatic assays showed a reduction of combined activities of complex I+III and II+III with normal activities of isolated complexes. The defect was confirmed in fibroblasts, where it could be rescued by supplementing the culture medium with 10 μM coenzyme Q₁₀. Coenzyme Q₁₀ levels were reduced (28% of controls) in these cells. We performed exome sequencing and focused the analysis on genes involved in coenzyme Q₁₀ biosynthesis. The patient harbored a homozygous c.545T>G, p.(Met182Arg) alteration in *COQ2*, which was validated by functional complementation in yeast. In this case the biochemical and morphological features were essential to direct the genetic diagnosis. The parents had another pregnancy after the biochemical diagnosis was established, but before the identification of the genetic defect. Because of the potentially high recurrence risk, and given the importance of early CoQ₁₀ supplementation, we decided to treat with CoQ₁₀ the newborn child pending the results of the biochemical assays. Clinicians should consider a similar management in siblings of patients with CoQ₁₀ deficiency without a genetic diagnosis.

European Journal of Human Genetics (2015) 23, 1254–1258; doi:10.1038/ejhg.2014.277; published online 7 January 2015

INTRODUCTION

Coenzyme Q₁₀ (CoQ₁₀) is a component of crucial cellular pathways, among which the mitochondrial respiratory chain (RC), and beta oxidation. CoQ₁₀ biosynthesis is a still incompletely characterized pathway that involves at least 15 genes (COQ genes). Primary CoQ₁₀ deficiency is a clinically and genetically heterogeneous disorder caused by pathogenic variants in COQ genes.¹ *COQ2* encodes the prenyl-transferase that catalyzes the condensation of the ring precursor to the polyprenyl tail of CoQ₁₀.² *COQ2* mutations have been associated to an extreme variety of phenotypes ranging from a fatal neonatal multisystem disorder to an senile-onset encephalopathy resembling multiple system atrophy.^{1,3} The severe, neonatal-onset phenotype has been reported only in two kindreds^{4,5} and is characterized by onset at birth or in the first days of life of multiorgan failure rapidly leading to death. *COQ2* patients usually respond well to oral CoQ₁₀ supplementation,⁶ although those with the neonatal onset usually are diagnosed post mortem.

CLINICAL REPORT AND METHODS

A girl, the third child of a consanguineous couple, was born at 38 weeks of gestation after an uneventful pregnancy. Apgar scores were reported 9 at 1' and 10 at 5'. Weight, length, and head circumference were between 10th and 25th centile. Gas analysis on chord blood was normal. At 1 h of life she was admitted to the intensive care unit because of oxygen desaturation and hyporeactivity. She was intubated and mechanically ventilated. She had metabolic acidosis with marked lactic acidosis and was treated with inotropic agents because ecocardiography revealed a hypokinetic and dilated left ventricle. In the following hours metabolic acidosis persisted despite of aggressive treatment. There were no signs of infection, but there was evidence of hepatic insufficiency (low albumin and prolonged PT despite vitamin-K administration), there was also proteinuria with tubular normal function. Metabolic studies were relevant for revealed ketosis, mild dicarboxylic aciduria, and slightly elevated alanine. Relevant laboratory investigations are reported in Table 1. Muscle and skin biopsies were

¹Clinical Genetics Unit, Department of Woman and Child Health, University of Padova, Padova, Italy; ²IRP Città della Speranza, Padova, Italy; ³Biotechnology Research Laboratory, Foundation IRCCS, Policlinico San Matteo, Pavia, Italy; ⁴Department of Industrial and Information Engineering, University of Pavia, Pavia, Italy; ⁵Department of Molecular Medicine, University of Pavia, Pavia, Italy; ⁶Neuromuscular Laboratory, Department of Neurosciences, University of Padova, Padova, Italy; ⁷Istituto di Ricovero e Cura a Carattere Scientifico (IRCCS) San Camillo, Venice, Italy; ⁸Department of Radiological and Histocytopathological Sciences, University of Bologna, Bologna, Italy; ⁹Metabolic Disorders Unit, Azienda Ospedaliera di Padova, Padova, Italy; ¹⁰Centro Andaluz de Biología del Desarrollo (CABD-CSIC), Universidad Pablo Olavide, and CIBERER, Instituto de Salud Carlos III, Carretera de Utrera Km. 1, Sevilla, Spain; ¹¹Neonatal Intensive Care Unit, Department of Woman and Child Health, University of Padova, Italy; ¹²Mondino National Institute of Neurology Foundation, IRCCS, Pavia, Italy

*Correspondence: O Zuffardi, Department of Molecular Medicine, University of Pavia, Pavia 27100, Italy. Tel: +39 038 298 7733; Fax: +39 038 252 5030; E-mail: zuffardi@unipv.it or Professor L Salviati, Department of Woman and Child Health, University of Padova, via Giustiniani 3, Padova 35128, Italy. Tel: +39 049 821 1402; Fax: +39 049 821 7619; E-mail: leonardo.salviati@unipd.it

Received 4 June 2014; revised 4 September 2014; accepted 21 October 2014; published online 7 January 2015

Table 1 Relevant laboratory results

	Birth	1 h	6 h	16 h	20 h
Blood Gas	pH 7.32; pCO ₂ 41.1 mm Hg, HCO ₃ ⁻ 21.1 mEq/L; BE = 4.6 mmol/L (venous)	pH 6.74; pCO ₂ 47.7 mm Hg, HCO ₃ ⁻ 6.4 mEq/L; BE = 29.7 mmol/L (arterial)	(other parameters not reported) HCO ₃ ⁻ 9.8 mEq/L; (arterial)	(other parameters not reported) HCO ₃ ⁻ 8.7 mEq/L; (arterial)	pH 7.06; pCO ₂ 46.4 mm Hg, HCO ₃ ⁻ 10.1 mEq/L; BE = 18 mmol/L (arterial)
Lactic acid (mmol/L; normal <2.3)		10	25	28	45
Ammonia (μmol/L; normal <90)		177	102	112	
Aspartate aminotransferase (U/L; normal <150)		220	289	489	
Alanine aminotransferase (U/L; normal <40)		42	41	50	
C-reactive protein (mg/L; normal >6)		2.5		2.9	
PT (INR, normal <1.3)			1.6	1.8	

Other analyses (performed at 6 h of life).

Complete blood count (at 1, 6, and 16 h): normal; Plasma amino acid, normal (except alanine 817 μmol/l—normal <500); Acetylcarnitine profile on blood spot: normal; Albumin 17 g/l (normal >30).

Microbiology: blood cultures for bacteria, fungi, and chlamydia; serologies for TORCH, HSV1, 2 and 6, adenovirus, coxackievirus, and chlamydia; All normal.

Urinary: Proteinuria (protein/creatinine ratio 500 mg/g—normal <80); Tubular function: normal; Mild dicarboxylic aciduria and ketonuria.

obtained at 16 h; neurological function progressively deteriorated, lactic acidosis worsened, and the patient died at 23 h of life.

All diagnostic procedures were carried out with the informed consent of the parents.

Muscle histology and histochemistry were performed using standard methods. Respiratory-chain enzyme activities were assayed spectrophotometrically as described.⁷ CoQ₁₀ content and biosynthetic rates in fibroblasts were measured as described.^{8,9}

The unaffected 3-year-old brother had normal growth and psychomotor development, neurological examination, urine analysis, plasma lactic acid, and hearing function were normal.

Whole-exome capture, sequencing, and bioinformatic analysis were performed as reported.¹⁰ The *COQ2* nomenclature follows that of Quinzii *et al.*¹¹ and is based on the sequence NM_015697.7.

Yeast media and growth conditions were previously reported.¹² The *coq2* gene was inactivated by homologous recombination with a *KANMX4* cassette in a haploid W303 strain. The mutants were then transformed with a pCM189 plasmid containing the different *COQ2* sequences and a URA3 selection marker. The p.Met182Arg variant was introduced in the construct by site-specific mutagenesis as previously reported.¹³

RESULTS

Muscle studies

Histological analysis of frozen-muscle sections revealed an essentially normal pattern for COX, with some sparse mitochondrial granulations on SDH and NADH-TR (Figure 1a–c). ATPase stain showed prevalence of type-II fibers (75% of total) with hypotrophy of type-I fibers (Figure 1d), there were increased lipids with the oil-red O stain (Figure 1e), and fiber-size variability (Figure 1f).

Electron microscopy showed focal areas of loss of myofibrillar organization, and accumulation of granular-amorphous material in subsarcolemmal and intermyofibrillar regions. Mitochondria displayed degenerative features with swollen appearance, fragmented cristae and partial loss of inner matrix (Figure 1g and h).

Activities of RC complexes I,II,III, and IV, were normal, whereas those of I+III and II+III were reduced (Figure 2a).

Fibroblast studies

RC analysis was repeated on cultured skin fibroblast and confirmed muscle data. Interestingly, complex II+III activity could be rescued both by the addition of 10 μM CoQ₁₀ to the culture medium, and by addition

of decylubiquinone,¹⁴ a short-chain analog of CoQ, to the reaction cuvette (Figure 2b). Because these data were highly suggestive of CoQ deficiency we measured CoQ₁₀ levels in fibroblasts, and found that they were reduced to 28% of controls (33 ± 4 pmol/mg protein; controls 120 ± 8). Incorporation of ¹⁴C-labeled 4-hydroxybenzoate, which reflects the CoQ₁₀ biosynthetic rate, was also reduced to 19 ± 11% of controls.

Molecular studies

Because of the high number of genes involved in CoQ biosynthesis,¹⁵ we performed whole-exome sequencing in the patient, her unaffected brother and the two parents. We obtained a mean-target coverage of 63x for the four samples (Supplementary Table S1). After initial filtering, we focused on the 22 038 variants non-synonymous or possibly affecting splicing. Among them we considered those homozygous in the proband but not in her healthy brother, and heterozygous in the parents (*n* = 174). This number was further reduced by filtering out those reported in our in-house database (100 unrelated exomes), or in dbSNP135 or ESP6500SI-V2 (<http://evs.gs.washington.edu/EVS/>) with a frequency above 1% (Supplementary Table S2). Ranking of variants on the basis of prediction tools results highlighted 11 candidates that were further stratified on the basis of their possible role in the mitochondrion (Supplementary Table S3). Because of the biochemical data *COQ2* appeared to be the most obvious.

The homozygous missense variant c.545T>G (p.Met182Arg) in *COQ2* was confirmed by Sanger sequencing (Figure 2c). The variant was absent in the 1000-genome database. Even though methionine 182 is conserved only in mammals, other species always display a hydrophobic residue in this position (Figure 2d). Data were submitted to the LOVD database (<http://www.lovd.nl/COQ2>; Patient ID 00010537).

No further variants were identified in genes involved in CoQ biosynthesis.

Yeast studies

To confirm the pathogenicity of this variant we employed functional complementation in yeast. We developed a novel system based on the pCM189 plasmid and the W303 strain. The deleted yeast ($\Delta coq2$) cannot grow on non-fermentable media, but transformation with either the yeast or the human cDNA rescued the respiratory phenotype. Instead, strains transformed with the human p.Met182Arg variant displayed a reduction of growth in selective medium (Figure 2e) and of CII+III activity (which directly reflects CoQ₆ levels;¹⁶ Figure 2f).

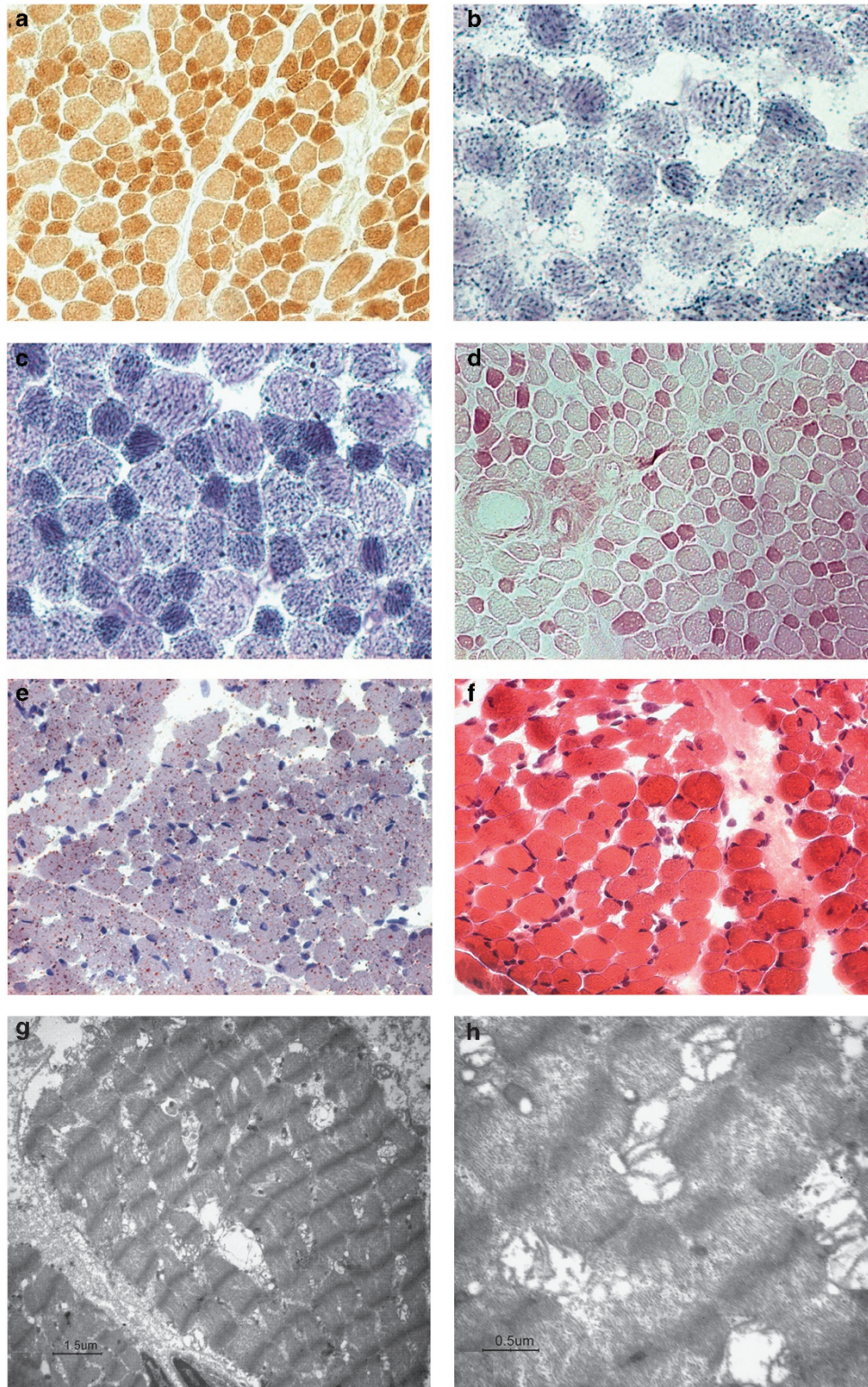

Figure 1 Histochemical and ultrastructural feature of muscle biopsy. Cross sections of quadriceps femoris-muscle biopsy stained for cytochrome C oxidase (a), Succinate dehydrogenase (b), NADH-TR reductase (c), acid ATPase (d), Oil-Red-O (e), Hematoxylin-eosin (f), showing hypotrophy of type-1 fibers (a, d), increased reaction of mitochondria that appear as distinct granules (b, c), increased triglyceride droplets (e) and variability of fiber size (f). Microscope magnification x200 (a, d-f) and x400 (b, c). Muscle transmission electron microscopy (g, h) showing focal areas of loss of myofibrillar organization, accumulation of granular-amorphous material in subsarcolemmal and intermyofibrillar region (g). The mitochondria show degenerative features with swallowed appearance, fragmented cristae, and partial loss of inner matrix (h). The enlargement is indicated by the internal bars.

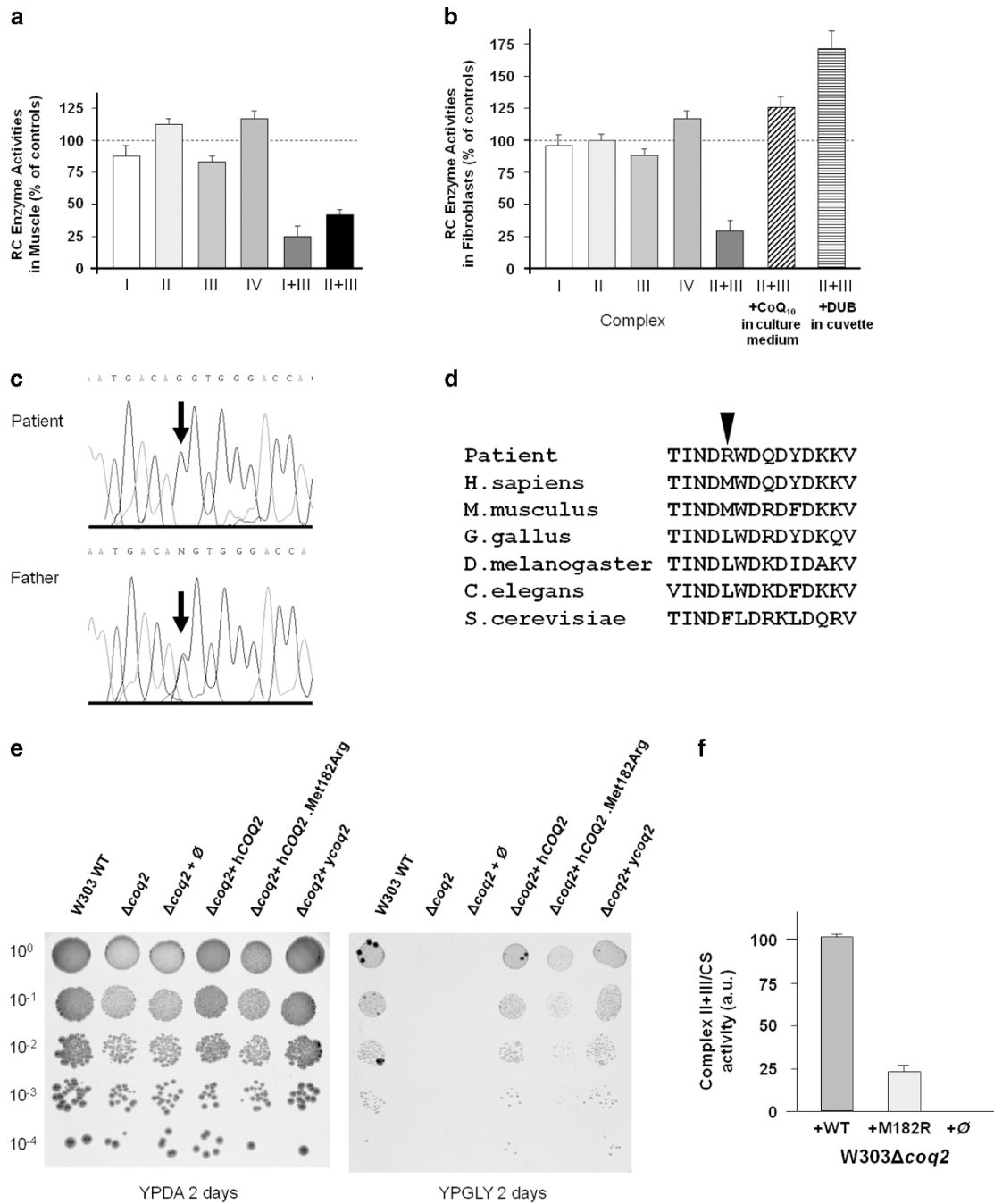

Figure 2 Biochemical and genetic studies. (a) Spectrophotometric analysis of RC enzyme activities in frozen muscle and (b) in cultured skin fibroblasts of the patient. (c) Sequence of the COQ2 gene in the patient and in the father with the homozygous or heterozygous c.545T>G (p.Met182Arg) variant. (d) Sequence conservation of methionine 182 of COQ2 in different species. (e) Functional complementation in yeast. Serial dilution of wild-type W303 or Δcoq2 yeast transformed with the empty vector (∅), the wild-type human gene (*hCOQ2*), the mutant (*hCOQ2* p.Met182Arg), or the wild-type yeast gene (*ycoq2*) were plated in glucose medium (YPDA) or non-fermentable glycerol medium (YPGLY) and grown for 2 days at 28 °C. (f) Complex II+III activity in isolated mitochondria of Δcoq2 yeast transformed with wild type or mutant human COQ2.

Management of the younger sister of the patient

The patient's mother was pregnant again two months after the patient's death. In the absence of a molecular defect we could not perform prenatal diagnosis. However, by the time the baby was born we had established the biochemical diagnosis of CoQ₁₀ deficiency. Therefore, immediately after delivery a skin biopsy was obtained to perform CoQ₁₀ measurements and, pending the results, CoQ₁₀ supplementation 30 mg/kg/day was started. After 4 weeks, CoQ₁₀

levels and complex II+III activity in fibroblasts were found normal and supplementation was suspended. She was later found to be a heterozygous carrier of the variant.

DISCUSSION

Several metabolic disorders may manifest at birth with fatal multiorgan failure and represent a major diagnostic challenge. In this patient several features pointed to a RC defect, particularly to CoQ₁₀

deficiency. Severe lactic acidosis is not typical of CoQ₁₀ deficiency, but it is reported in neonatal cases.^{4,5} The patient had proteinuria, a hallmark of the disease,¹⁷ whereas renal tubular function was apparently preserved. There were signs of hepatic dysfunction (prolonged PT and hypoalbuminemia) without evidence of cytolysis. The heart was also affected, although there were no clear signs of hypertrophic cardiomyopathy, which was described in some infantile COQ2 cases.^{18,19}

Muscle morphology was rather aspecific, however there were signs of lipid accumulation, another common finding in CoQ₁₀ deficiency.¹⁵ The markedly altered aspect of mitochondria on electron microscopy was also another important clue for the diagnosis.

However, the crucial findings were the reduced activity of complex II+III (and I+III) in the presence of normal activities of the isolated complexes. This result is highly suggestive of CoQ₁₀ deficiency and correlates quite well with residual CoQ₁₀ levels.^{14,16} We stress on the importance of including measurement of complex II+III when assaying the RC, because it is a simple and reliable assay which allows the indirect diagnosis of CoQ₁₀ deficiency, whereas direct determination of CoQ₁₀ is performed only in a few selected centers.¹⁵ Moreover, especially in neonates, there may not be enough sample for both biochemical studies and direct CoQ₁₀ determination.

Given the genetic heterogeneity of CoQ₁₀ deficiency the optimal strategy for genetic testing is debated.²⁰ We chose exome sequencing because it can also identify secondary causes of CoQ₁₀ deficiency, which in principle cannot be ruled out.

Yeast was essential for validating the COQ2 variant. Compared with the previous system we used,⁹ this has higher sensitivity to detect residual enzymatic activity, the plasmid has a stable copy number, and expression is not driven by galactose, therefore it is ideal for studying genotype–phenotype correlations.

The importance of a genetic diagnosis is obvious. Nevertheless, a correct biochemical diagnosis also has critical implications for counseling and for the management of future pregnancies. The newborn sister had a 25% probability of being affected too. The lack of clinical manifestations at birth did not, in principle, rule CoQ₁₀ deficiency because of the clinical variability (onset of manifestations may occur also some time after birth).⁴ Moreover, early treatment has the highest probability of success.⁶ Given the safety and tolerability of CoQ₁₀ we decided to treat the child pending the results of the skin biopsy. Clinicians should consider a similar management in siblings of patients with CoQ₁₀ deficiency without a genetic diagnosis. Future studies should be aimed at evaluating whether CoQ₁₀ supplementation to pregnant mothers could represent a therapeutic option for these families.

This case underscores the importance, even in the era of genomic sequencing, of collecting adequate biological samples in patients with these catastrophic neonatal diseases. In fact a precise biochemical diagnosis facilitates immensely the interpretation of genomic data, which at present is still a major obstacle to the implementation of exome sequencing for routine diagnosis.

CONFLICT OF INTEREST

The authors declare no conflict of interest.

ACKNOWLEDGEMENTS

This work was supported by grants from Fondazione CARIPARO, Telethon Italy GGP13222 and University of Padova (CPDA123573/12) to LS; Telethon Italy GGP10121 and PRIN 20108WT59Y_003 to OZ; Italian Ministry of Health (GR-2009-1578914) to ET; Spanish FIS grant PI11-00078 and Proyecto Excelencia P08-CTS-03988 to PN.

- Doimo M, Desbats MA, Cerqua C, Cassina M, Trevisson E, Salviati L: Genetics of coenzyme q10 deficiency. *Mol Syndromol* 2014; **5**: 156–162.
- Forsgren M, Attersand A, Lake S *et al*: Isolation and functional expression of human COQ2, a gene encoding a polyprenyl transferase involved in the synthesis of CoQ. *Biochem J* 2004; **382**: 519–526.
- Quinzii CM, Emmanuele V, Hirano M: Clinical presentations of coenzyme q10 deficiency syndrome. *Mol Syndromol* 2014; **5**: 141–146.
- Diomed-Camassei F, Di Giandomenico S, Santorelli FM *et al*: COQ2 nephropathy: a newly described inherited mitochondriopathy with primary renal involvement. *J Am Soc Nephrol* 2007; **18**: 2773–2780.
- Mollet J, Giurgea I, Schlemmer D *et al*: Prenyldiphosphate synthase, subunit 1 (PDSS1) and OH-benzoate polyprenyltransferase (COQ2) mutations in ubiquinone deficiency and oxidative phosphorylation disorders. *J Clin Invest* 2007; **117**: 765–772.
- Montini G, Malaventura C, Salviati L: Early coenzyme Q10 supplementation in primary coenzyme Q10 deficiency. *N Engl J Med* 2008; **358**: 2849–2850.
- Spinazzi M, Casarin A, Pertegato V, Salviati L, Angelini C: Assessment of mitochondrial respiratory chain enzymatic activities on tissues and cultured cells. *Nat Protoc* 2012; **7**: 1235–1246.
- Montero R, Sanchez-Alcazar JA, Briones P *et al*: Analysis of coenzyme Q10 in muscle and fibroblasts for the diagnosis of CoQ10 deficiency syndromes. *Clin Biochem* 2008; **41**: 697–700.
- Lopez-Martin JM, Salviati L, Trevisson E *et al*: Missense mutation of the COQ2 gene causes defects of bioenergetics and de novo pyrimidine synthesis. *Hum Mol Genet* 2007; **16**: 1091–1097.
- Andolfo I, Alper SL, De Franceschi L *et al*: Multiple clinical forms of dehydrated hereditary stomatocytosis arise from mutations in PIEZO1. *Blood* 2013; **121**: 3925–3935, S3921–3912.
- Quinzii C, Naini A, Salviati L *et al*: A mutation in para-hydroxybenzoate-polyprenyl transferase (COQ2) causes primary coenzyme Q10 deficiency. *Am J Hum Genet* 2006; **78**: 345–349.
- Cassandrini D, Cilio MR, Bianchi M *et al*: Pontocerebellar hypoplasia type 6 caused by mutations in RARS2: definition of the clinical spectrum and molecular findings in five patients. *J Inherit Metab Dis* 2013; **36**: 43–53.
- Trevisson E, Burlina A, Doimo M *et al*: Functional complementation in yeast allows molecular characterization of missense argininosuccinate lyase mutations. *J Biol Chem* 2009; **284**: 28926–28934.
- Salviati L, Sacconi S, Murer L *et al*: Infantile encephalomyopathy and nephropathy with CoQ10 deficiency: a CoQ10-responsive condition. *Neurology* 2005; **65**: 606–608.
- Trevisson E, DiMauro S, Navas P, Salviati L: Coenzyme Q deficiency in muscle. *Curr Opin Neurol* 2011; **24**: 449–456.
- Salviati L, Trevisson E, Rodriguez Hernandez MA *et al*: Haploinsufficiency of COQ4 causes coenzyme Q10 deficiency. *J Med Genet* 2012; **49**: 187–191.
- Emma F, Bertini E, Salviati L, Montini G: Renal involvement in mitochondrial cytopathies. *Pediatr Nephrol* 2012; **27**: 539–550.
- Dinwiddie DL, Smith LD, Miller NA *et al*: Diagnosis of mitochondrial disorders by concomitant next-generation sequencing of the exome and mitochondrial genome. *Genomics* 2013; **102**: 148–156.
- Scalais E, Chafai R, Van Coster R *et al*: Early myoclonic epilepsy, hypertrophic cardiomyopathy and subsequently a nephrotic syndrome in a patient with CoQ10 deficiency caused by mutations in para-hydroxybenzoate-polyprenyl transferase (COQ2). *Eur J Paediatr Neurol* 2013; **17**: 625–630.
- Desbats MA, Lunardi G, Doimo M, Trevisson E, Salviati L: Genetic bases and clinical manifestations of coenzyme Q (CoQ) deficiency. *J Inherit Metab Dis* 2014; e-pub ahead of print 5 August 2014; doi:10.1007/s10545-014-9749-9.

Supplementary Information accompanies this paper on European Journal of Human Genetics website (<http://www.nature.com/ejhg>)